

Enhanced CT image

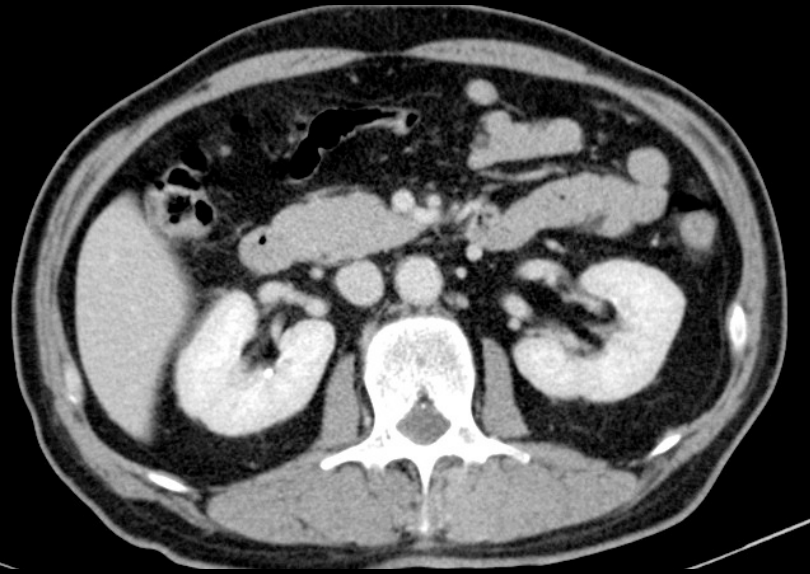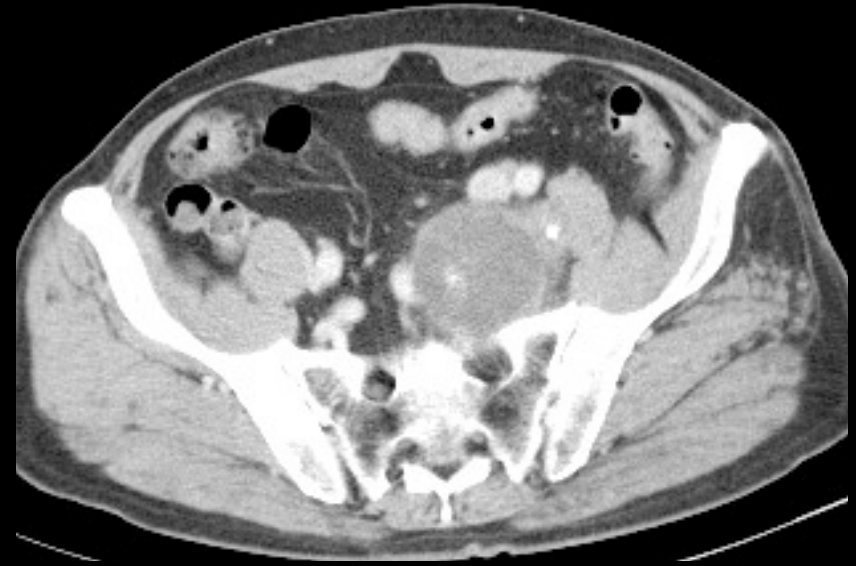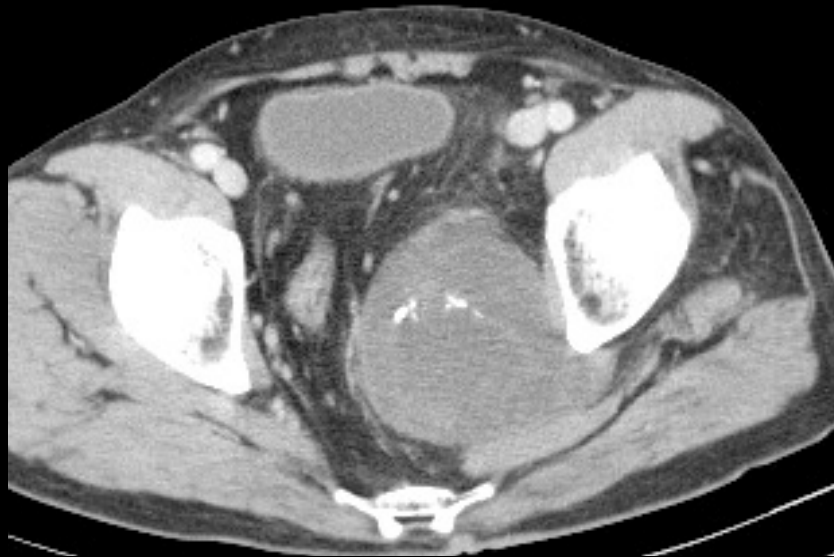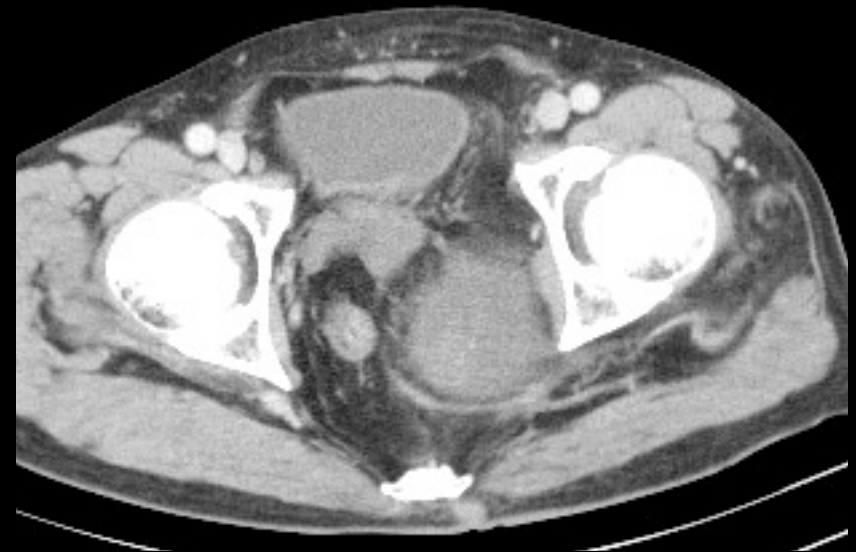

Dynamic CT image

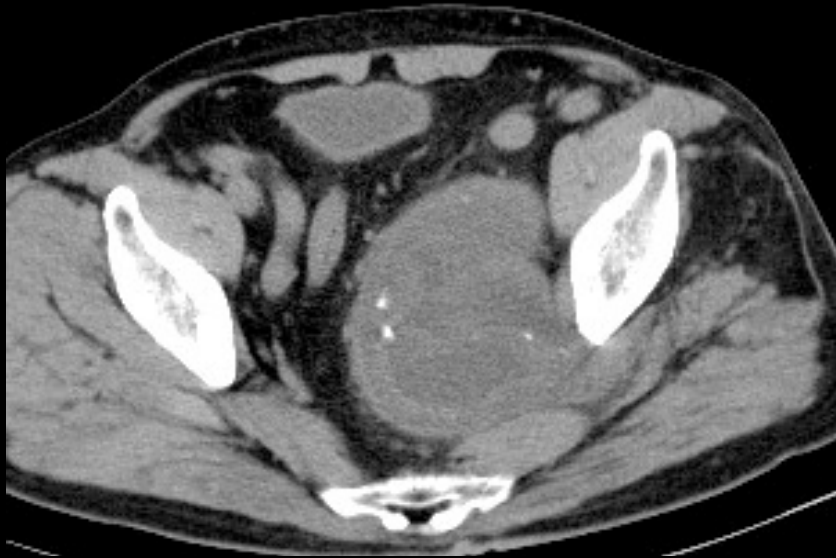

No enhanced image

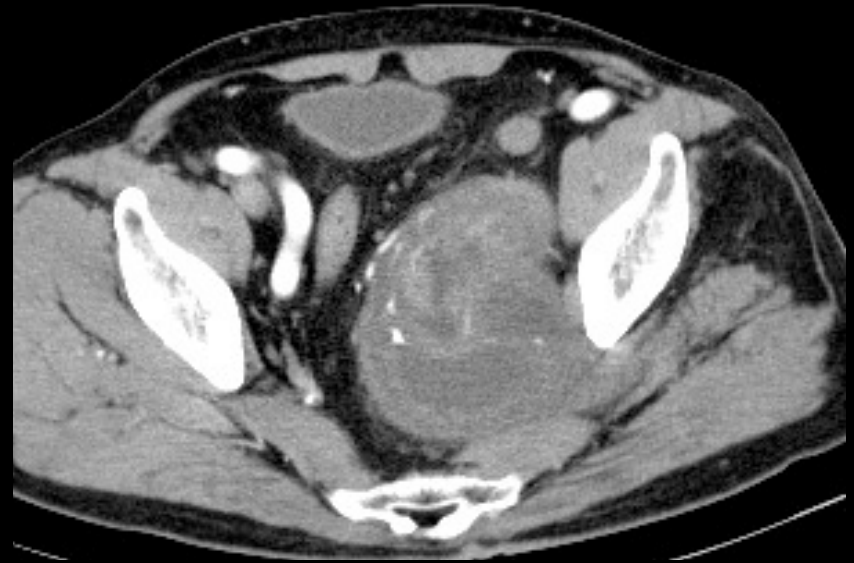

Early phase

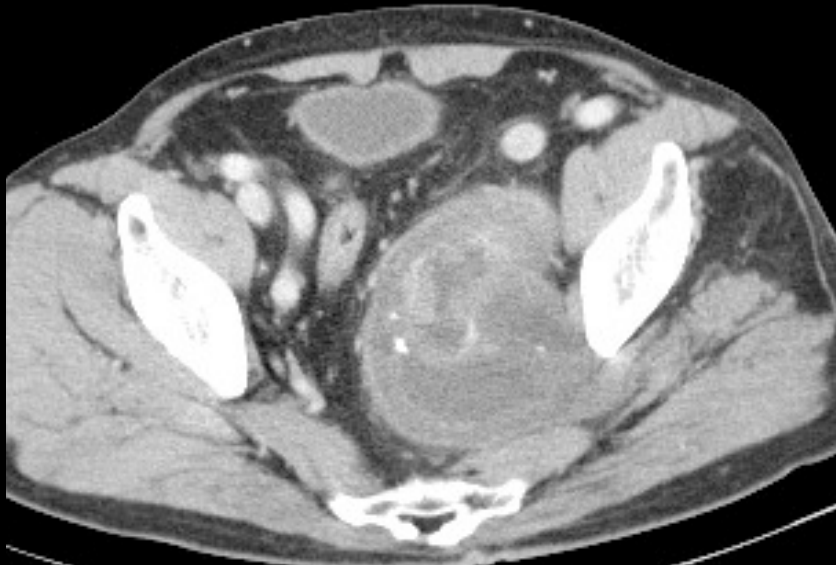

Delayed phase

Enhanced CT image

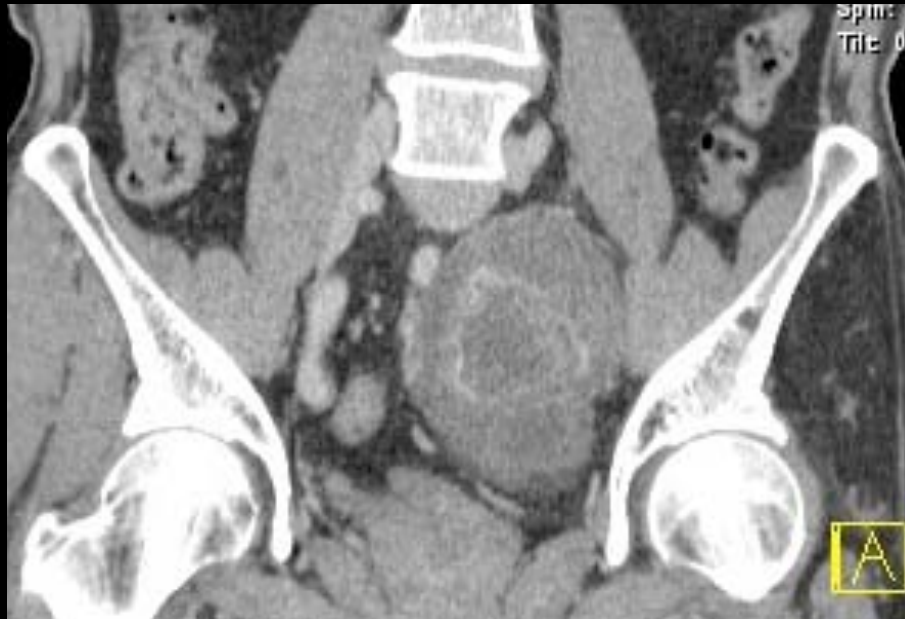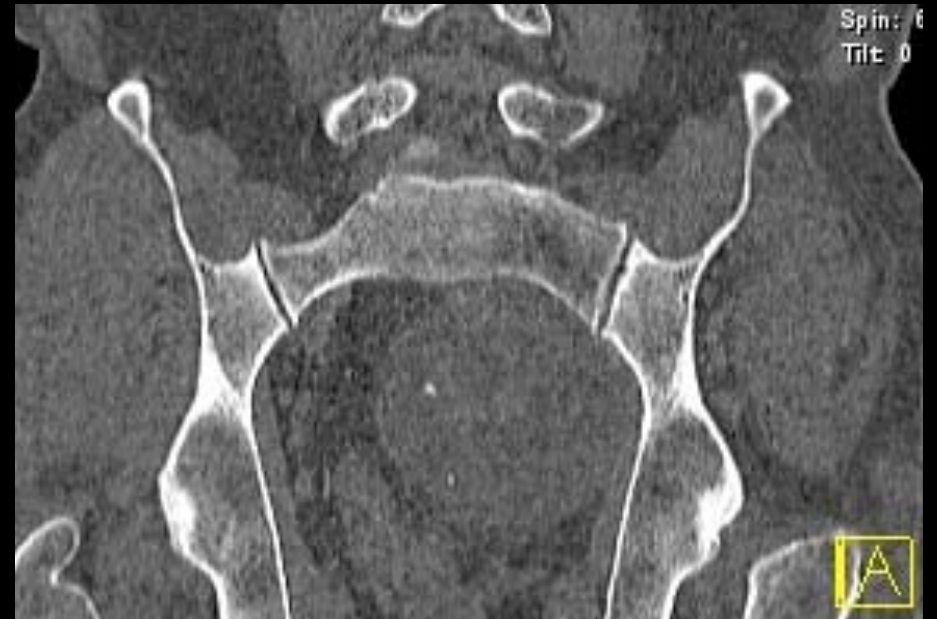

MR image

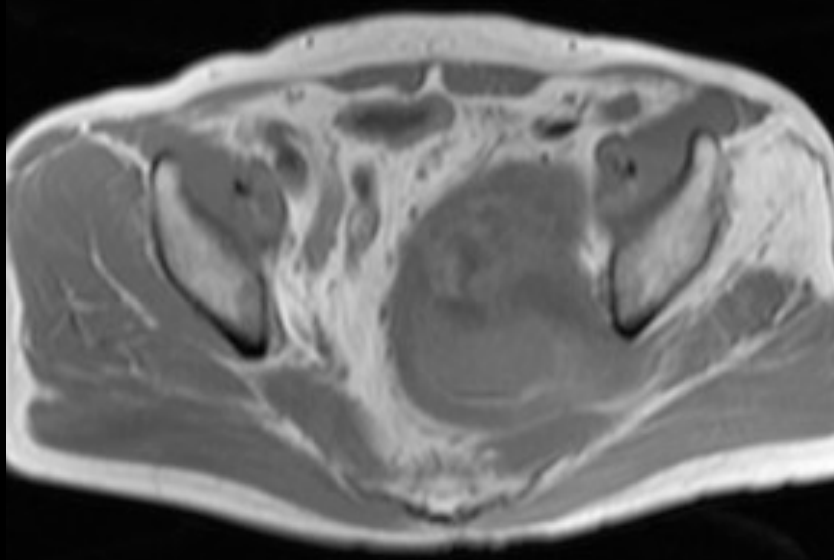

Axial T2-weighted image

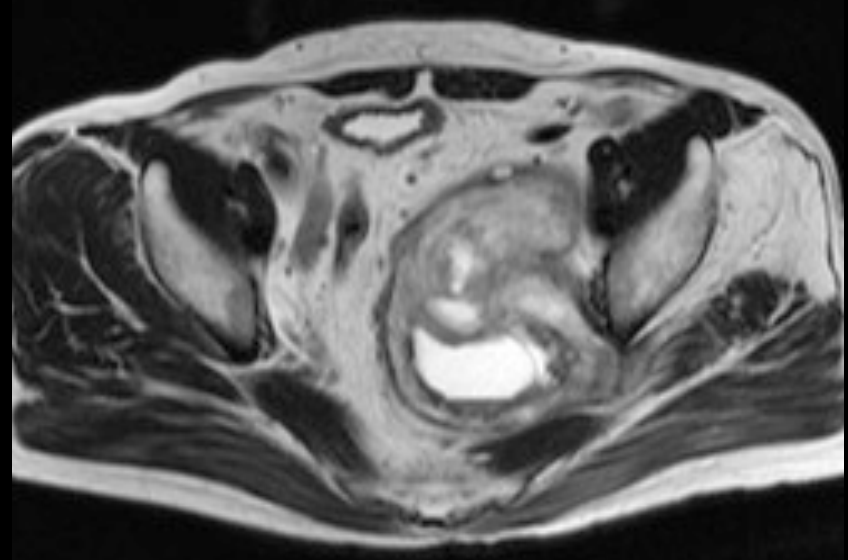

Axial T1-weighted image

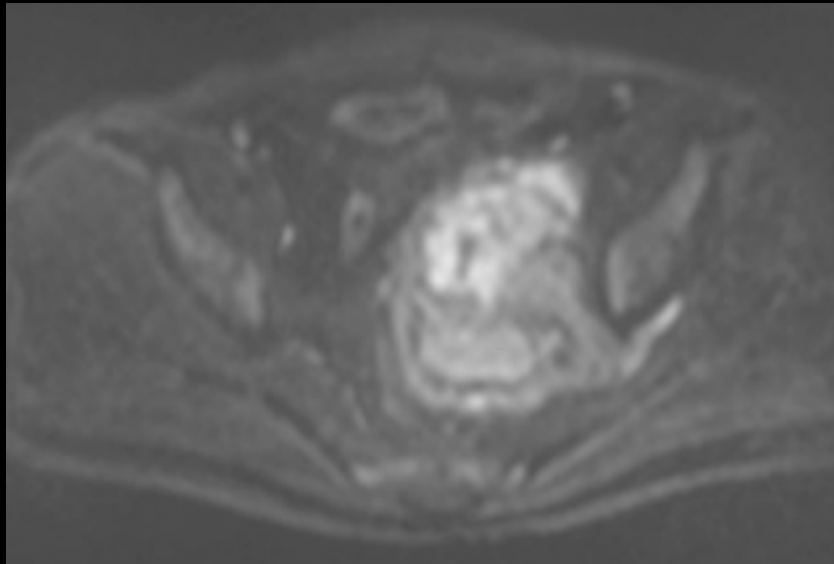

Axial DWI b=800

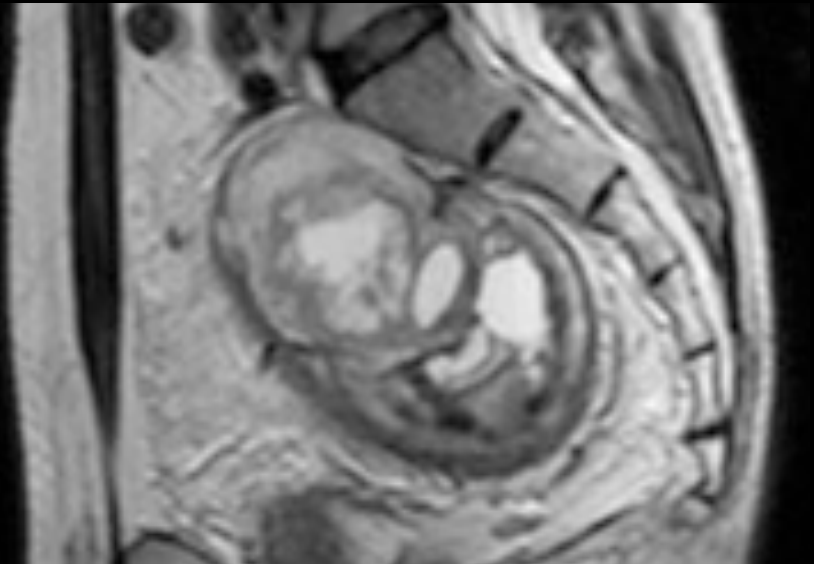

Sagittal T2-weighted image