

# 腹部造影CT (Venography直後)

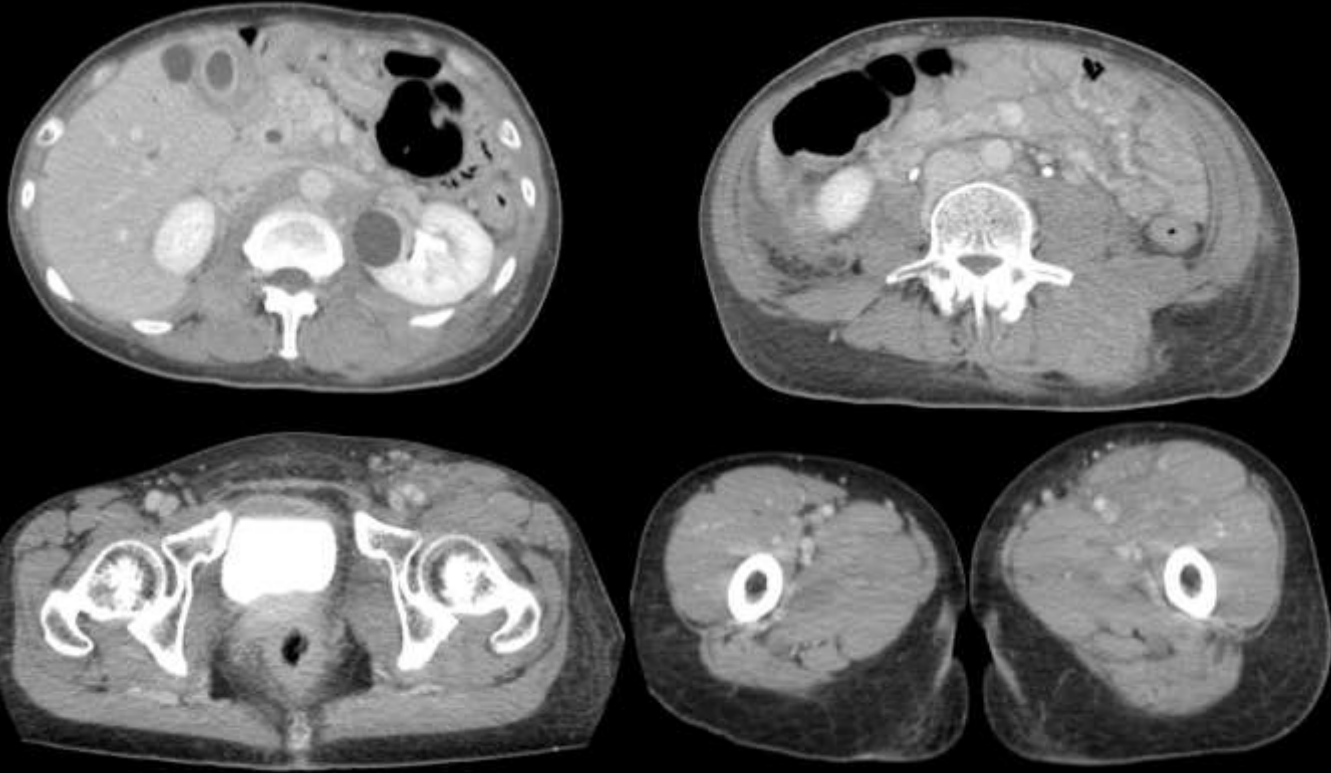

CTNB 施行時

腹臥位

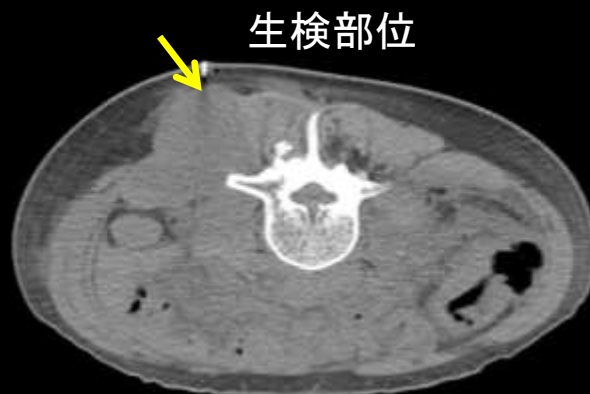

生検部位

造影MRI (CTNB施行後)

T2WI

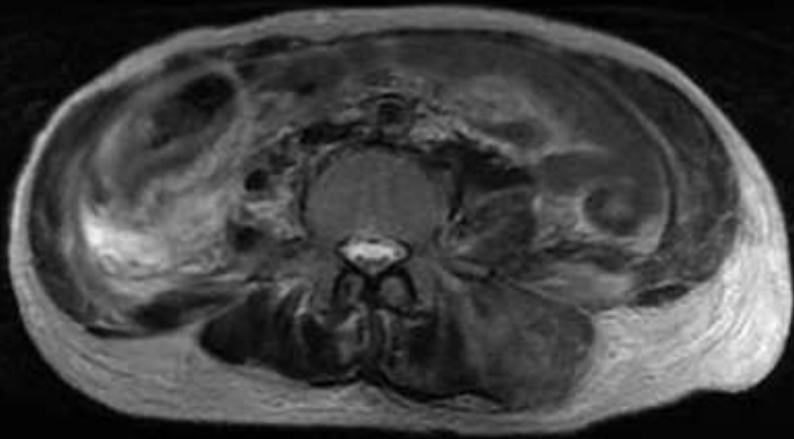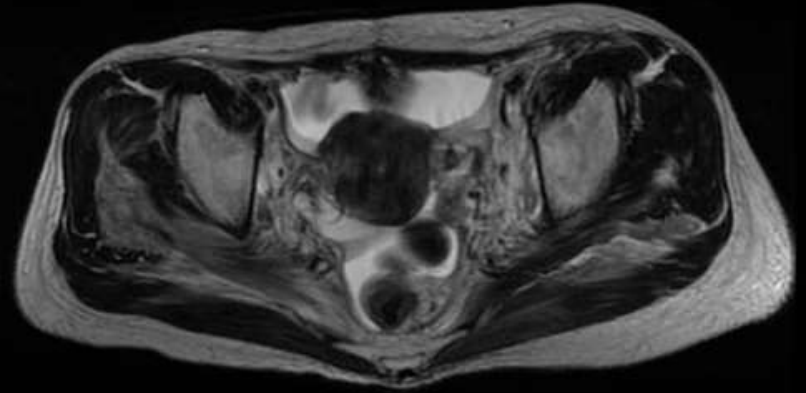

T1WI

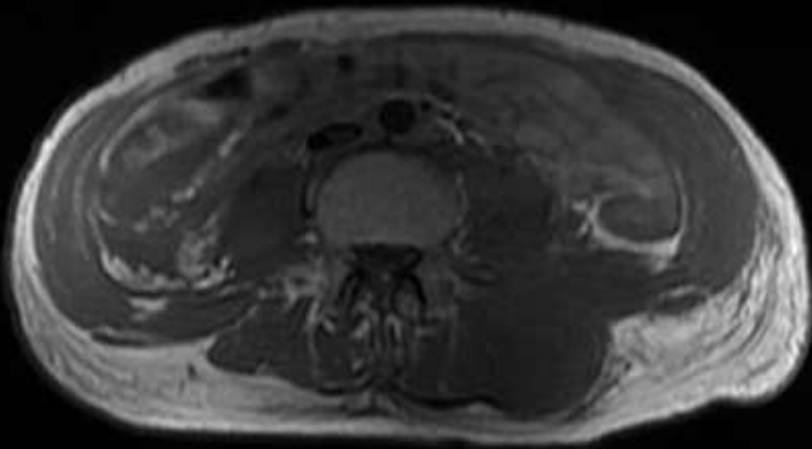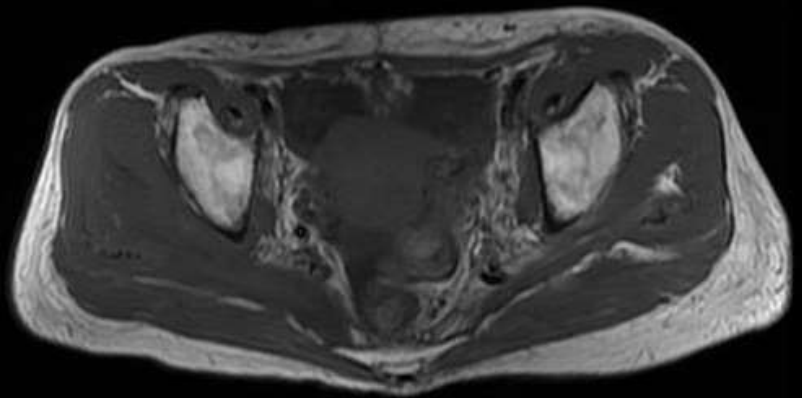

造影T1WI

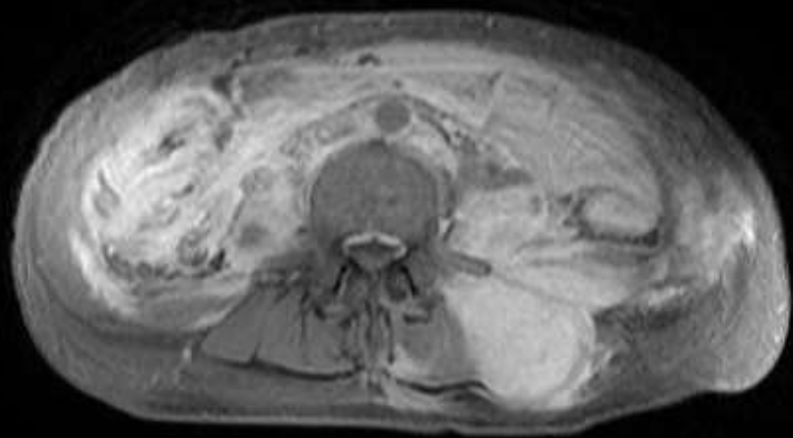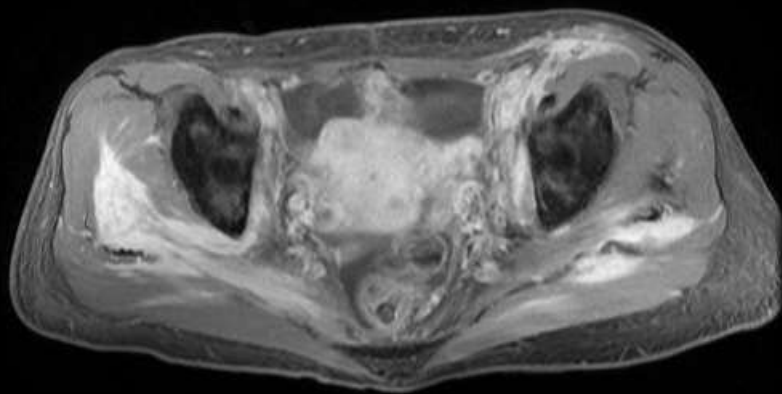

DWI

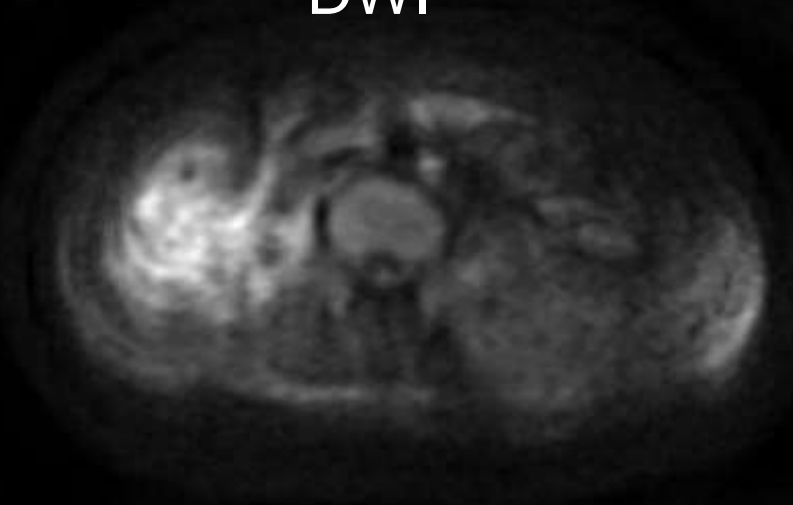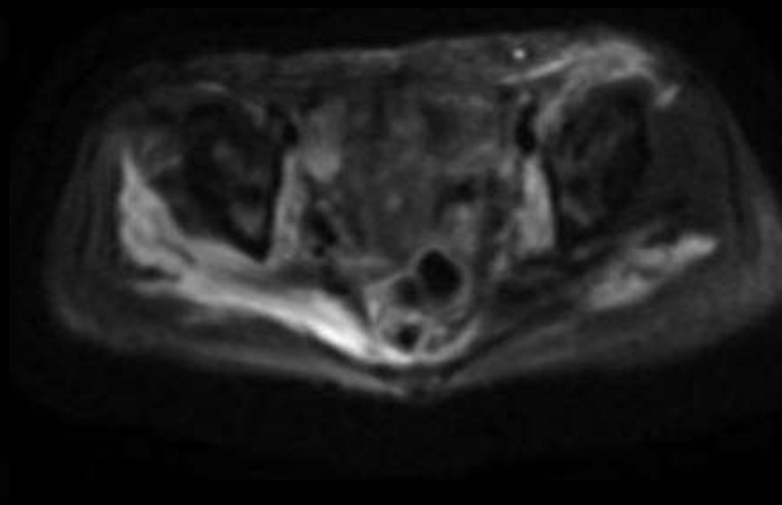

# Gallium scintigraphy

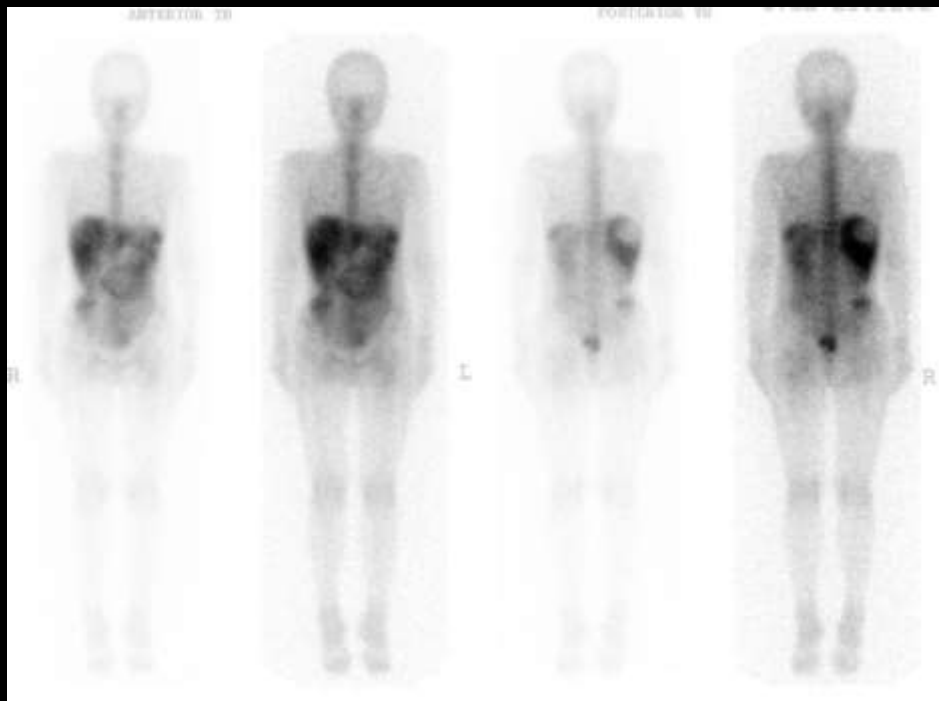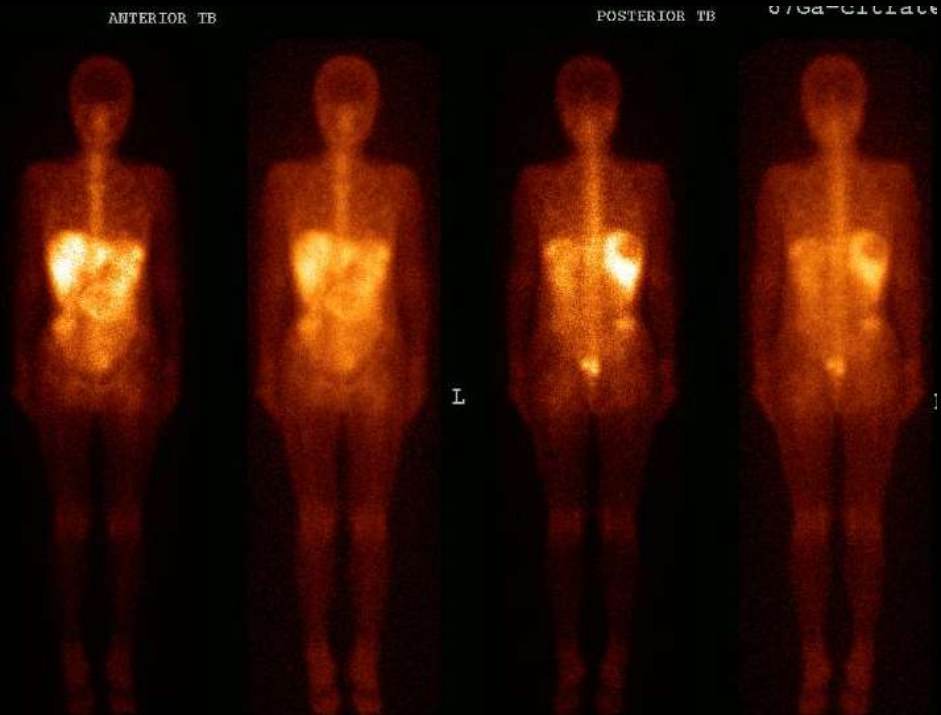

# SPECT/CT fusion images

