

初診時CT

単純

動脈優位相

門脈優位相

平衡相

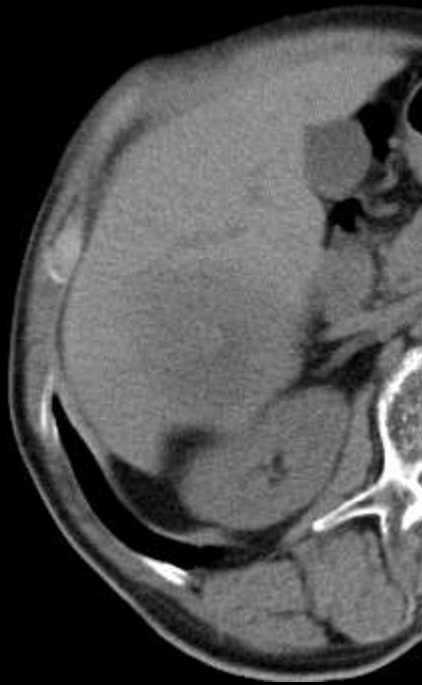

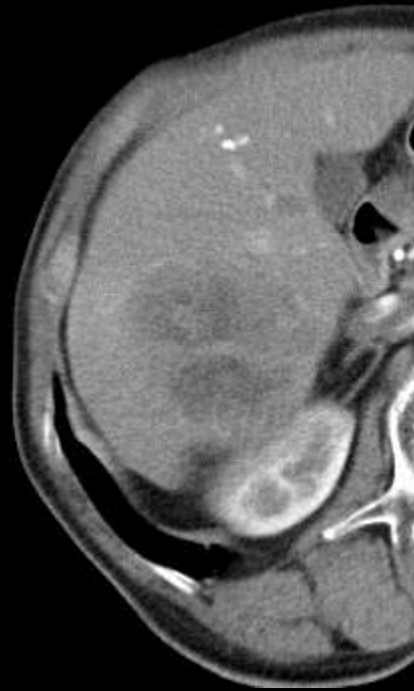

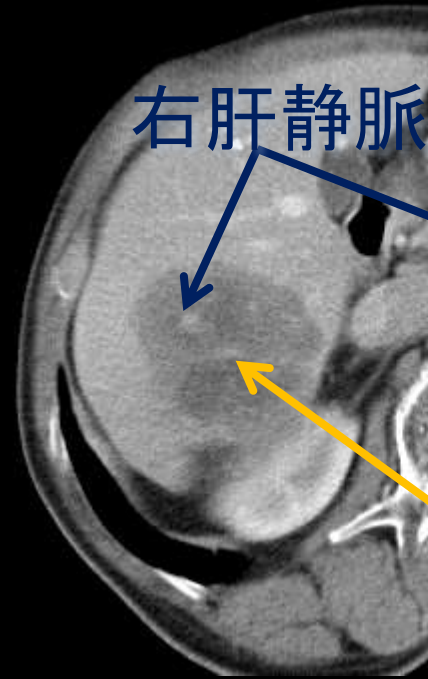

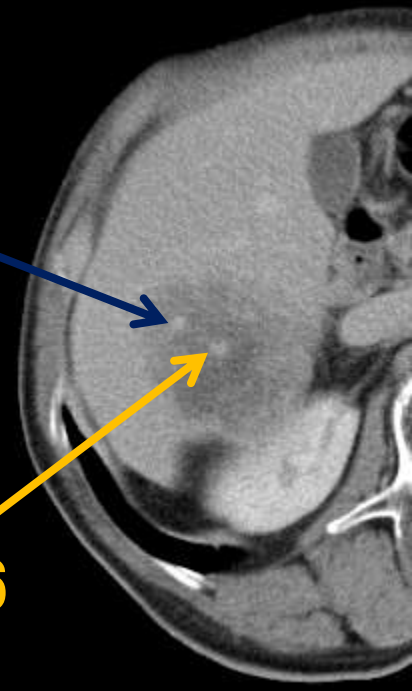

CTAP 冠状断

腹側



背側



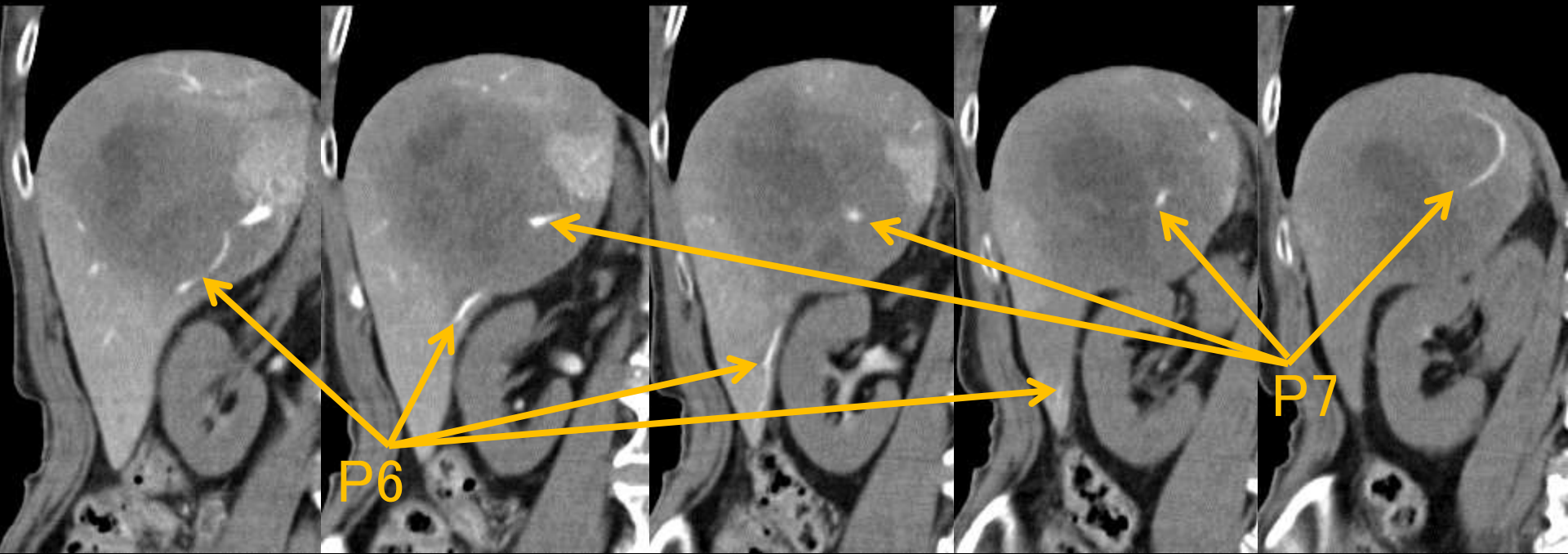

CHA造影



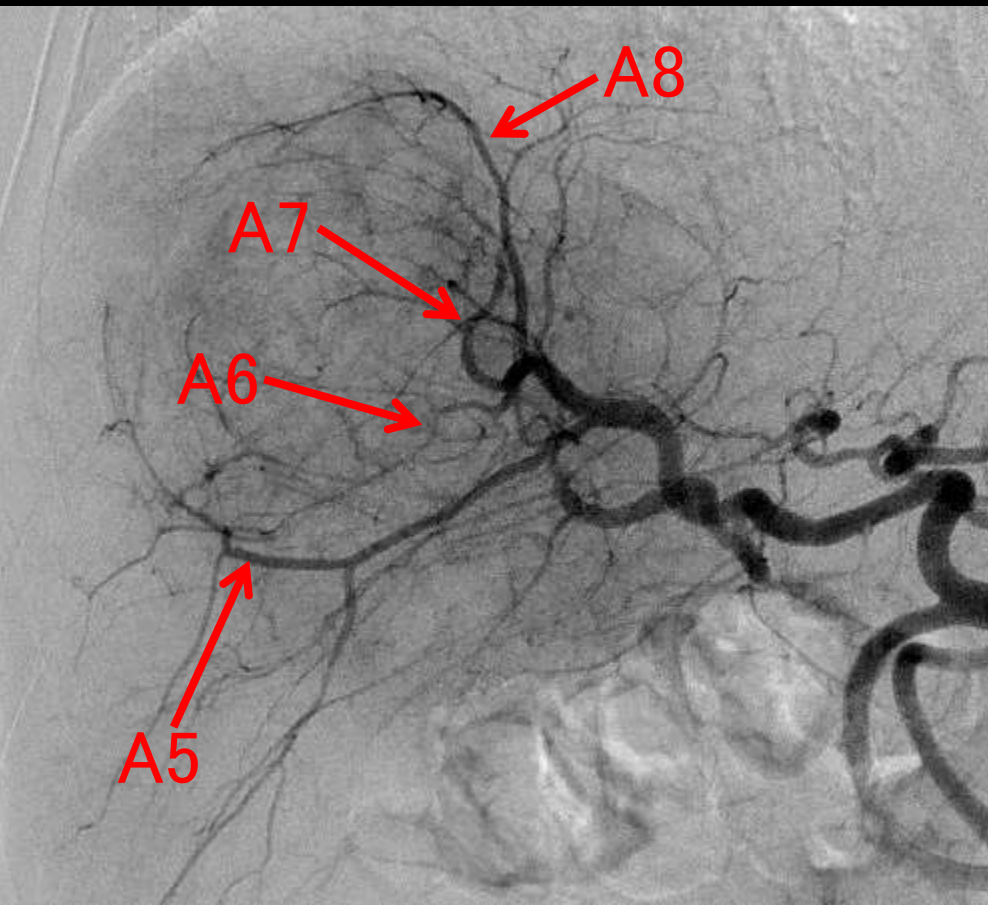

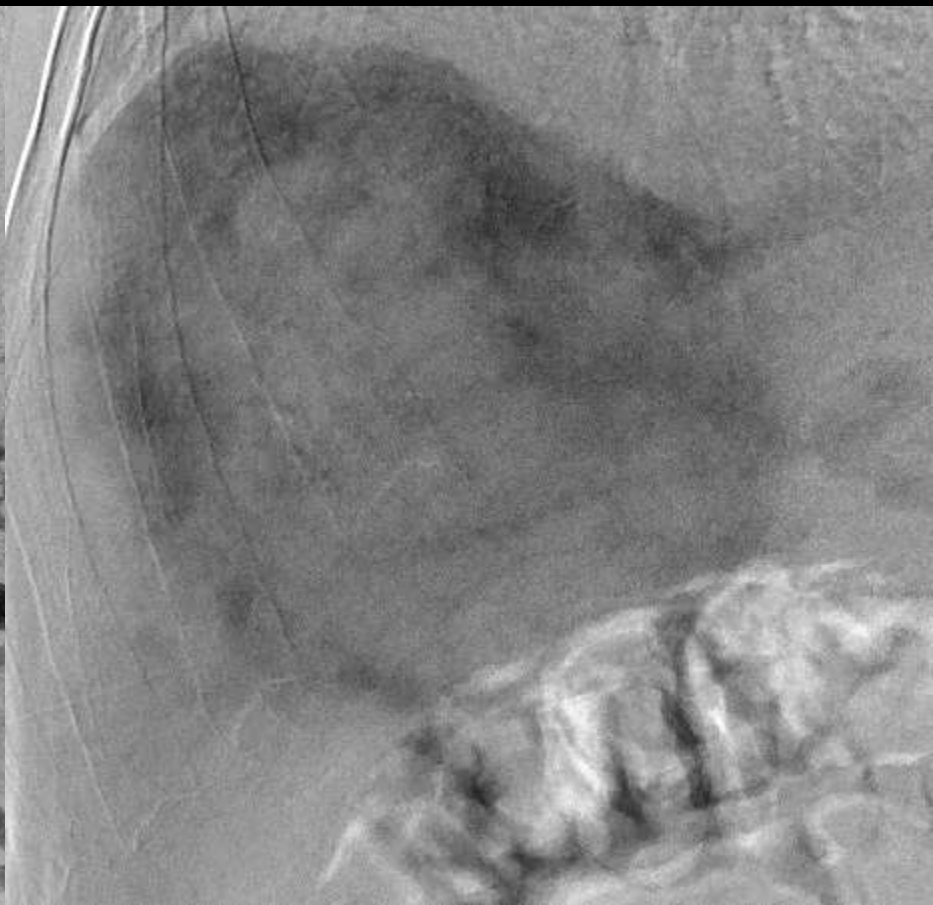

T1WI



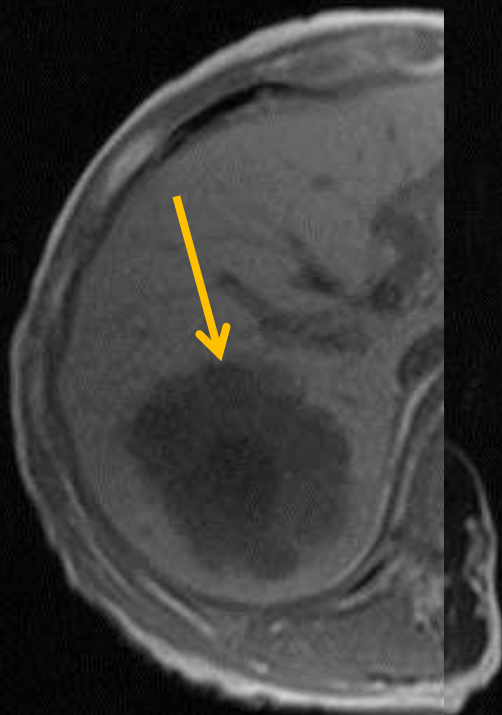

T2WI



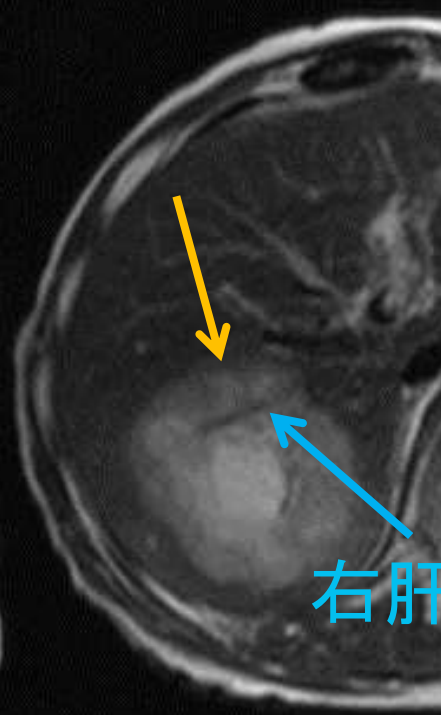

DWI



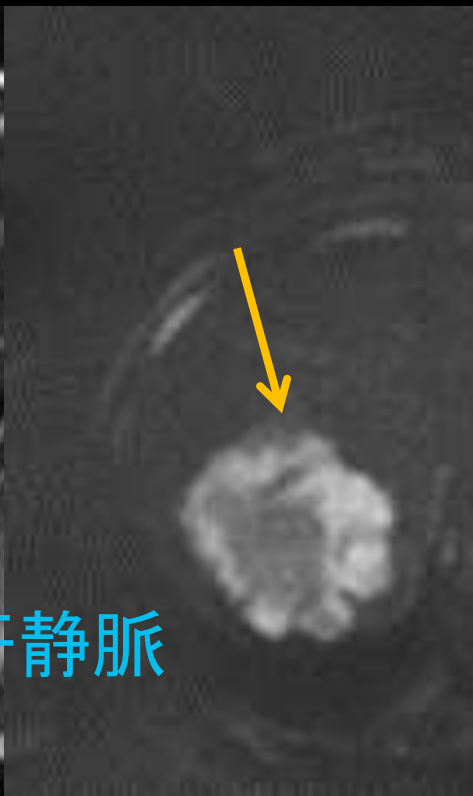

ADCmap



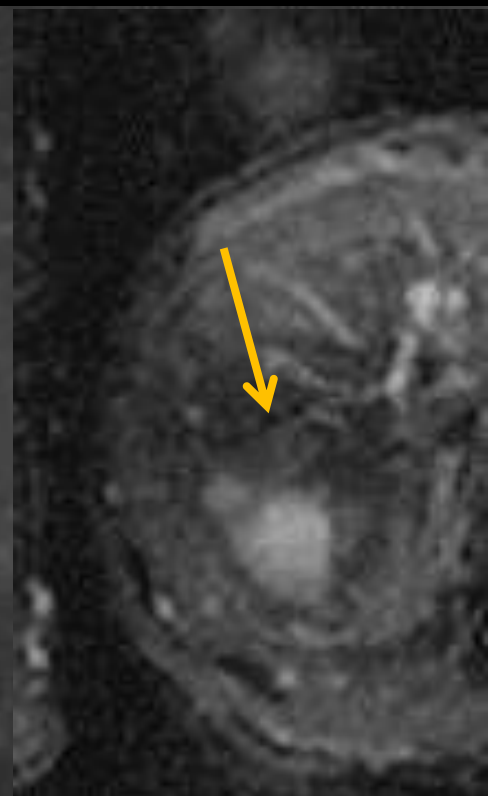

右肝静脈

摘出標本：マクロ剖面像

脾実質



弱拡大



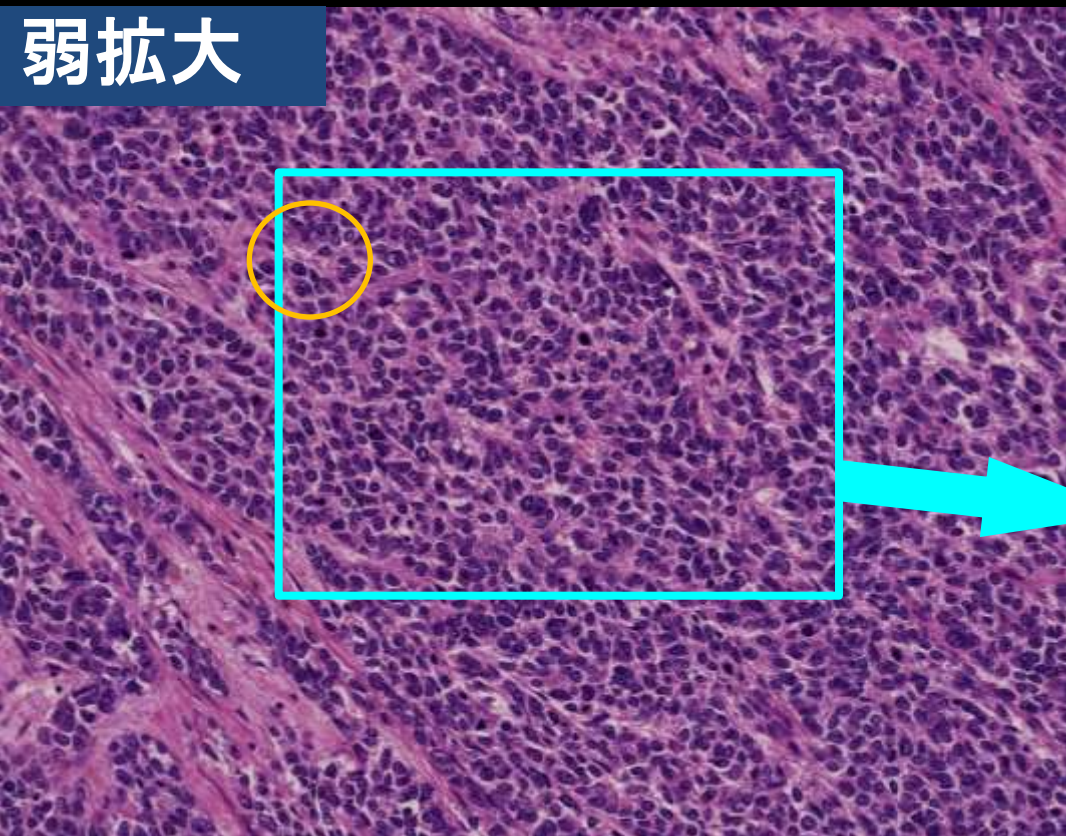

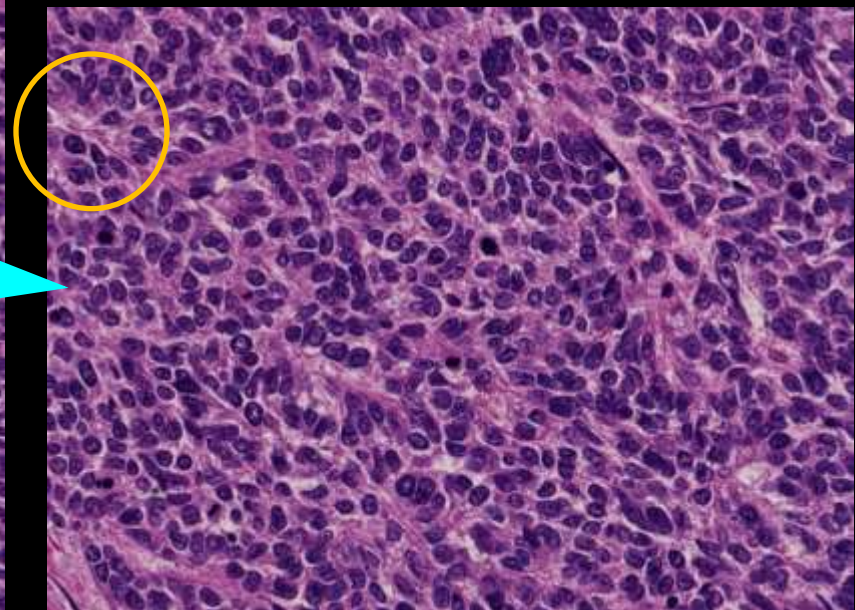

免疫(AE)染色



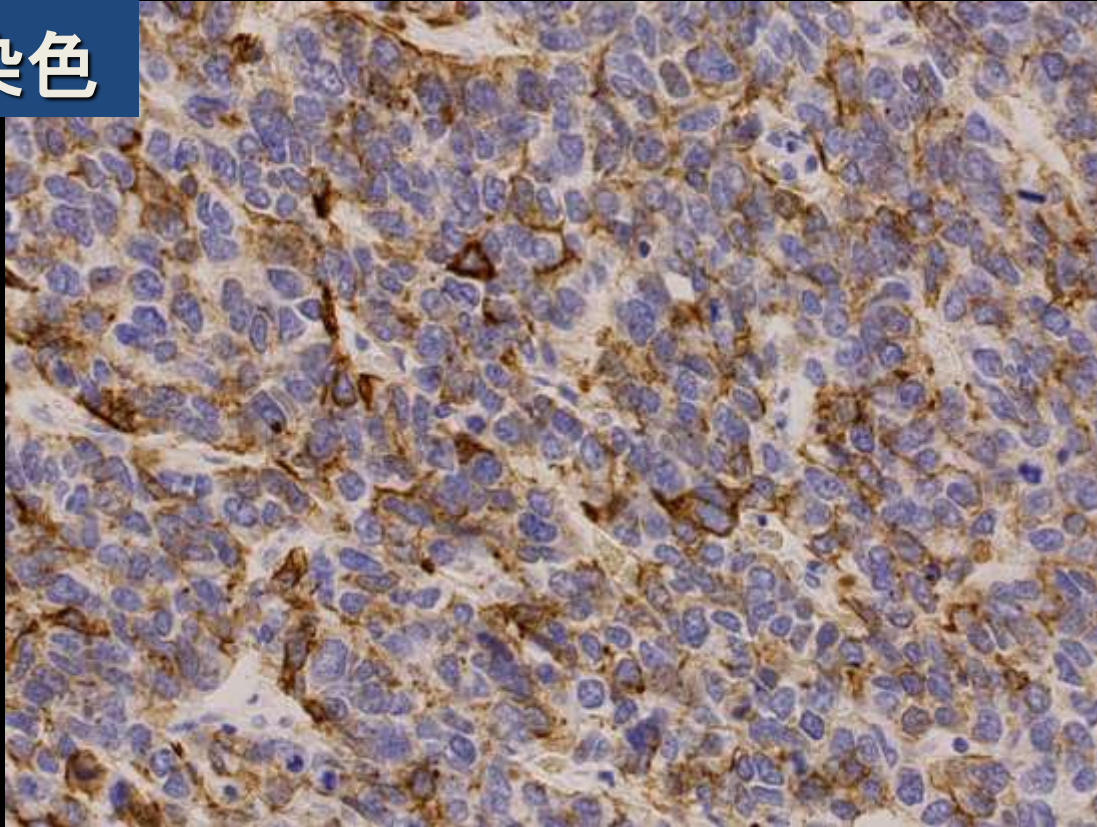

免疫(Ki-67)染色

