

初診後9ヶ月

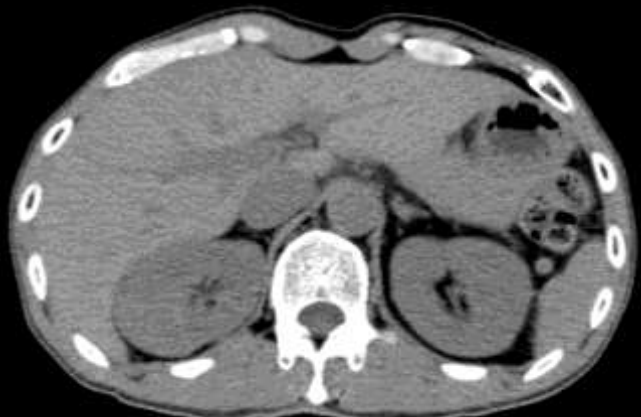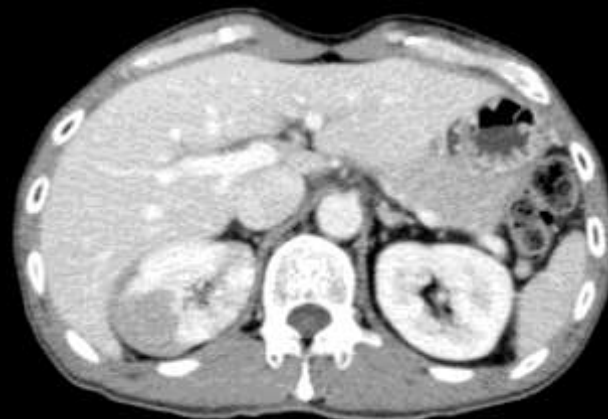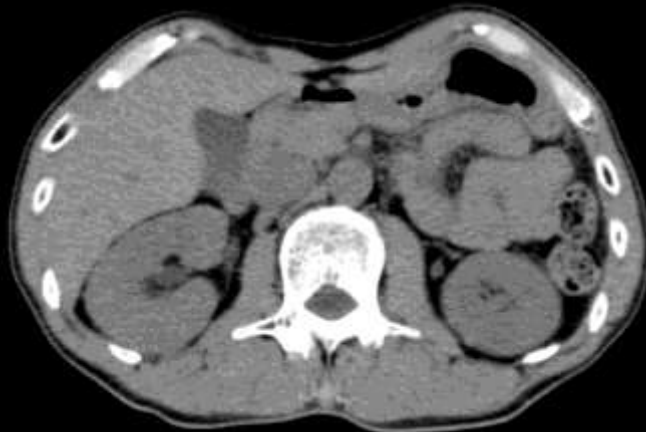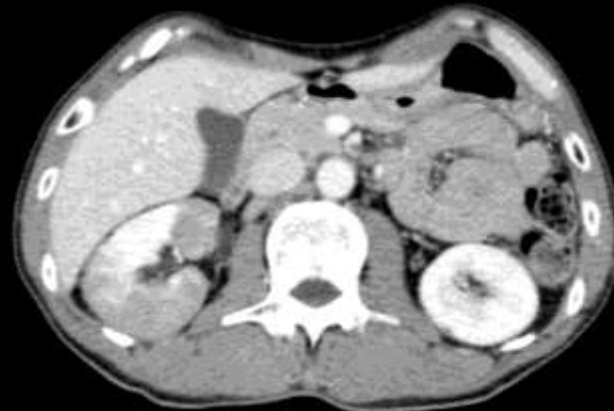

単純CT

造影CT
造影剤注入後
100sec

初診後9.5ヶ月

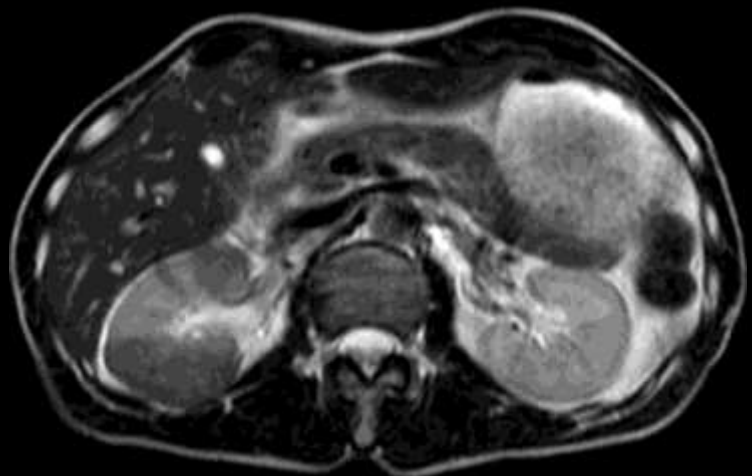

T2WI

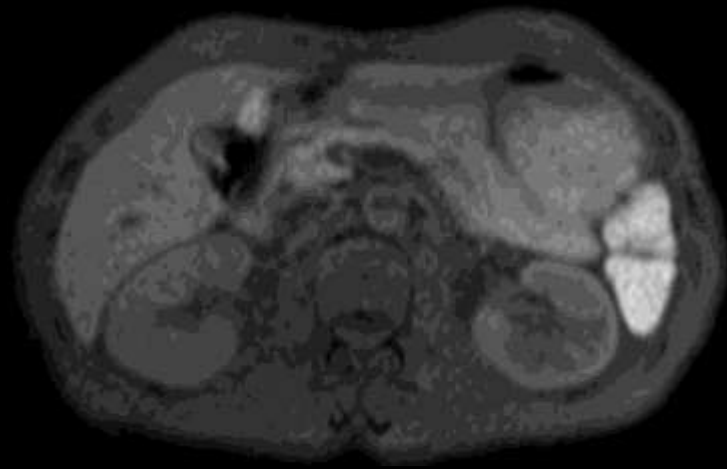

T1WI 脂肪抑制

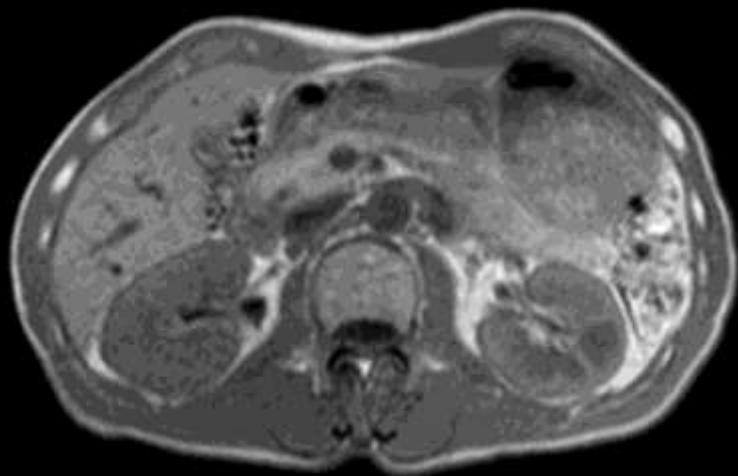

T1WI in phase

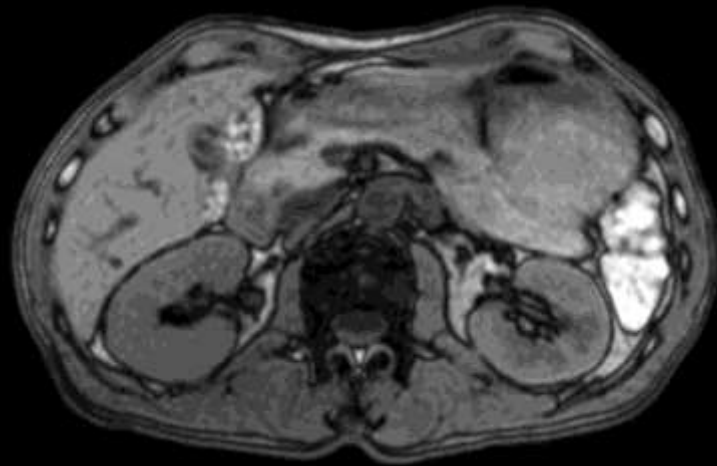

T1WI opposed phase

初診後9.5ヶ月

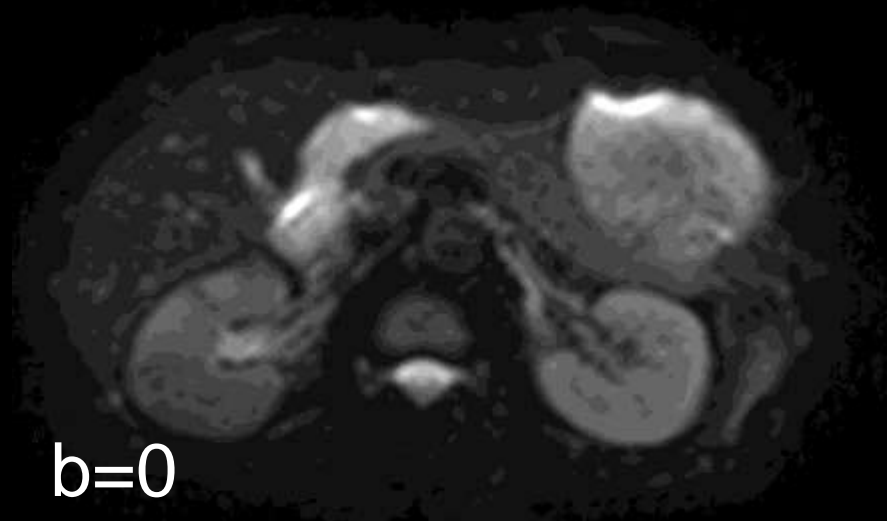

b=0

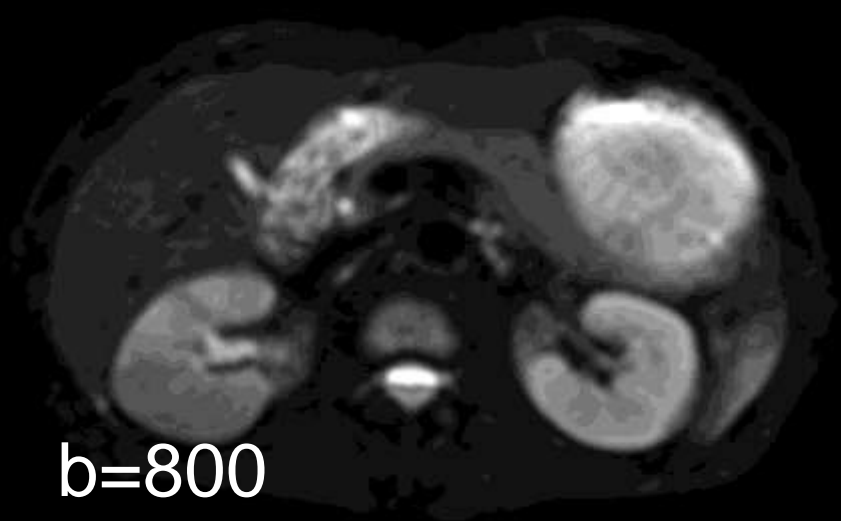

b=800

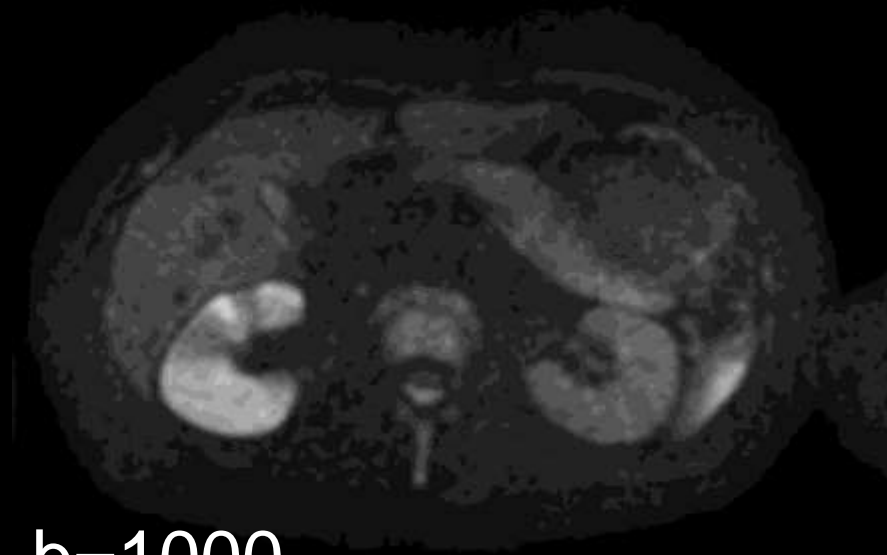

b=1000

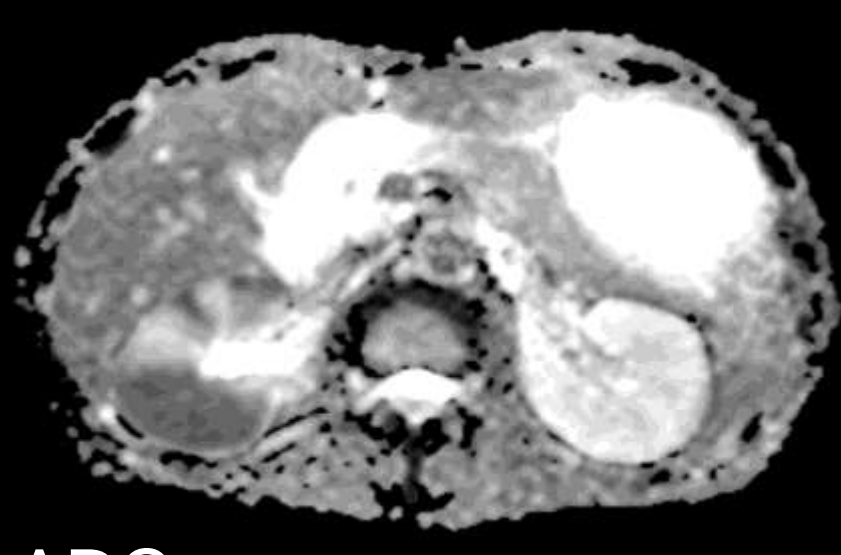

ADC map

初診後 15ヶ月

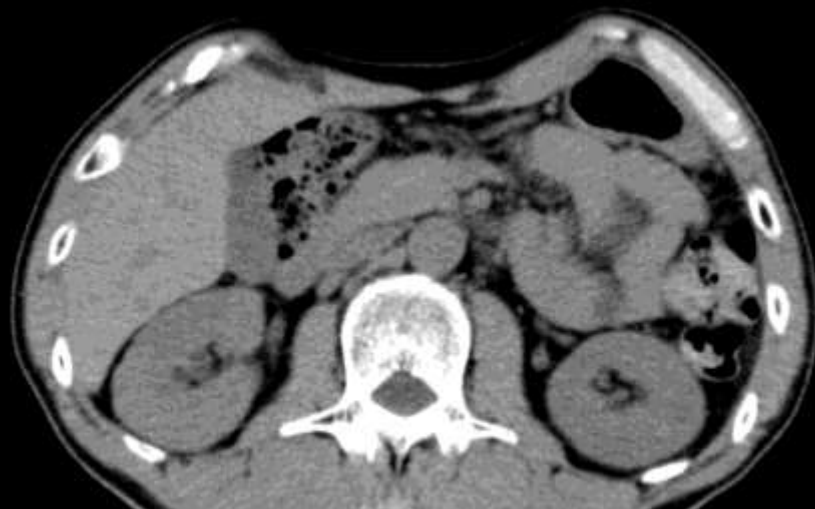

単純CT

早期相
40sec

遅延相
100sec

