

• 胸部単純写真(臥位)

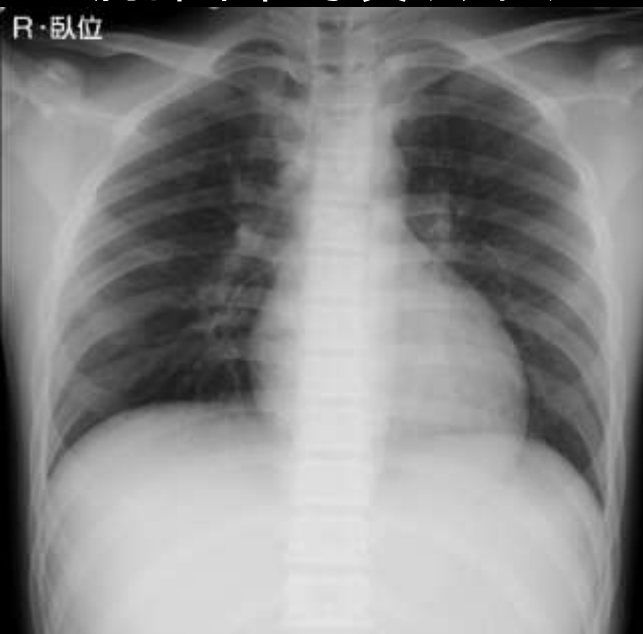

• T2WI

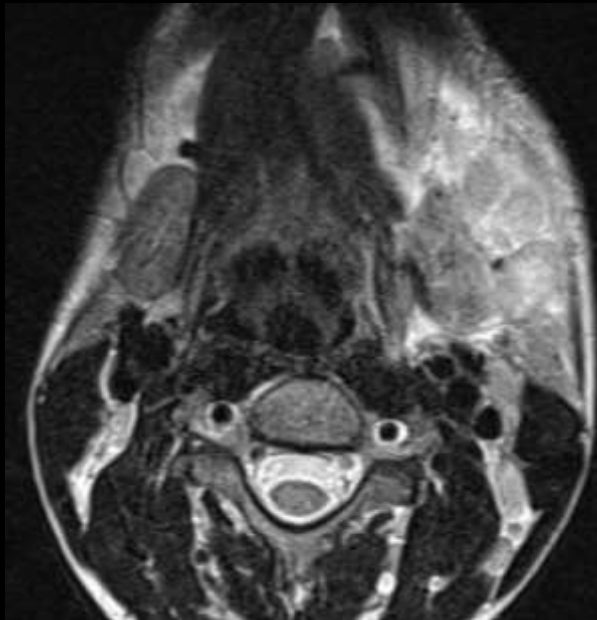

• T1WI

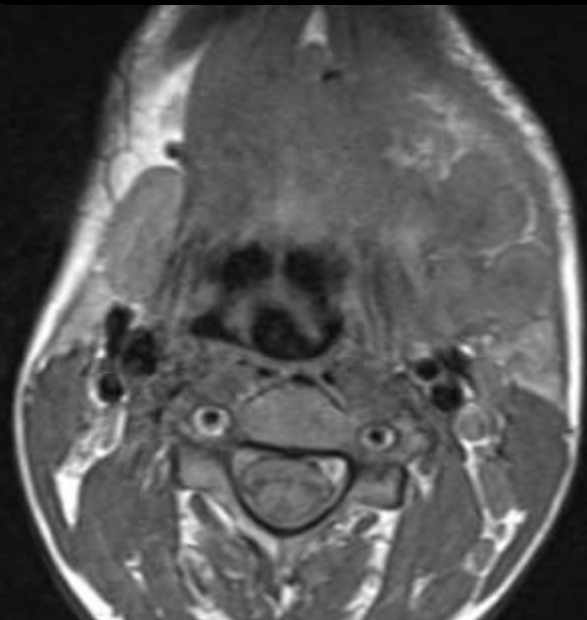

• 脂肪抑制T2WI

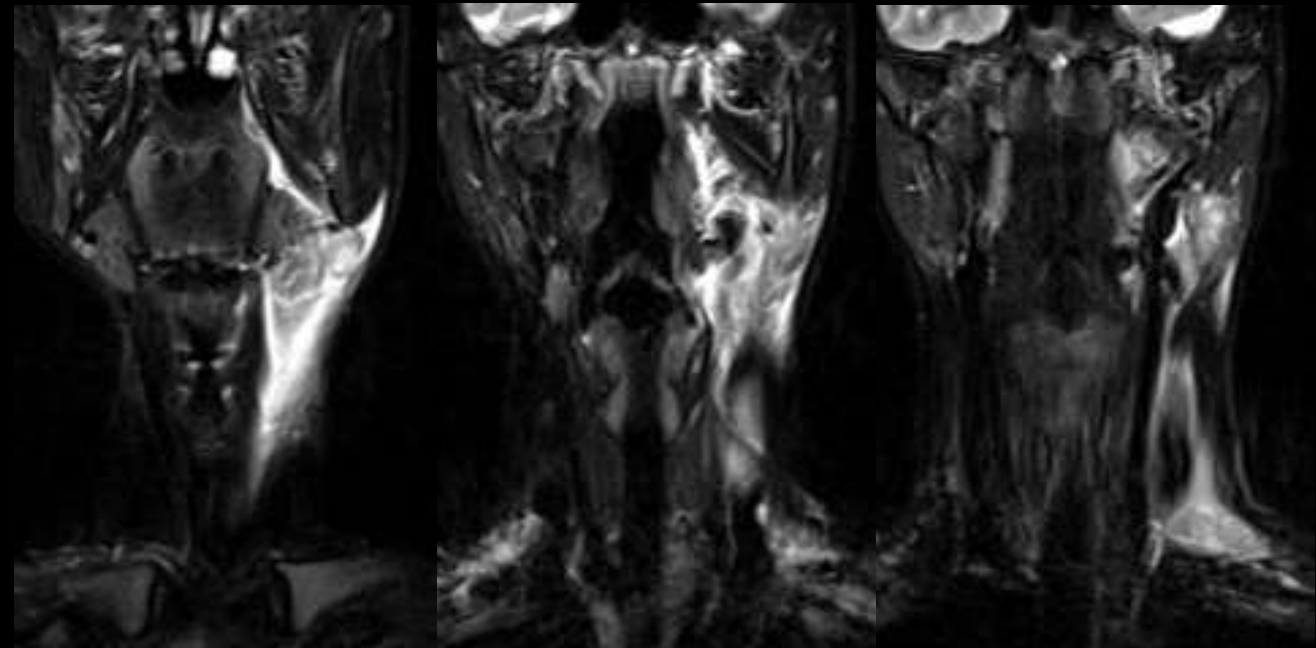

Gd-T1WI(横像)

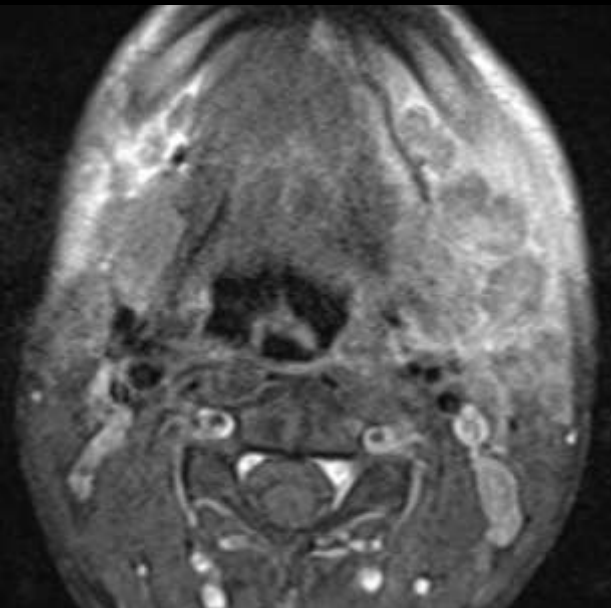

Gd-T1WI(冠状断)

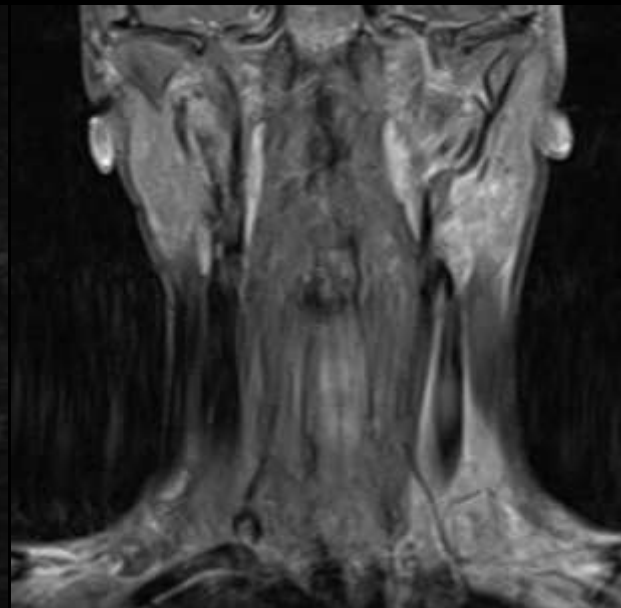

* 脂肪抑制を併用しましたが、
歯科治療中であり、口腔底～
顎下領域の脂肪信号が低下し
ていません。

• Gd-T1WI

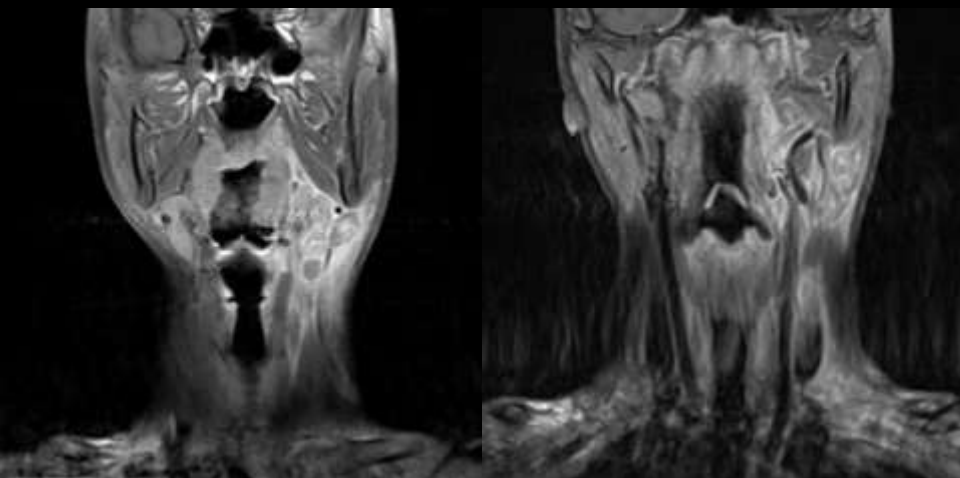

• DWI(b=1000)

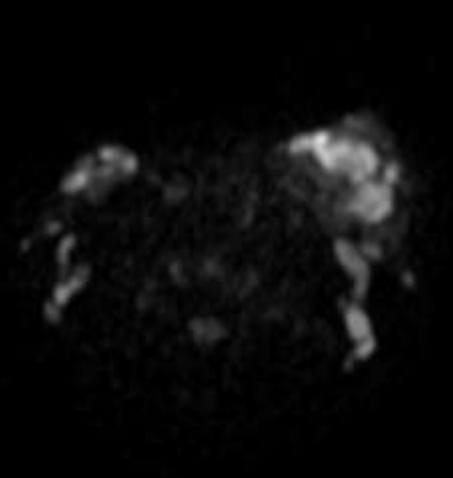

• ADC

