



造影CT

初回

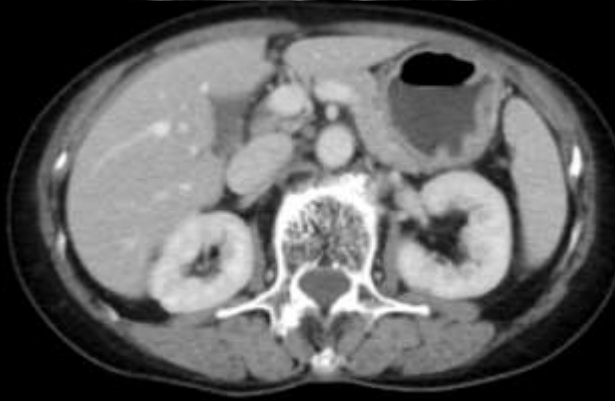

US

B-mode

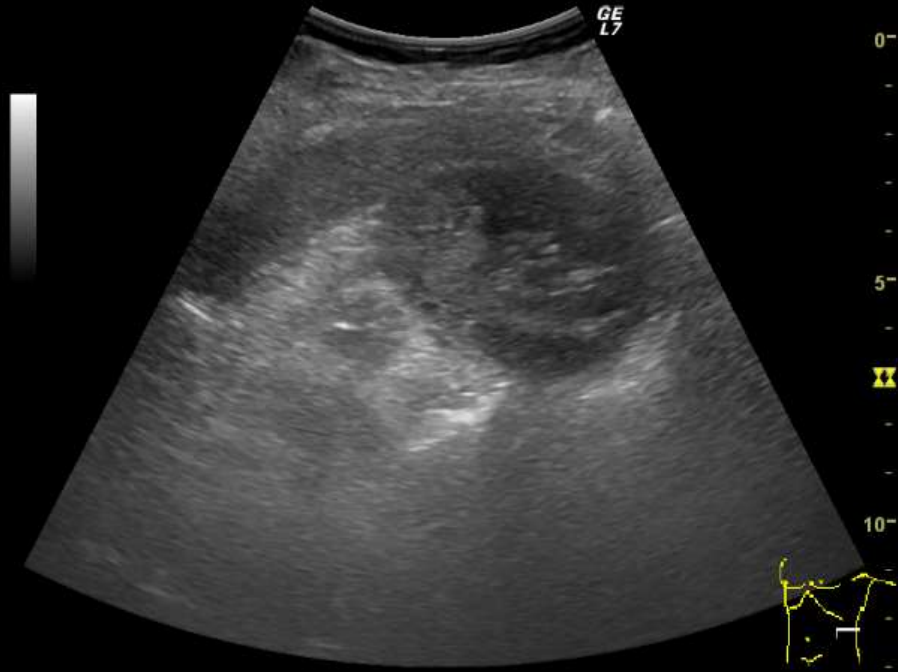

Doppler

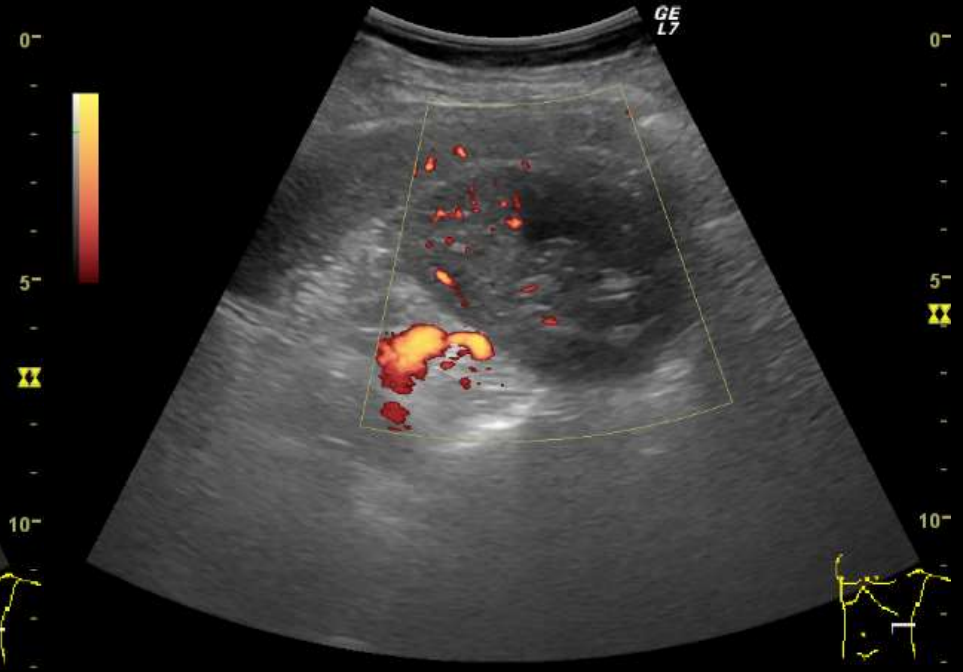

fs-T1WI

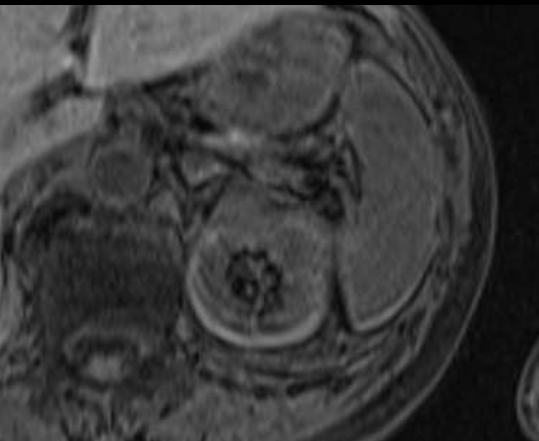

T2WI

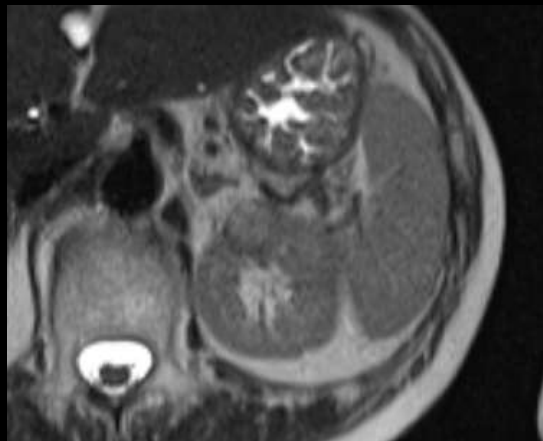

dixon in-phase

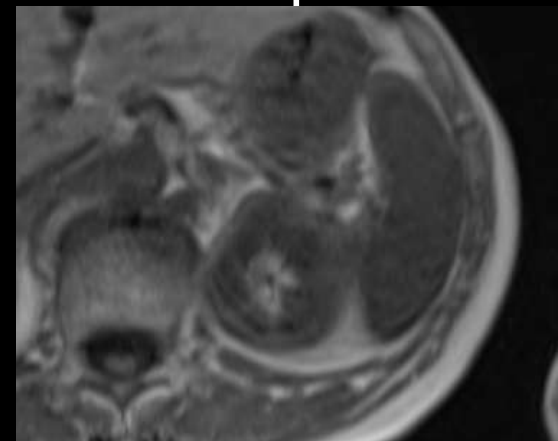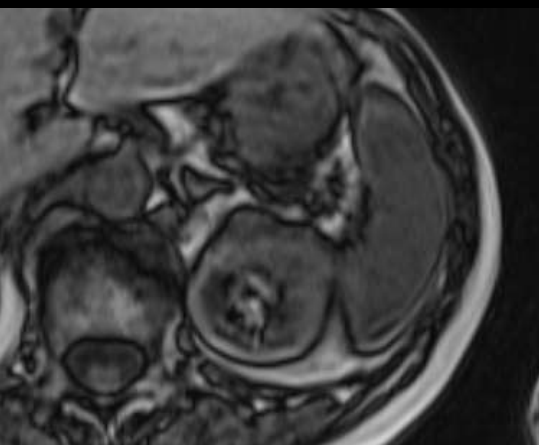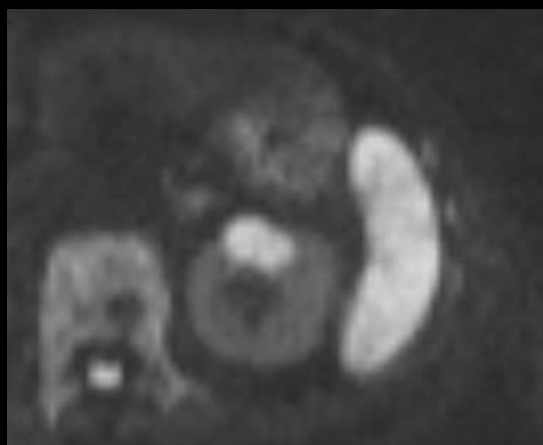

dixon opposed-  
phase

DWI (b=1000)

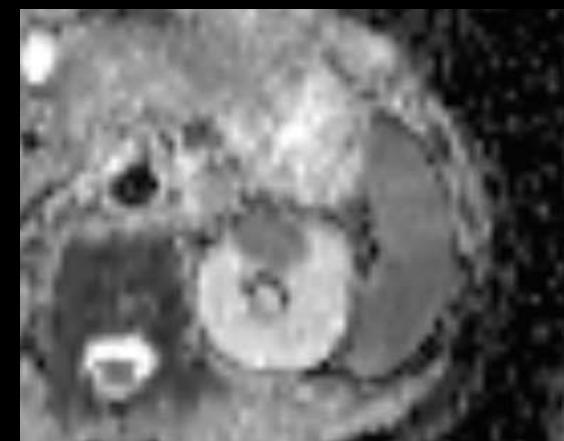

ADC map  
MRI

dynamic MRI

pre

30s

60s

90s

240s

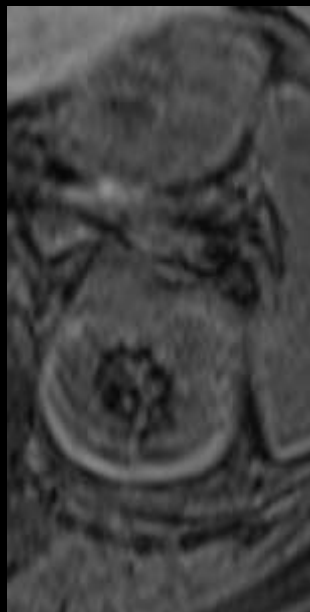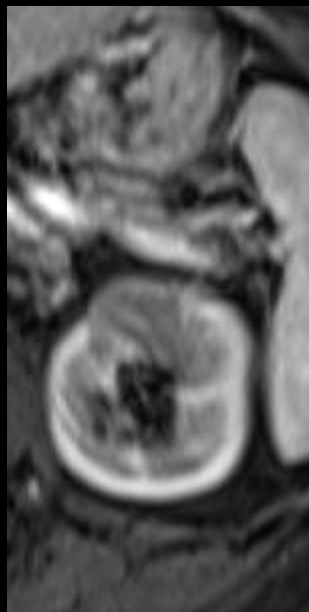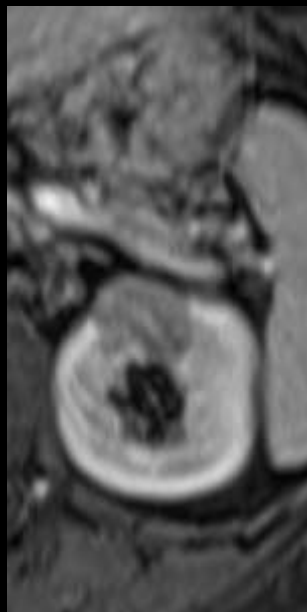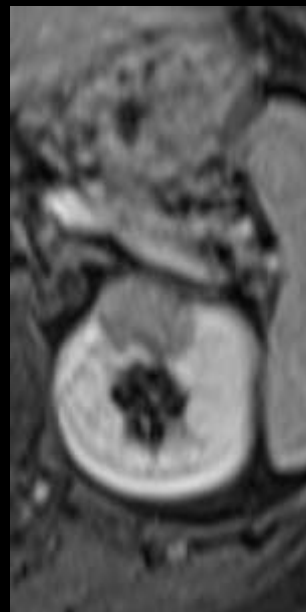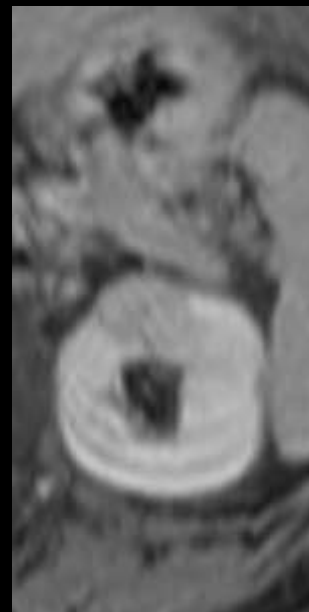

pre

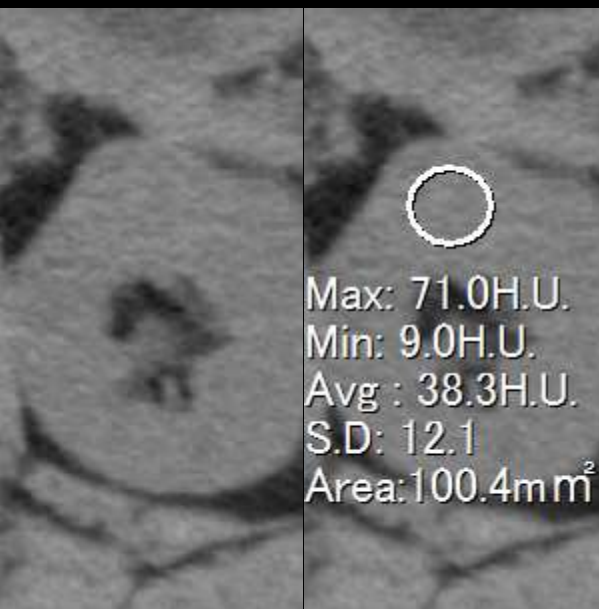

30s

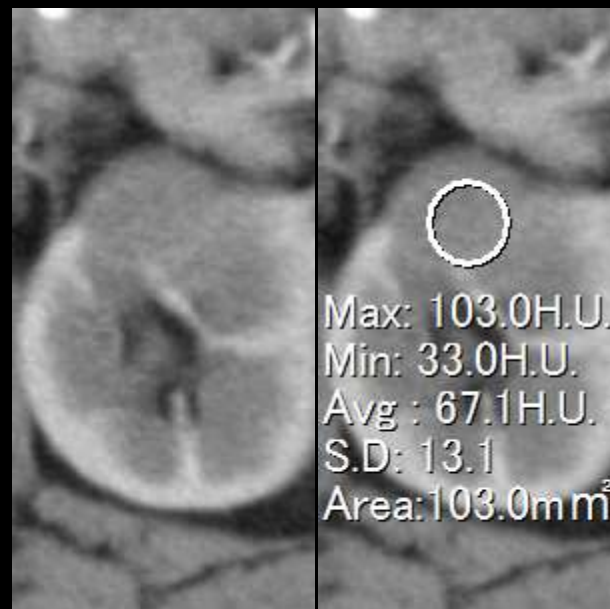

60s

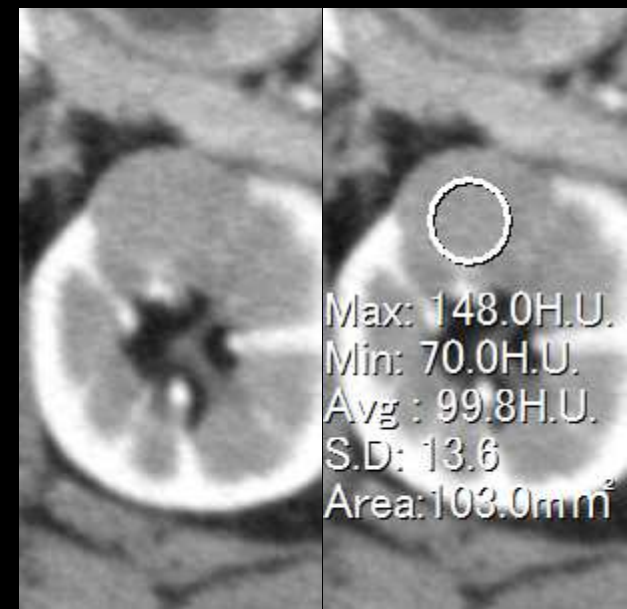

180s

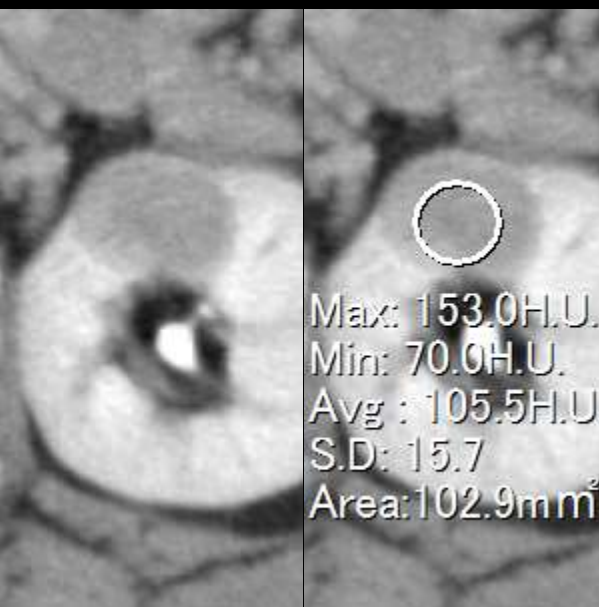

ダイナミックCT  
5か月後

# 造影CT

初回

5か月後

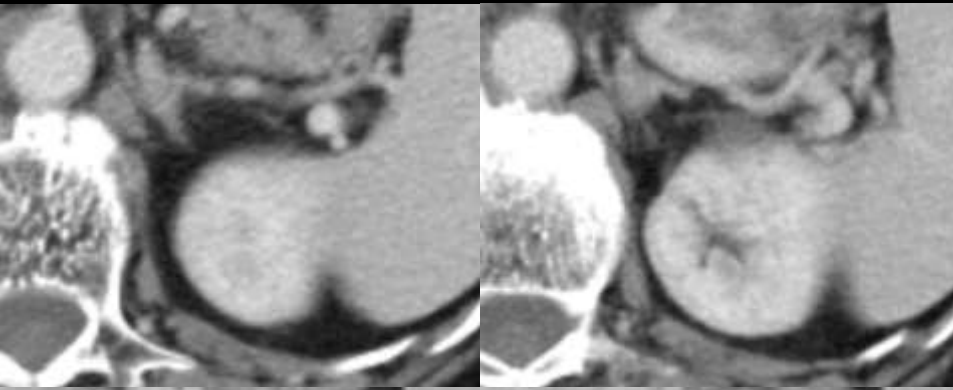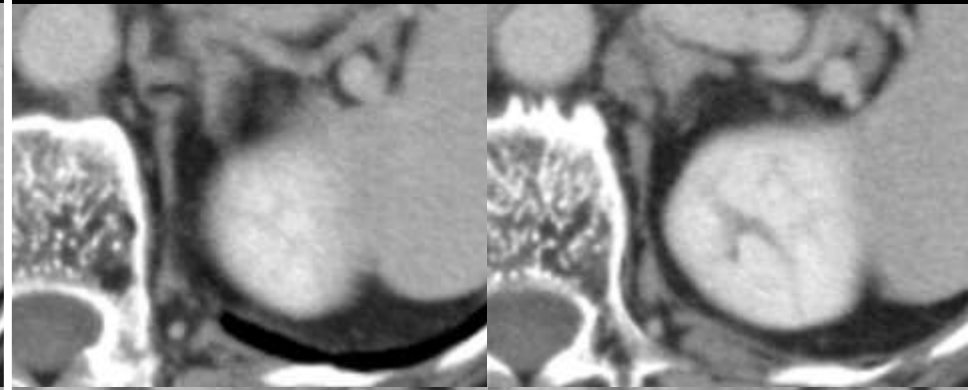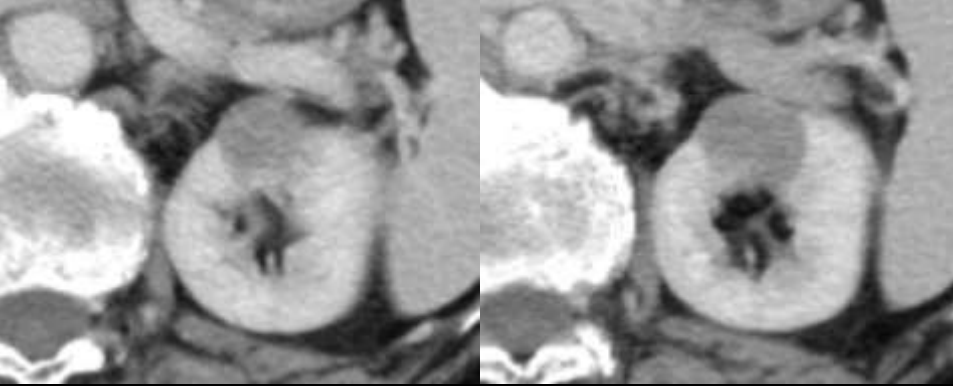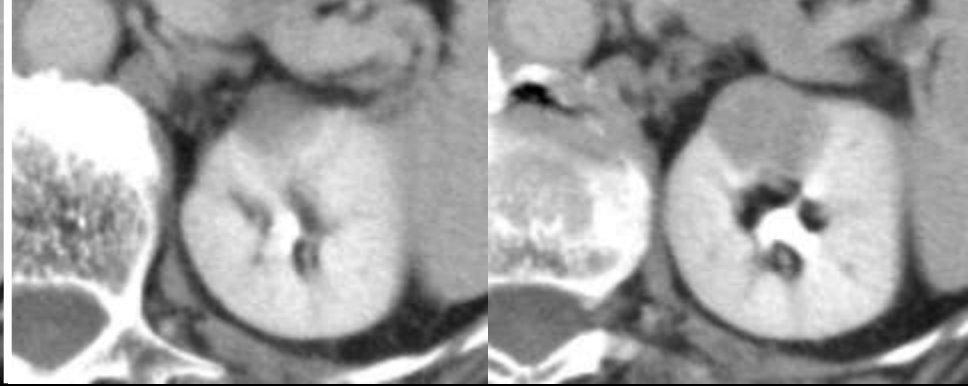



# 造影CT

初回

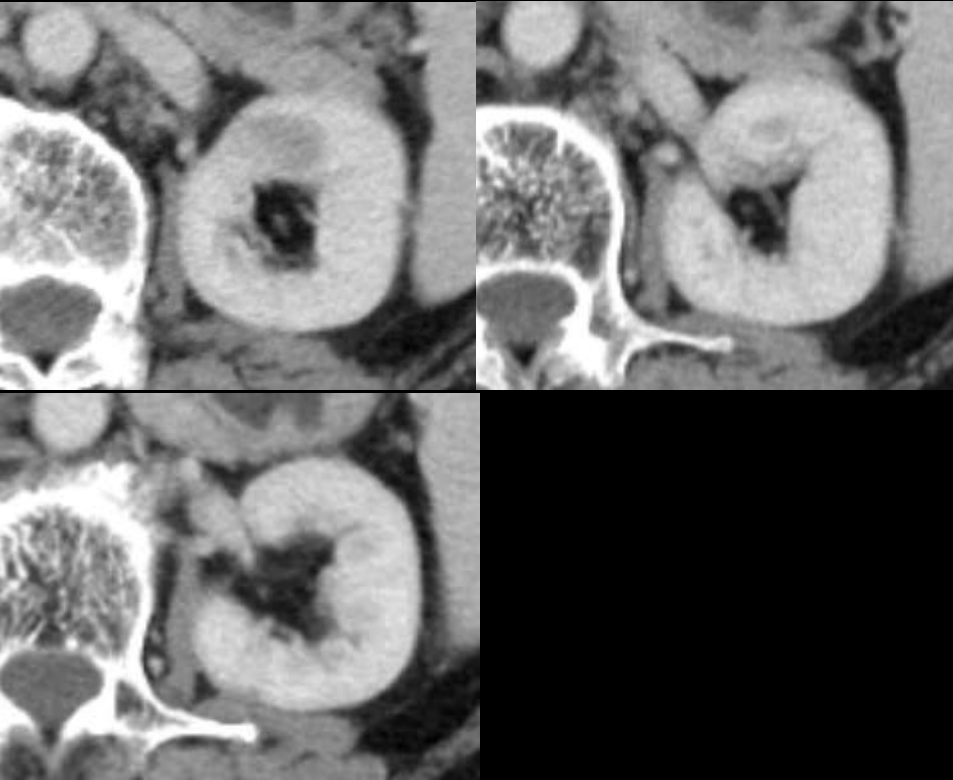

5か月後

