

(初診1週間後)

単純CT

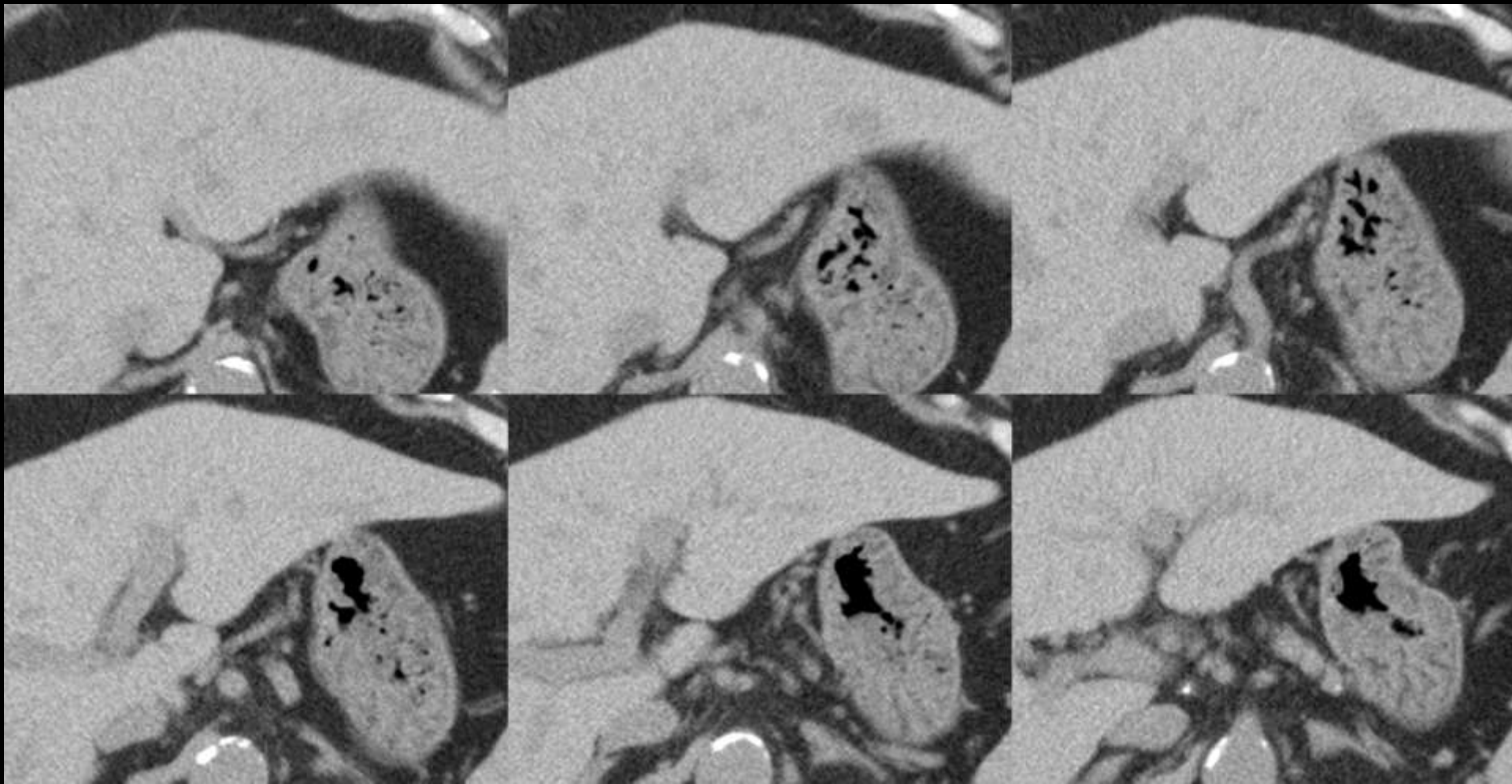

# dynamic CT 動脈優位相

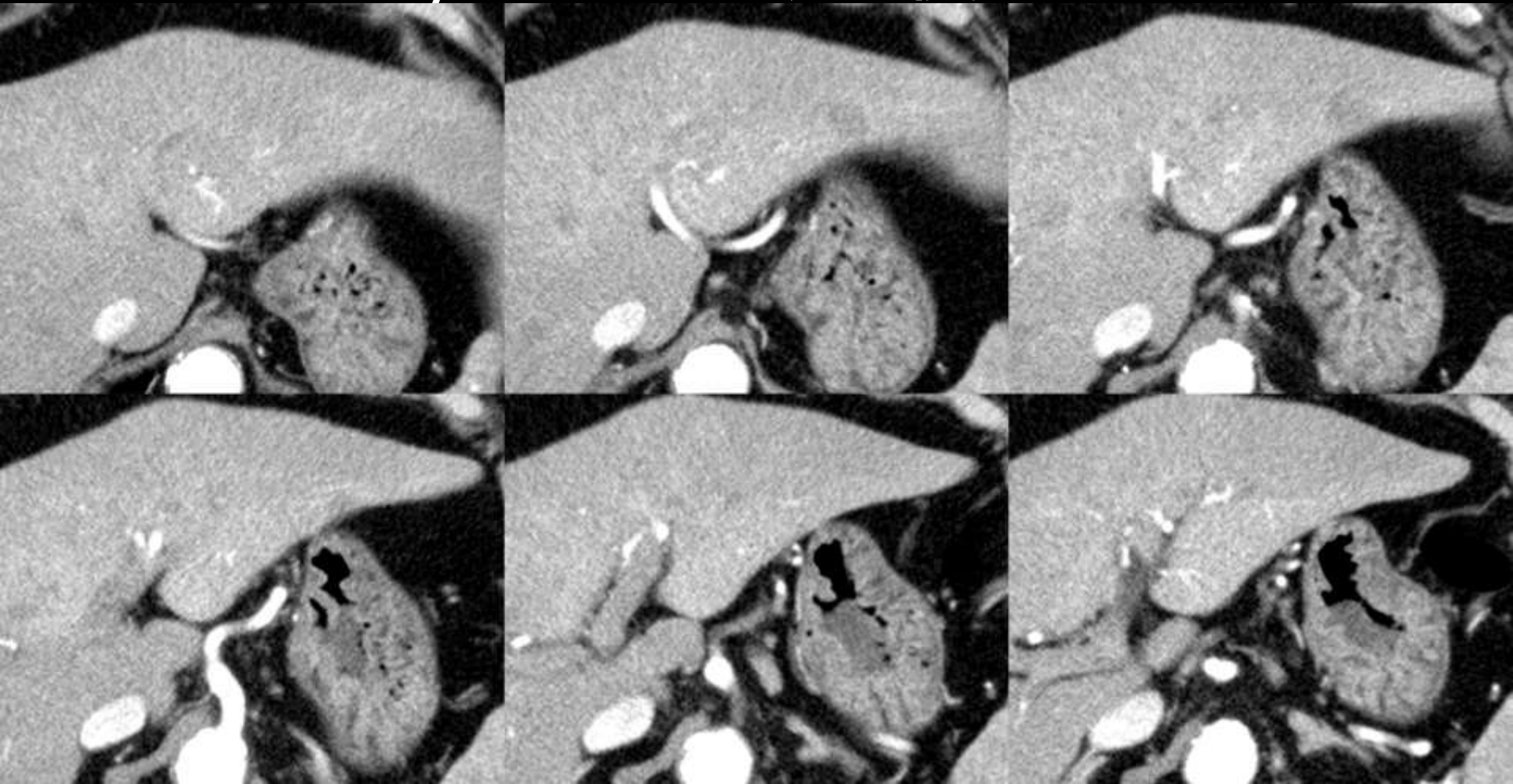

# dynamic CT 門脈相

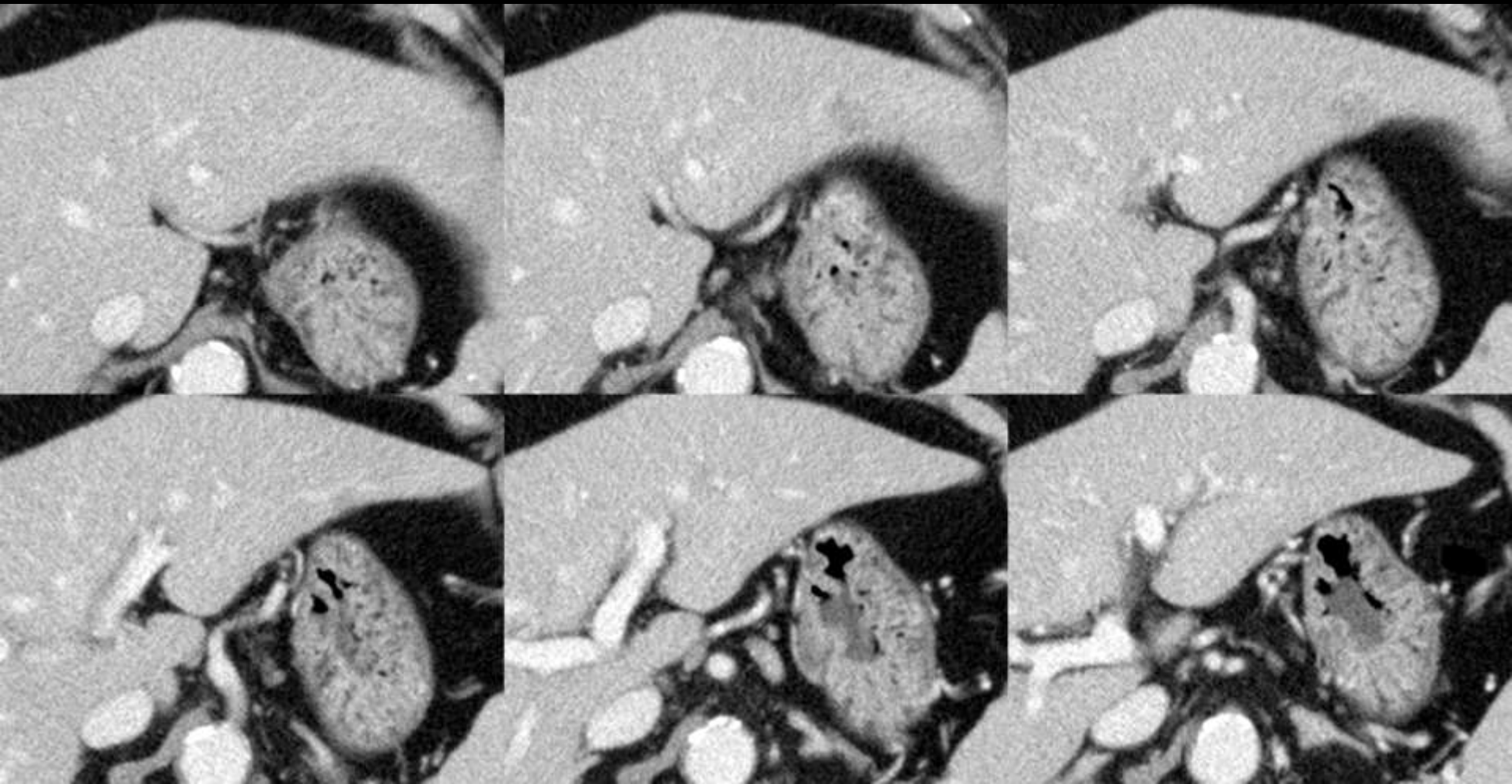

dynamic CT 平衡相(3分後)

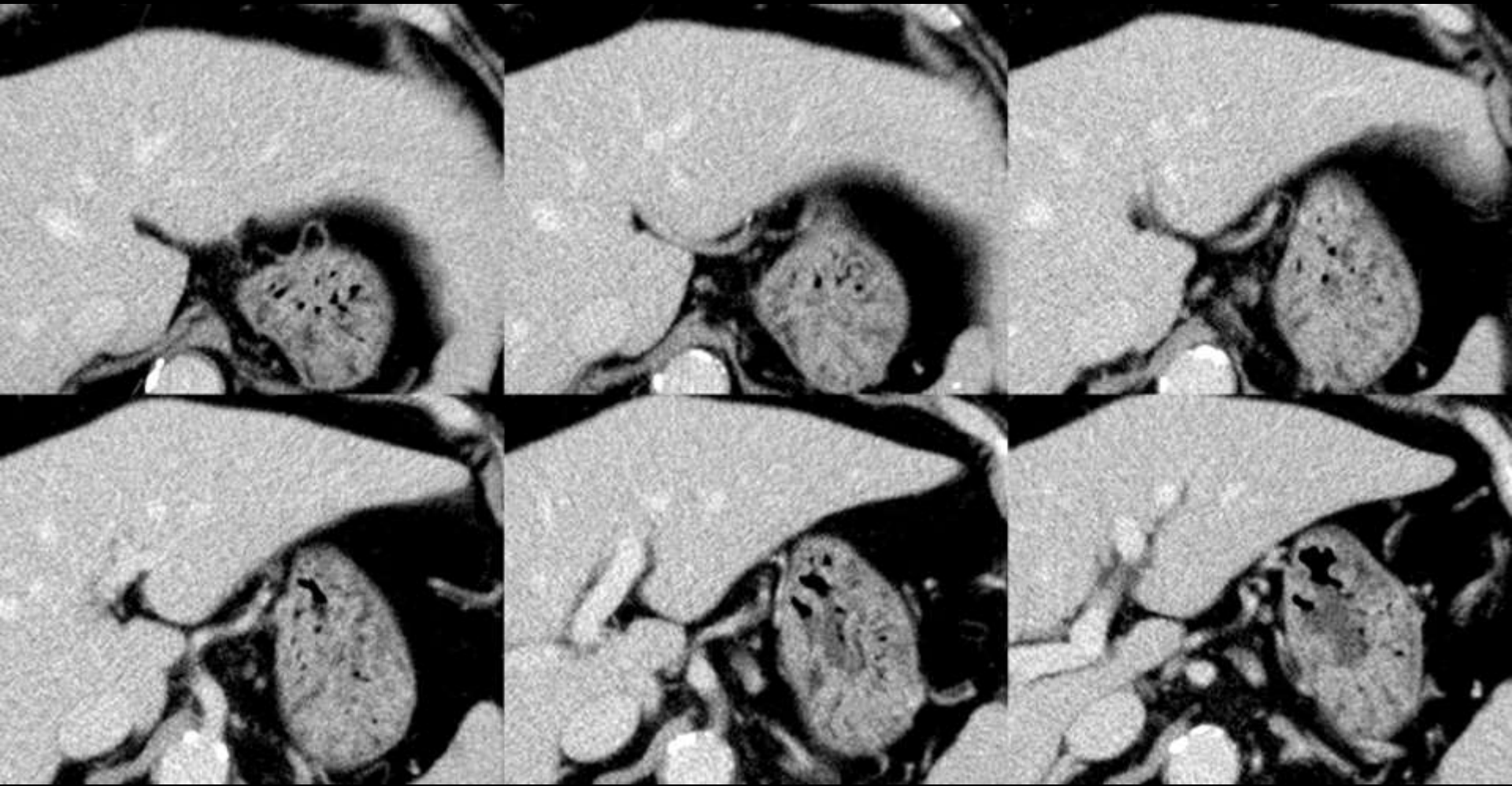

(初診3週間後)

MRI fsT2WI

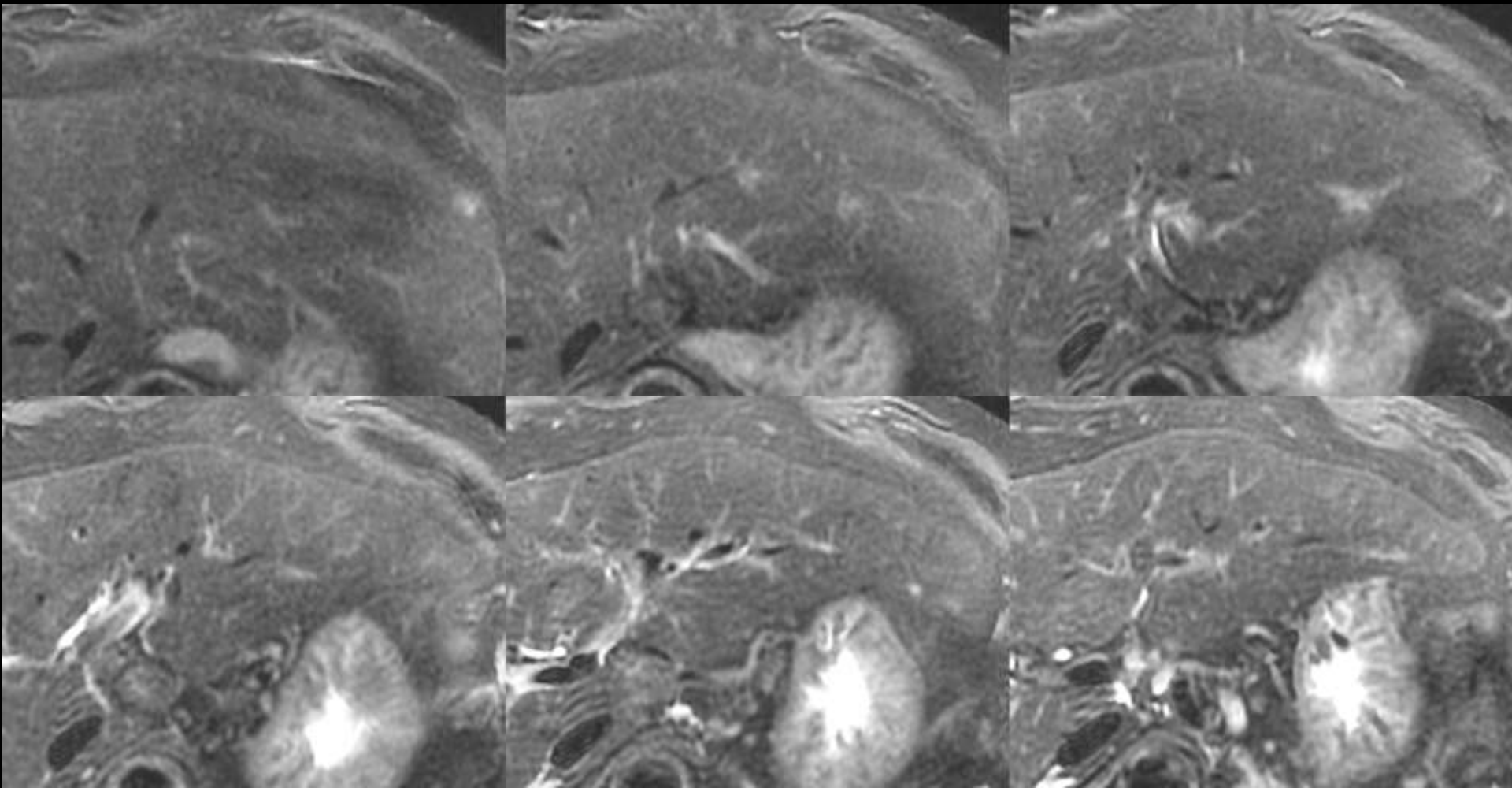

# MRI fsT1WI

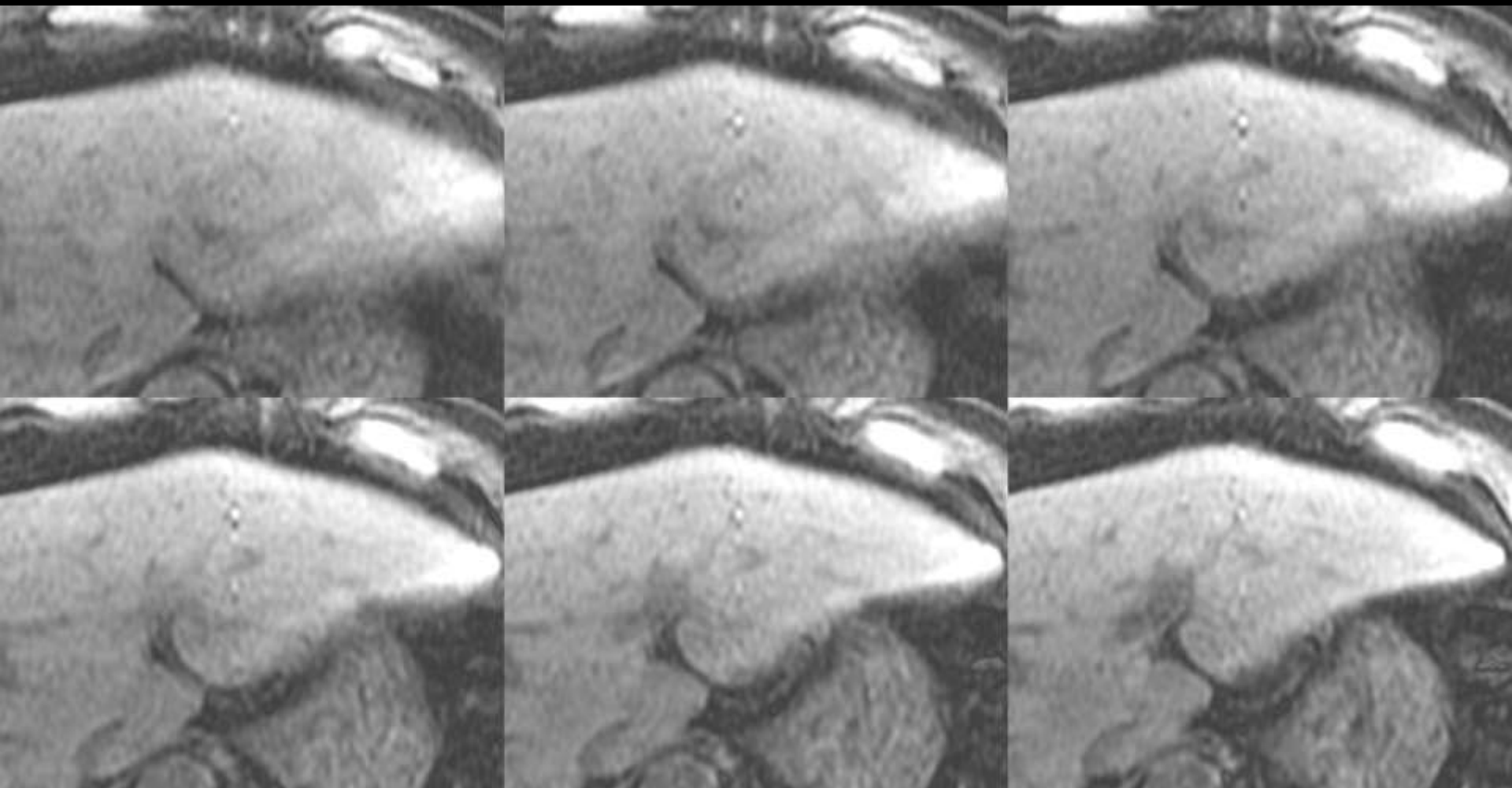

# MRI DIXON法T1WI

in phase

opposed phase

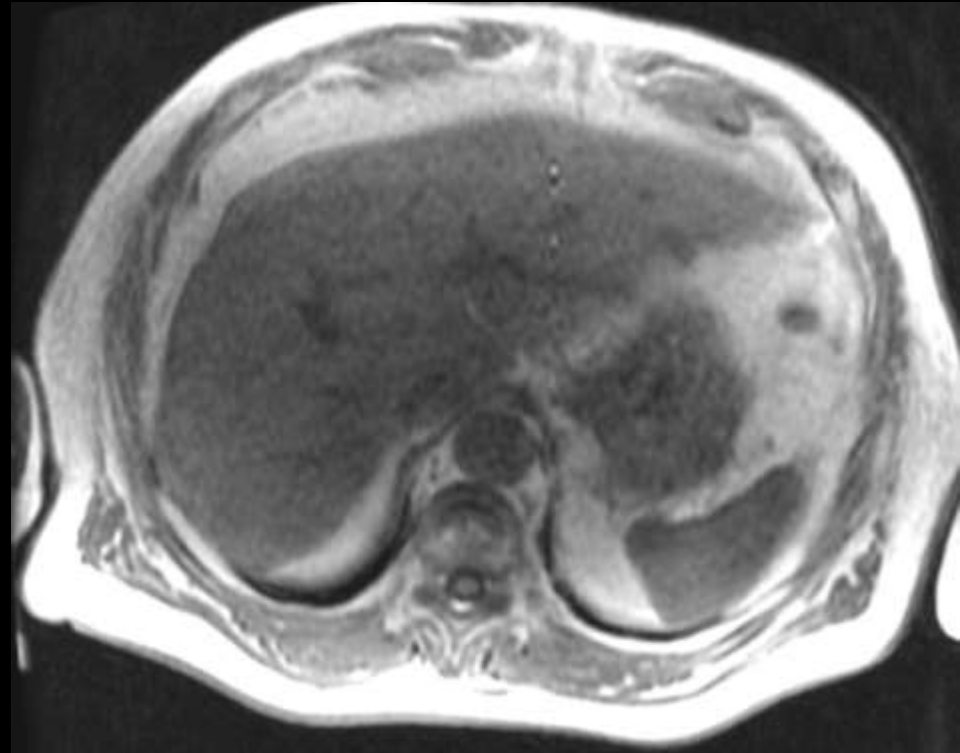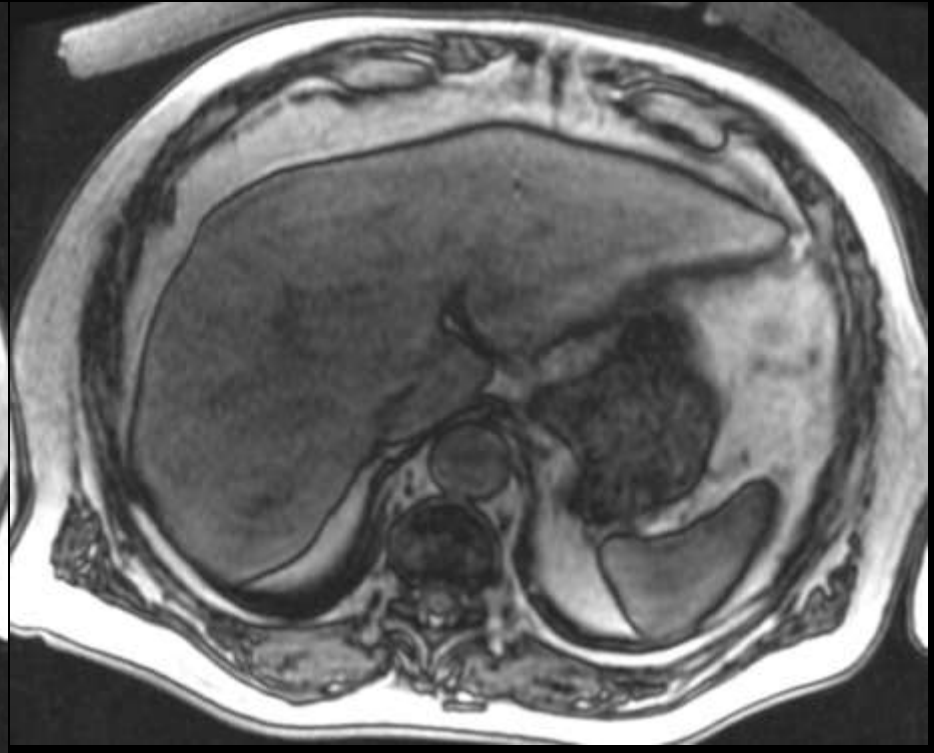

# MRI DWI (b = 800 s/mm<sup>2</sup>)

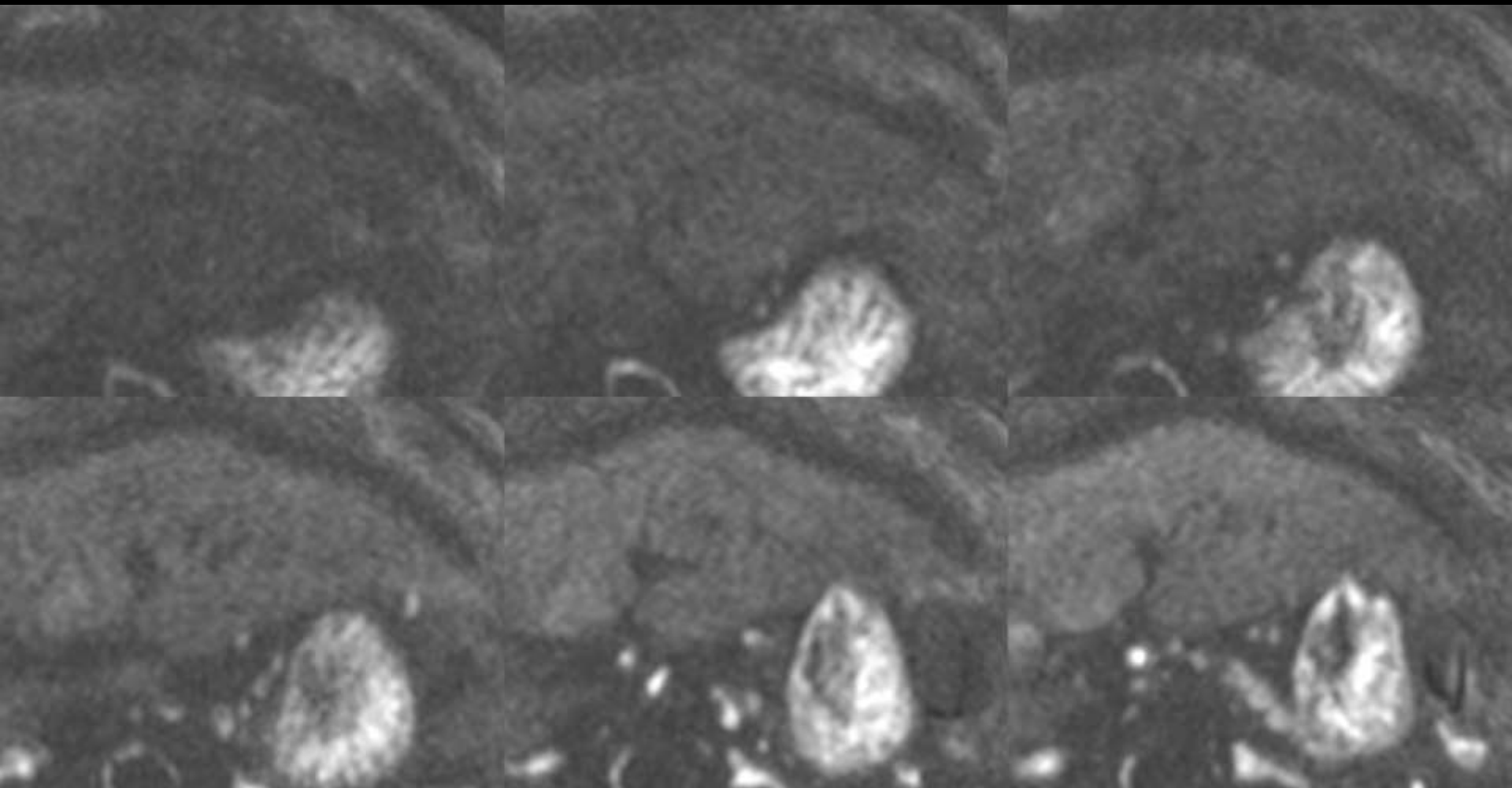



# MRI Gd-EOB-DTPA dynamic 動脈相

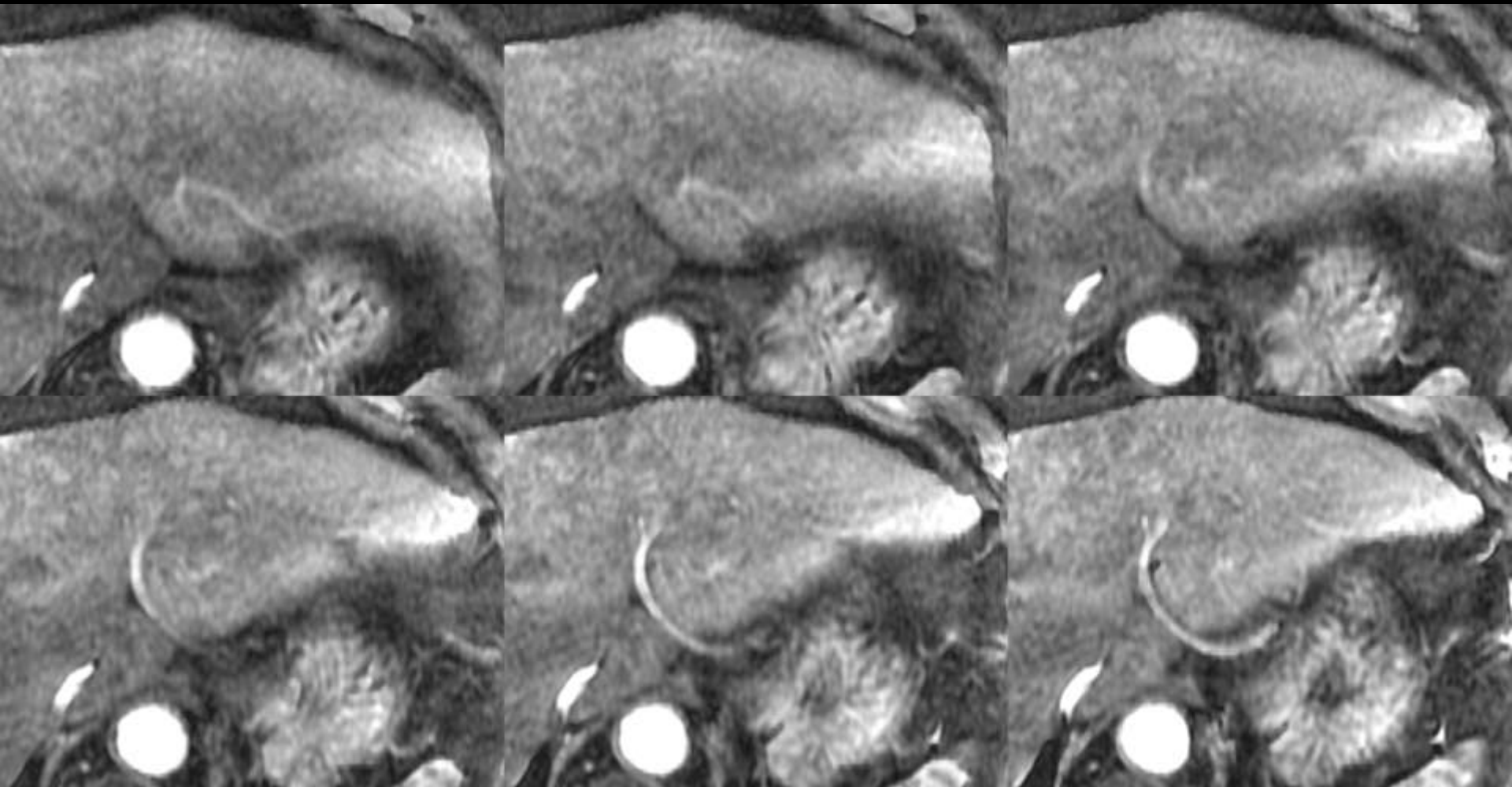

# MRI Gd-EOB-DTPA 肝胆道相(19分)

