

MIP正面像

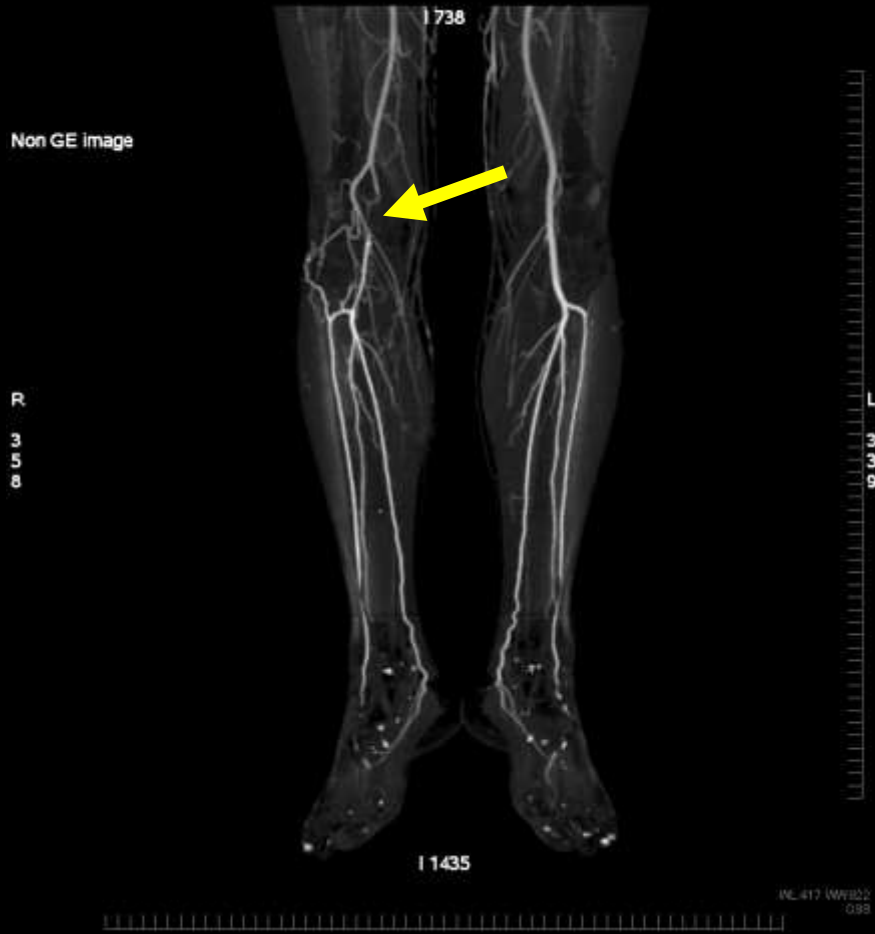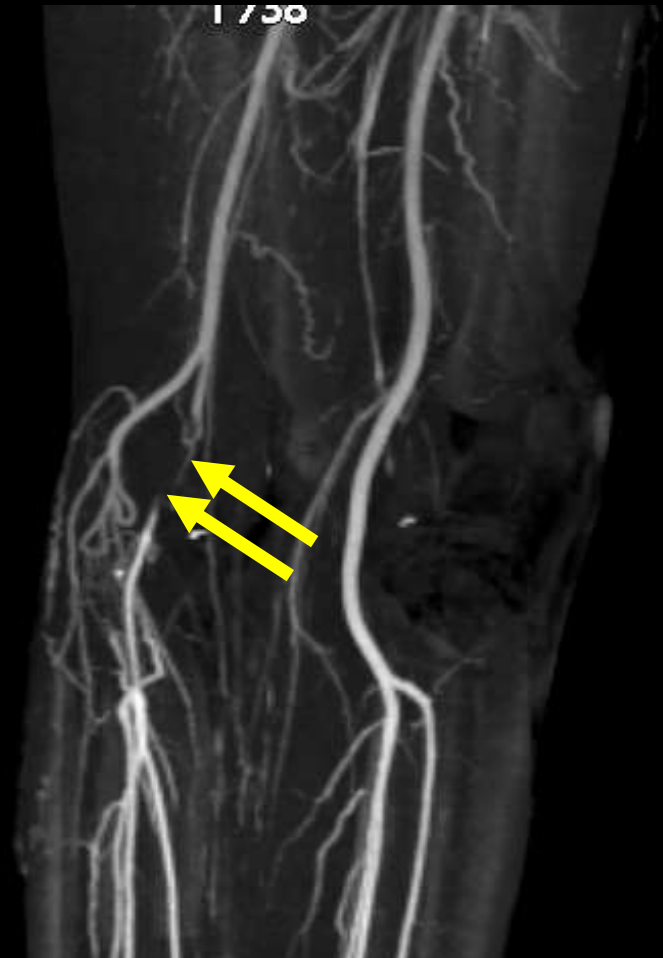

動脈相の横断像

膝窩動脈:赤、静脈:青、腓腹筋内側頭:ピンク

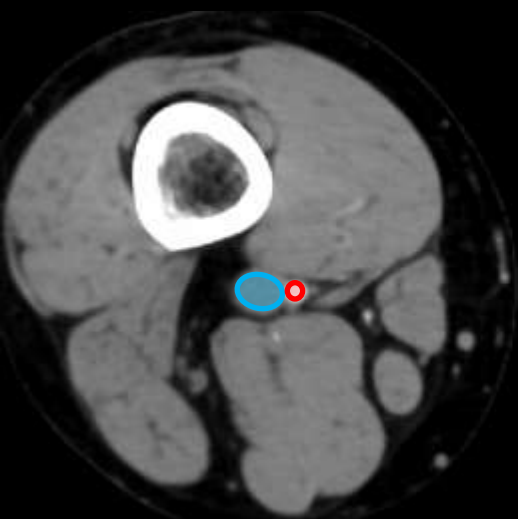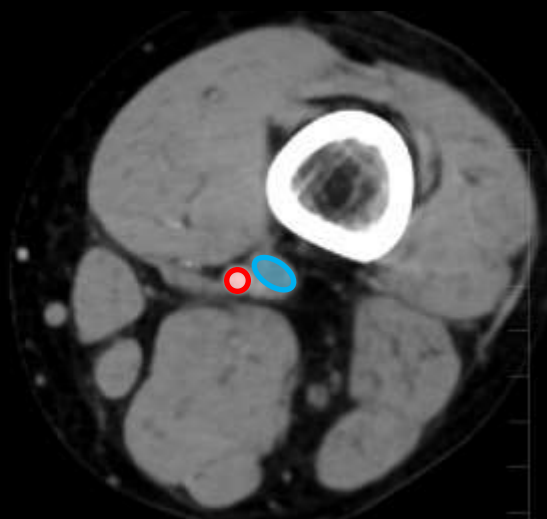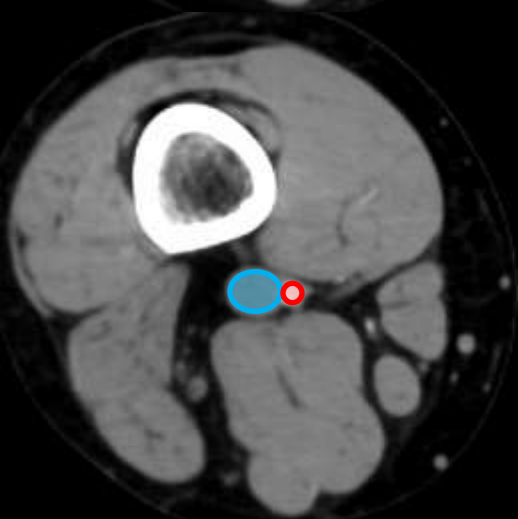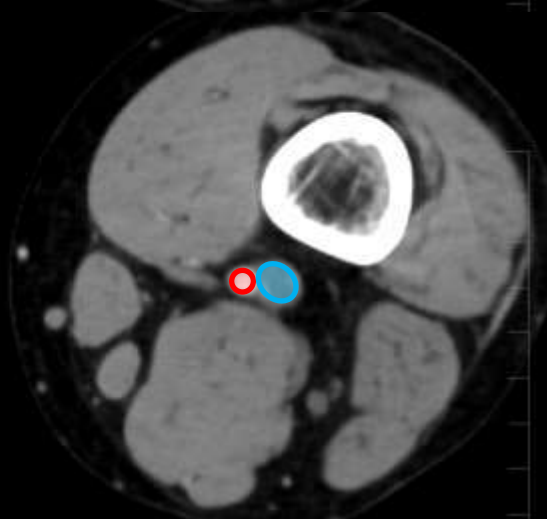

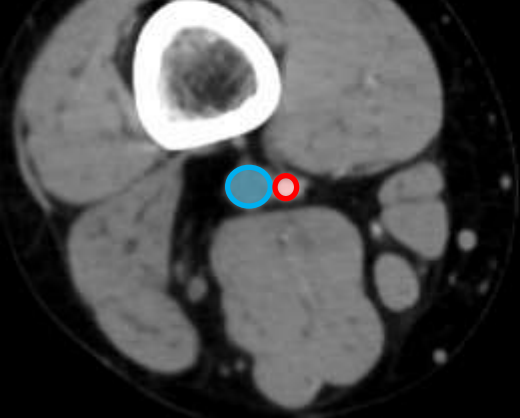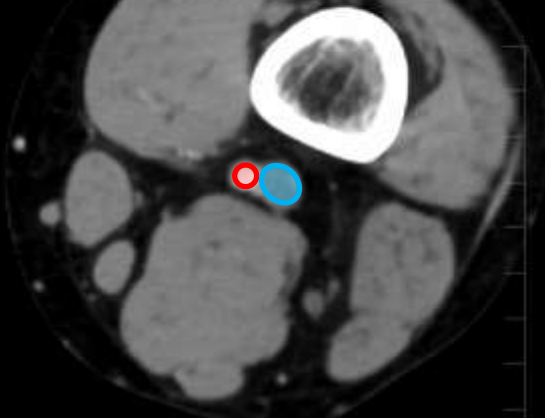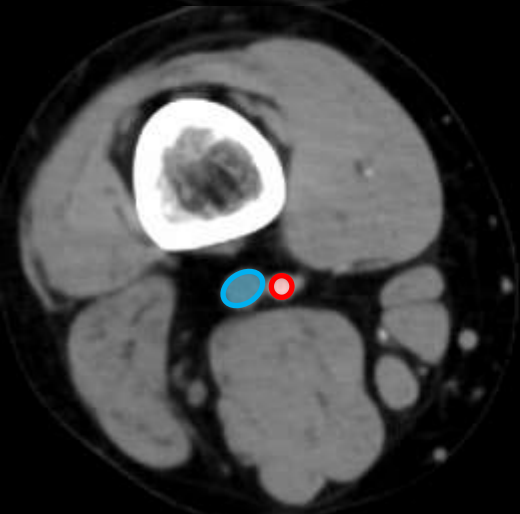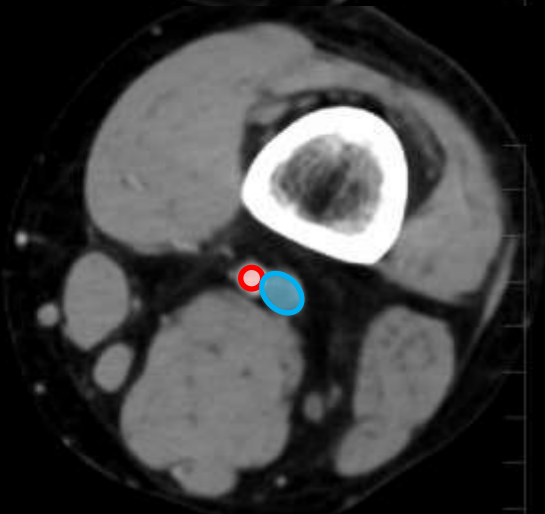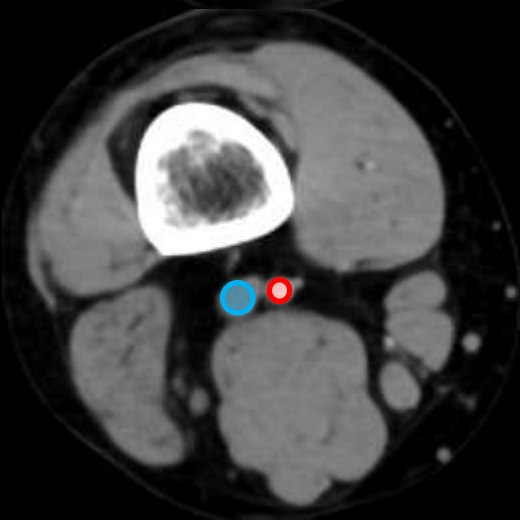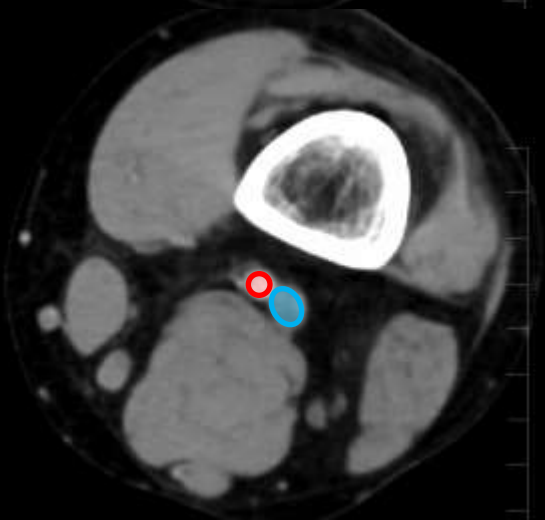

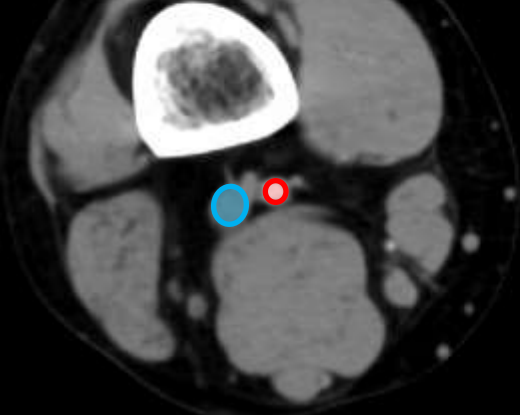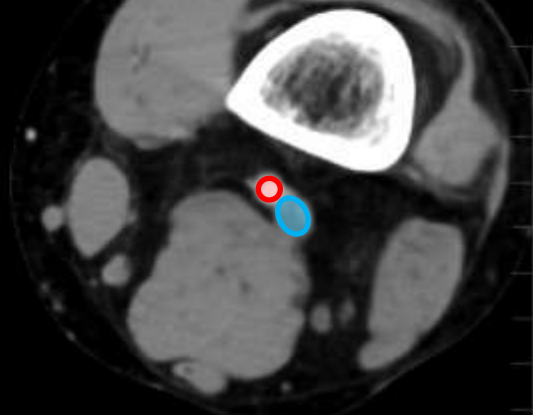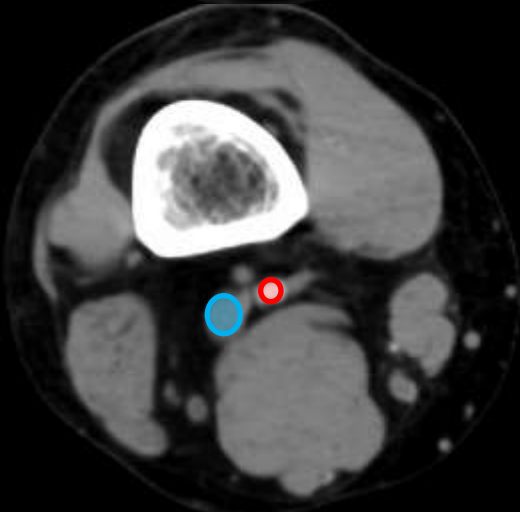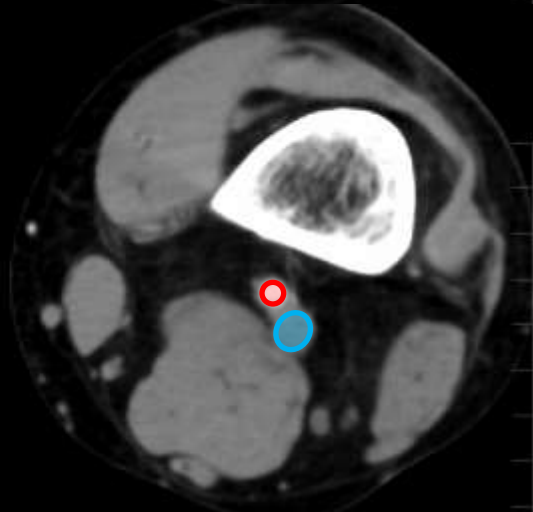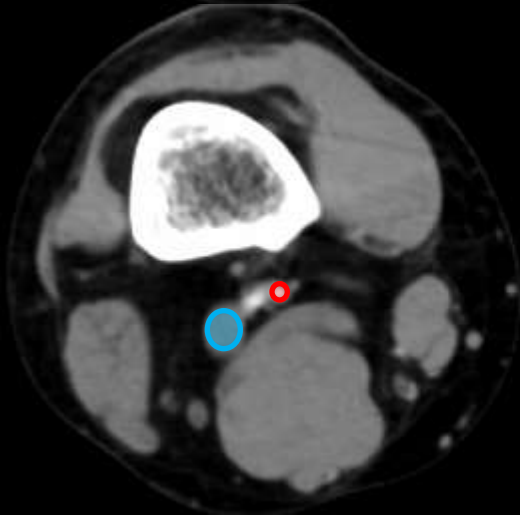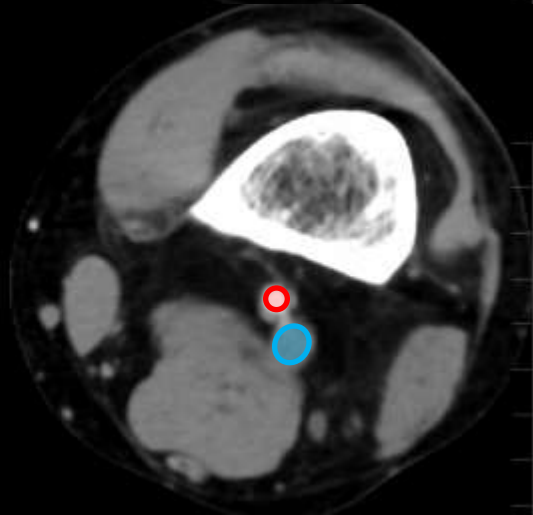

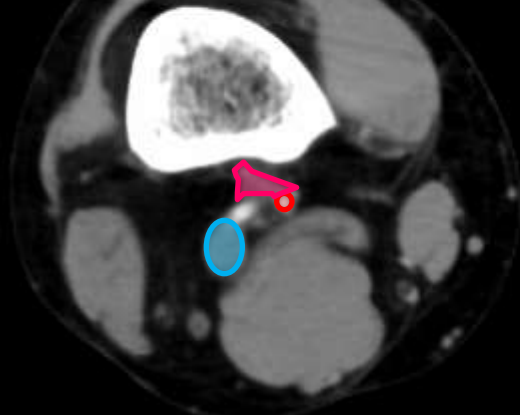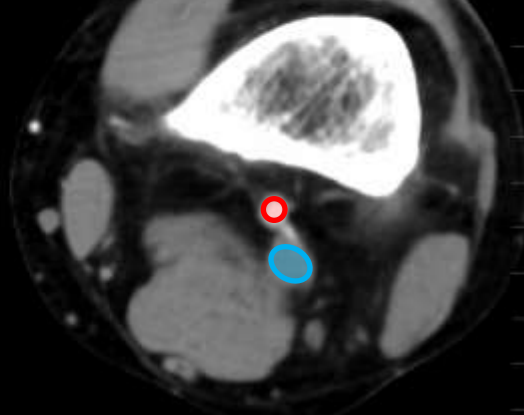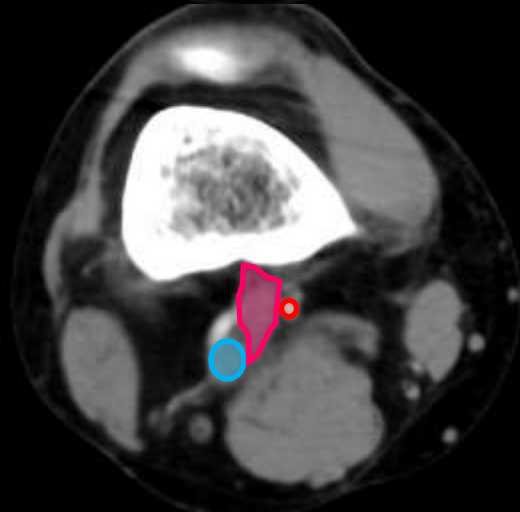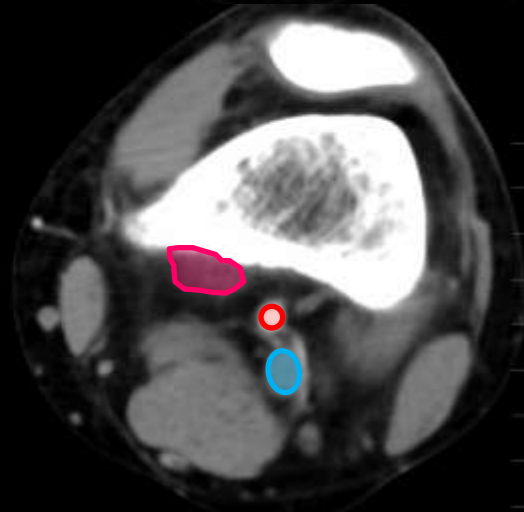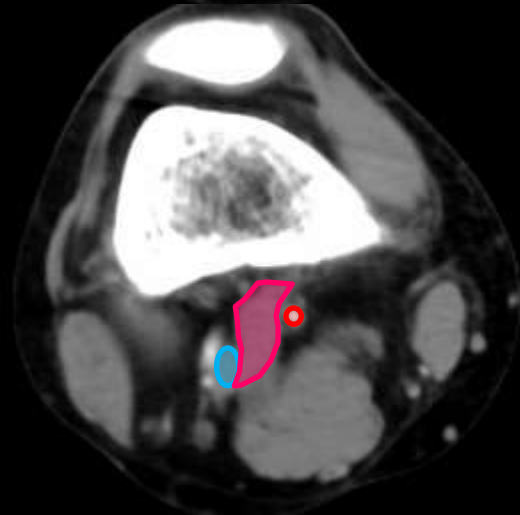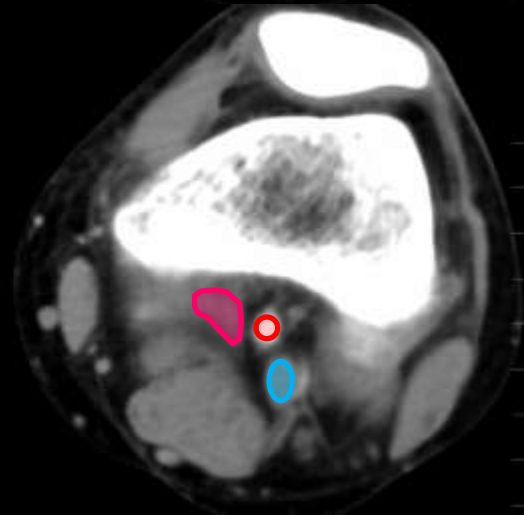

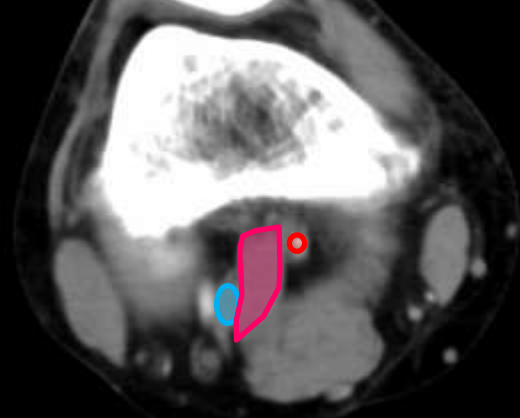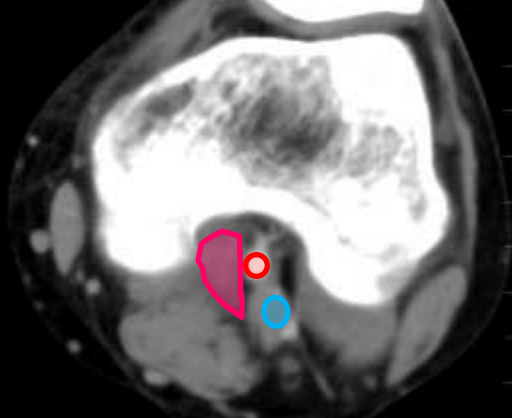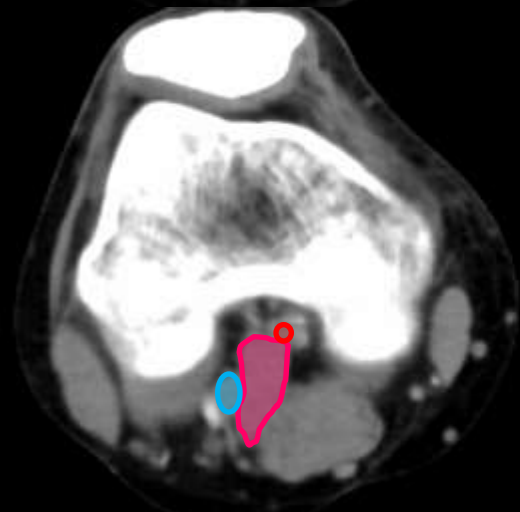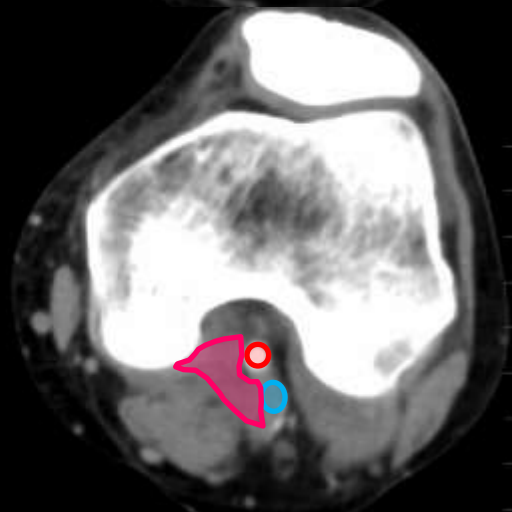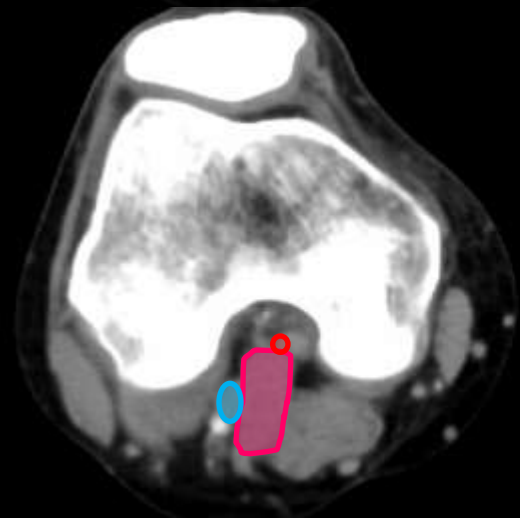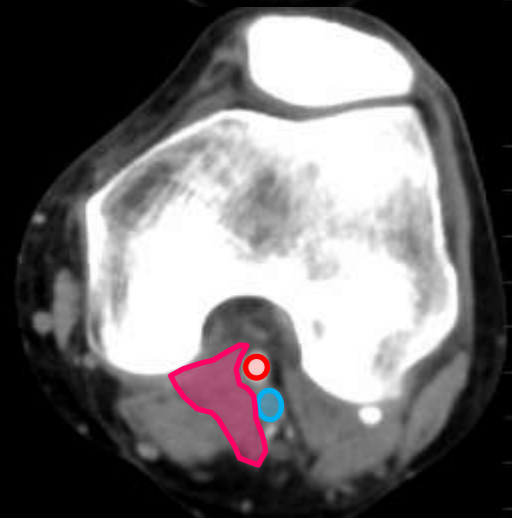

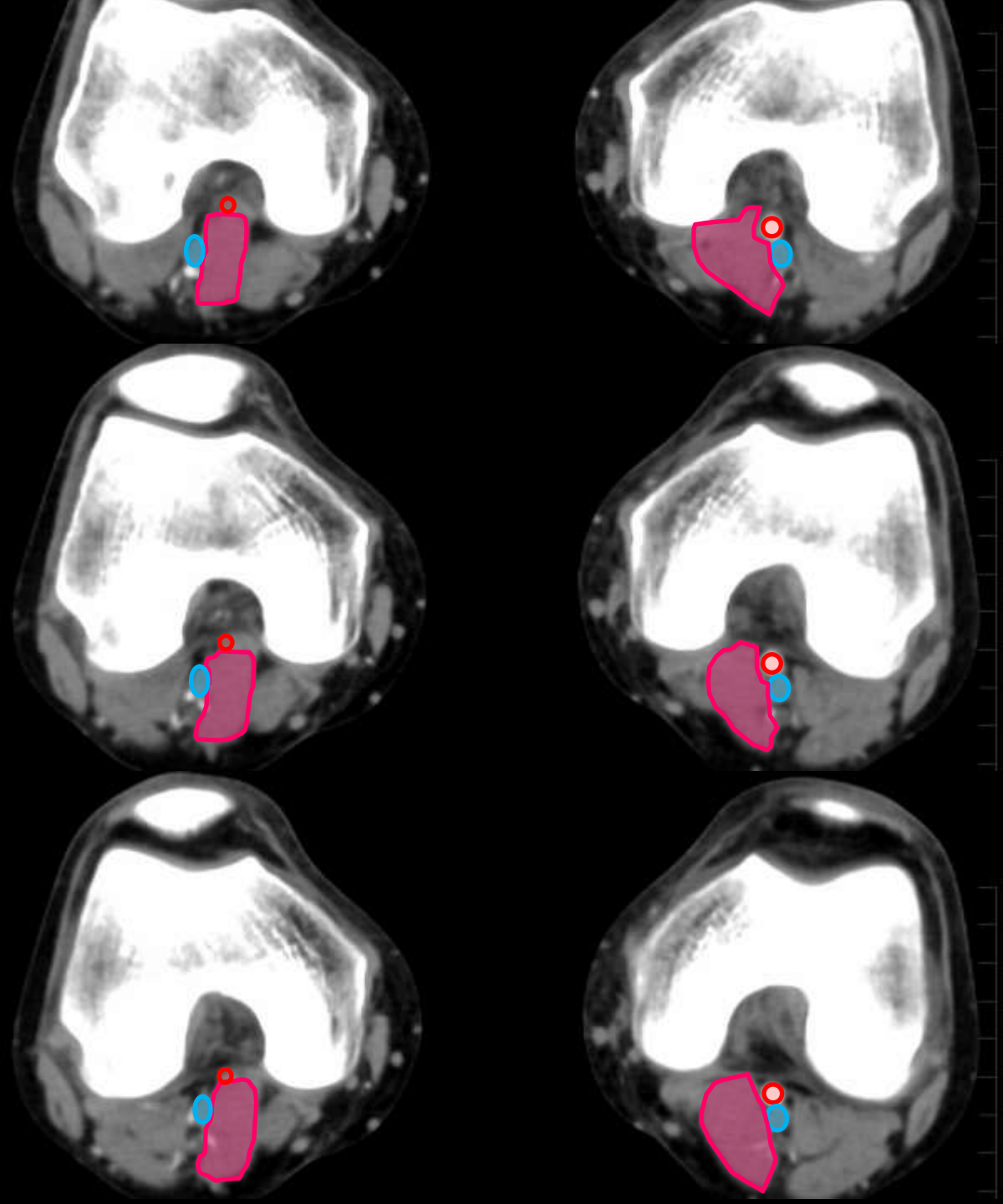

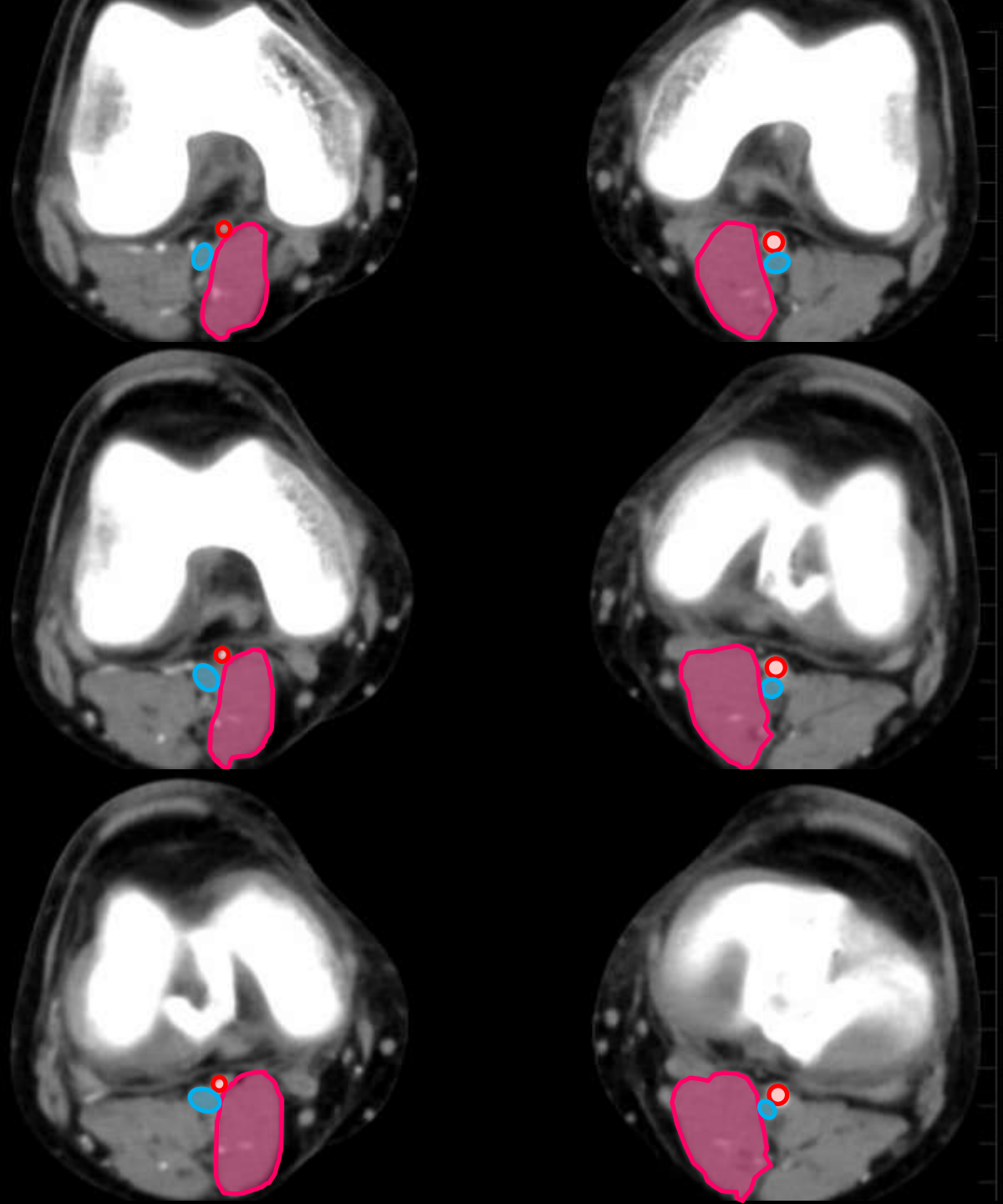

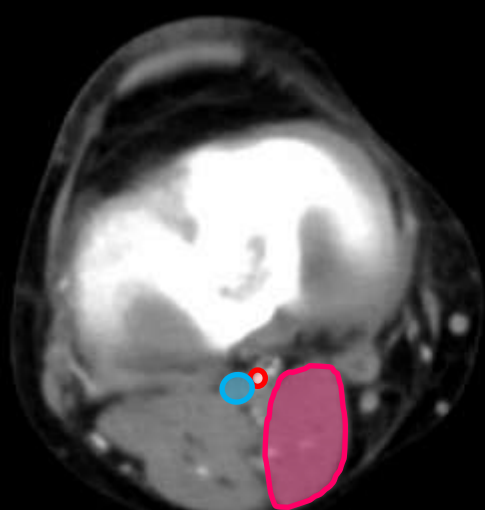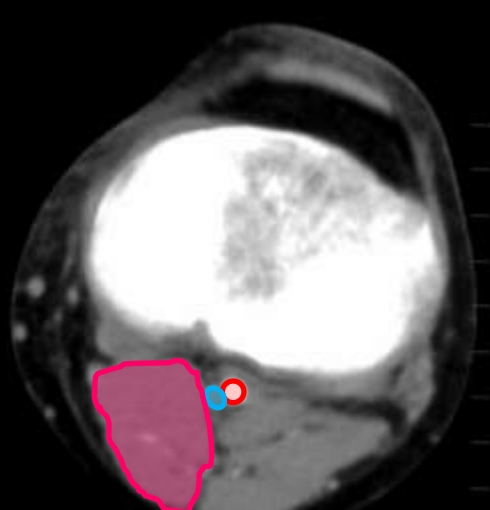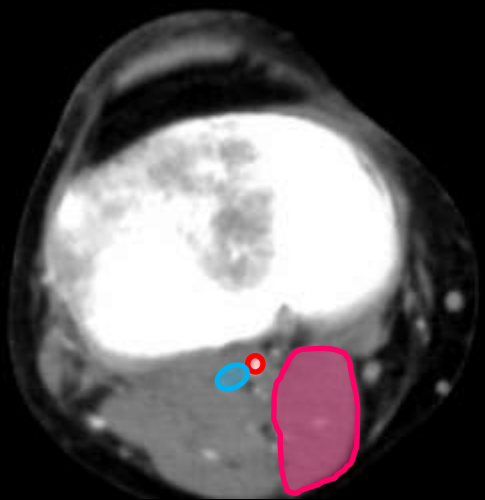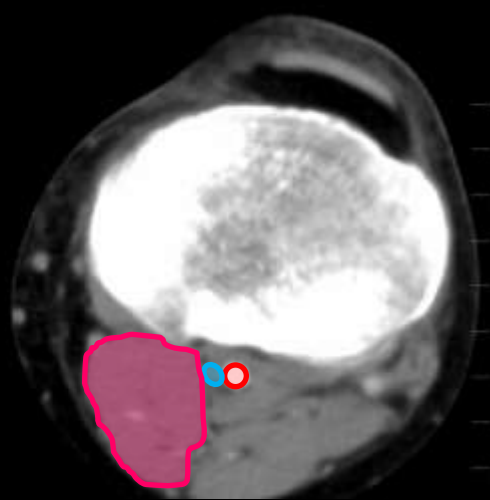

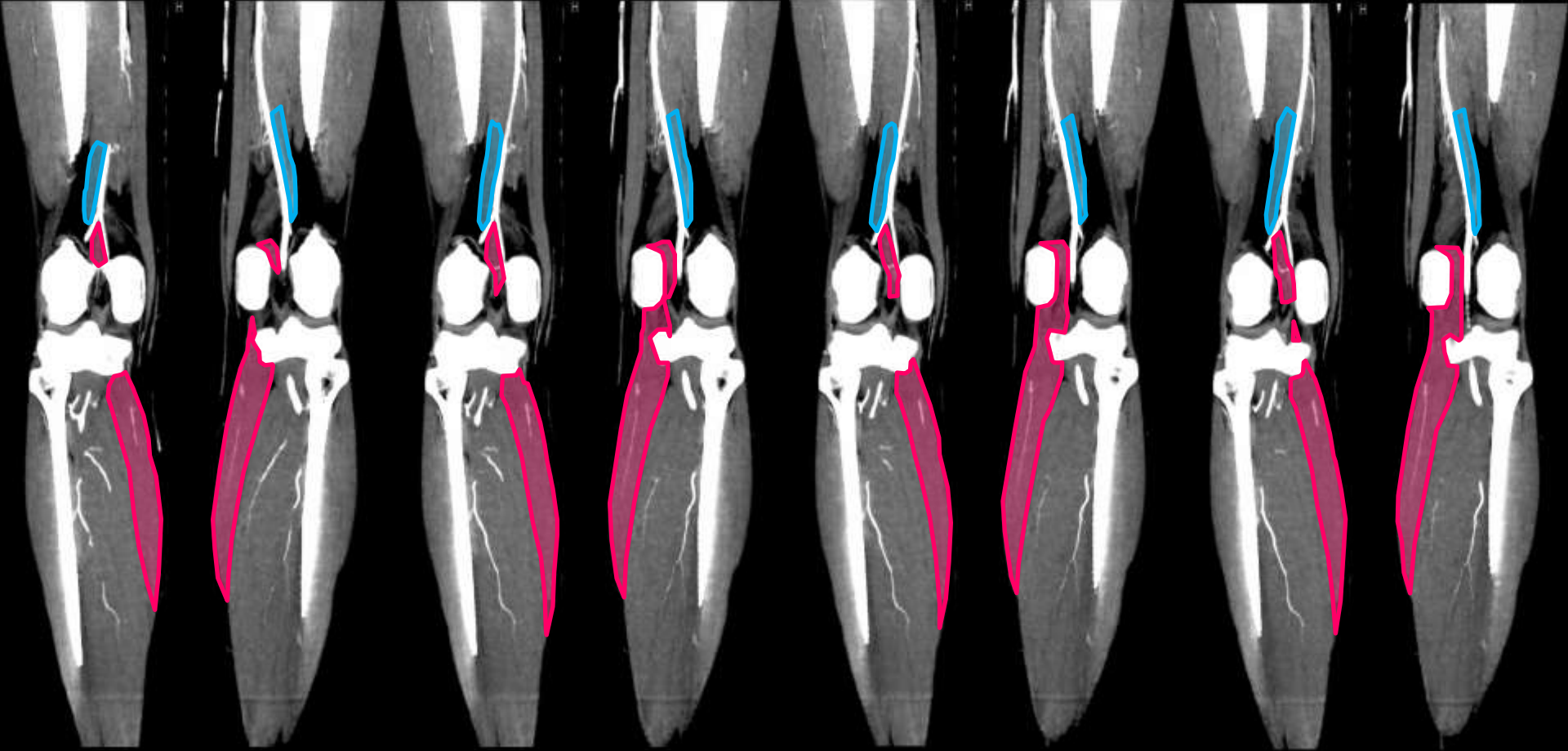

冠状断像





