

# I-123-MIBG 全身planar

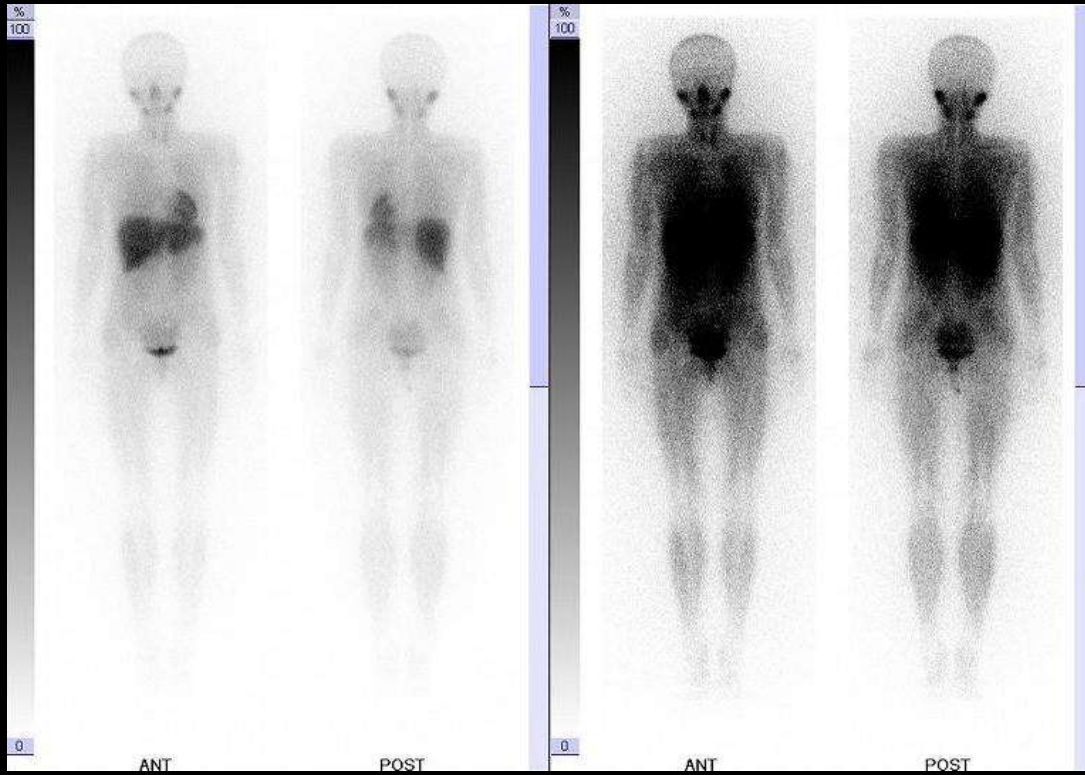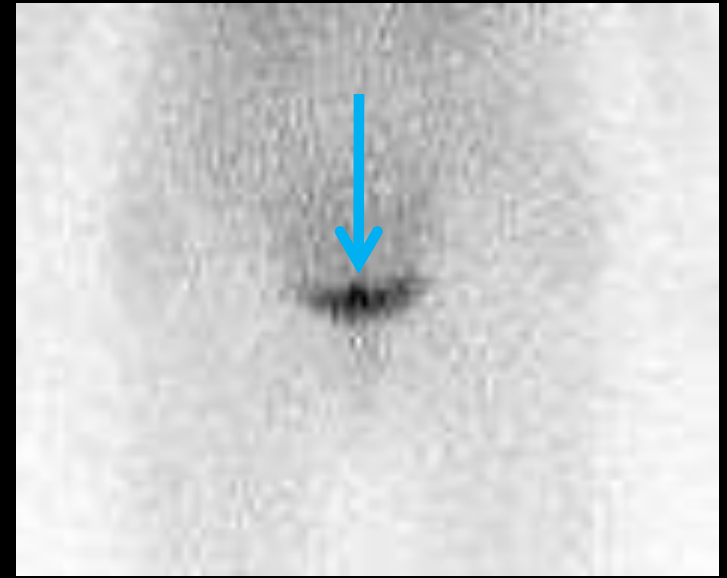

# I-123-MIBG SPECT横断像

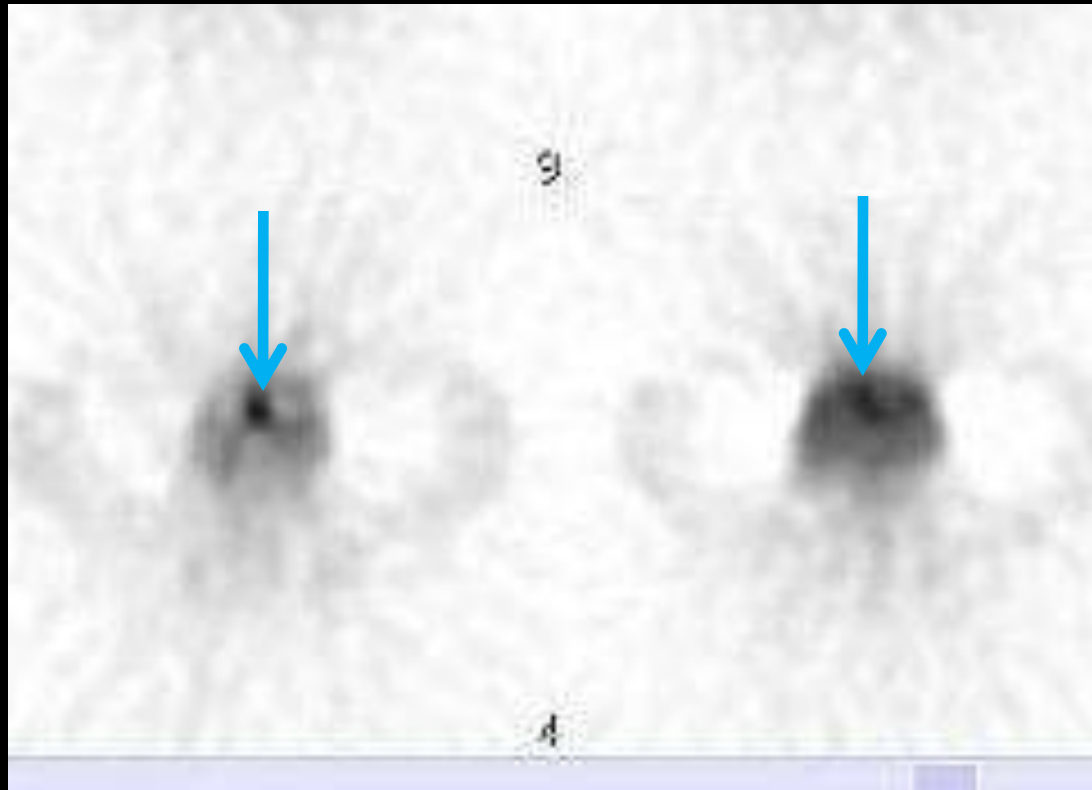

# I-123-MIBG SPECT冠状断像

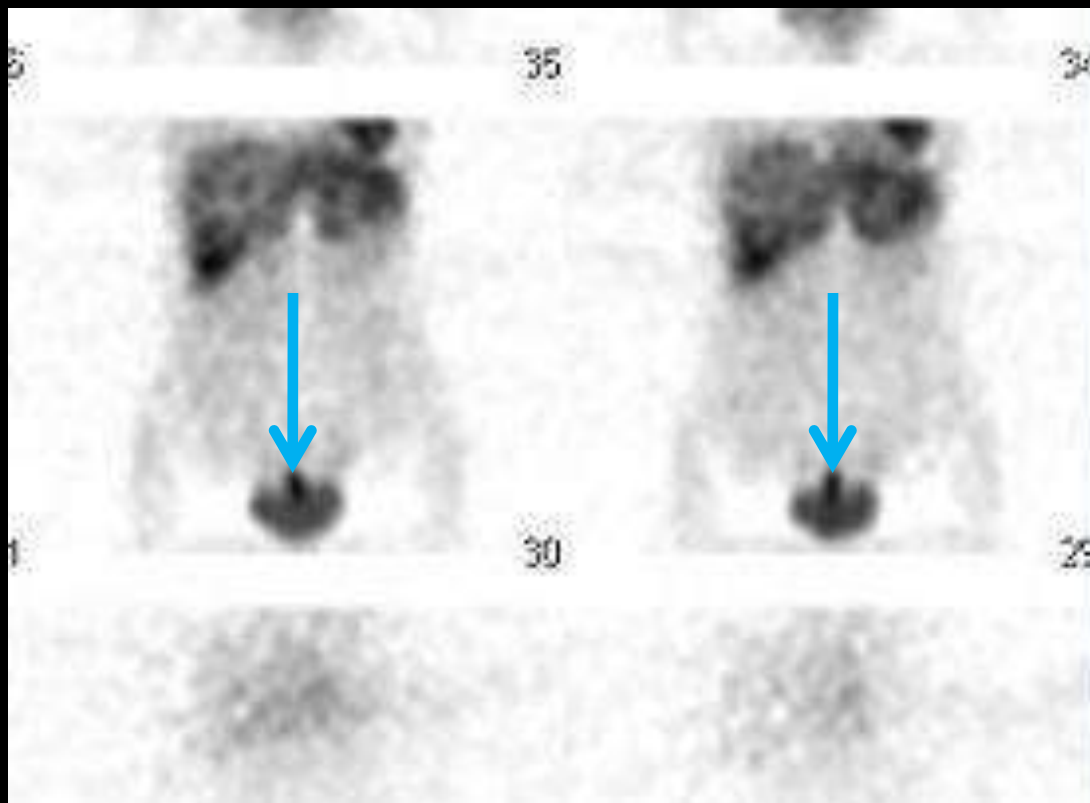

# 生検 H-E染色

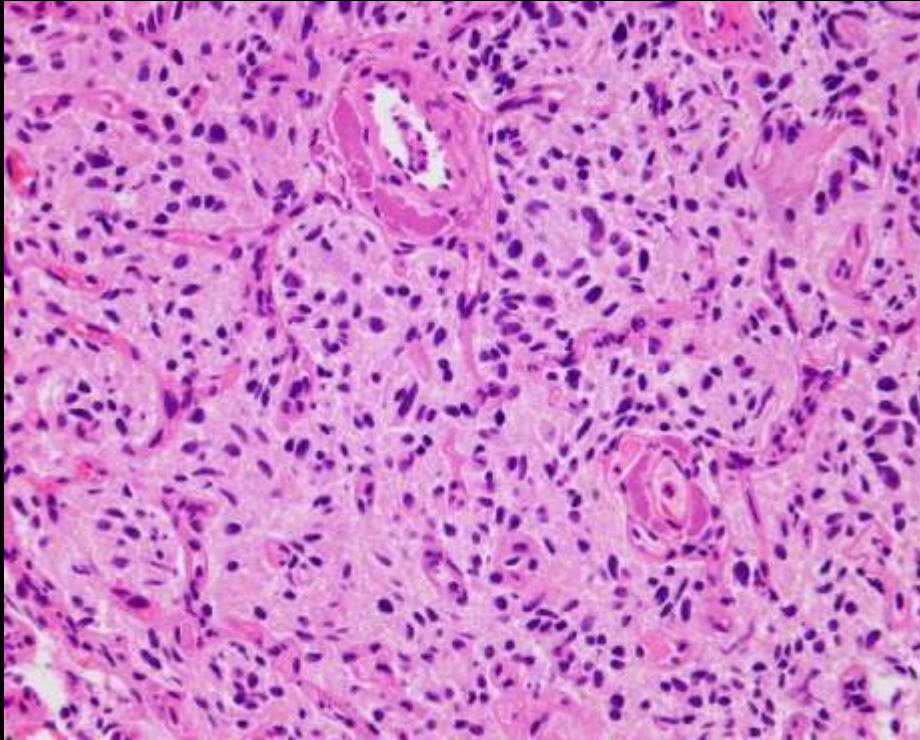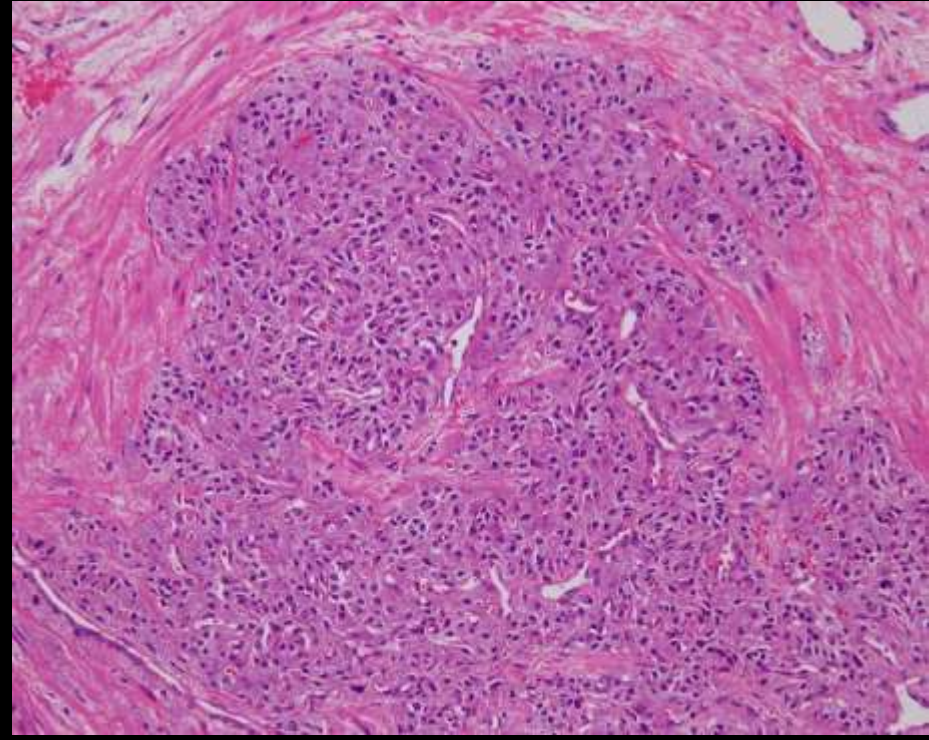

# 摘出標本 肉眼像

○: 腫瘍部分

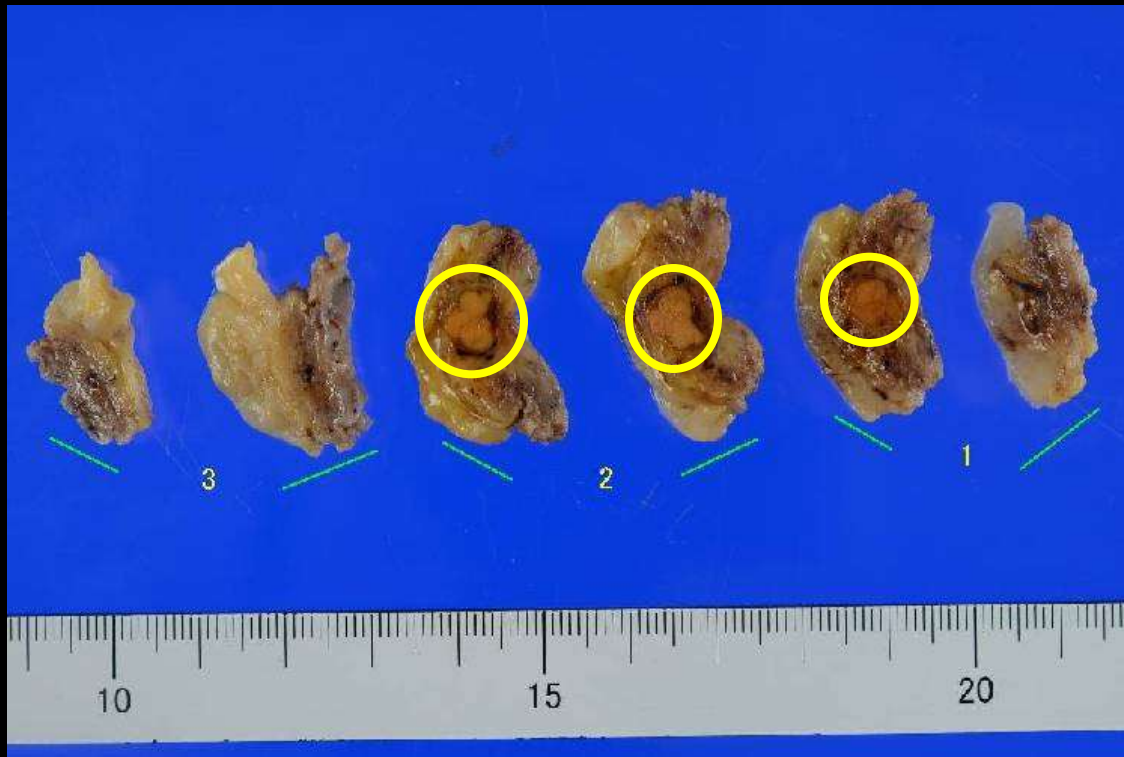



# 摘出標本

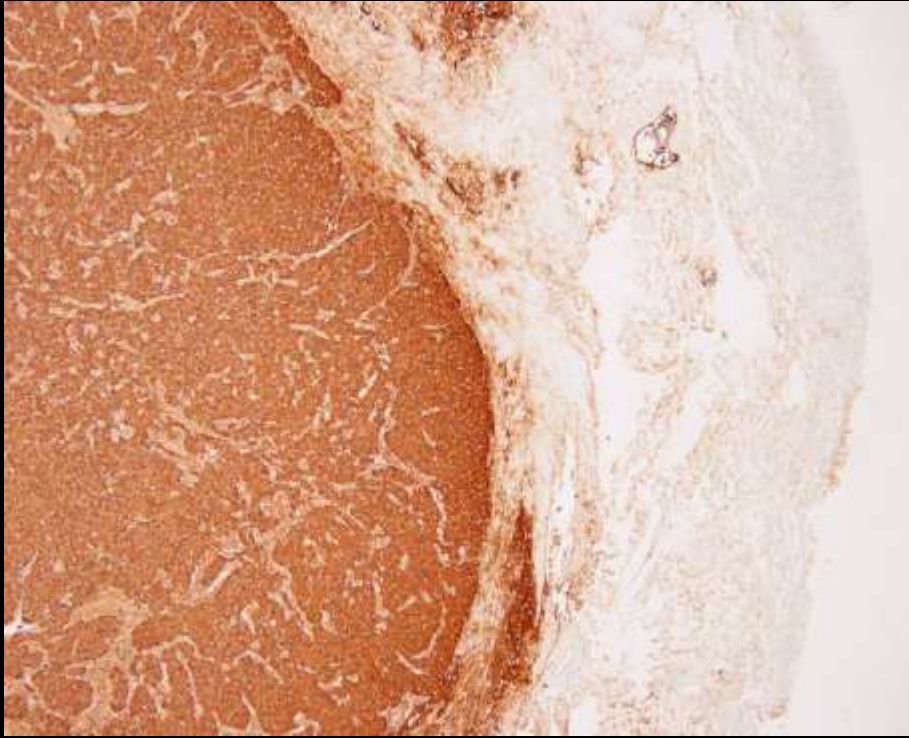

chromogranine A染色

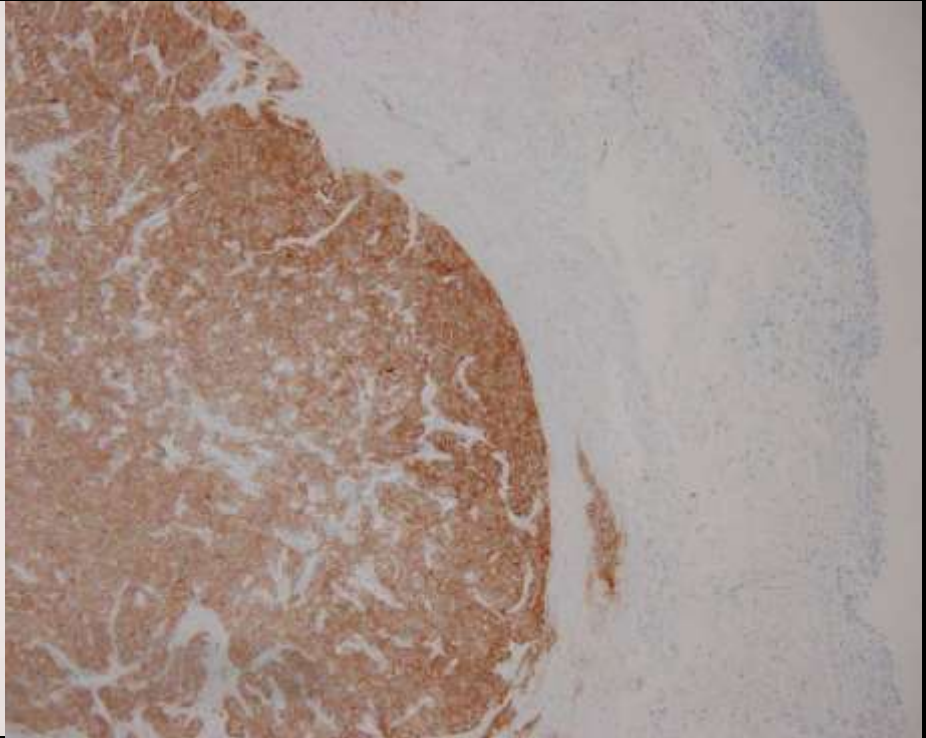

synaptophysin染色