

当院CT

単純

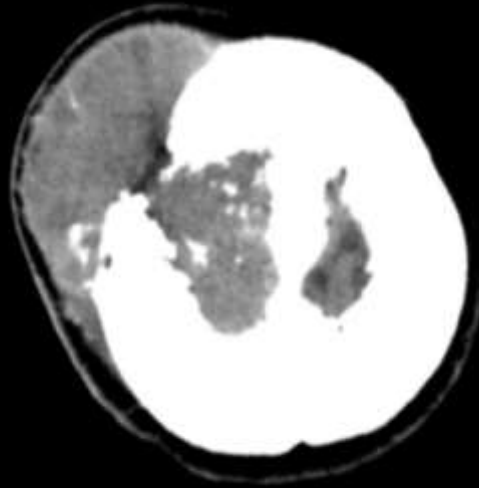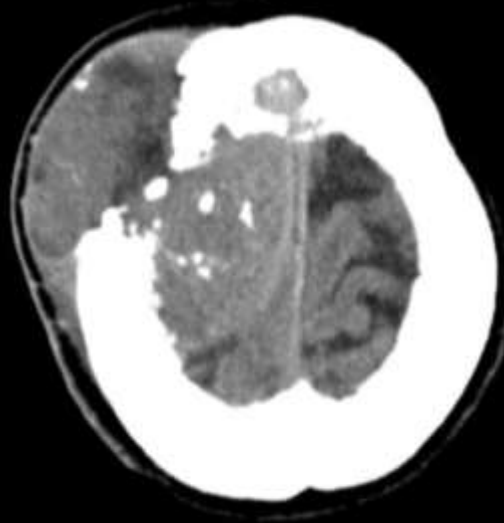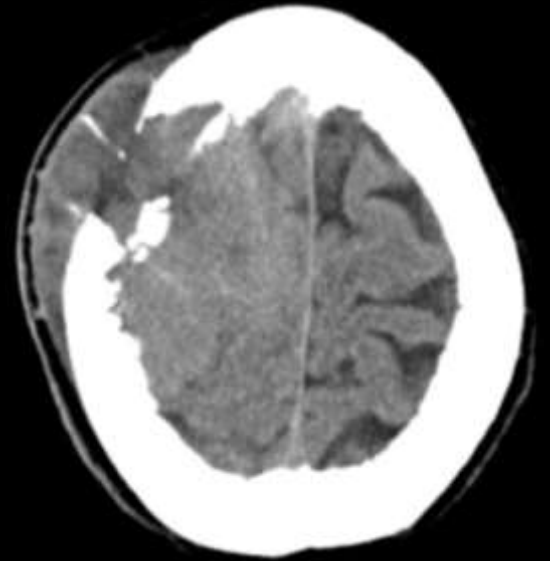

造影

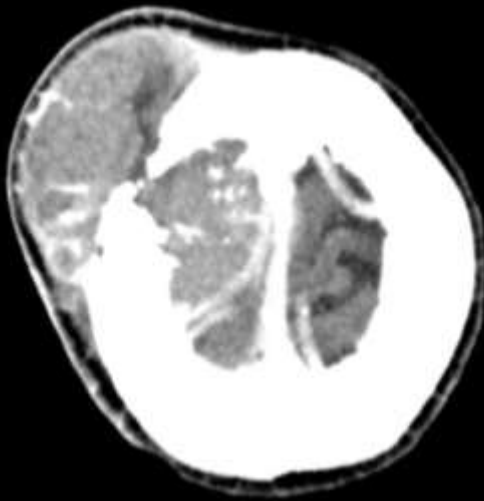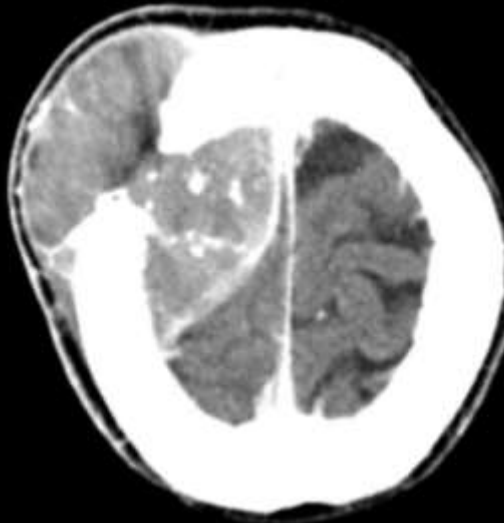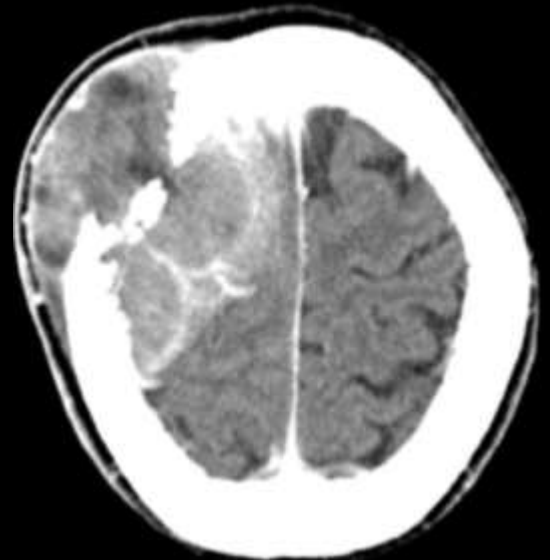

骨条件CT

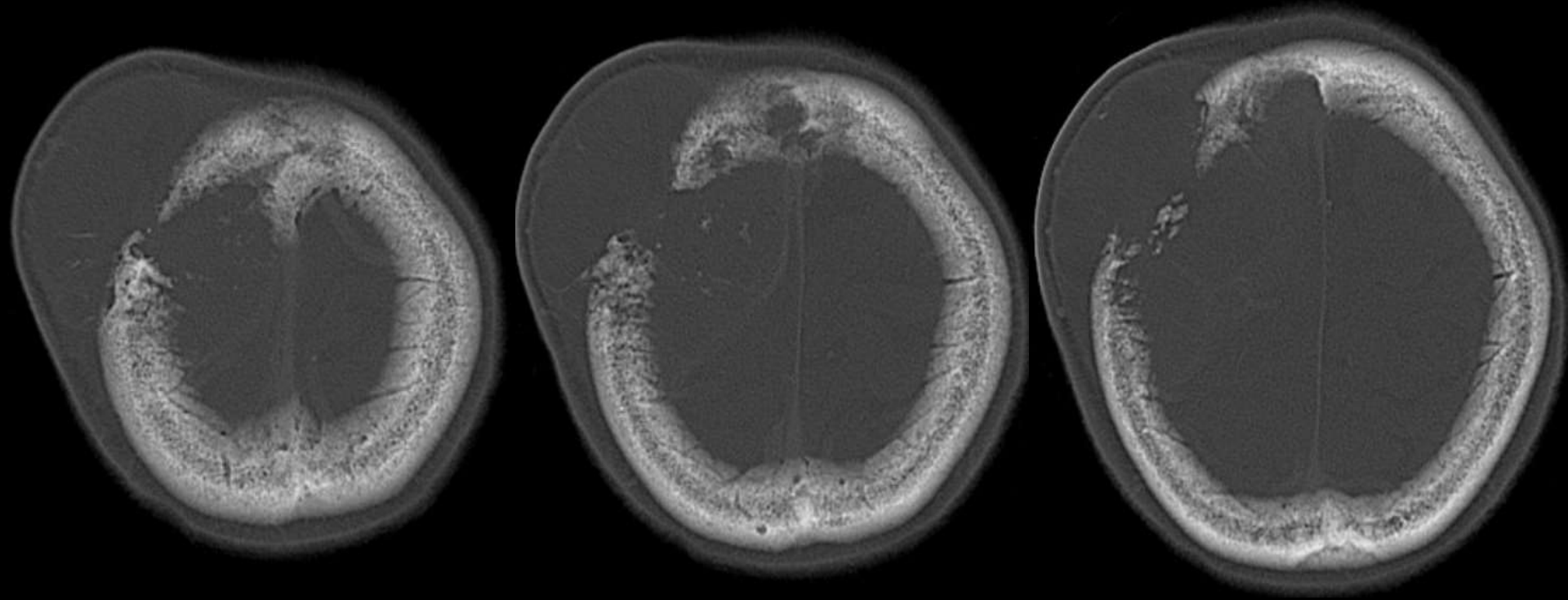

前医MRI

非造影T1強調像

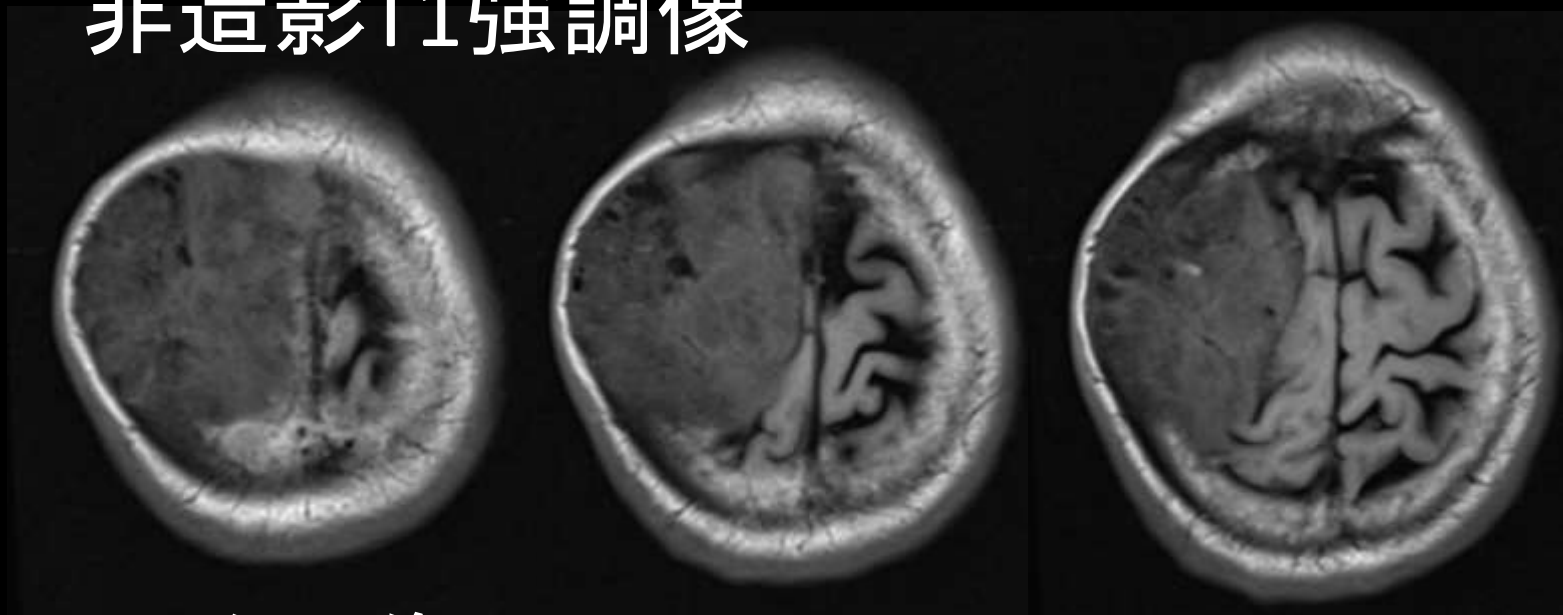

T2強調像

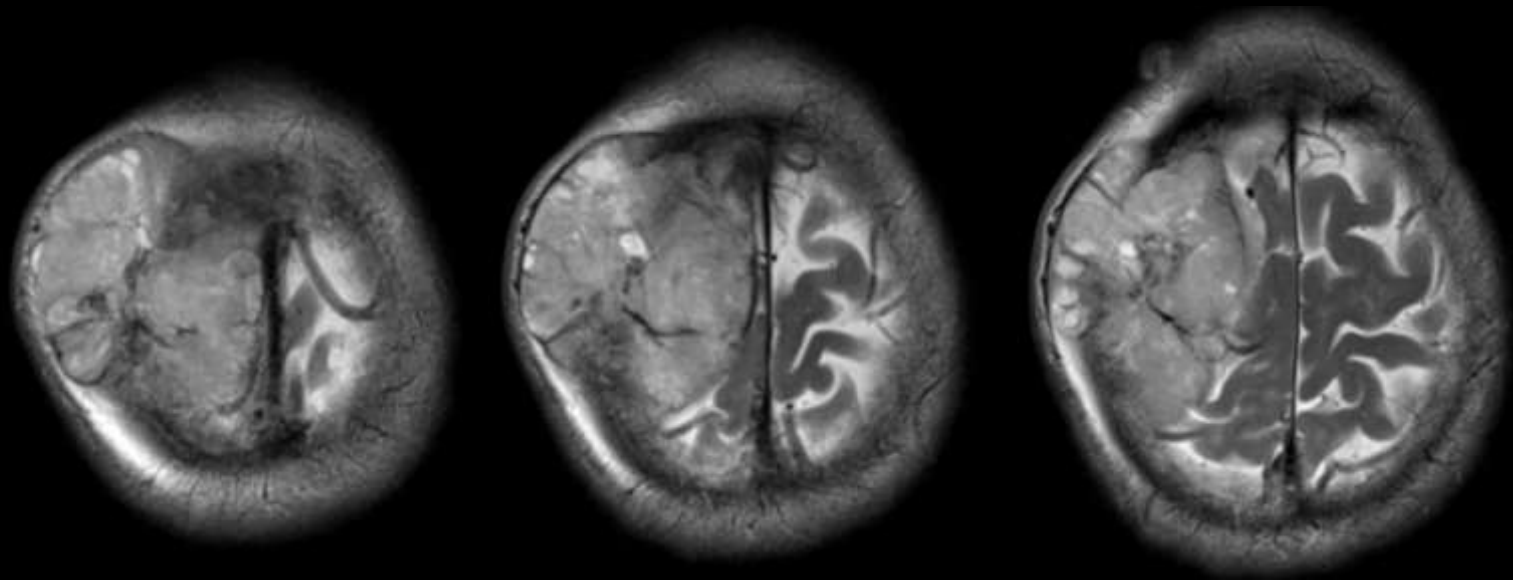

FLAIR

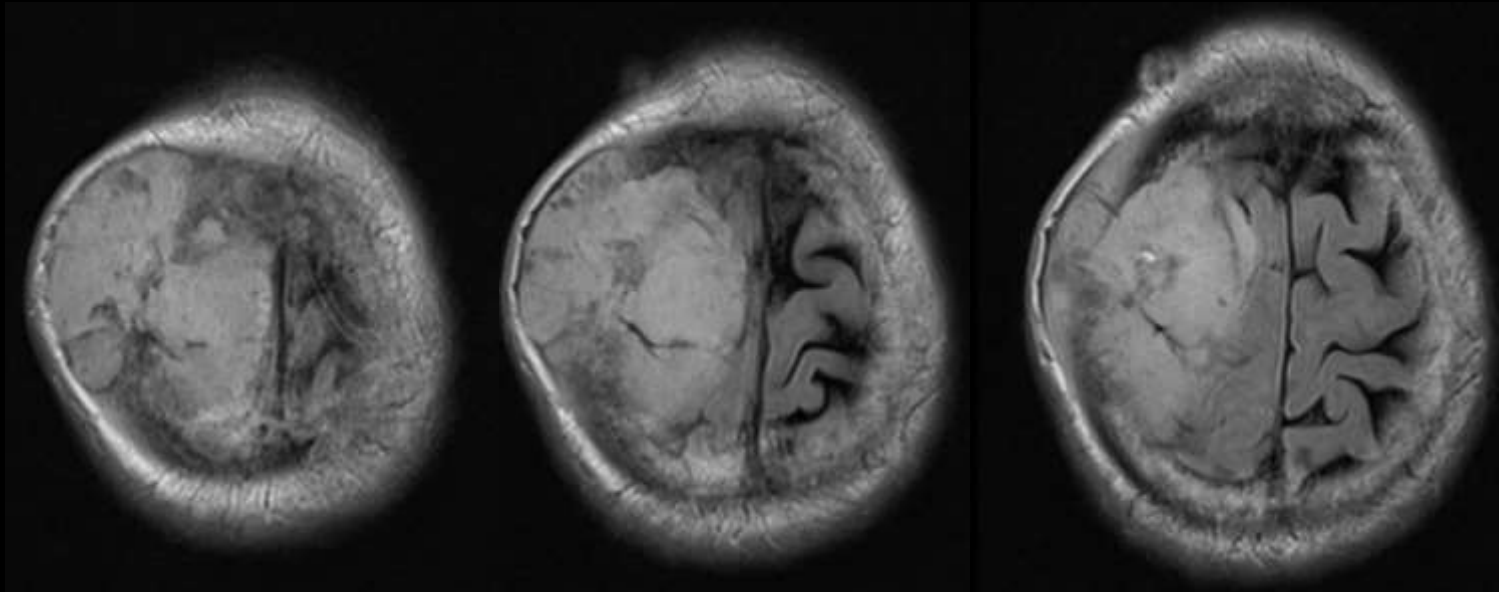

ADC map (拡散強調像はとられていない)

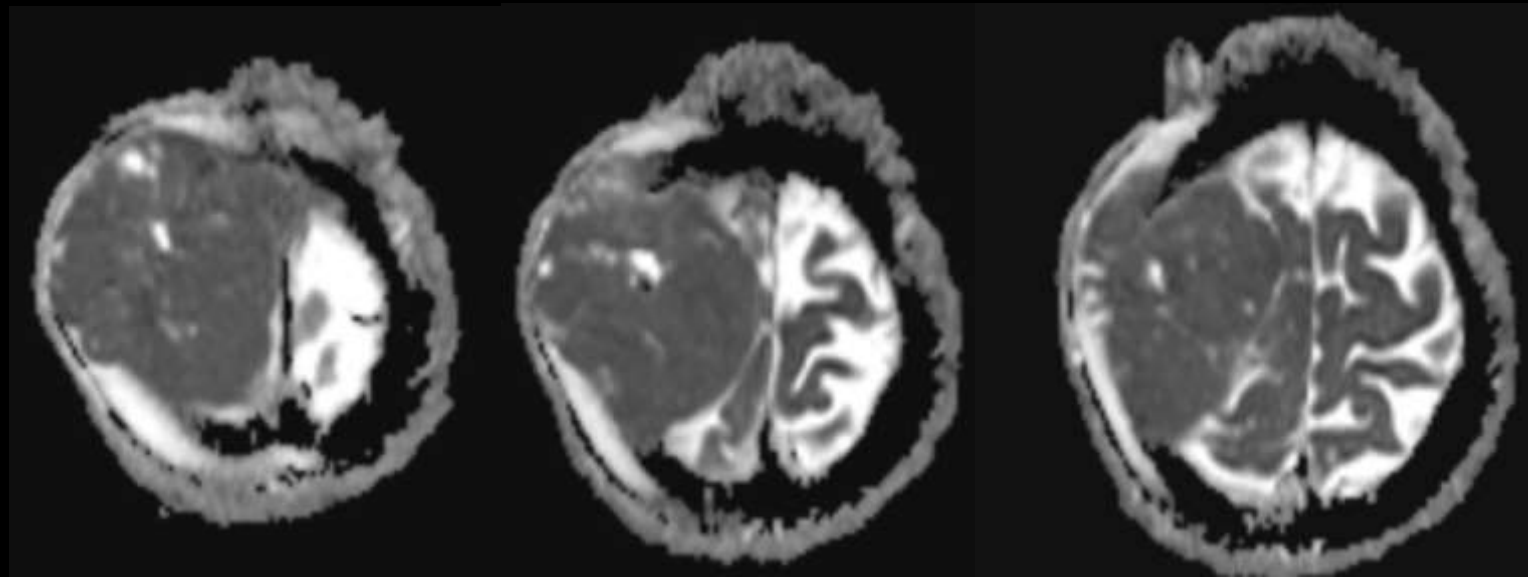

造影T1強調像水平斷

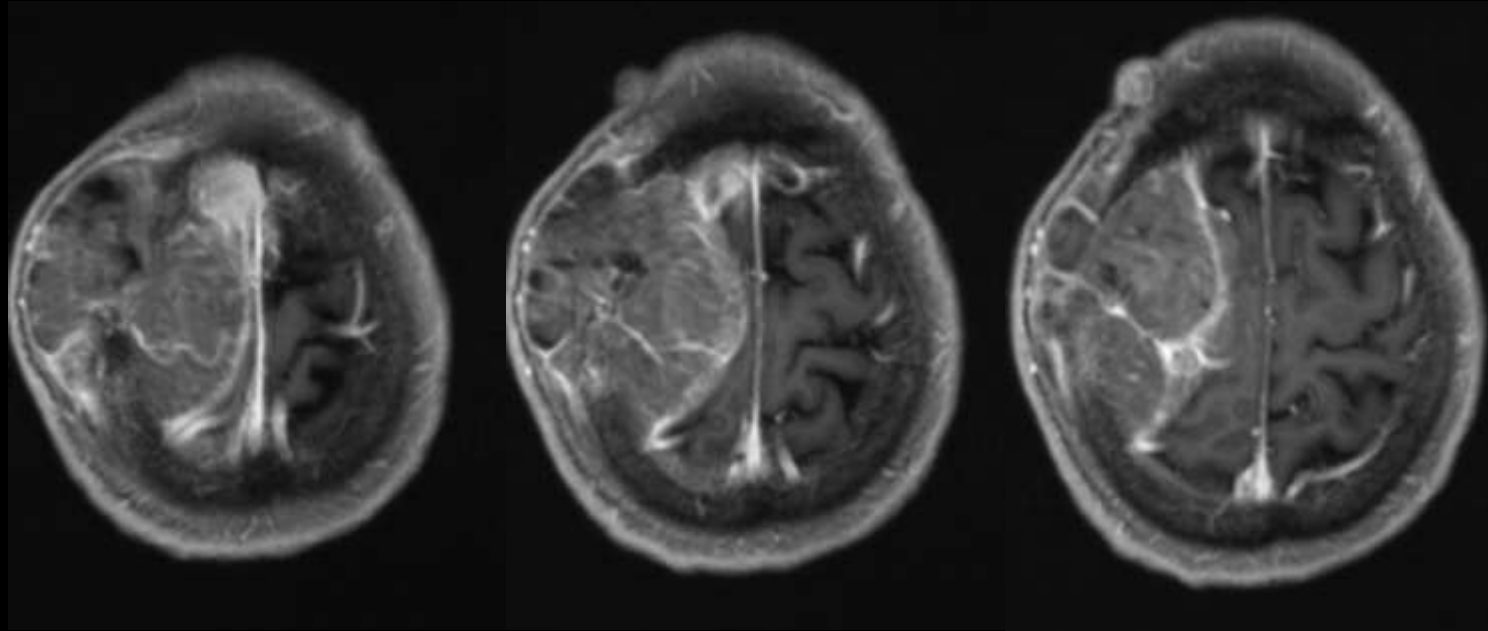

造影T1強調像冠状斷

