

単純CT

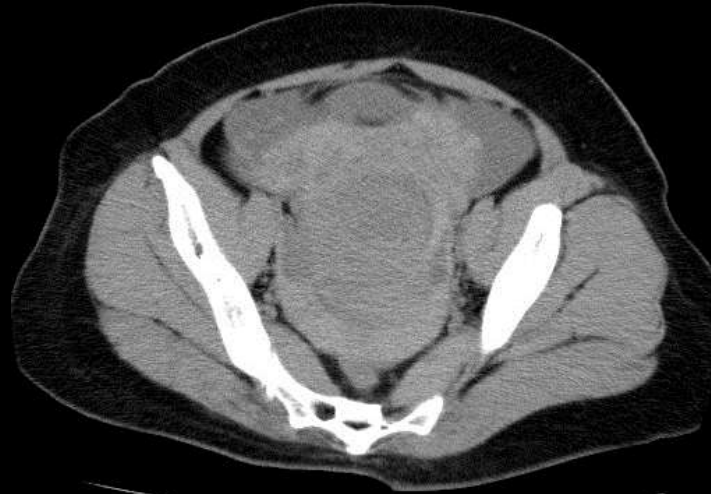

後期動脈相coronal

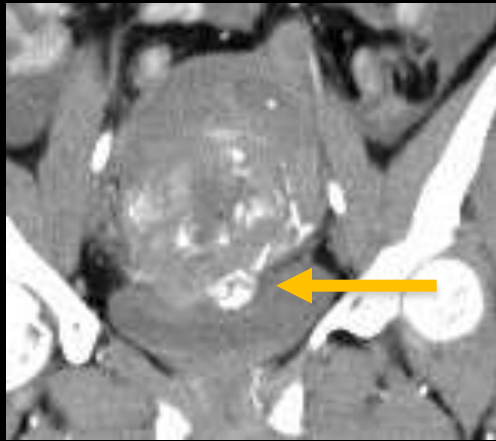

門脈相sagittal

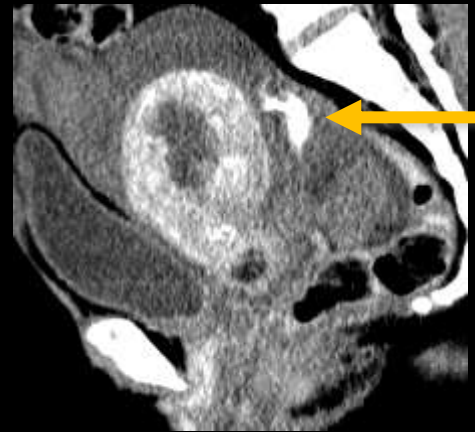

後期動脈相

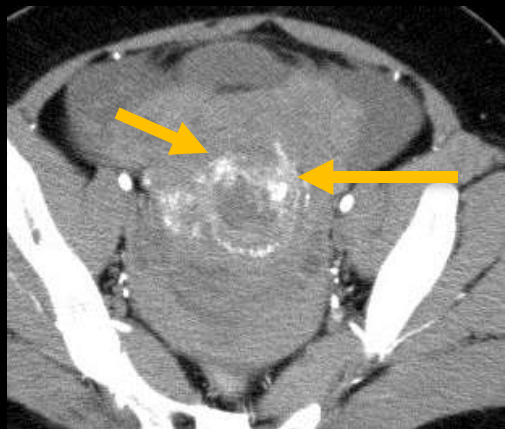

門脈相

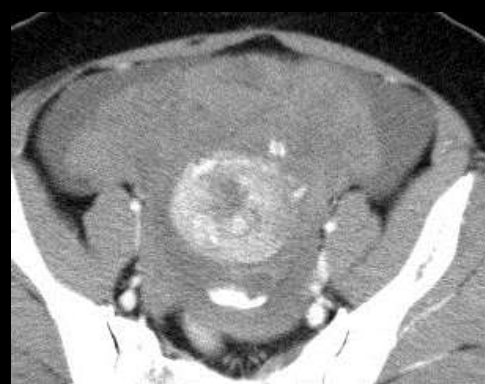

門脈相

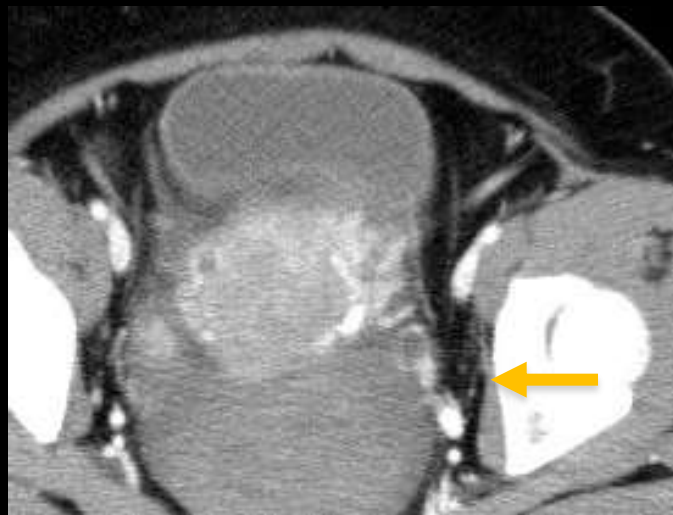

肺野条件

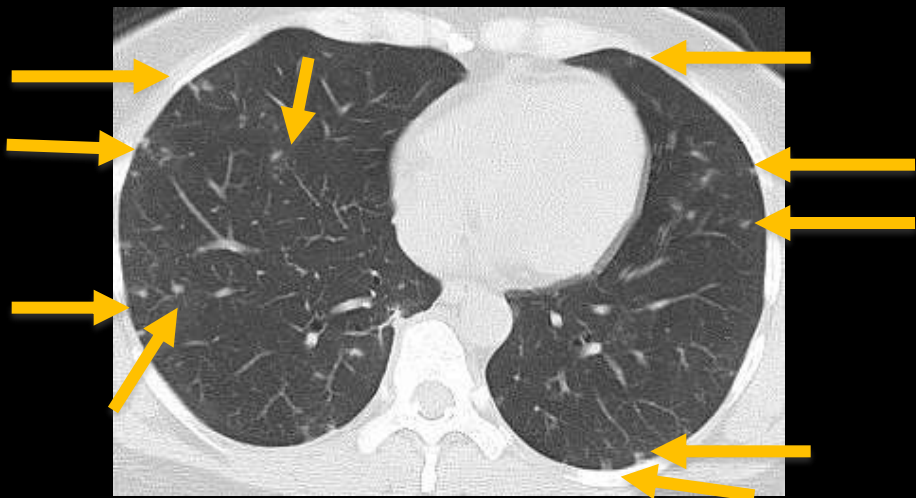

HRCT

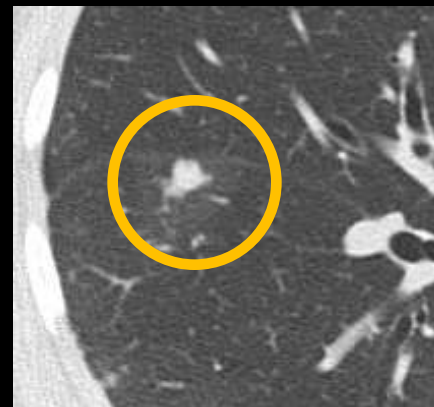

後期動脈相

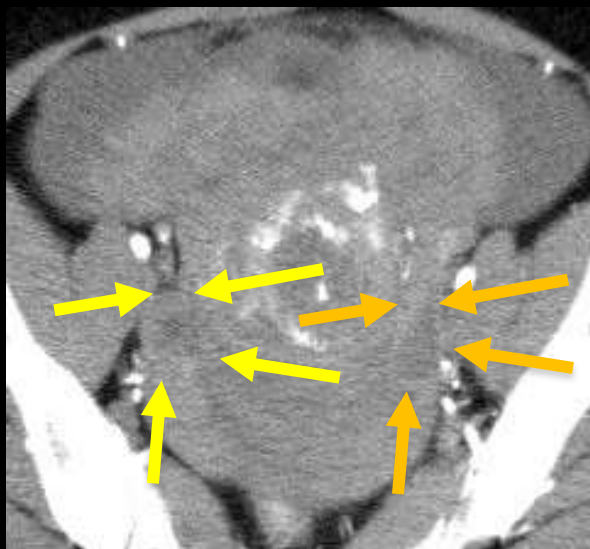

単純CT

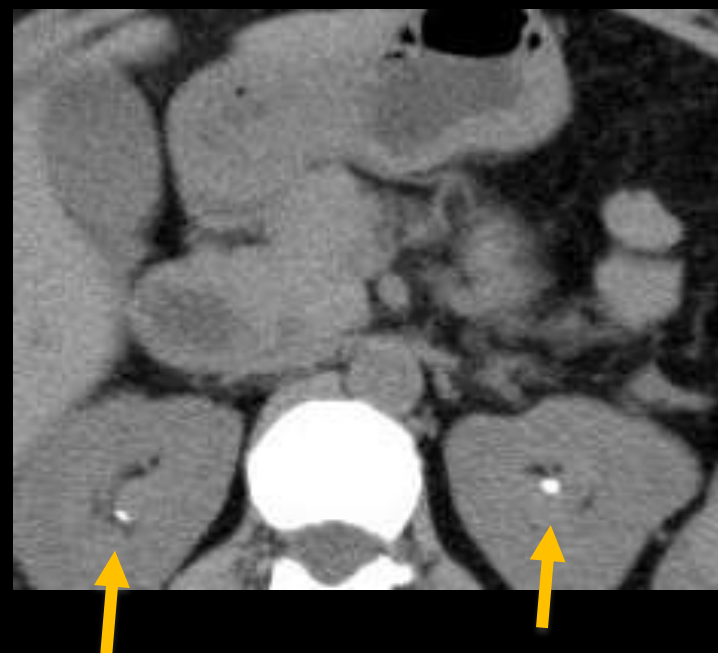

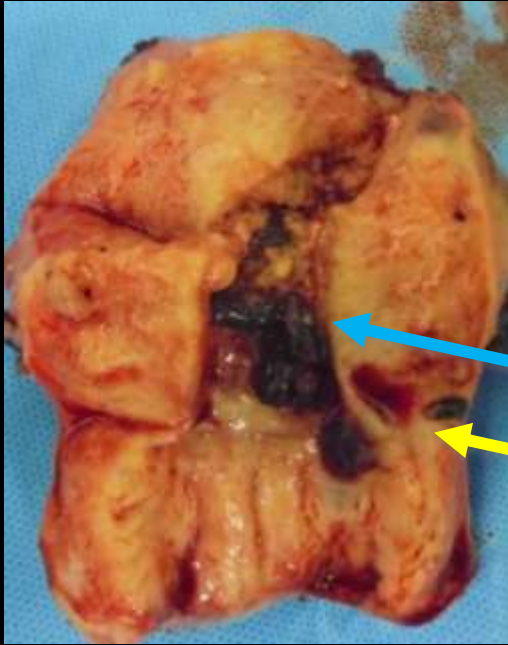

出血
内部壞死

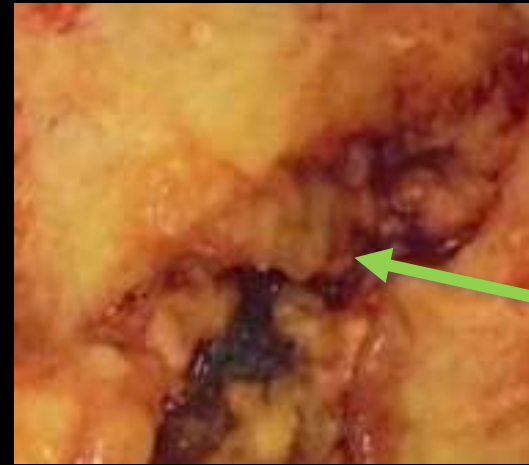

腫瘍

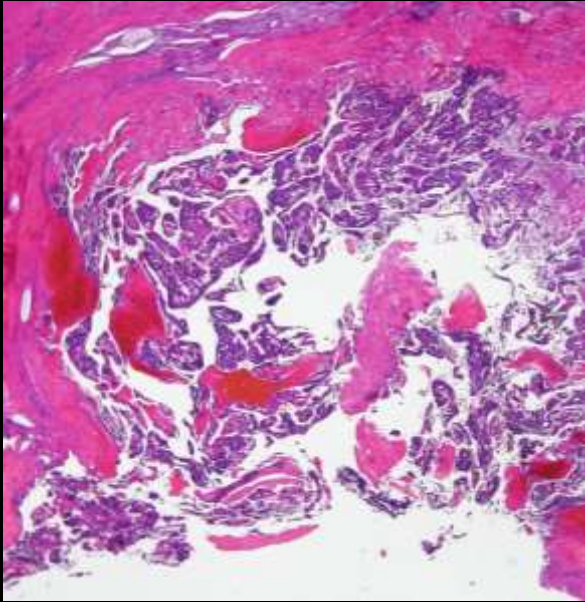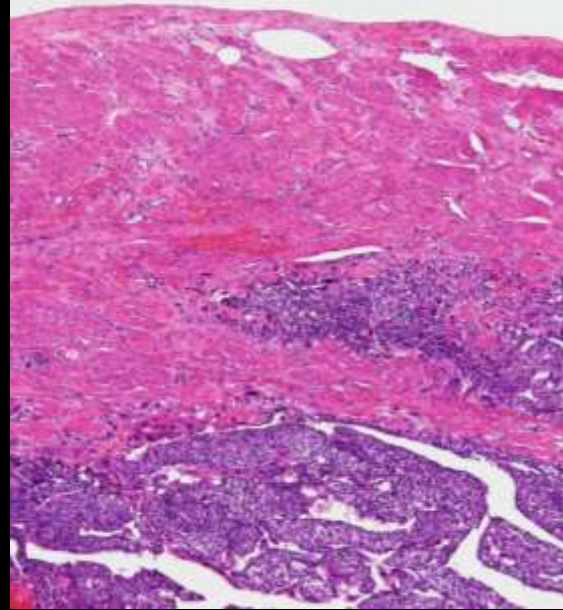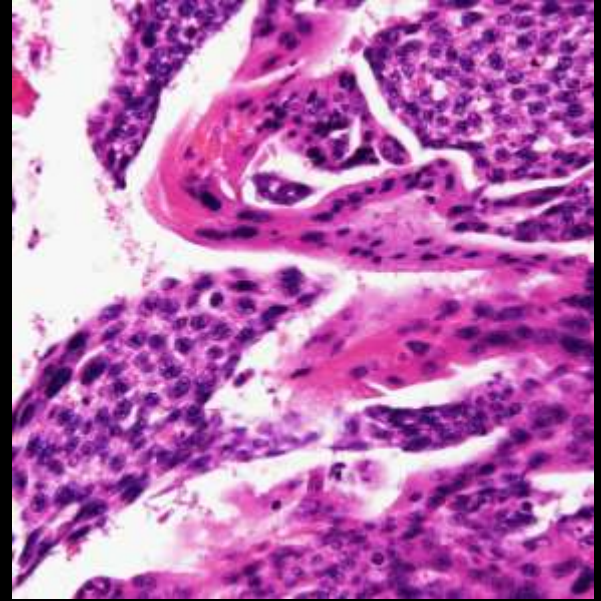

動脈相axial

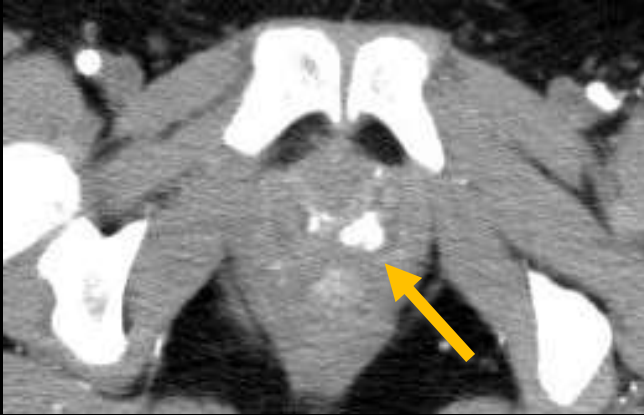

動脈相sagittal

