頭部MRI

その後の経過



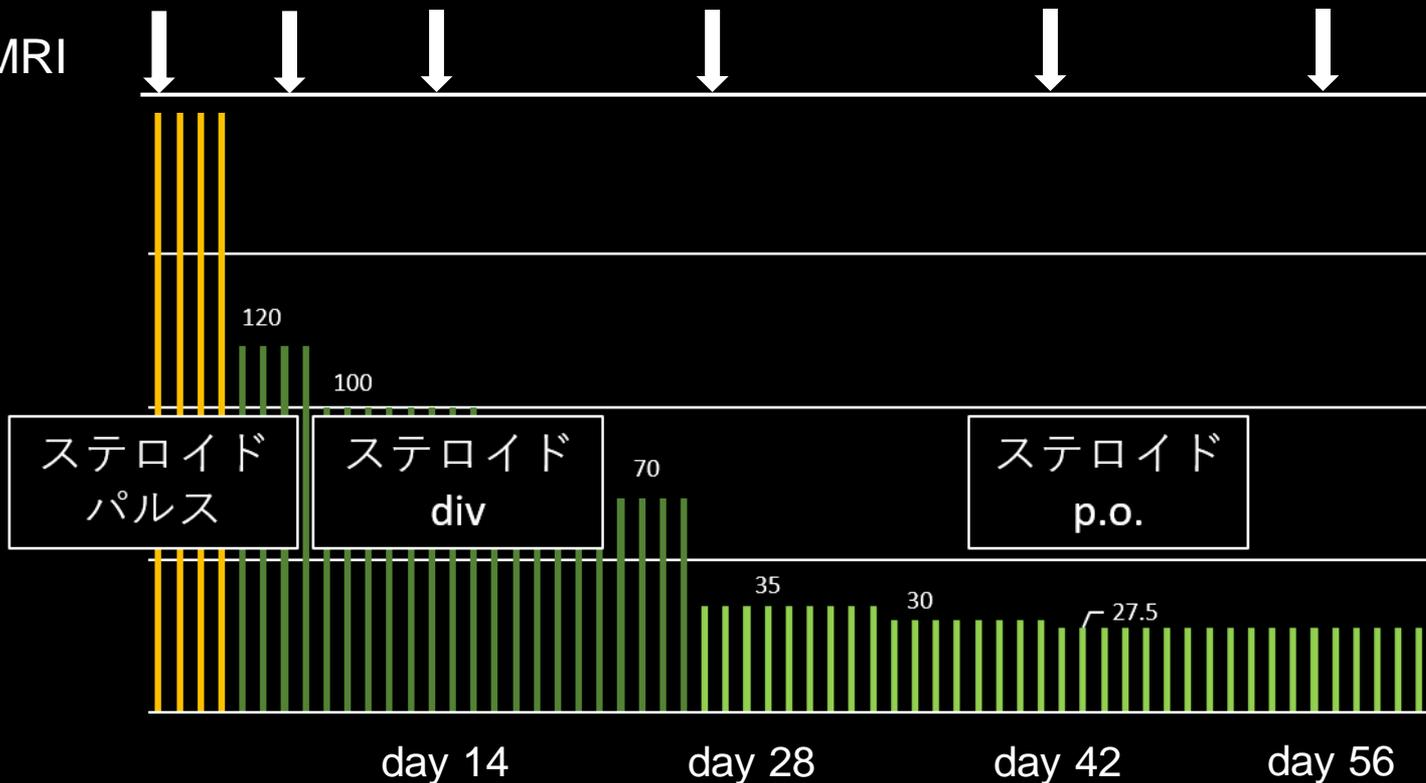

生検



複数回、生検するも、診断に至らず  
再度皮膚生検、肝生検施行にて、確定診断

頭部MRI

↓ ↓ ↓ day 14 day 28 day 42 day 56 ↓ ↓

F  
L  
A  
I  
R

D  
W  
I



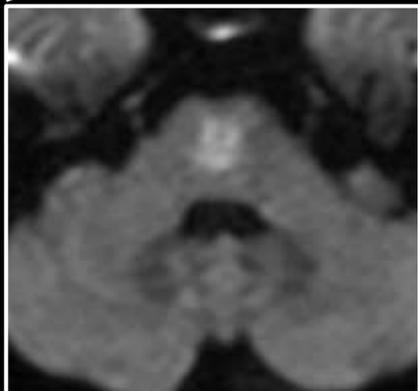

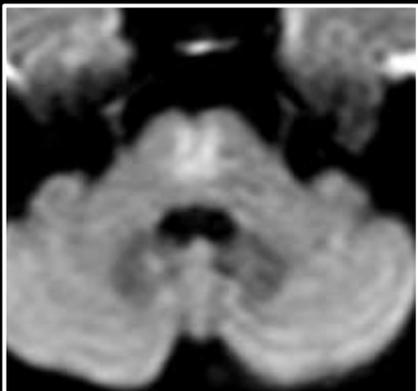

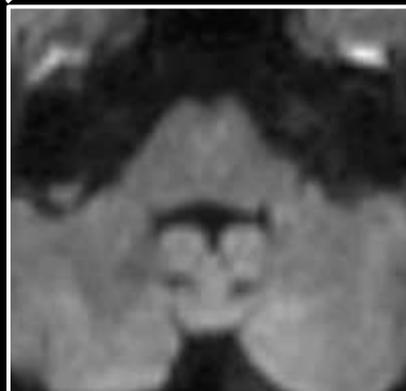

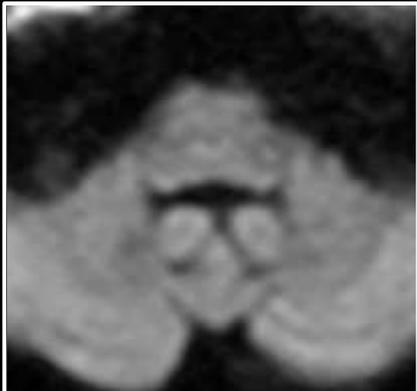

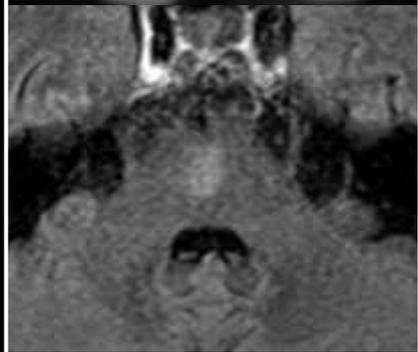

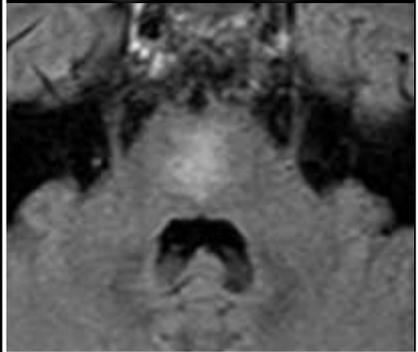

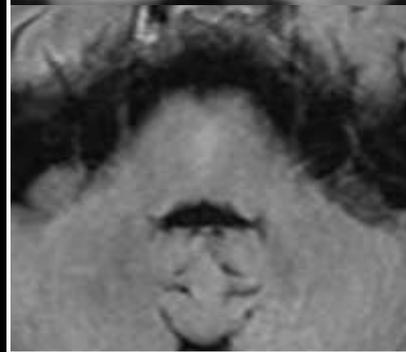

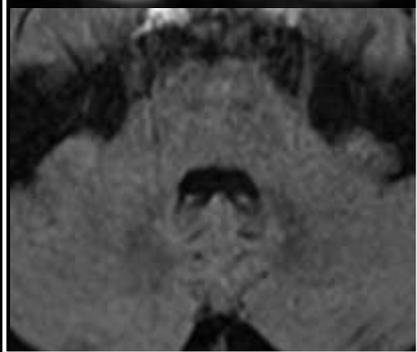

橋病変は、経時的に軽減