



MRI : T2WI

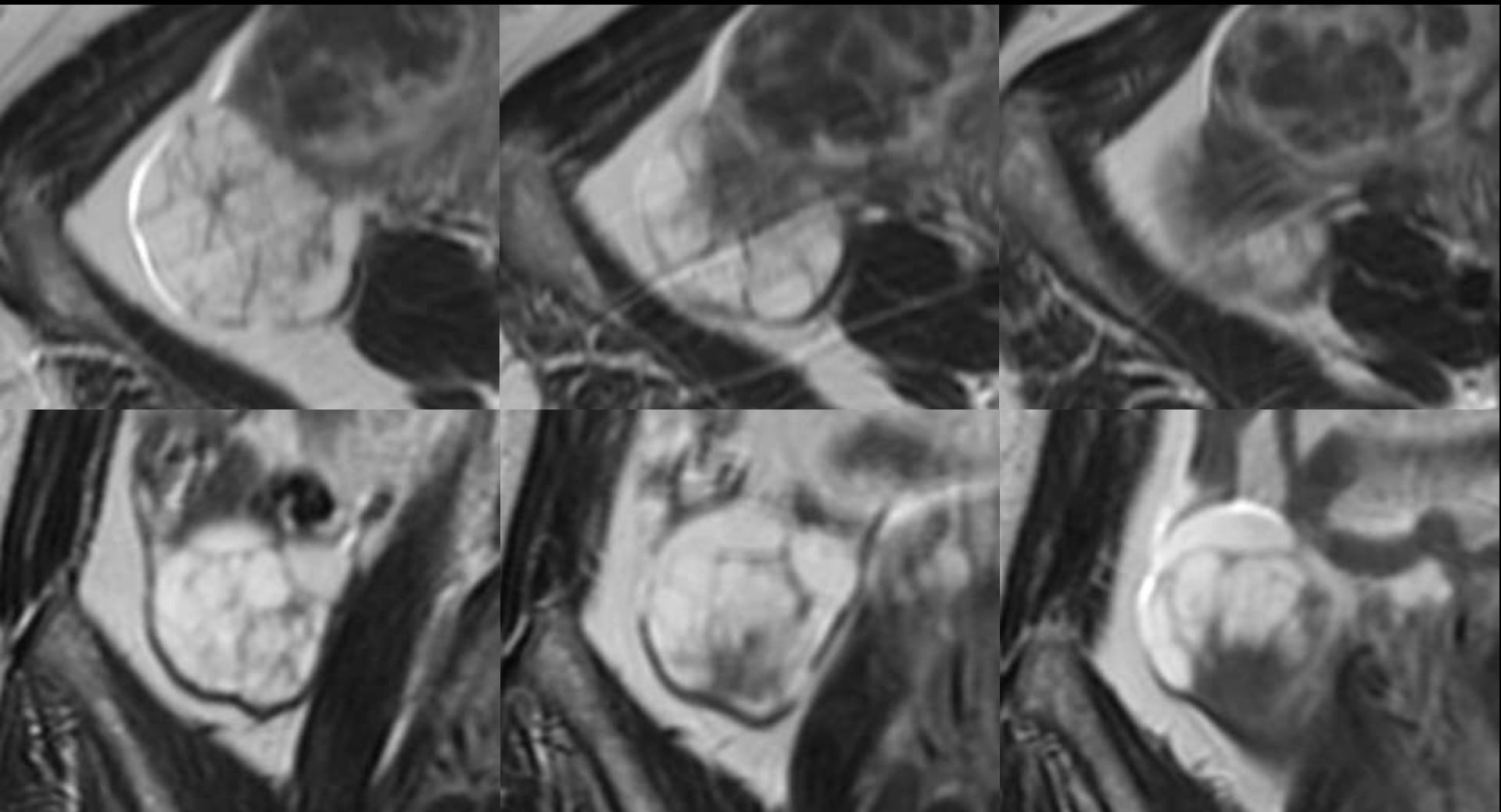

T2WI:軸位断(上)・冠状断(下)

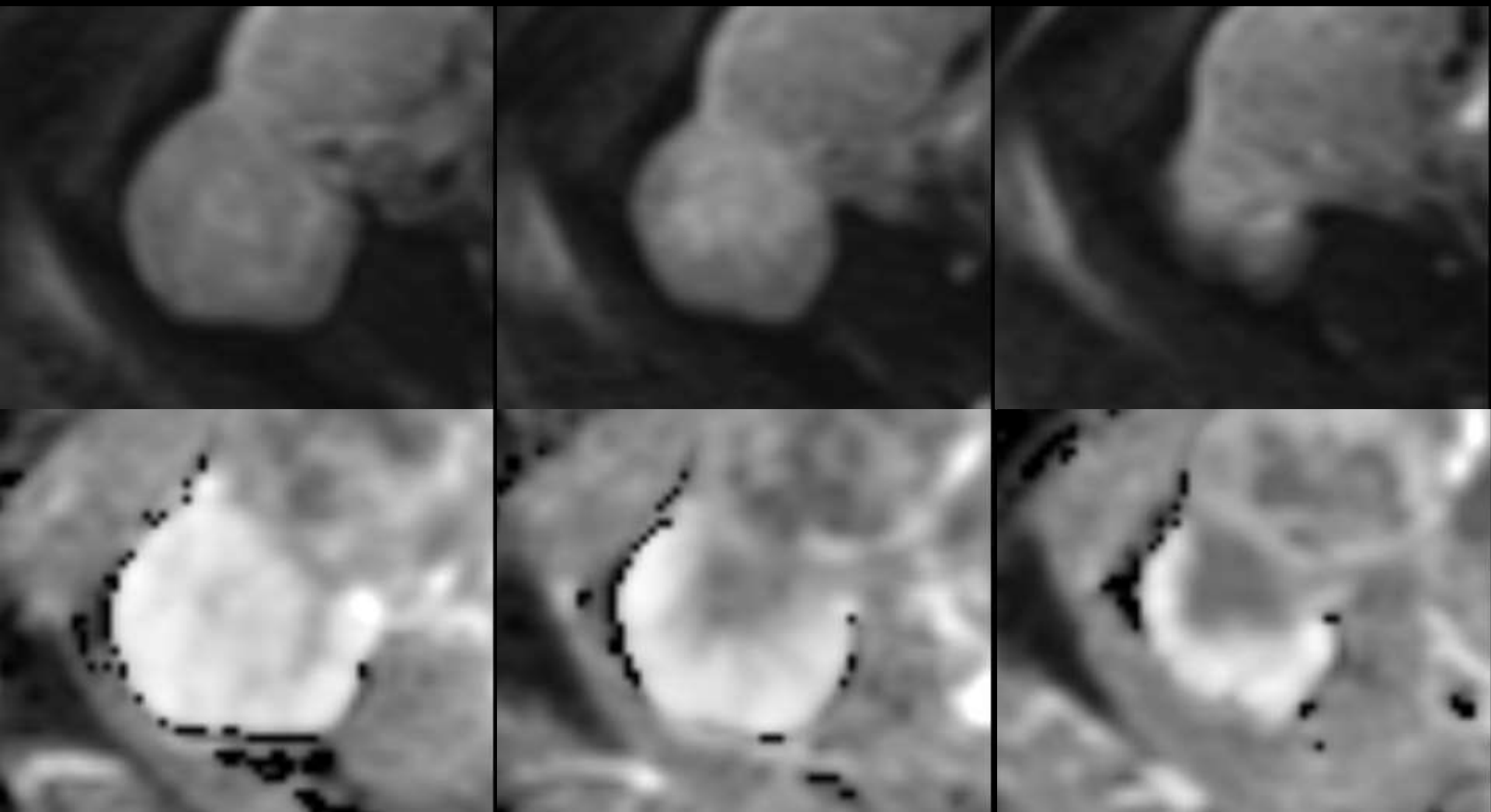

DWI(上)・ADC map(下)



脂肪抑制T1WI: 単純(上)・造影(下)

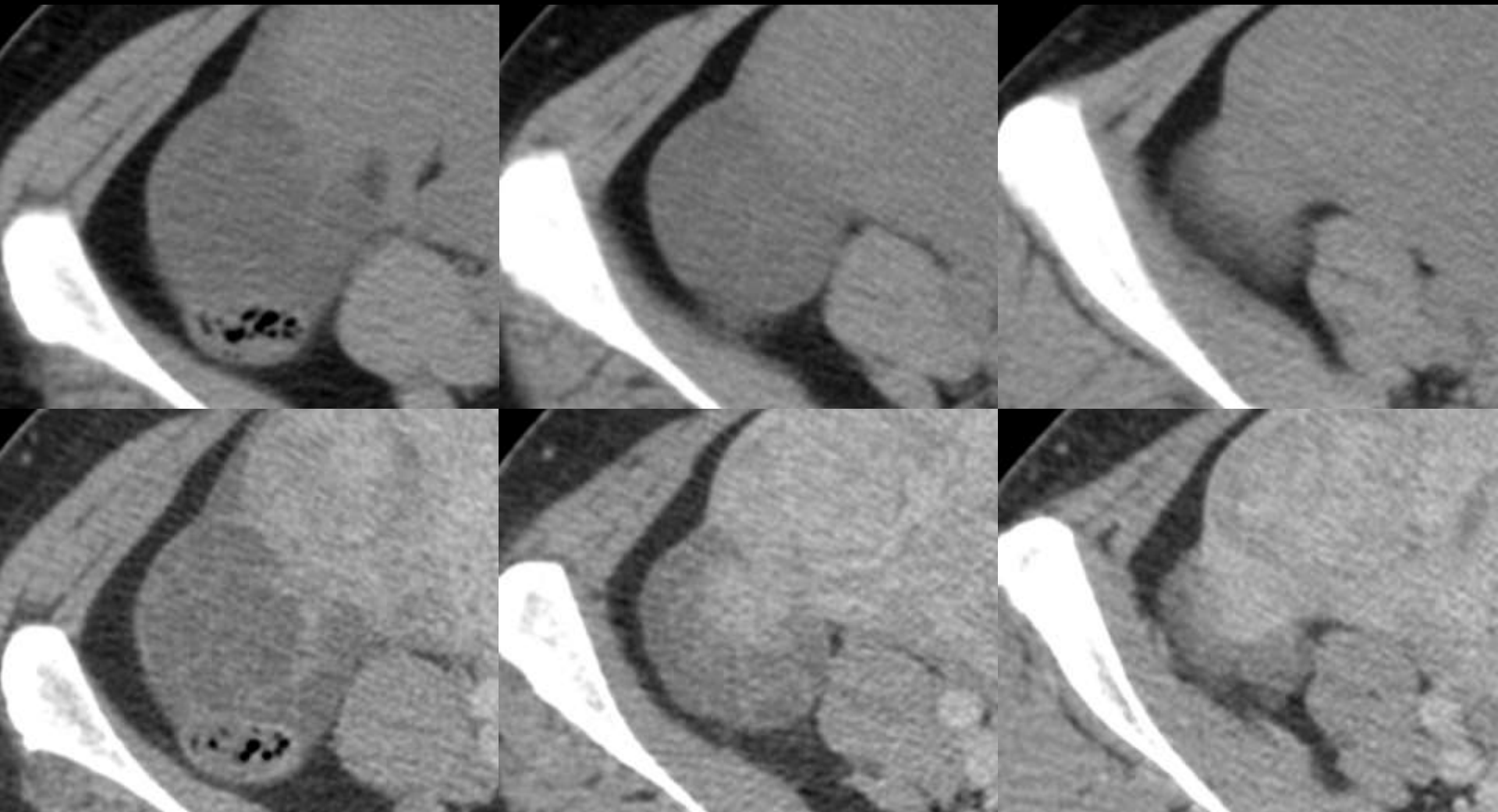

CT: 単純(上)・造影(下)