



T1WI fat-sat AXL

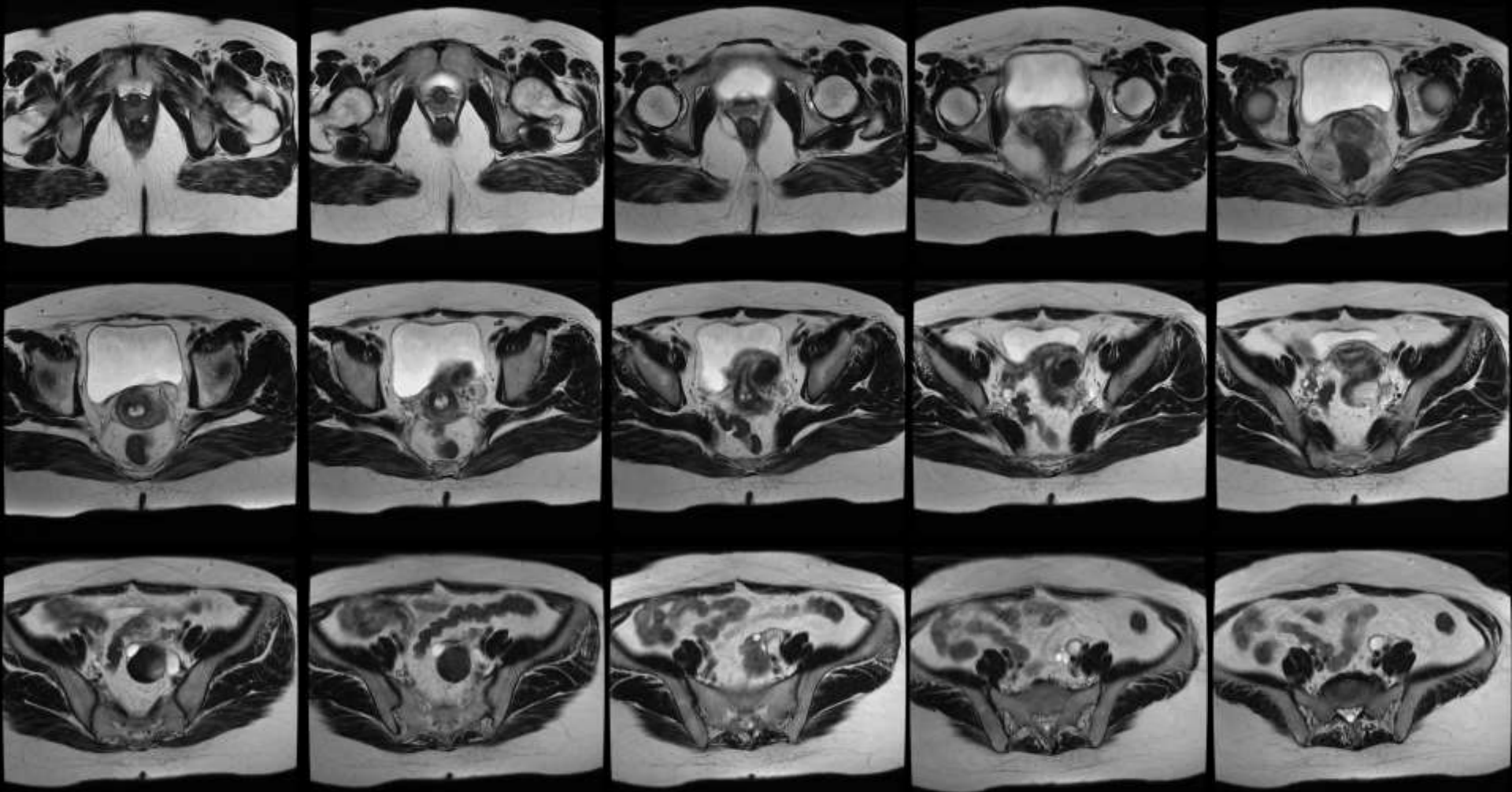

T2WI AXL

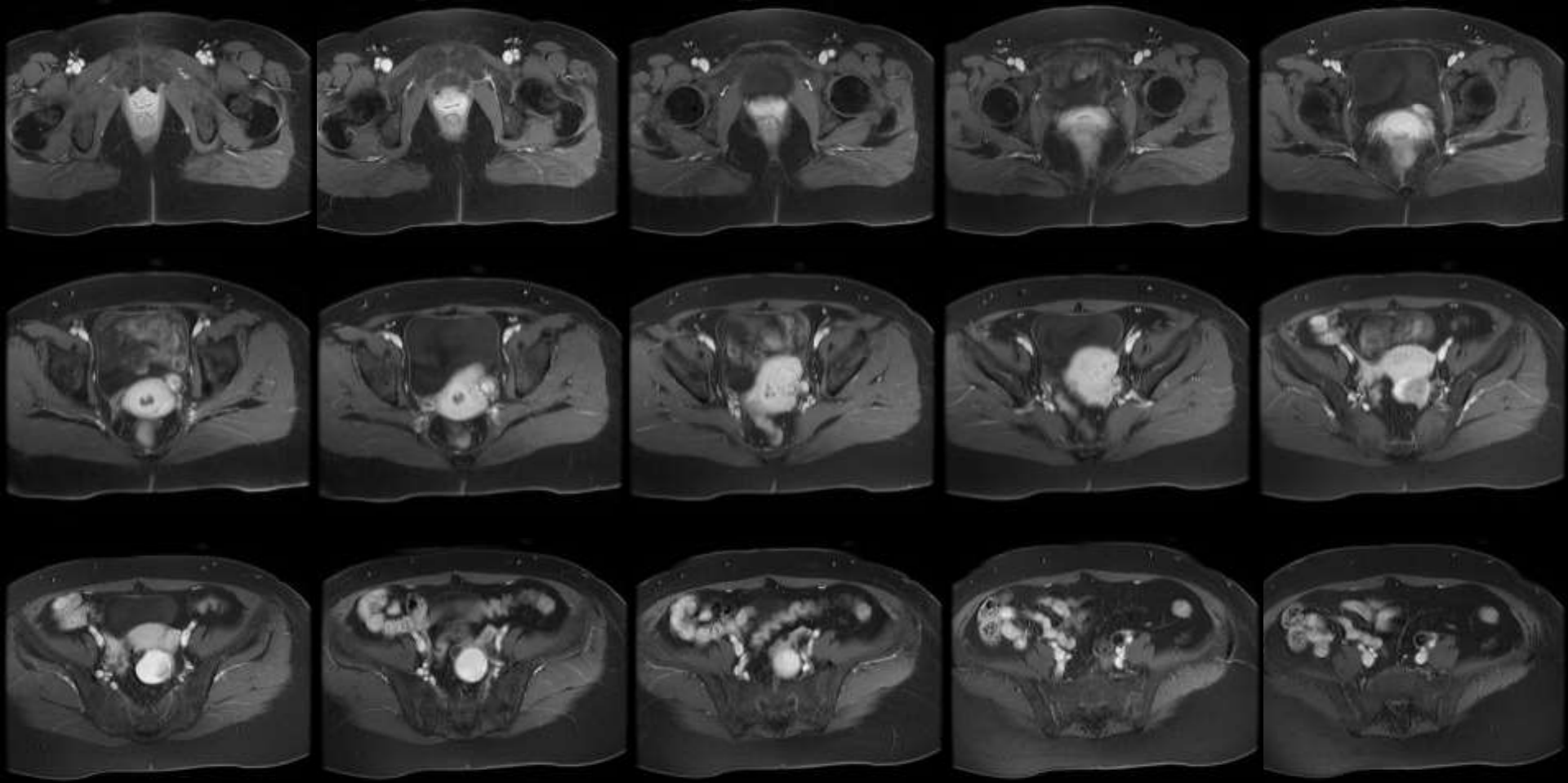

T1WI CE fat-sat AXL

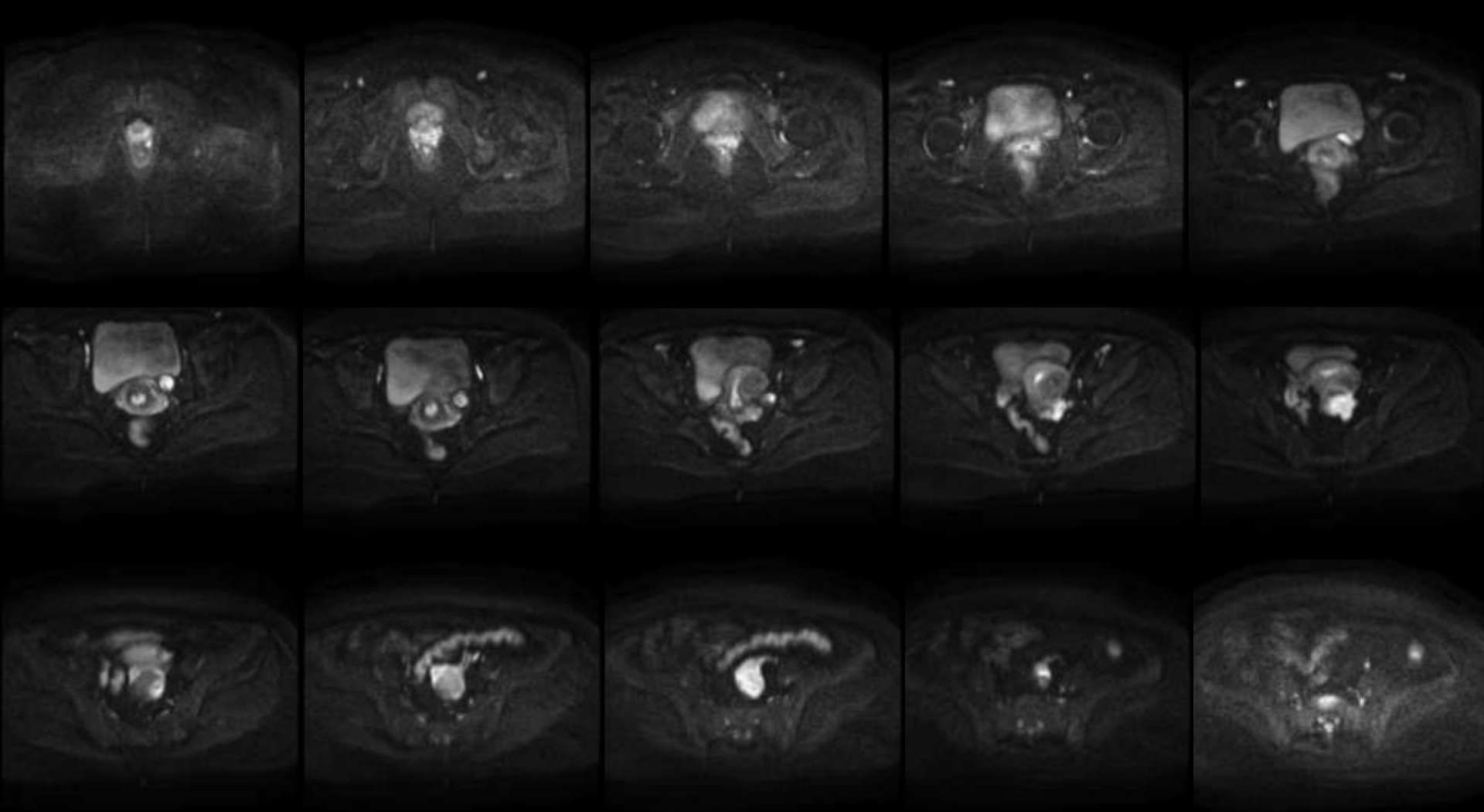

DWI AXL

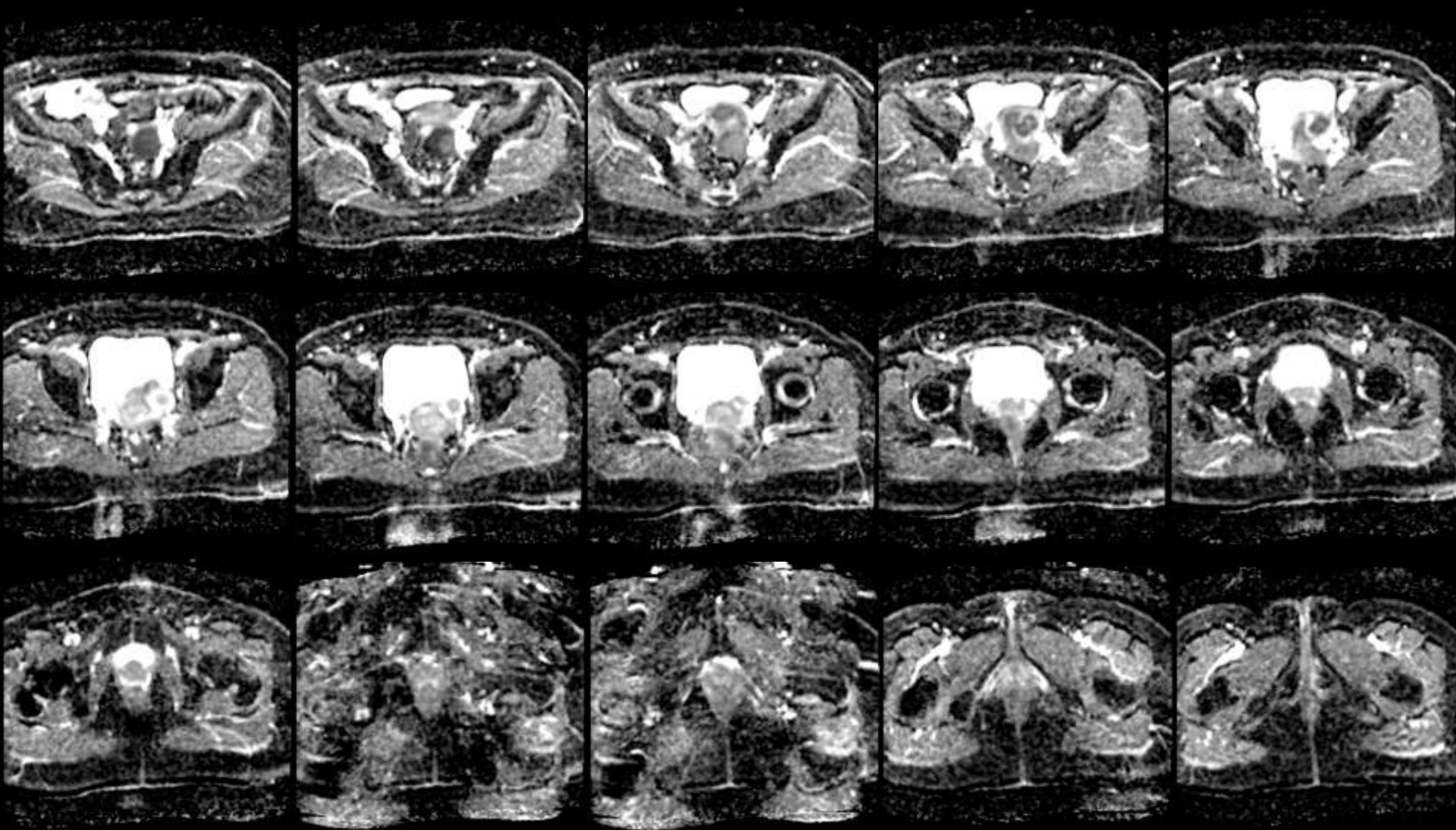

ADCmap AXL

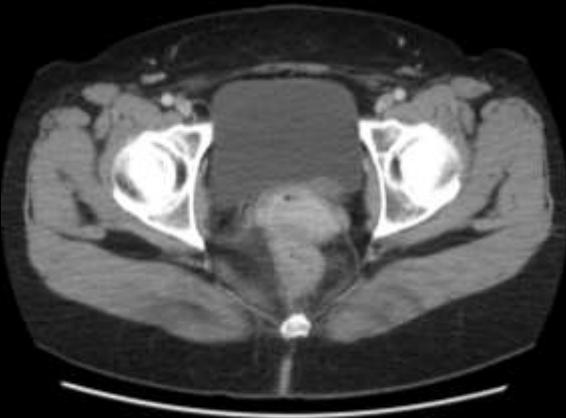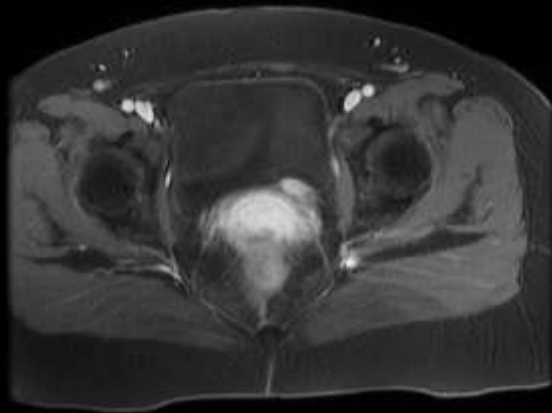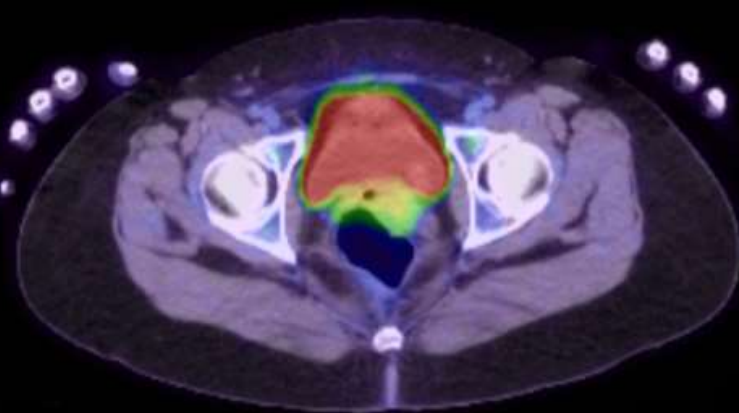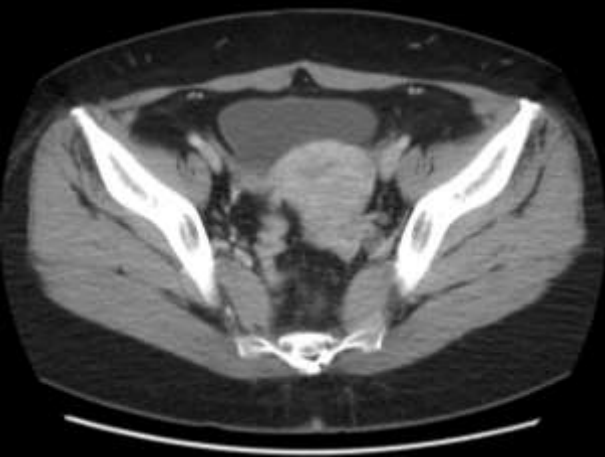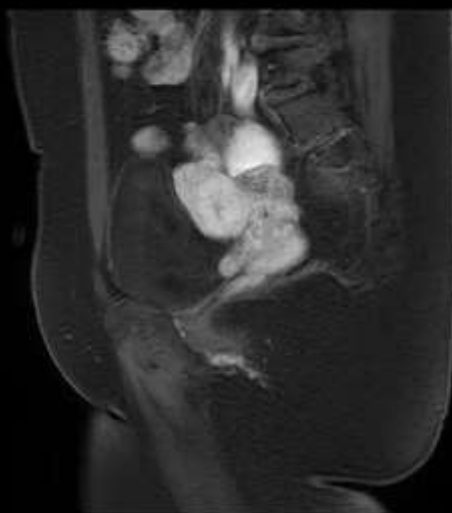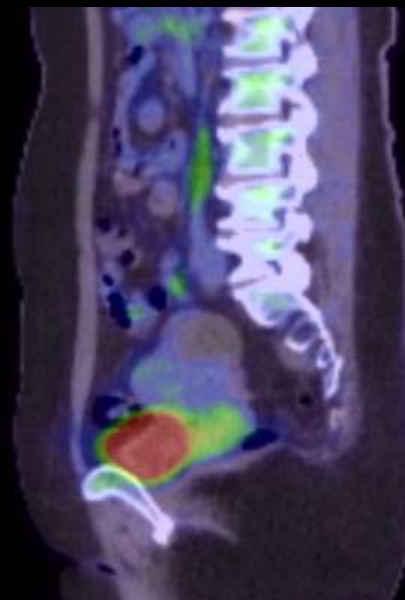

腹部造影CT

腹部MRI T1WI CE fat-sat

FDG-PET/CT

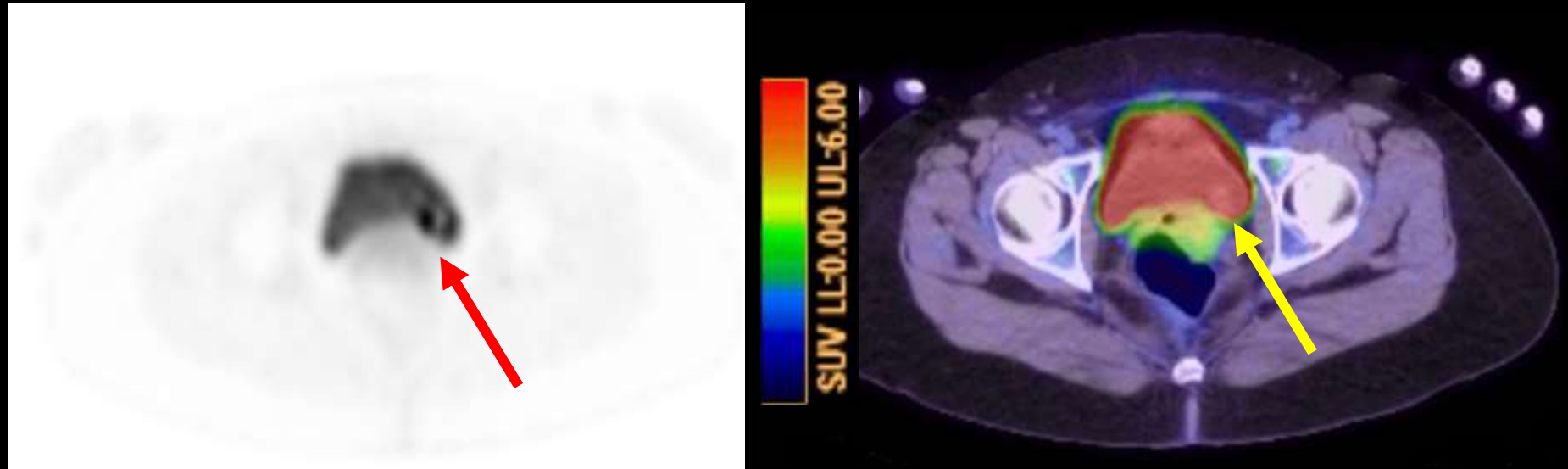

PET/CT画像 AXL

尿管内腫瘍 SUVmax:18.1

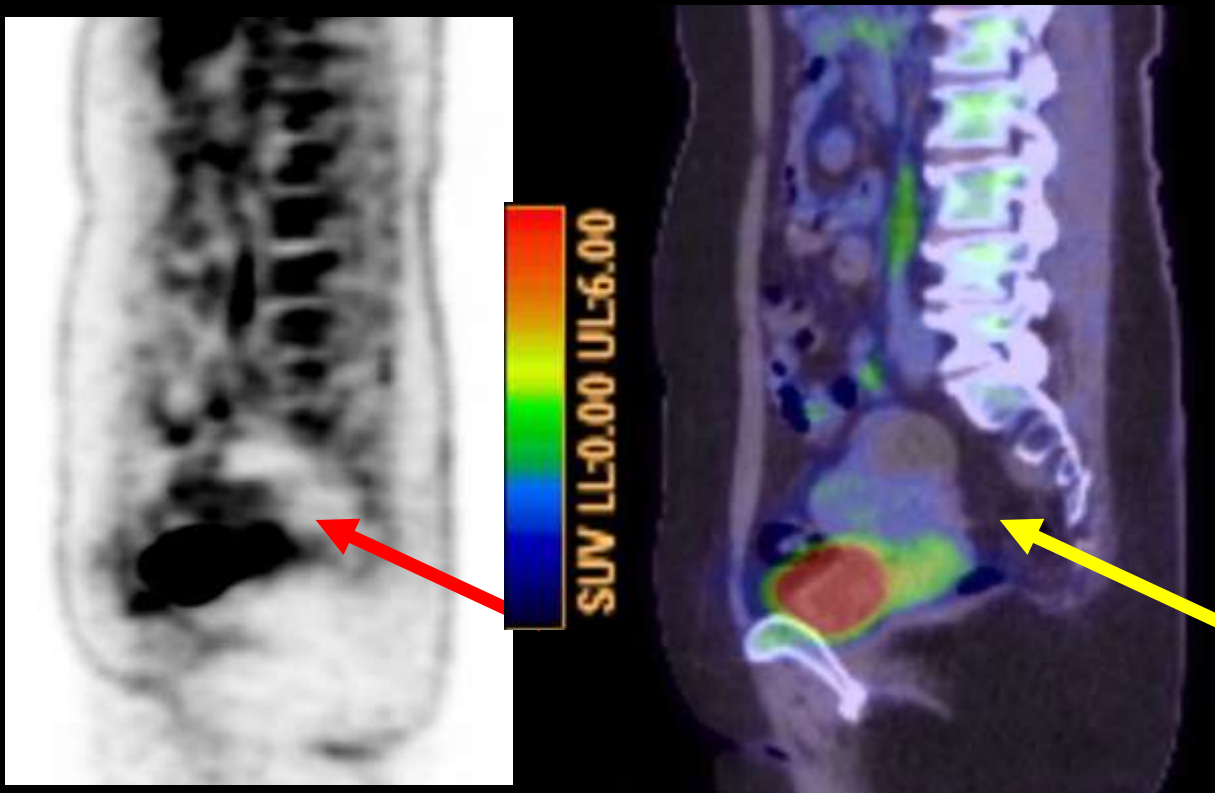

PET/CT画像 SAG  
左卵巣背側下方の充実部分 SUVmax:1.89