造影CT



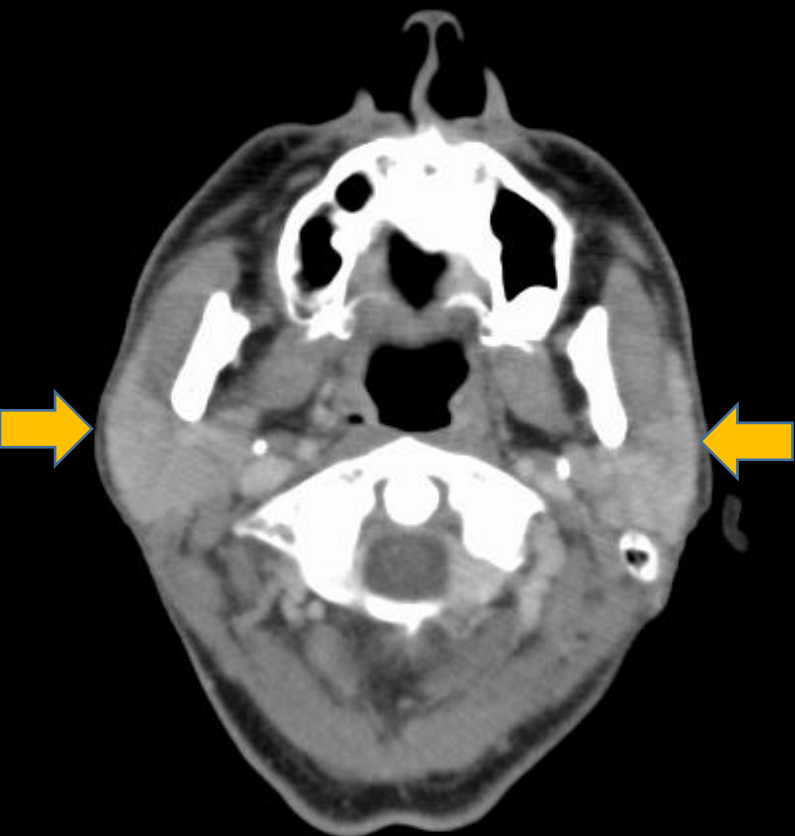

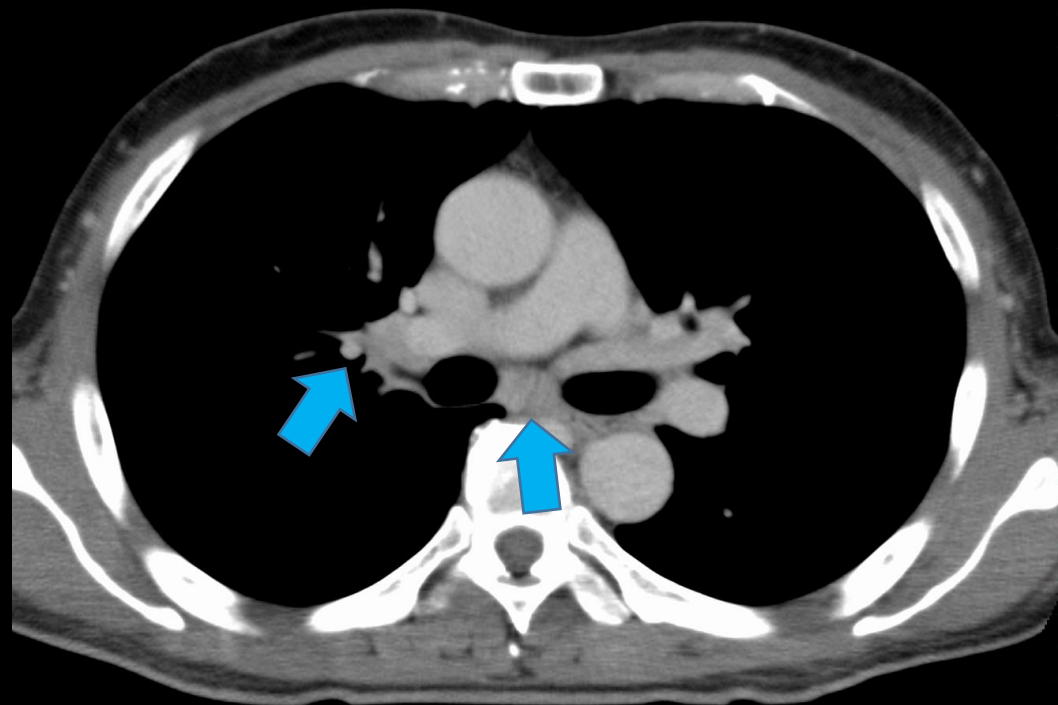

# 造影CT

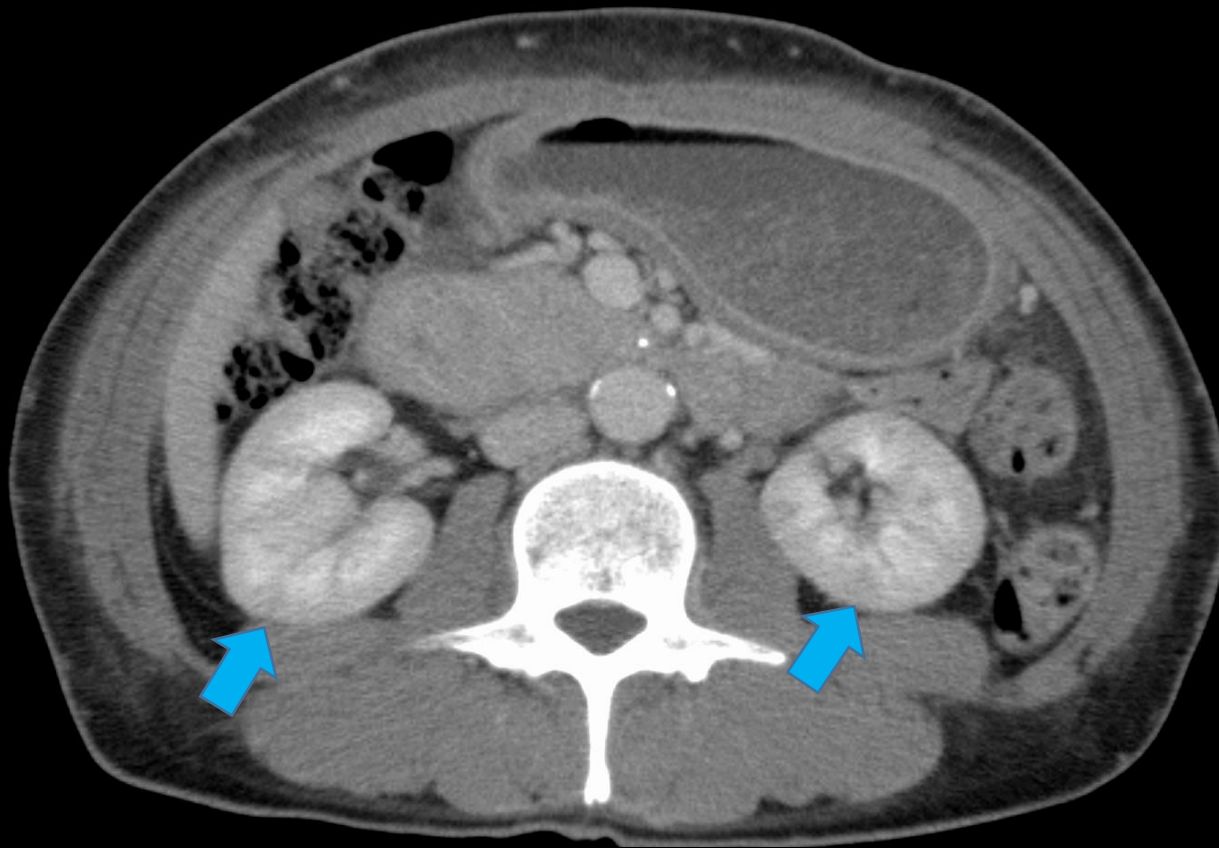

# FDG-PET/CT 早期像 他院撮影

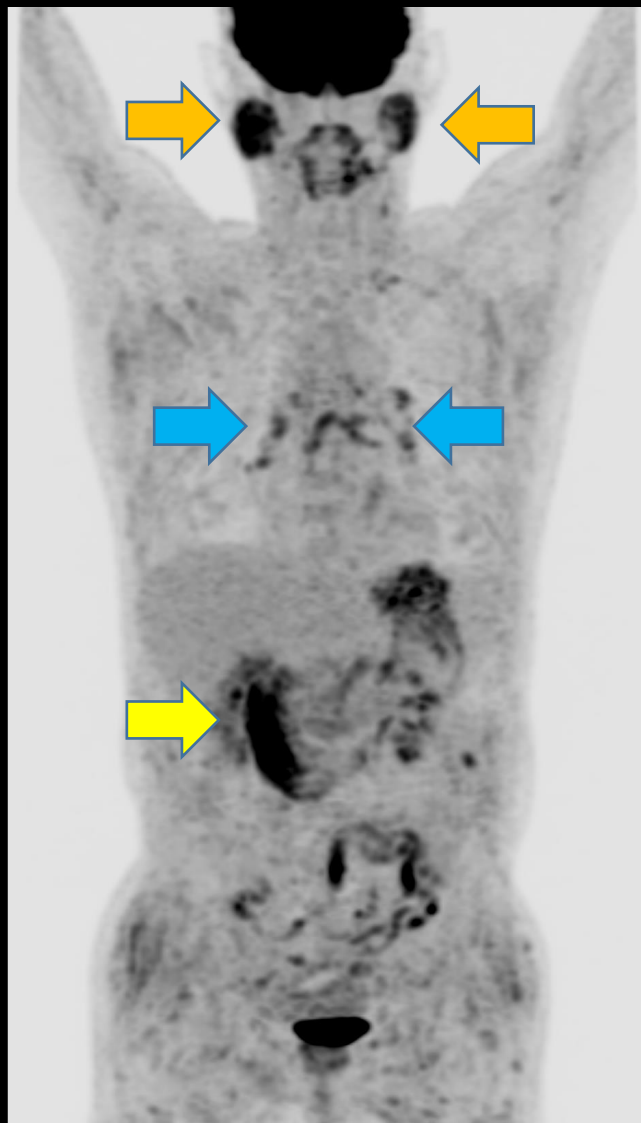

FDG-PET/CT 早期像 他院撮影

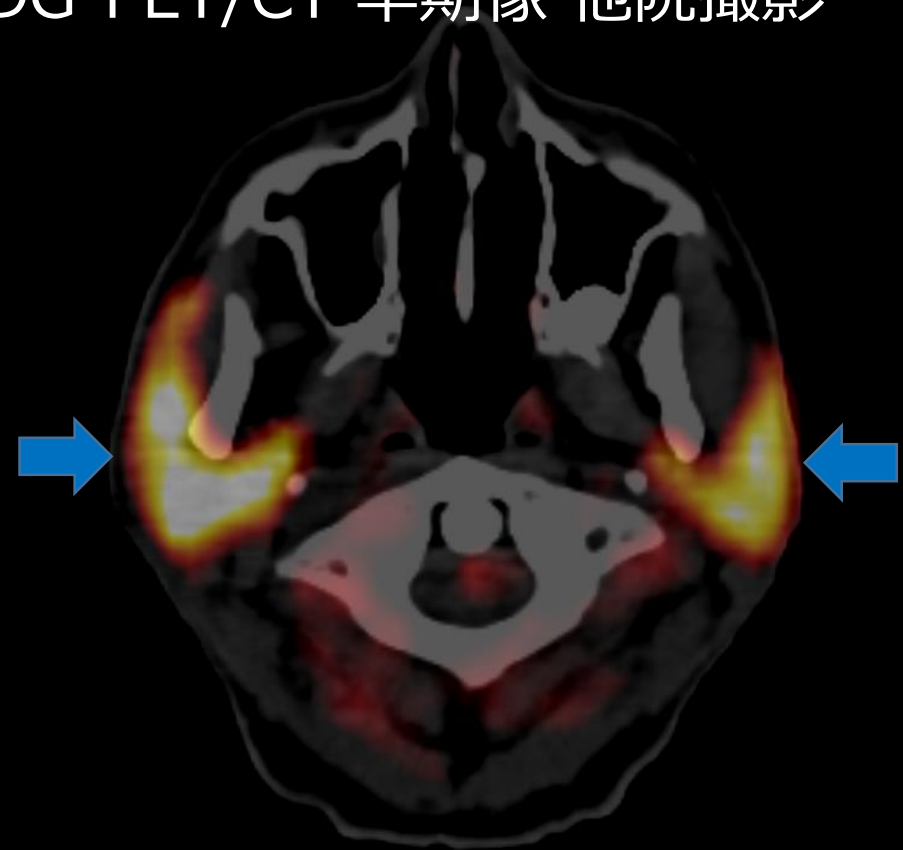

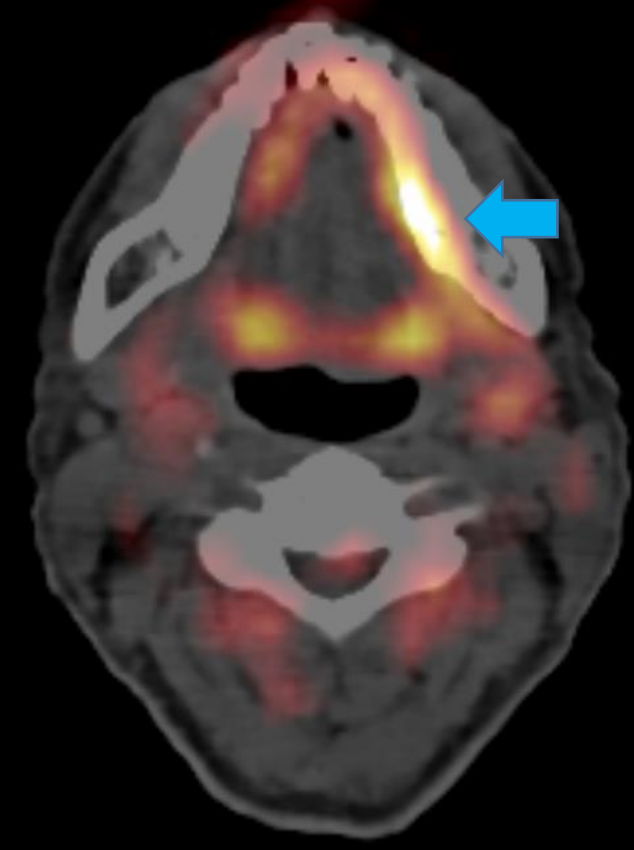

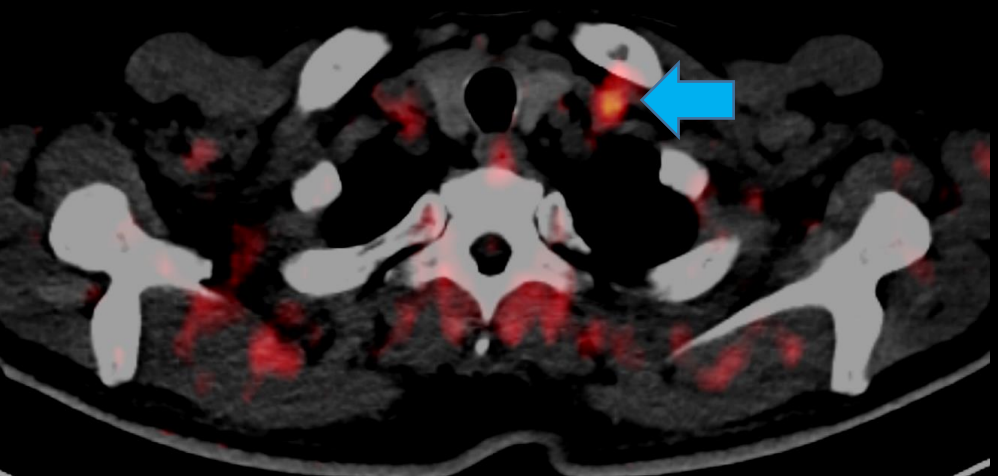

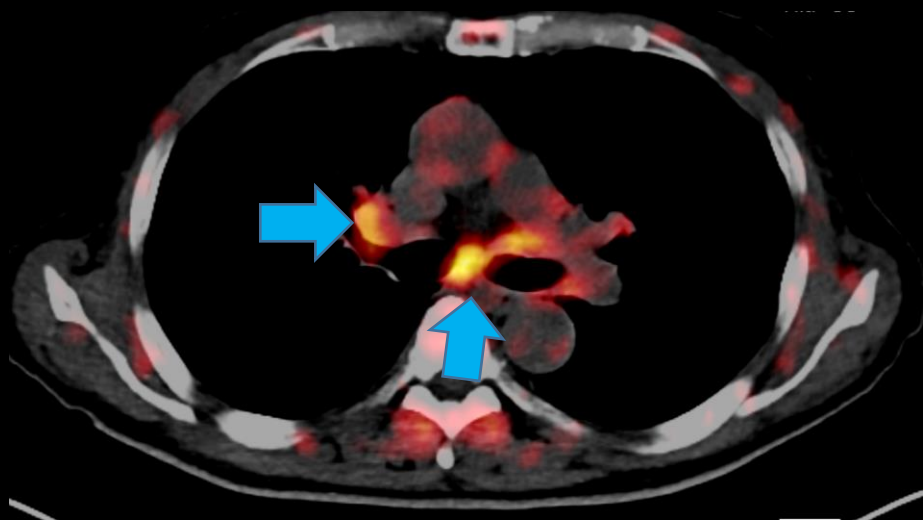

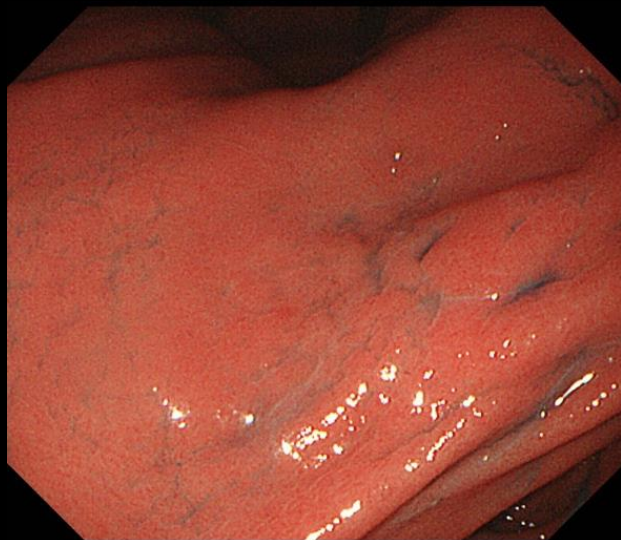

胃体部小湾側



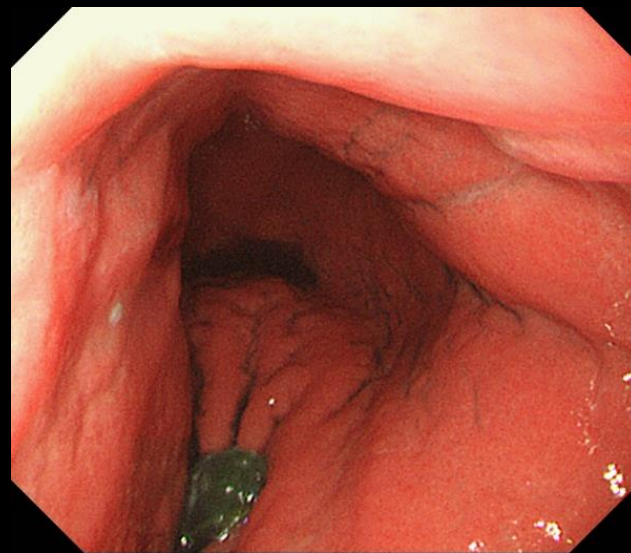

胃体上部



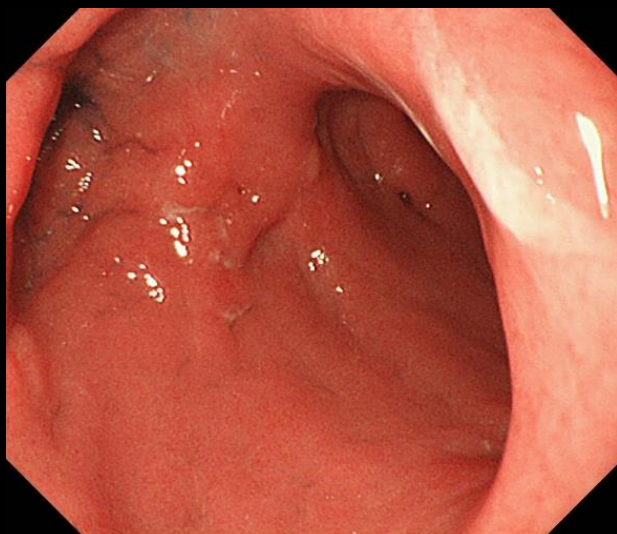

胃体部大湾側



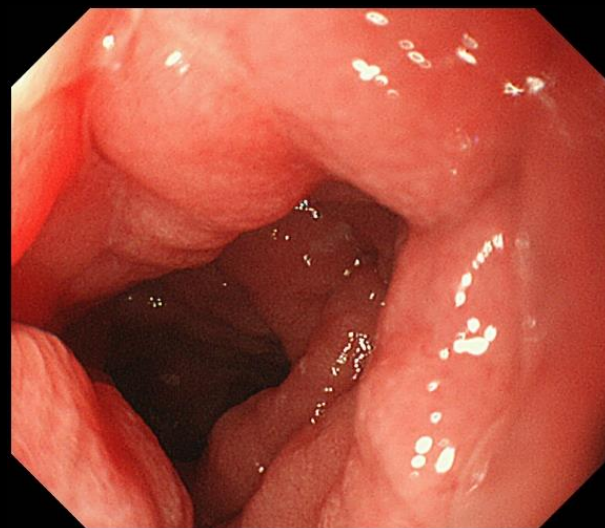

十二指腸球部