

# CECT : 初診時

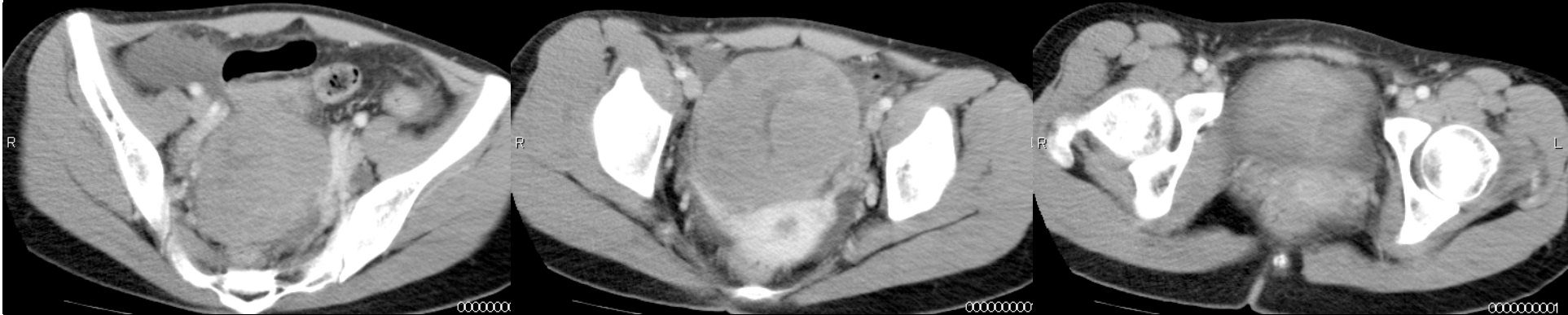

# MRI : 20日後

## T1WI

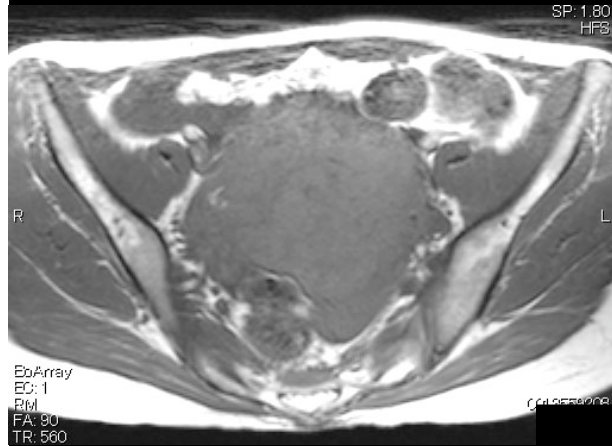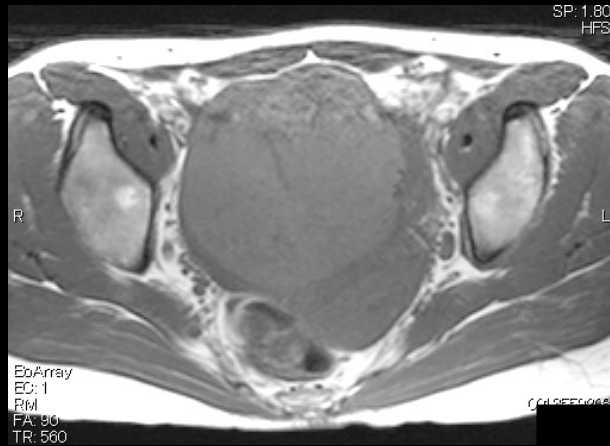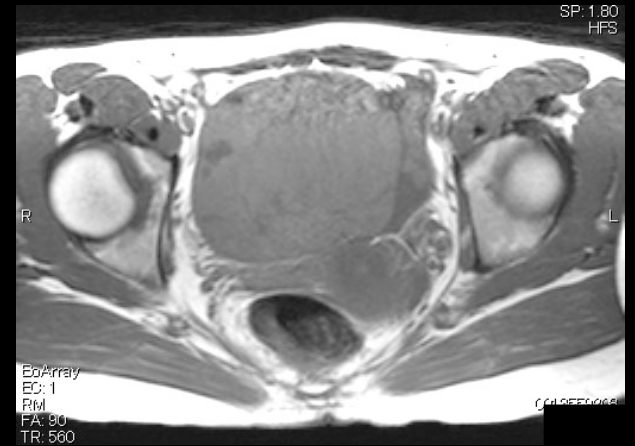

## T2WI

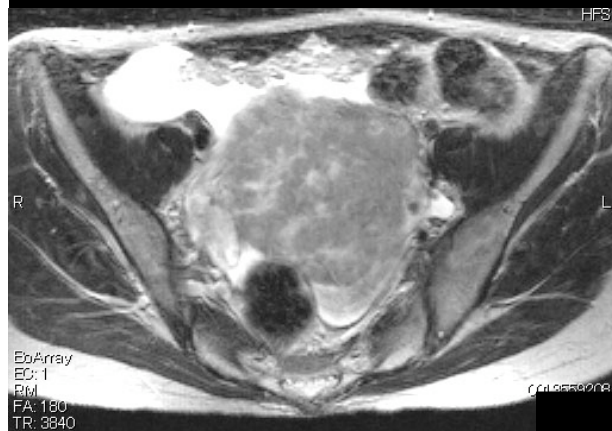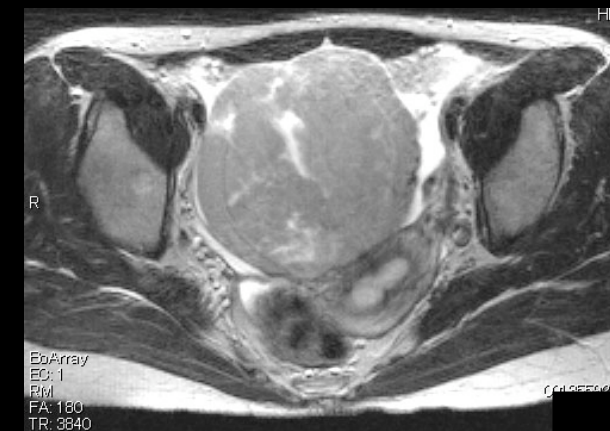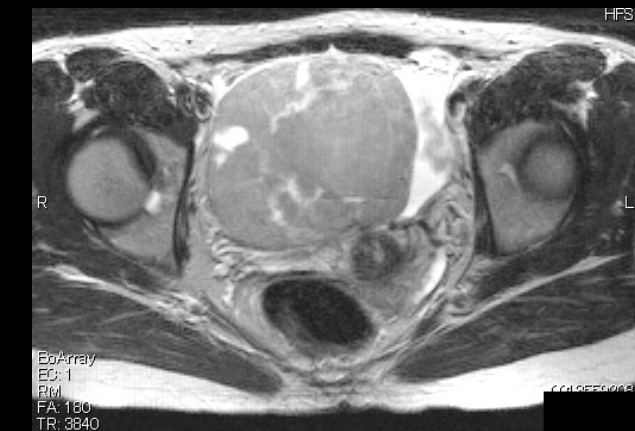

## T2WI Sagittal

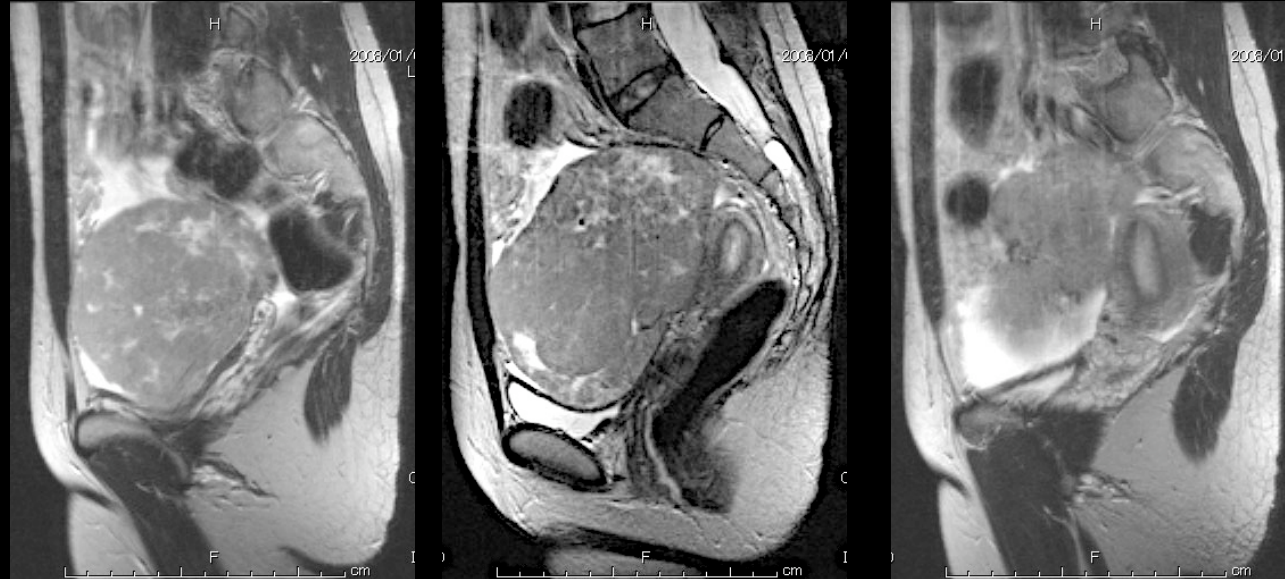

## Gd-T1WI

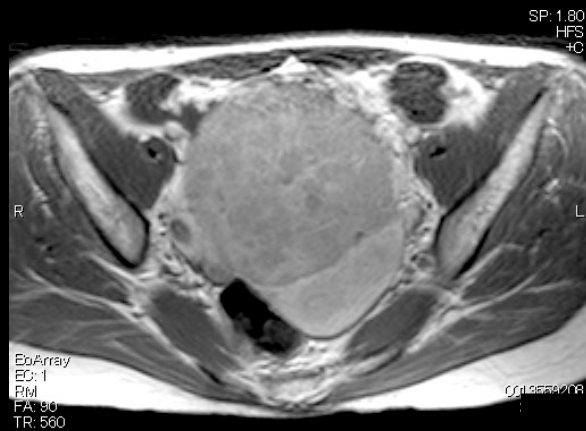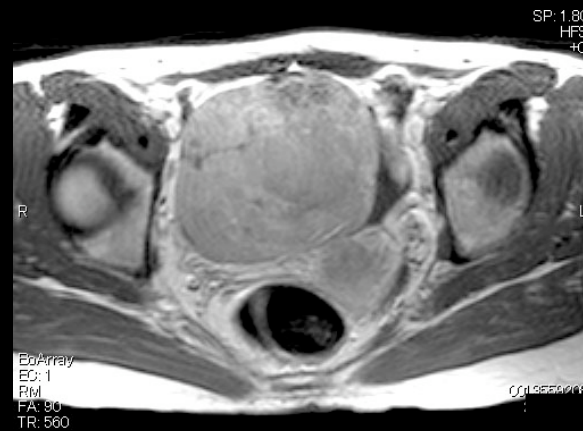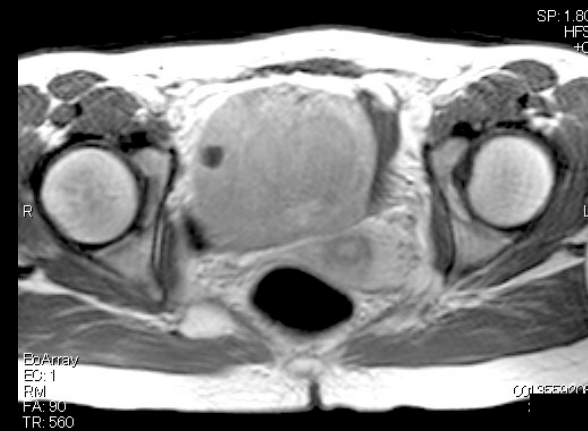

# Gd-satT1WI sagittal

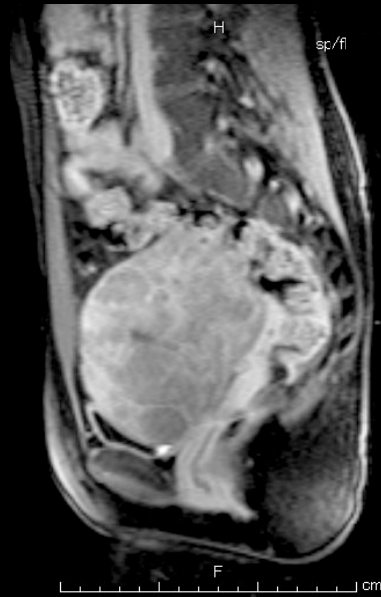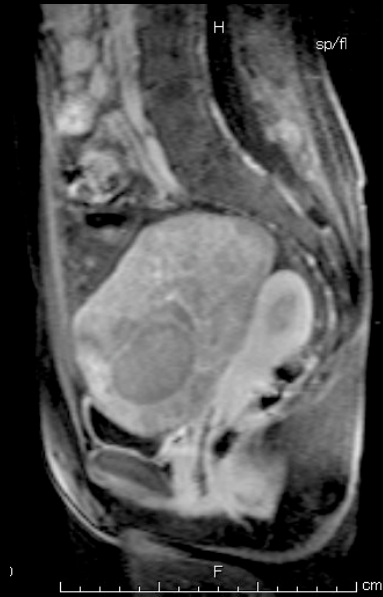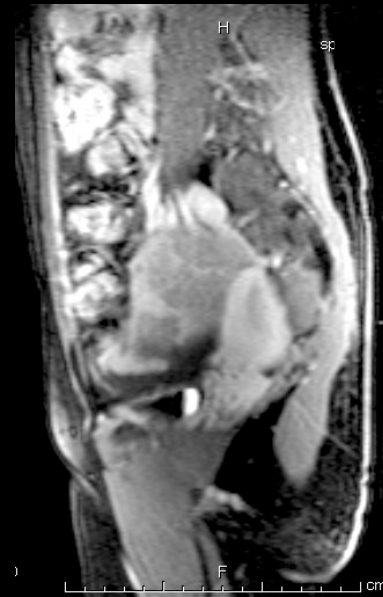

# DWI

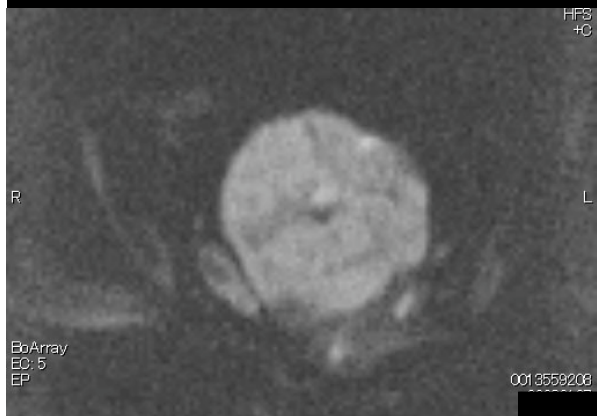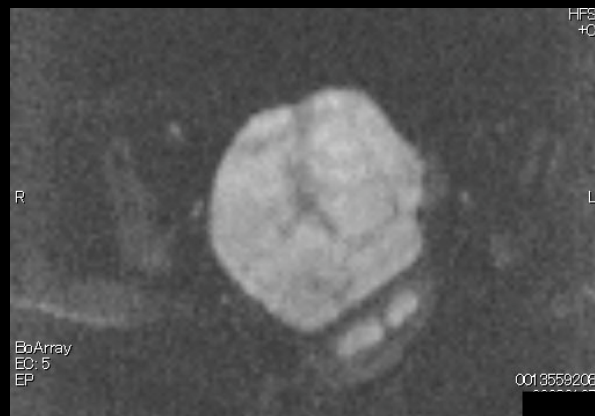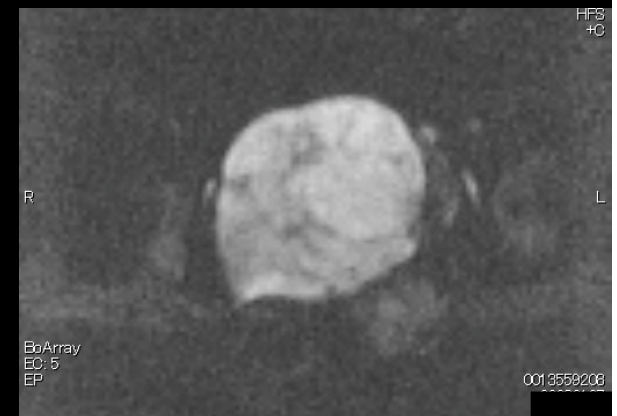

# MRI : 5ヶ月後

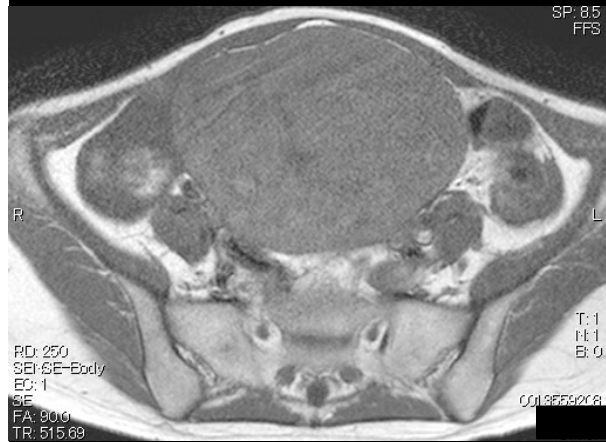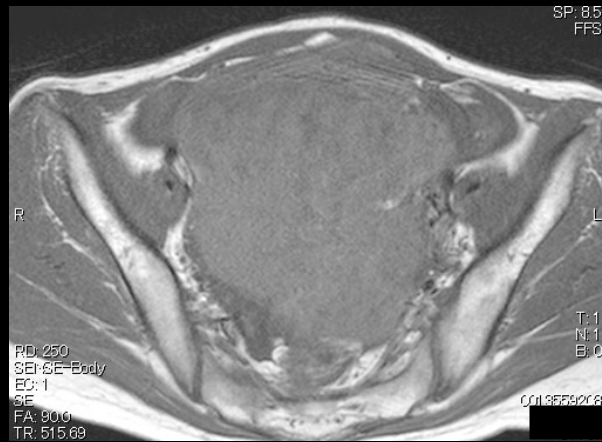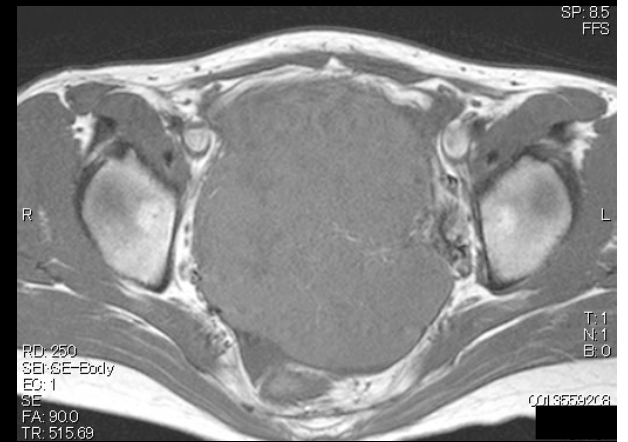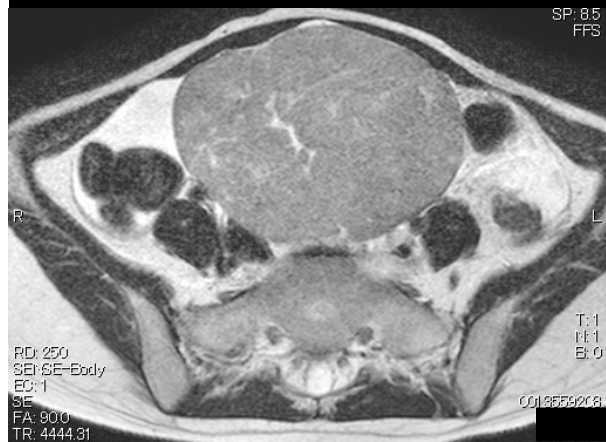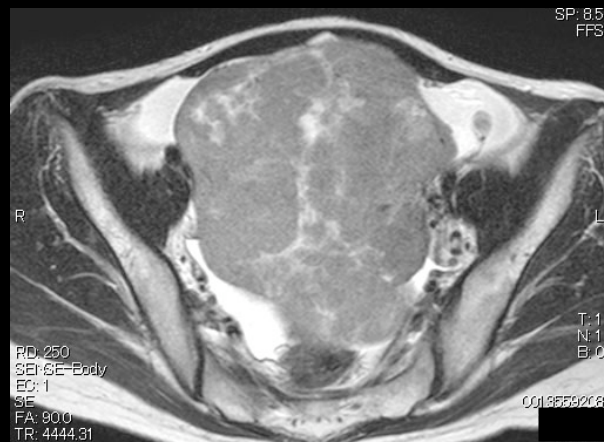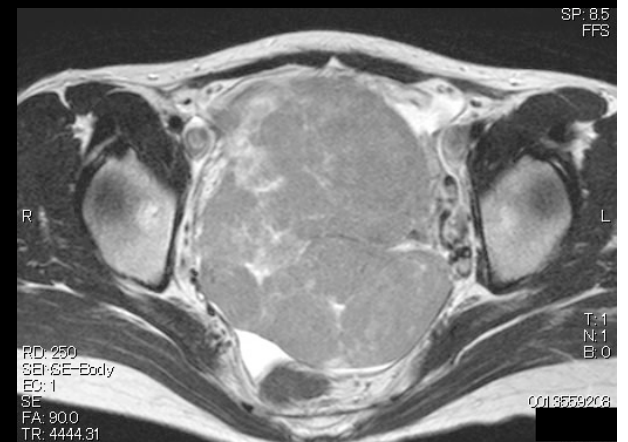

T1WI,  
T2WI

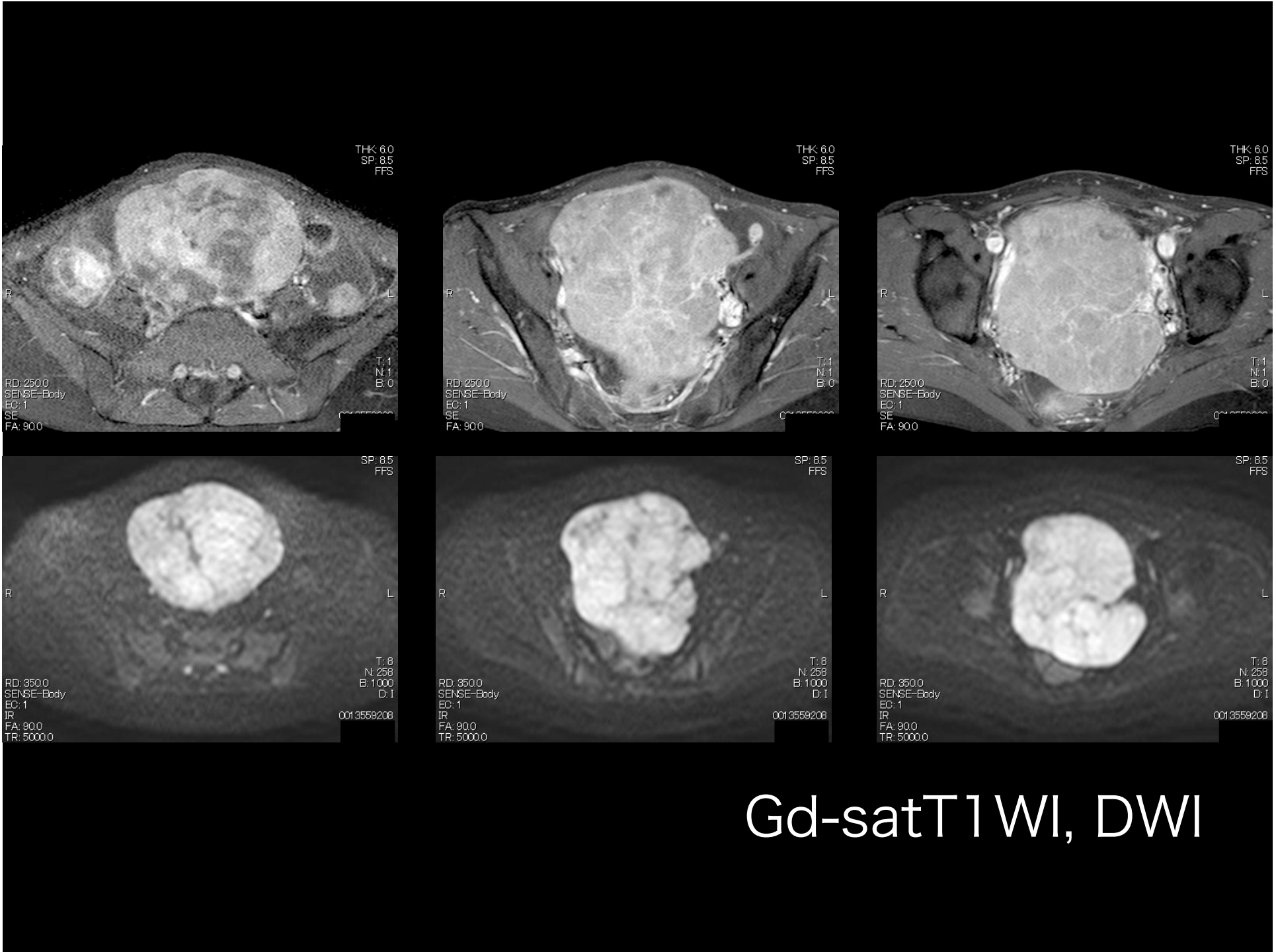

Gd-satT1WI, DWI