

生後9ヶ月 頭部MRI T1WI

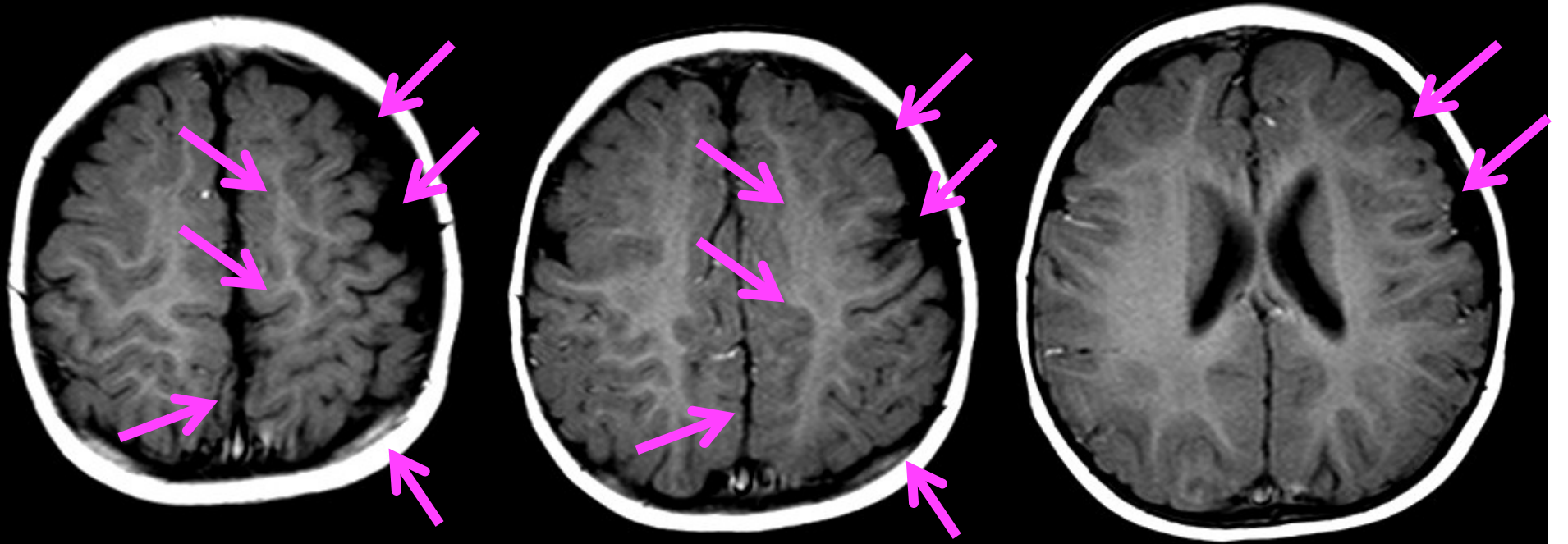

生後9ヶ月 頭部MRI T2WI

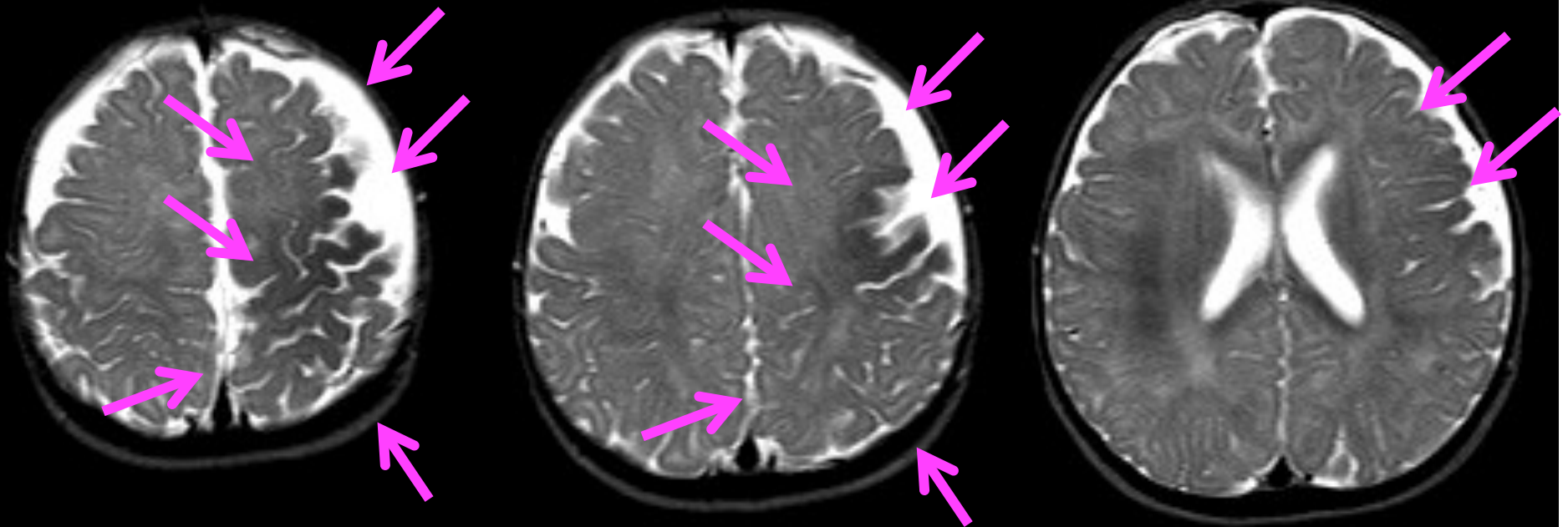

生後9ヶ月 頭部MRI

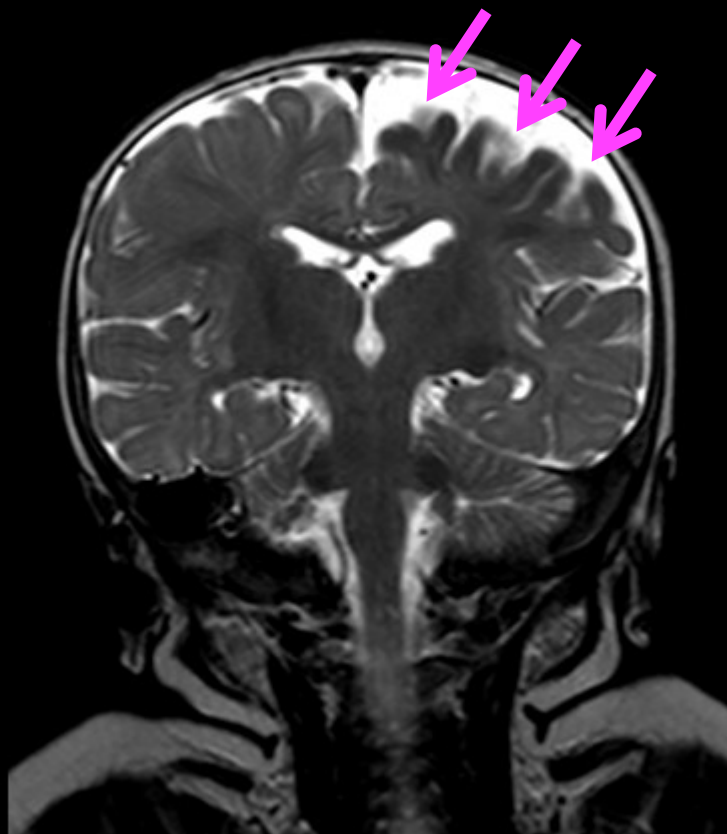

T2WI 冠状断

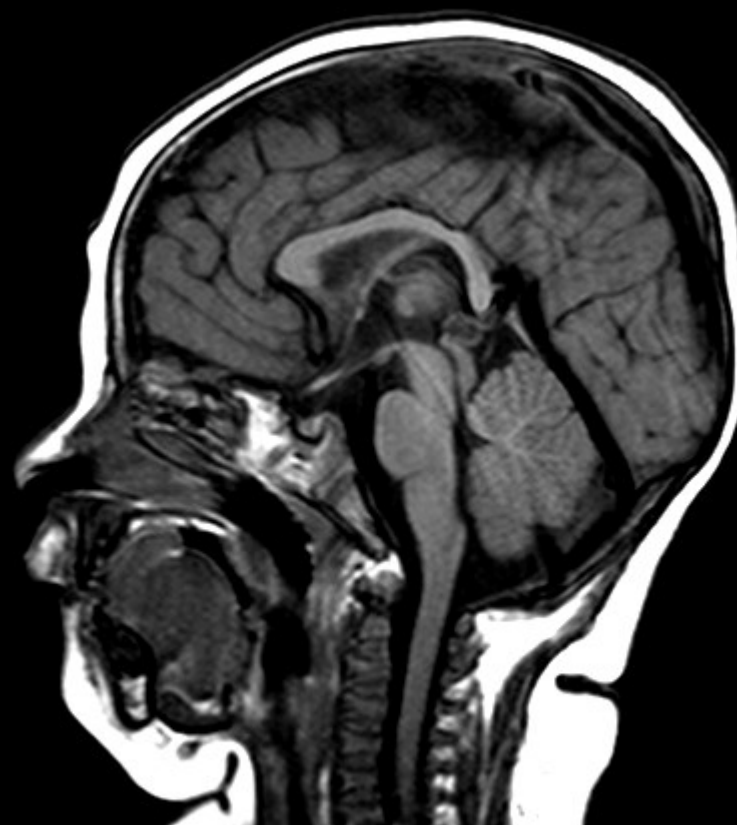

T1WI 矢状断

今回受診時 頭部CT

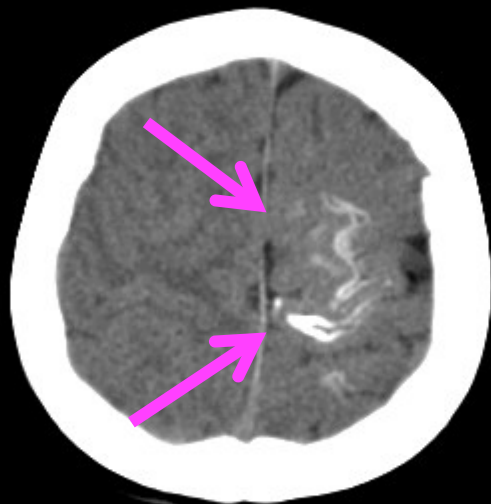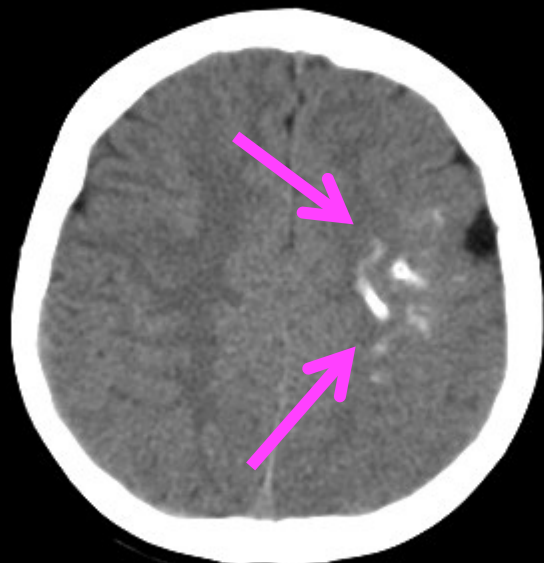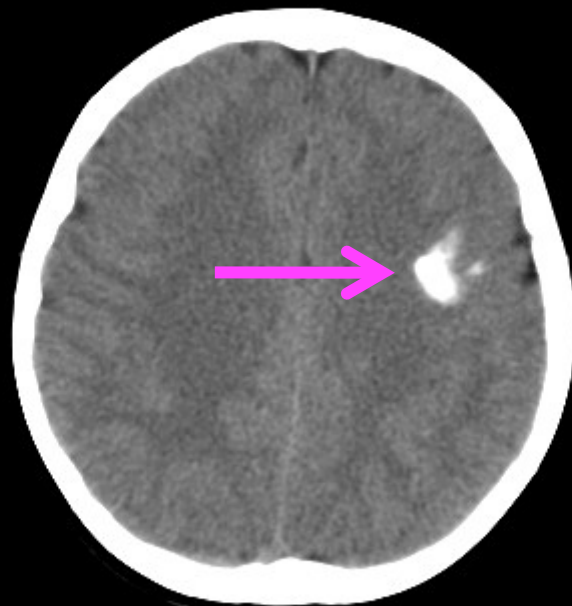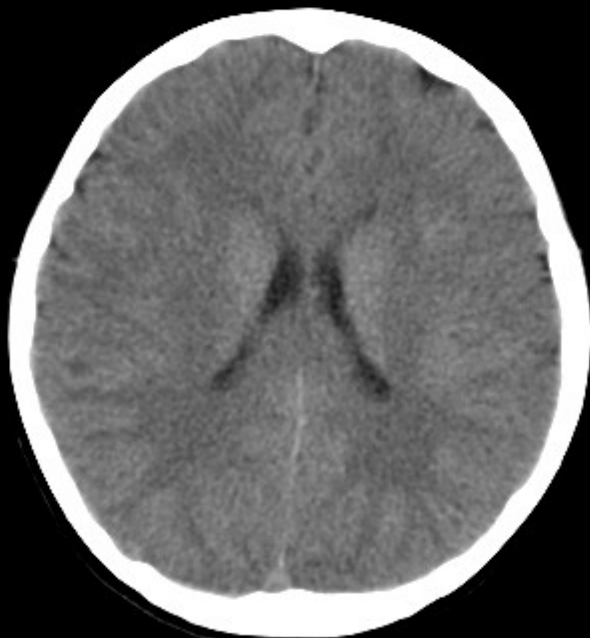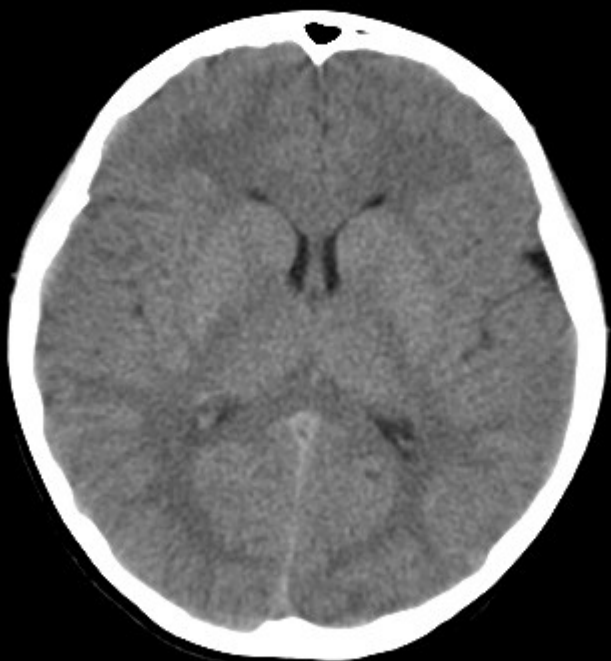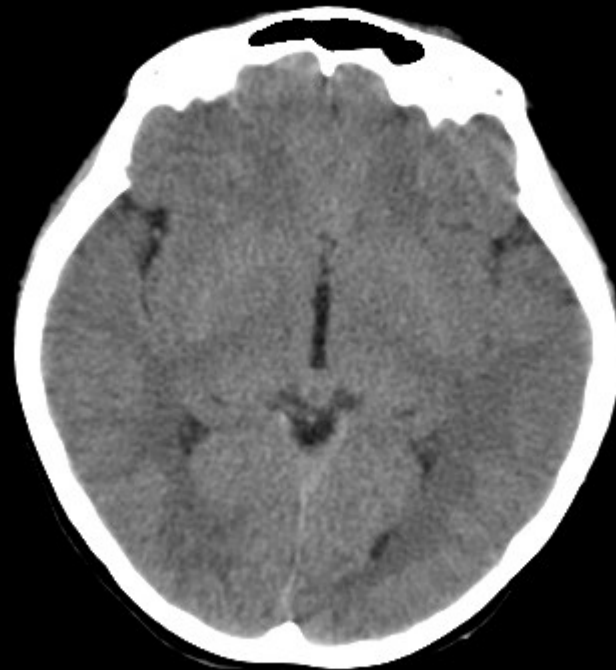

造影T1WI 軸位断

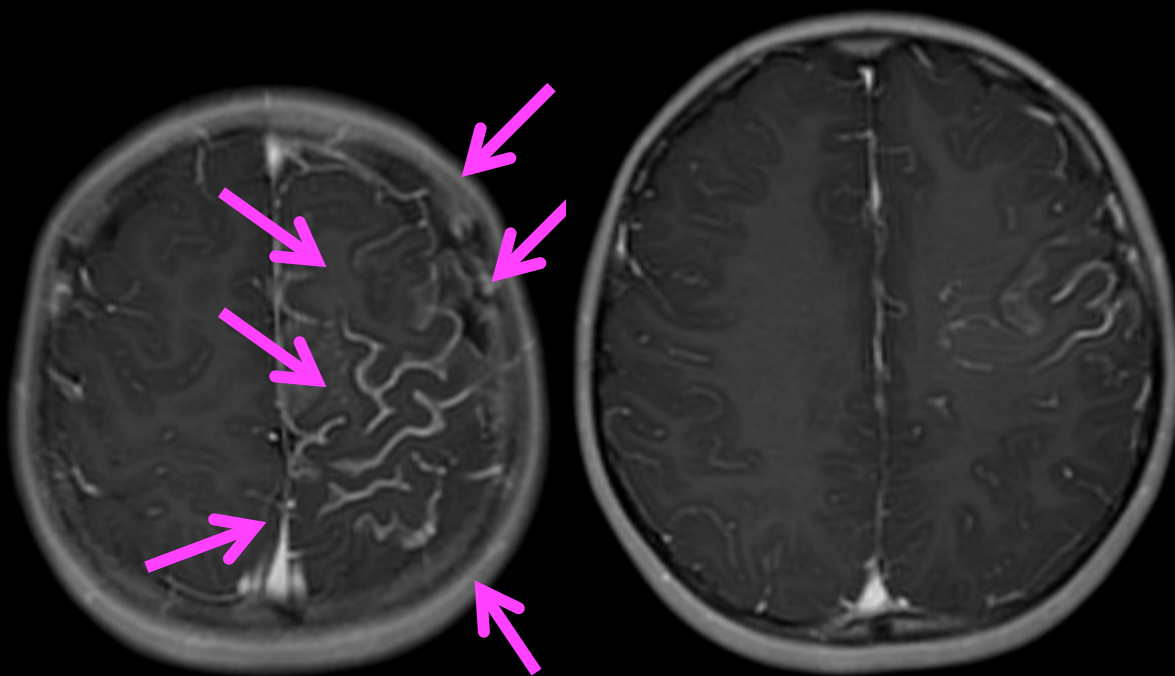

造影T1WI 冠状断





