

CT(上段:非造影、下段:造影)

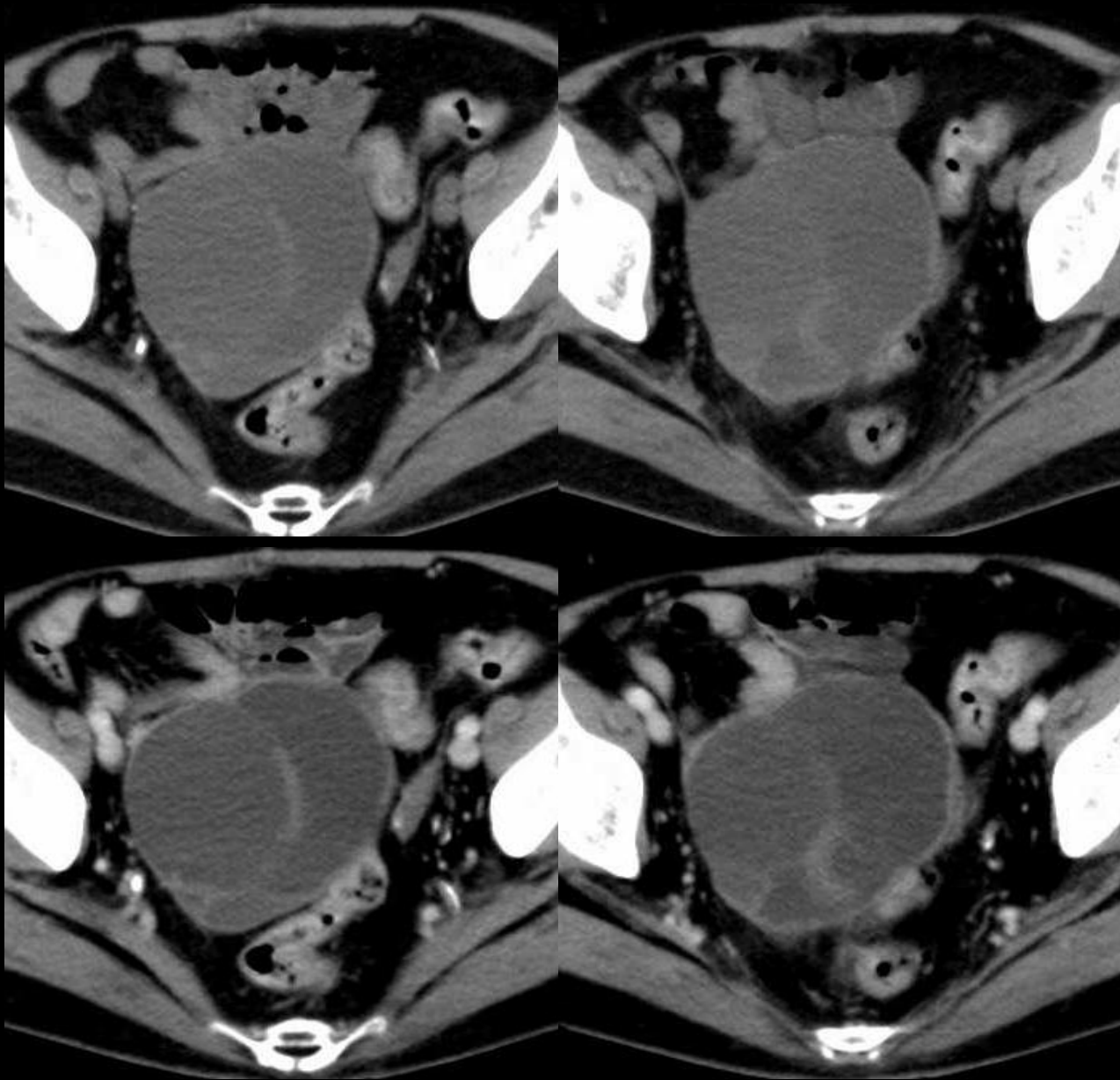

MRI: T2WI axial

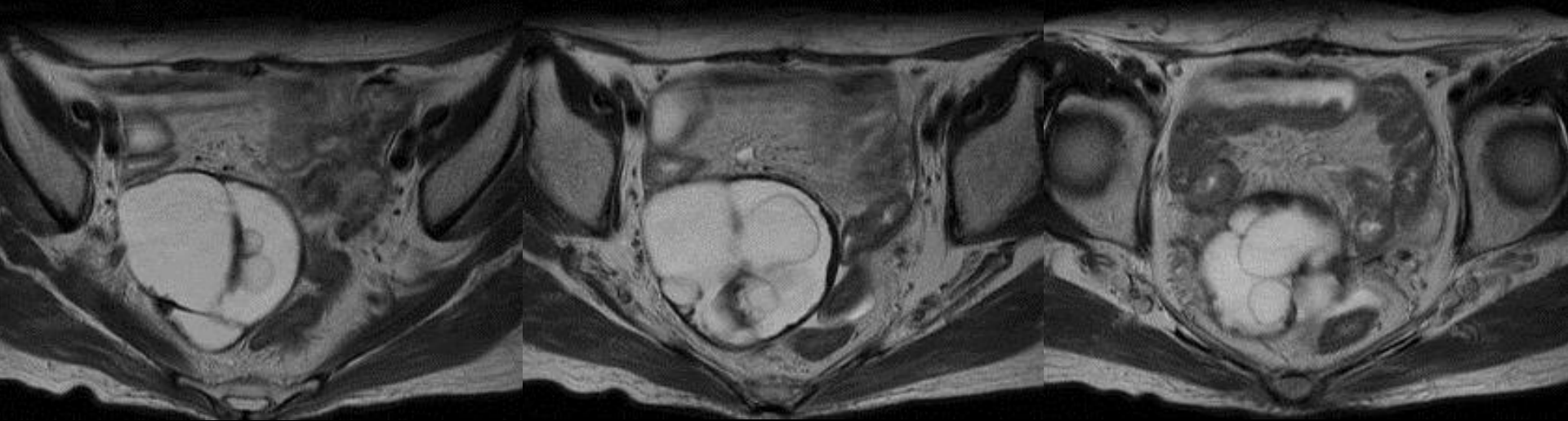

T2WI coronal

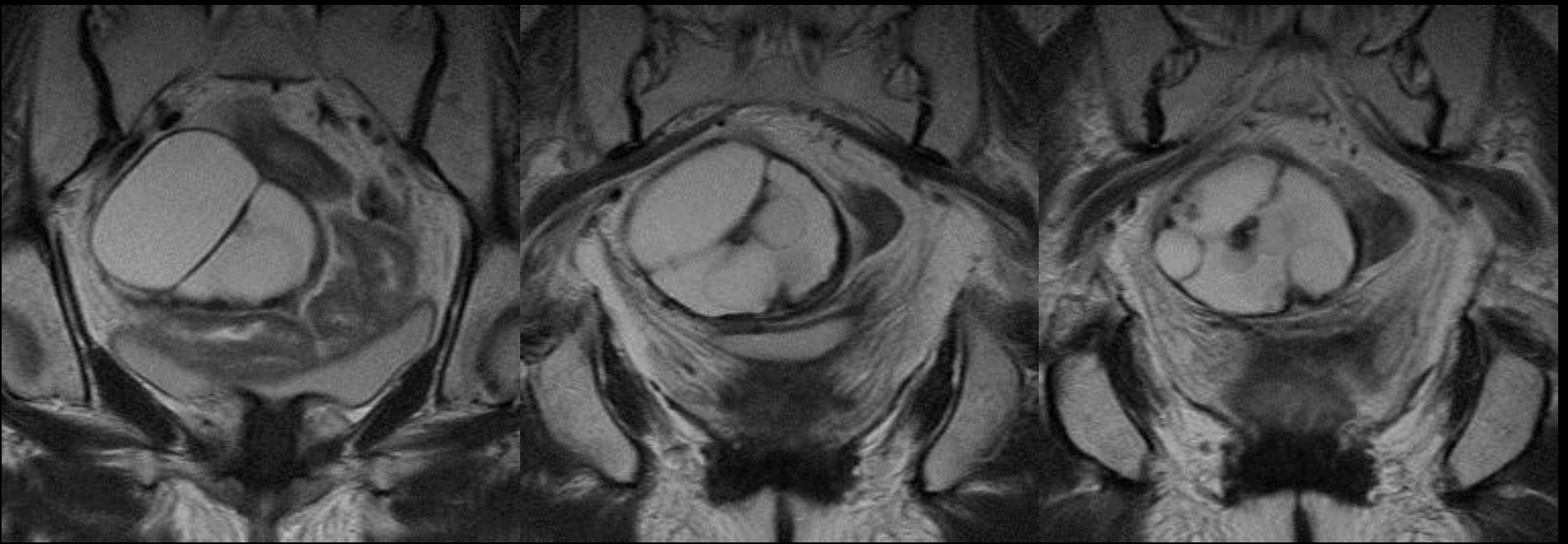

上段：T1WI F/S axial、下段：CE-T1WI F/S axial

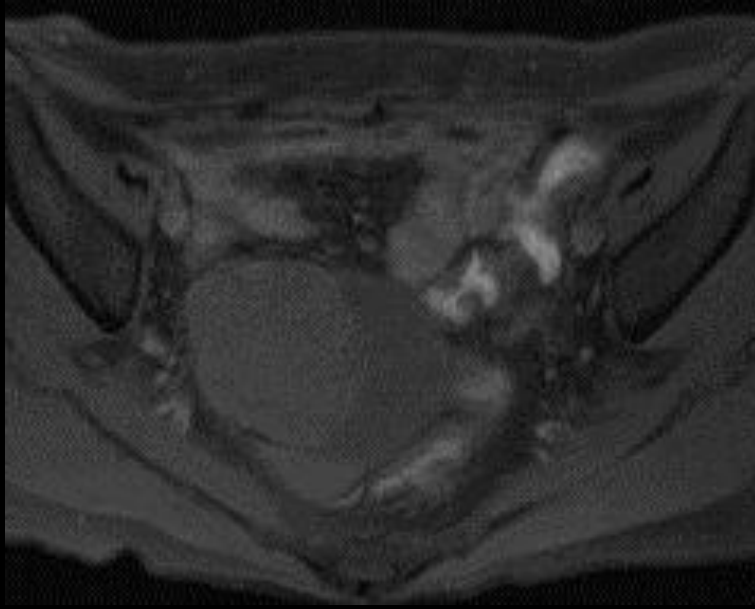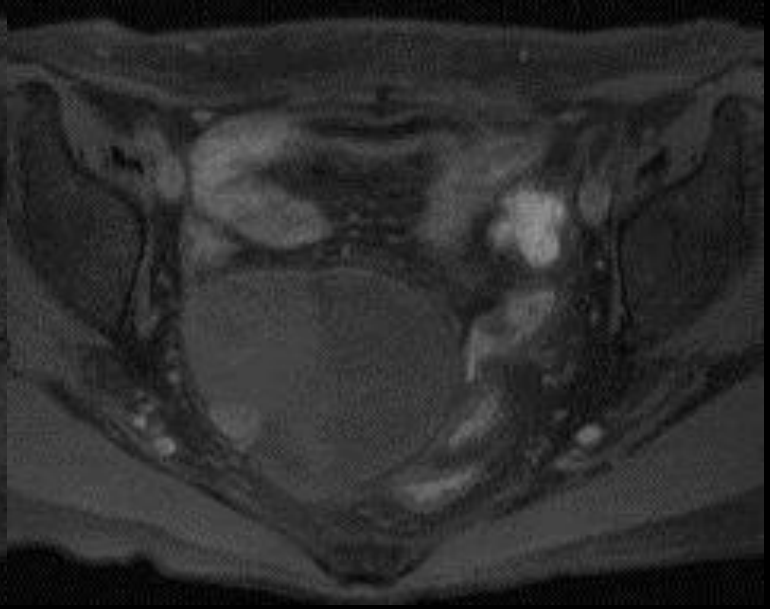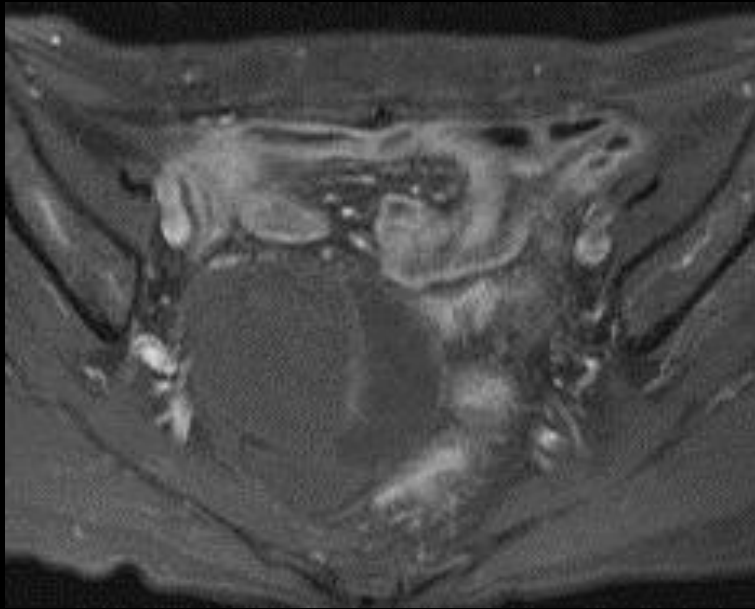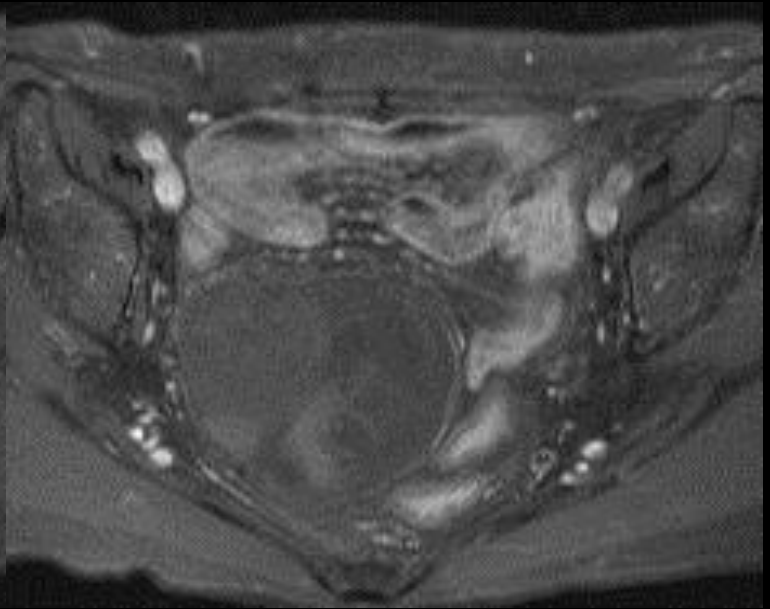

CE-T1WI F/S coronal

