

当院受診時CT検査

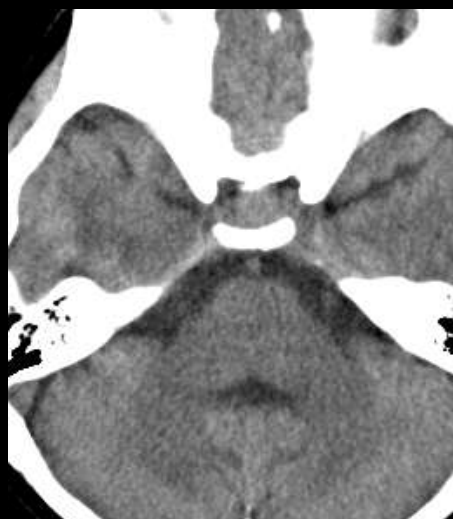

単純

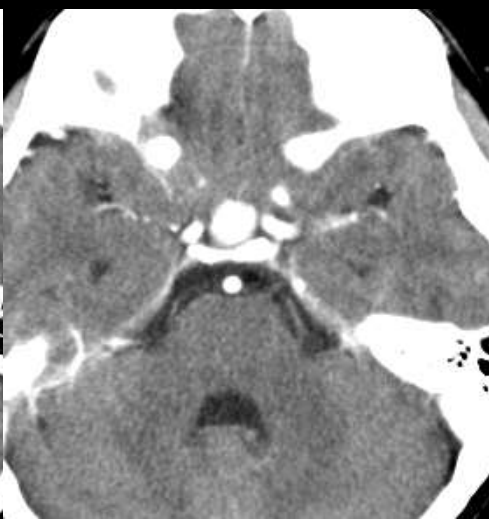

造影

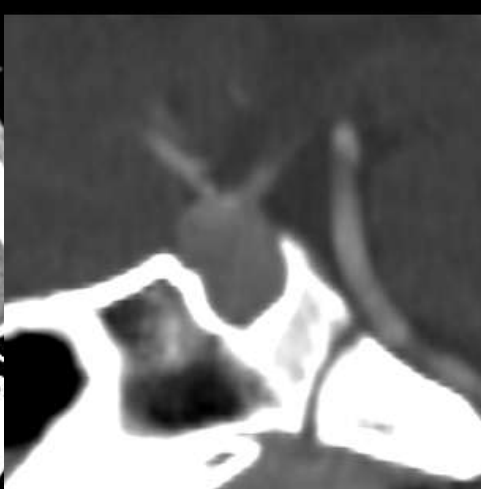

造影 Sagittal

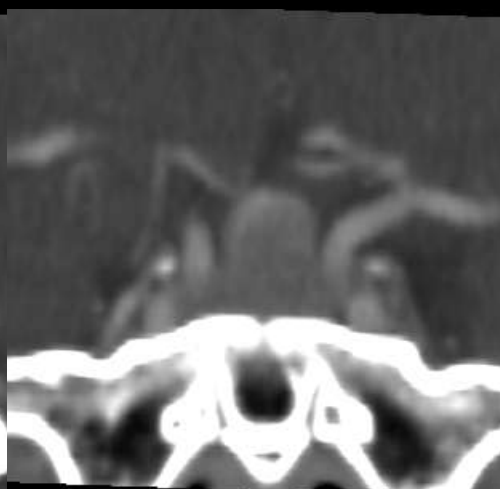

造影 coronal

当院受診時MRI検査

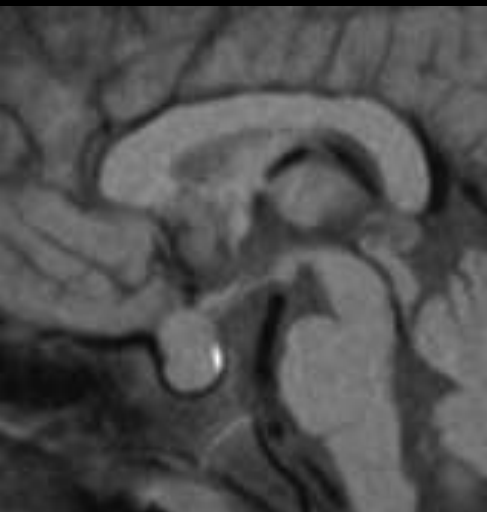

FS-T1WI Sagittal

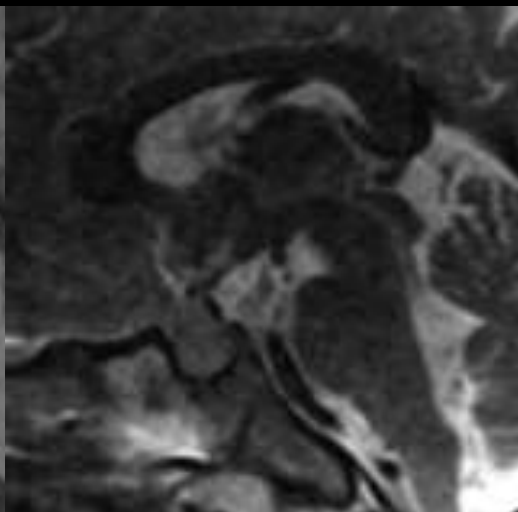

T2WI Sagittal

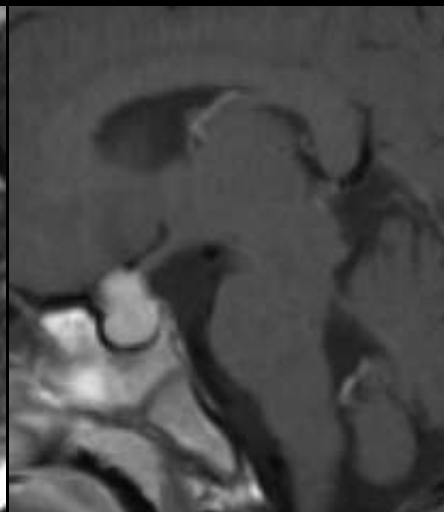

Gd-T1WI Sagittal

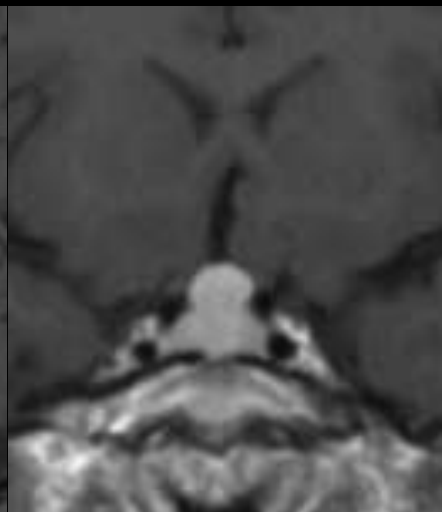

Gd-T1WI Coronal