

# US

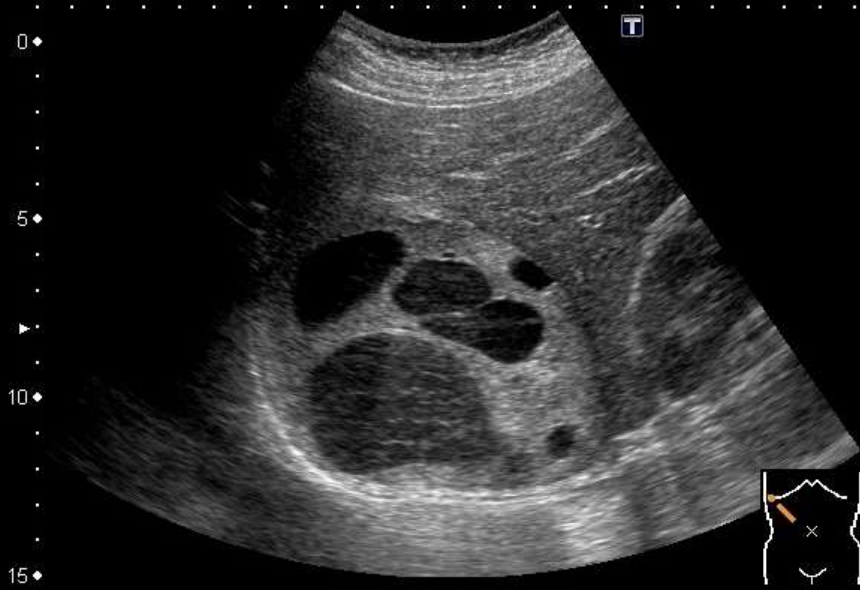

右肋間走査

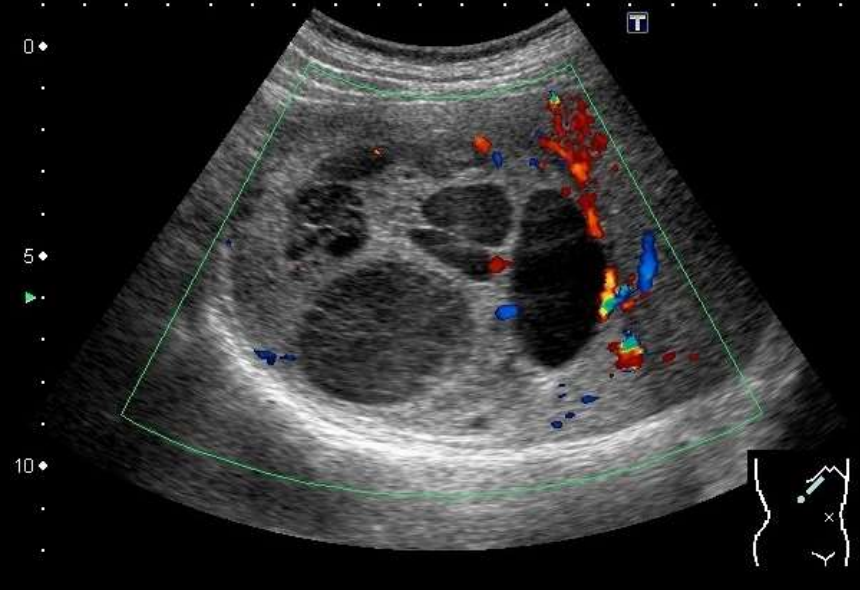

右肋骨弓下走査

CT

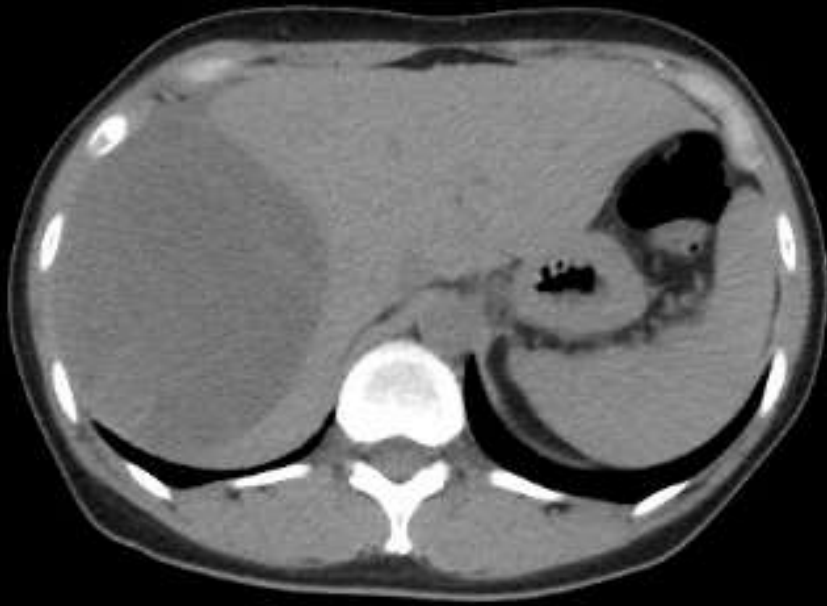

単純CT

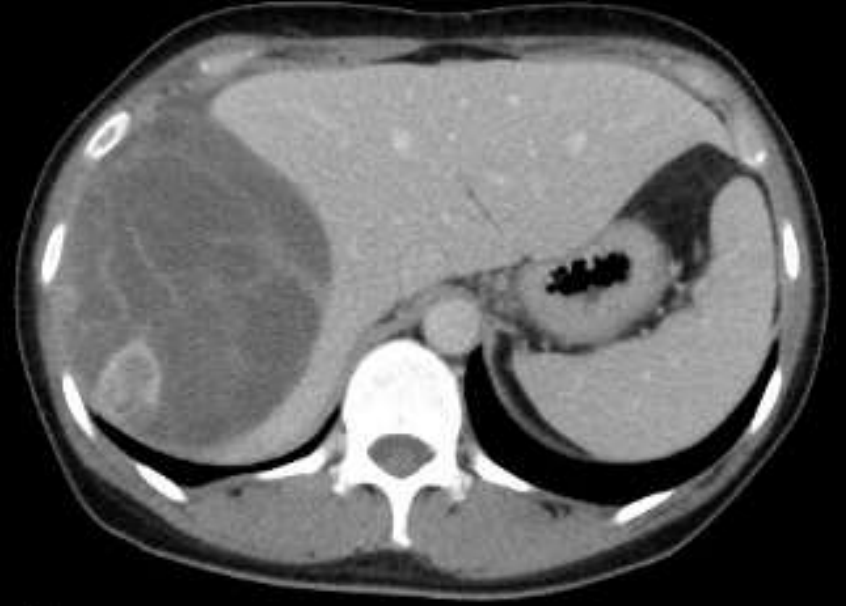

造影CT

# EOB-MRI

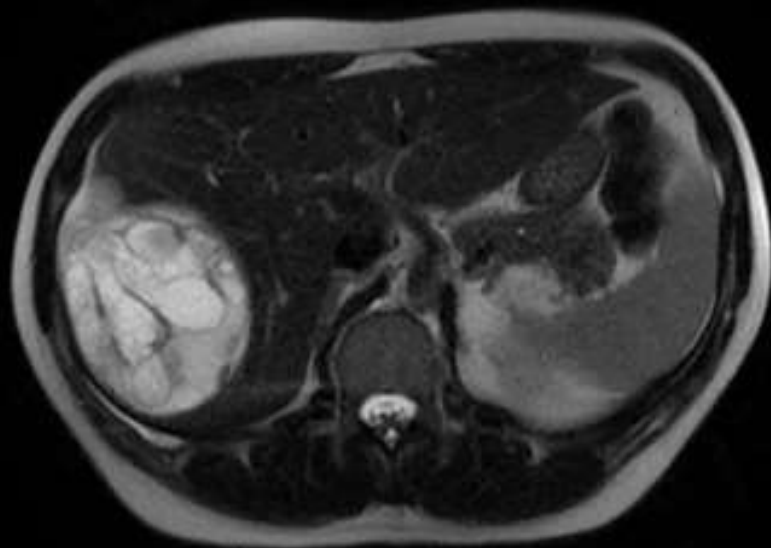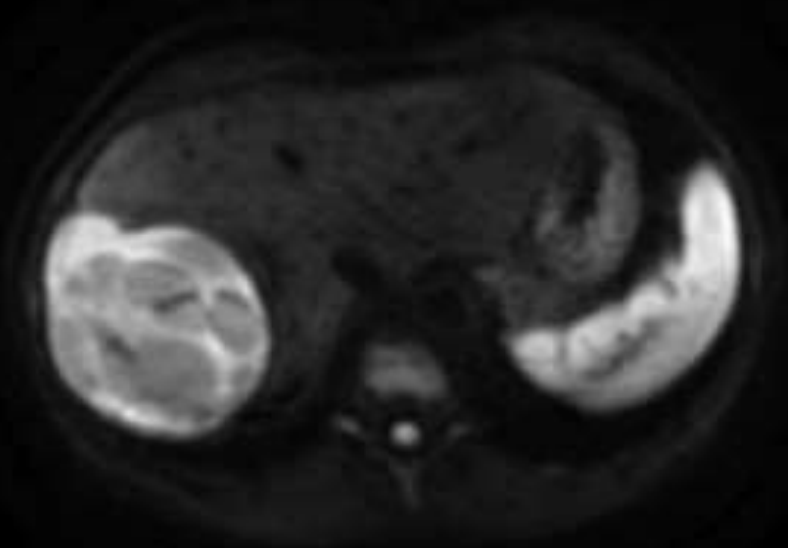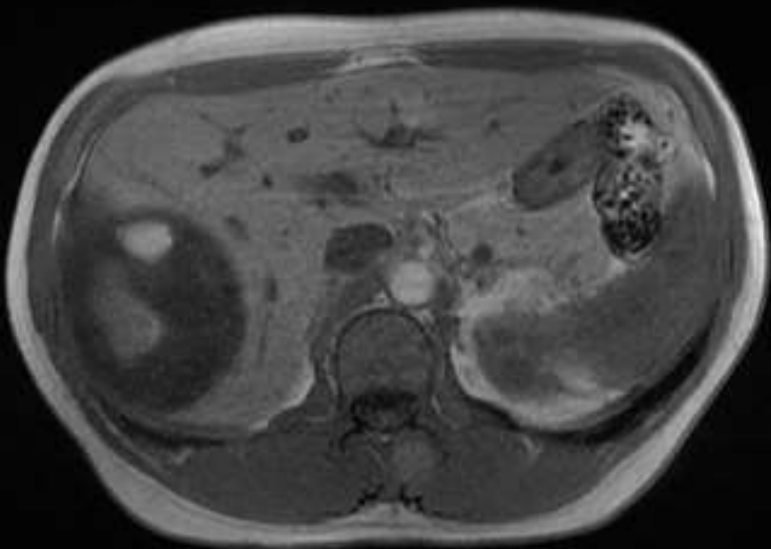

T2WI	DWI(b=700)
T1WI	

# EOB-MRI

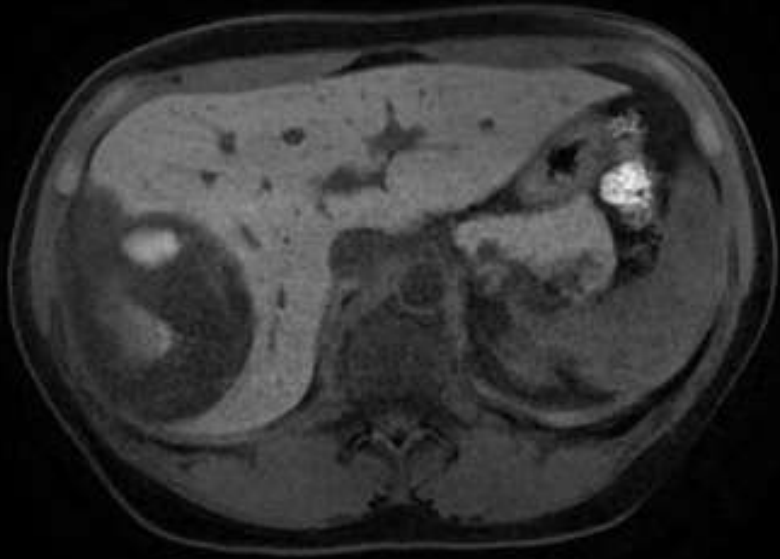

造影前 脂肪抑制T1WI

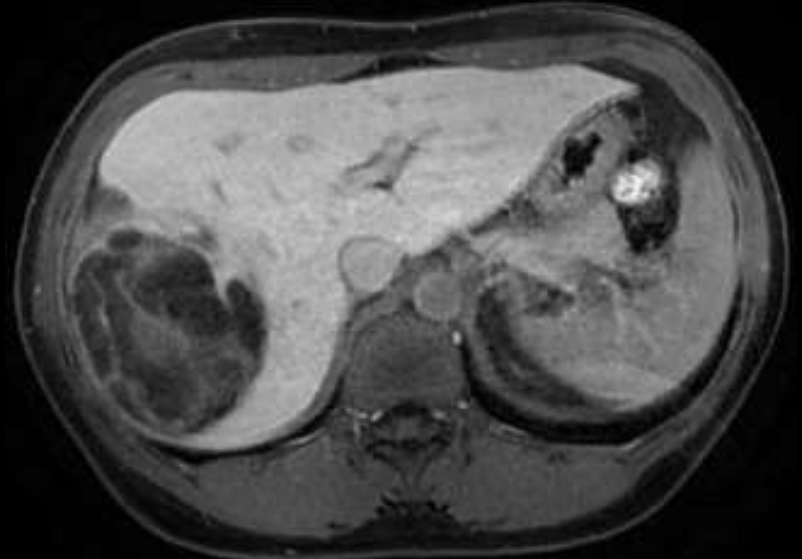

造影後 脂肪抑制T1WI  
dynamic 3rd phase