

腹部CT

非造影

早期相

遲延相

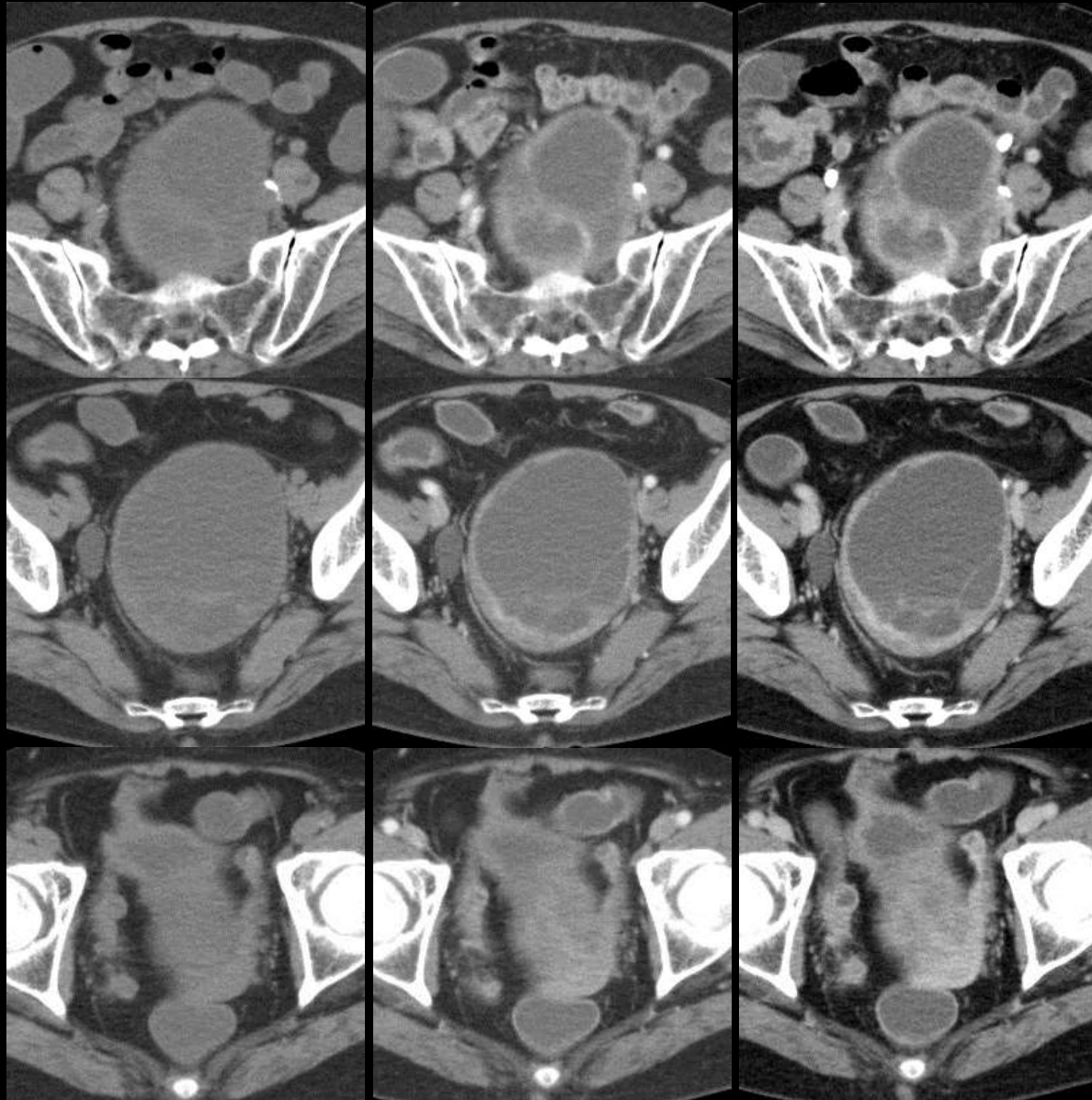

(遅延相)

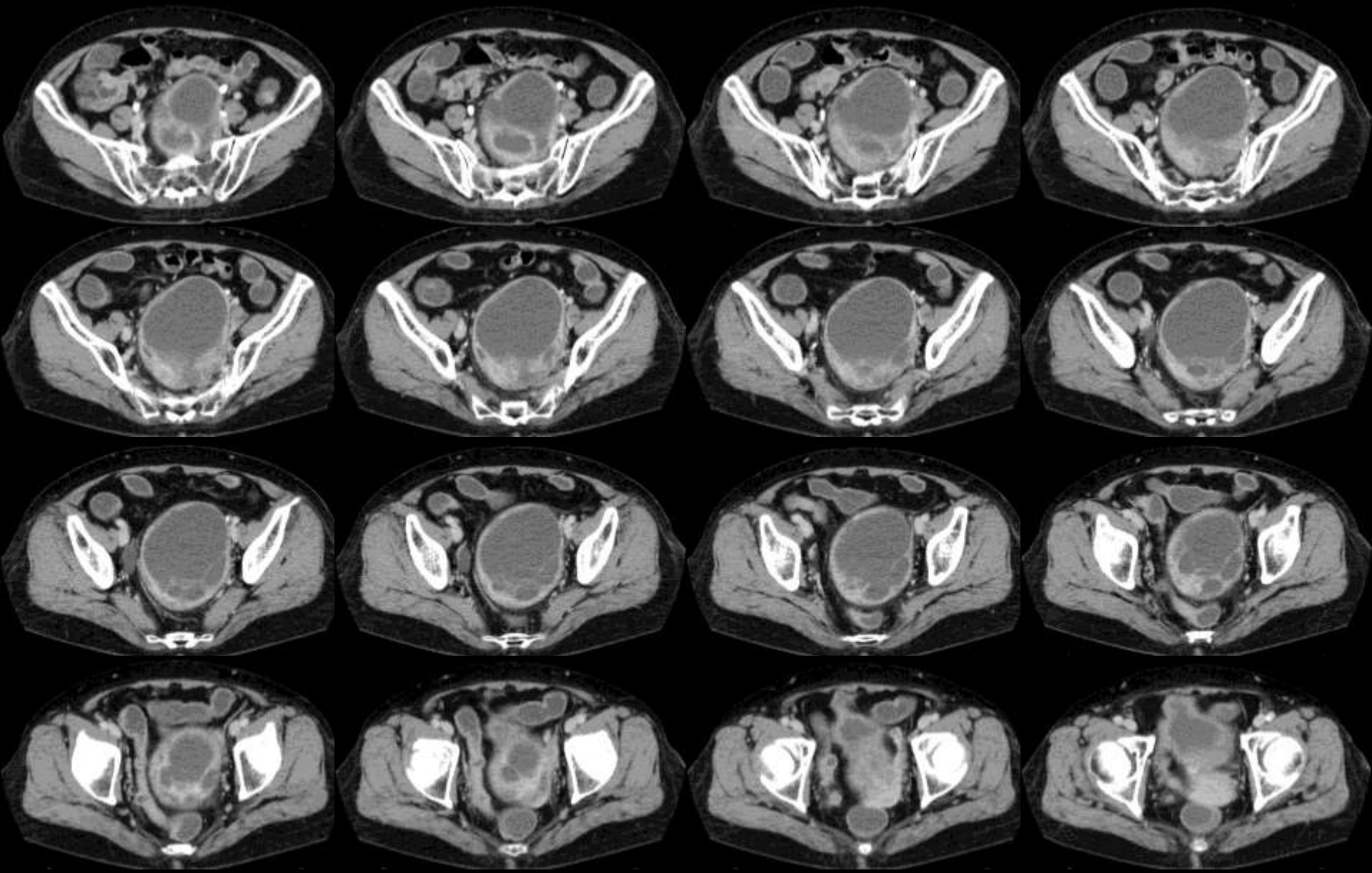

MRI 横断像

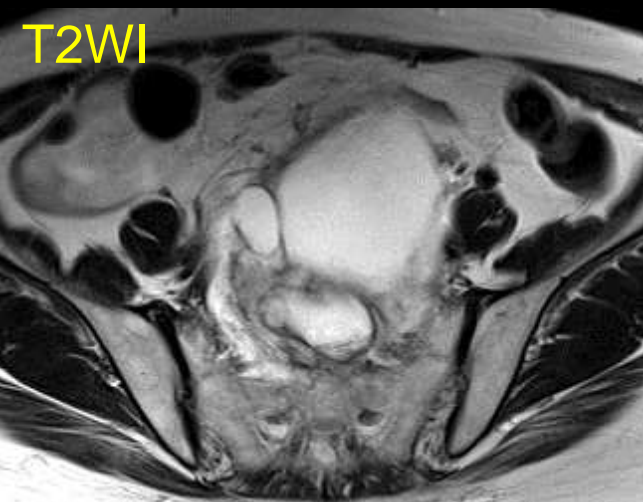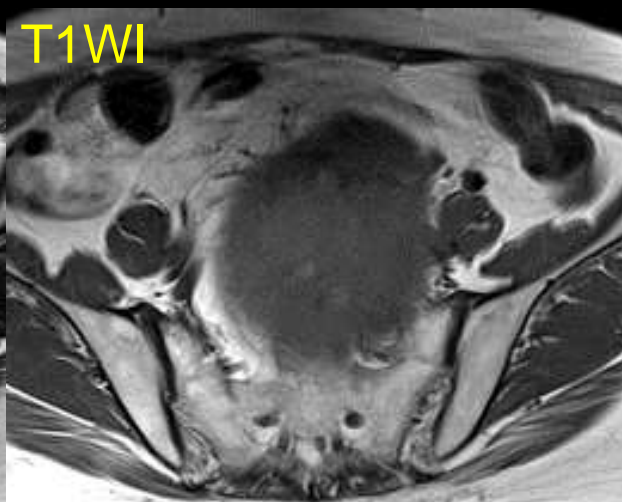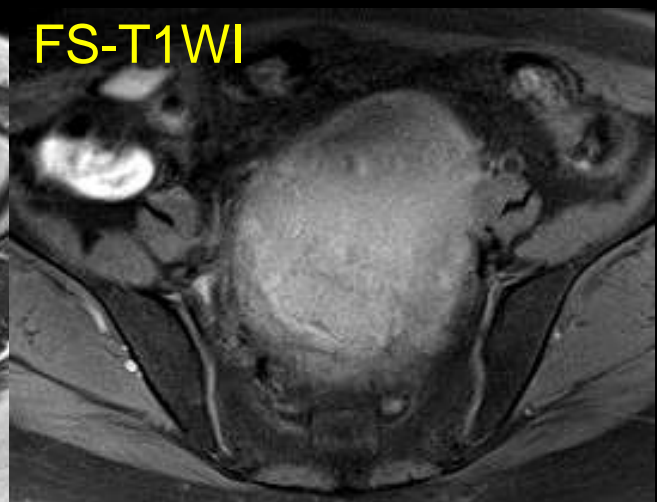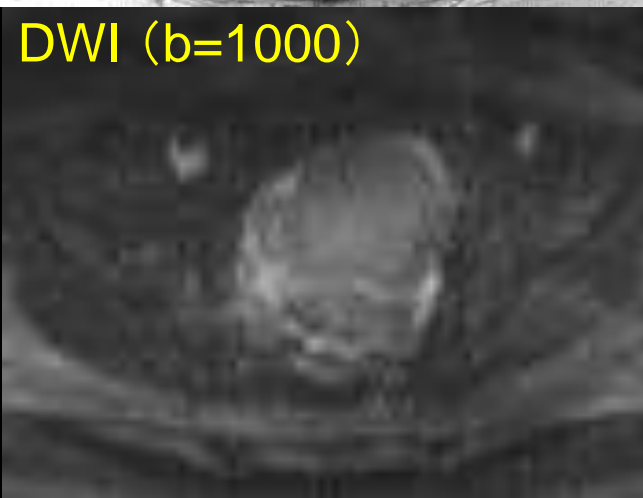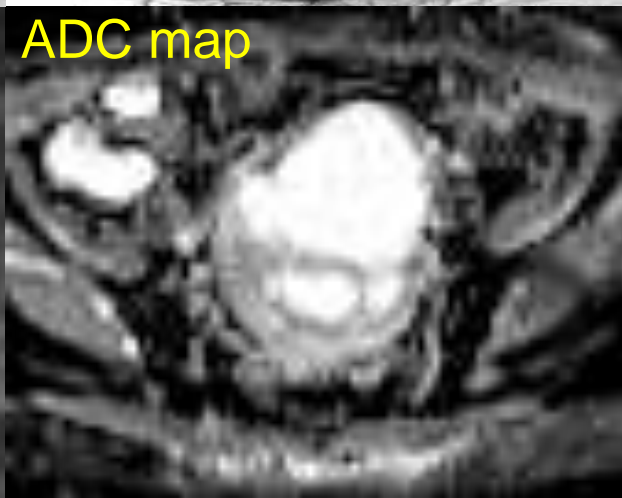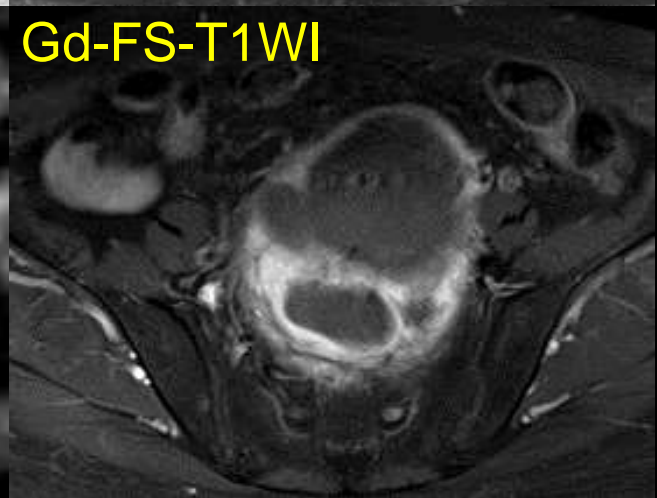

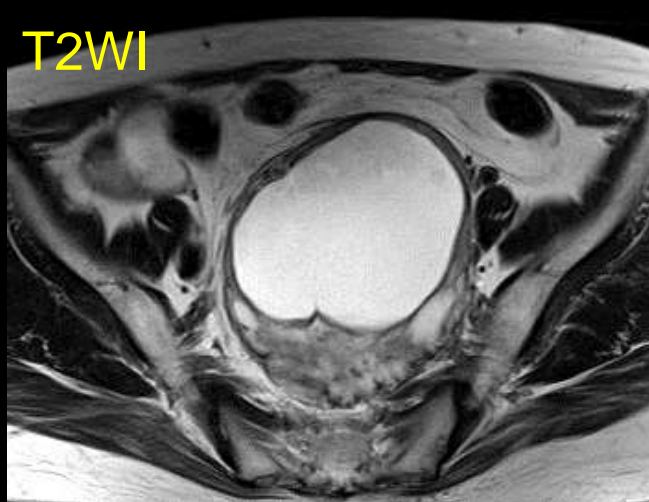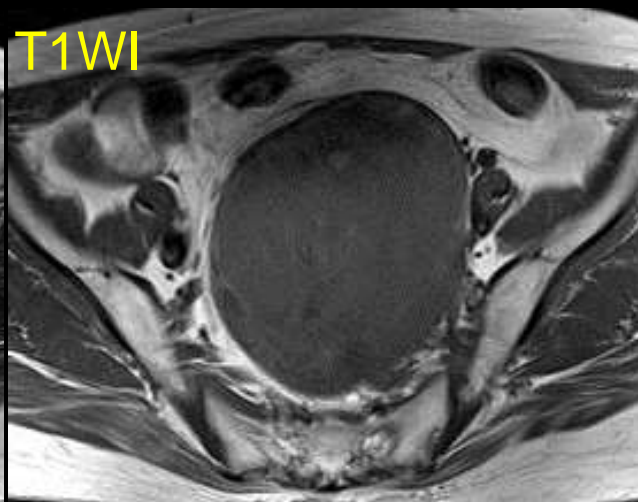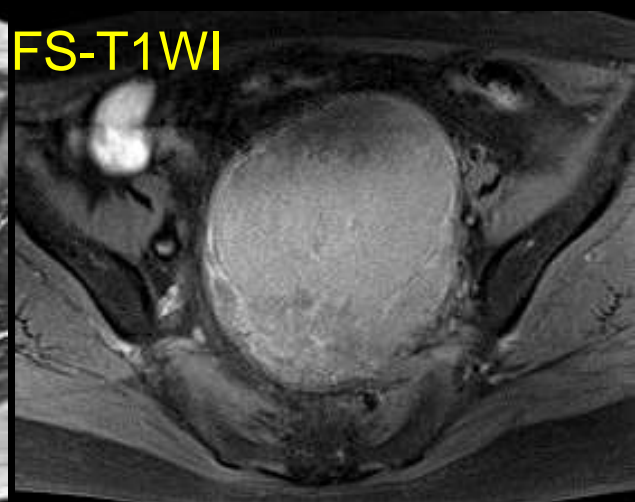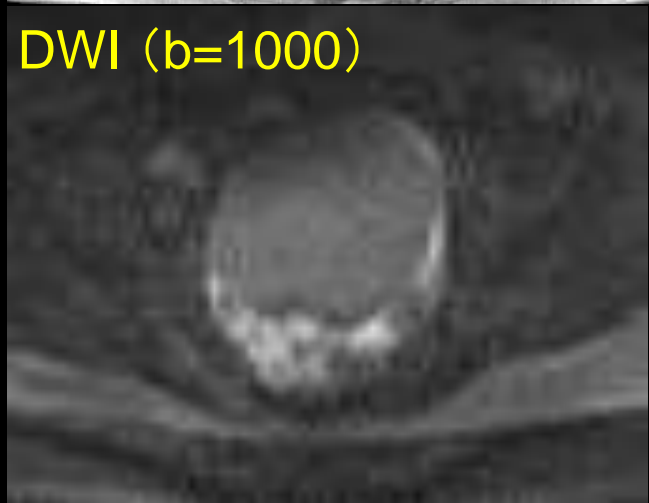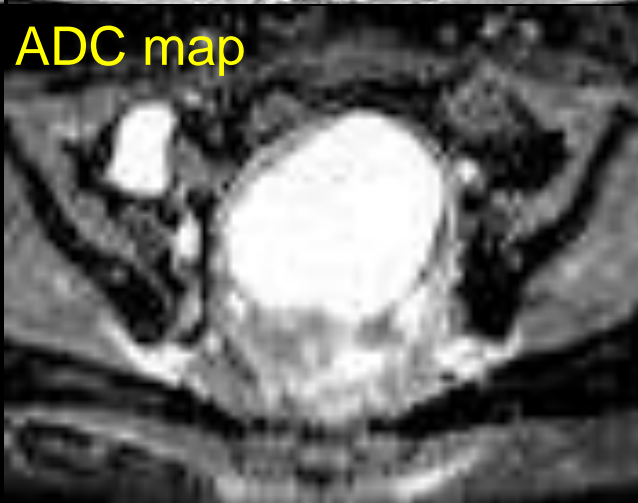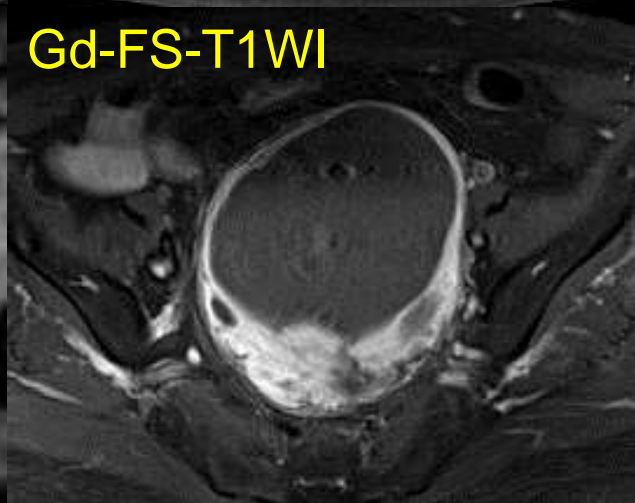

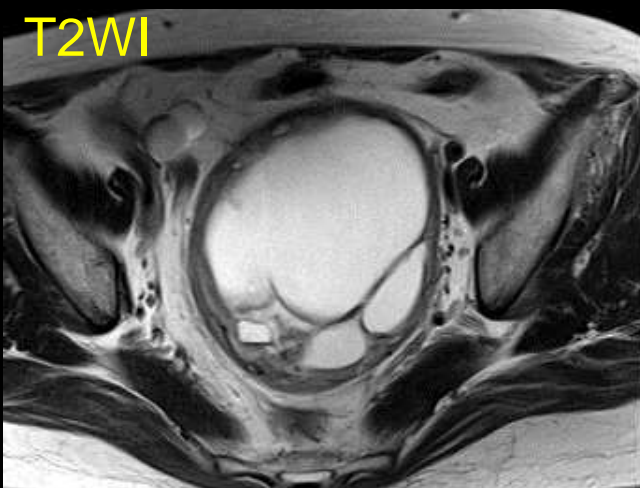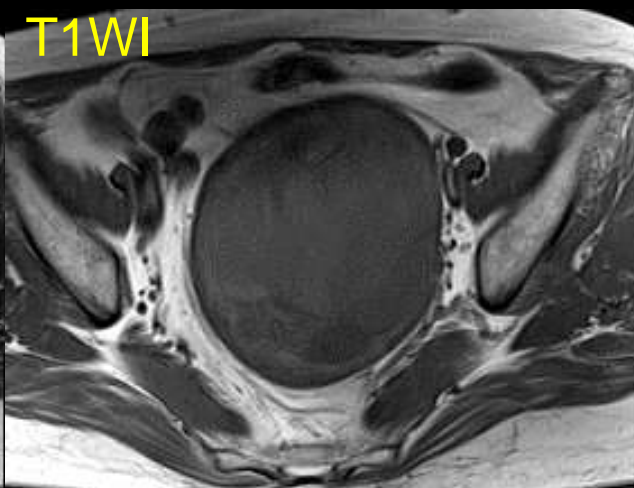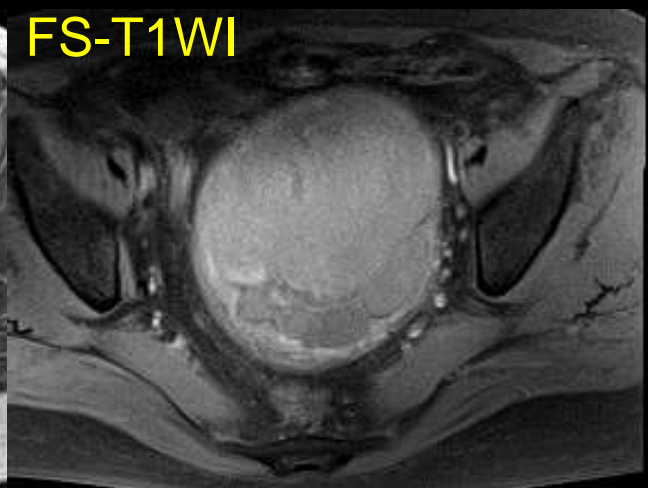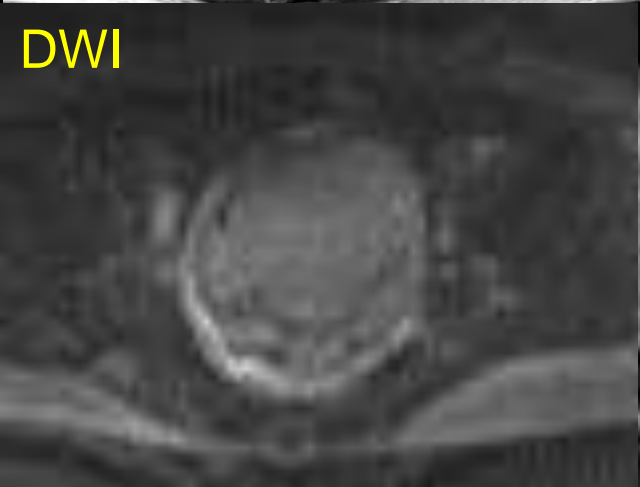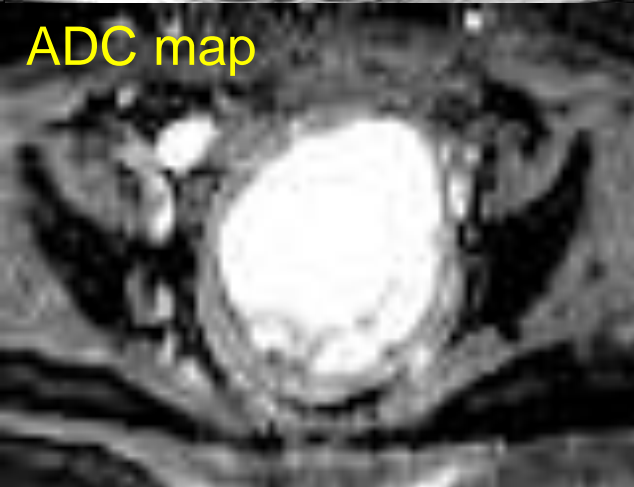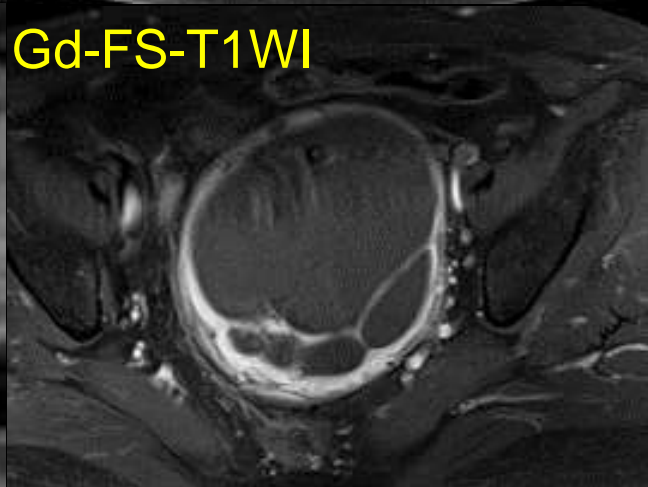

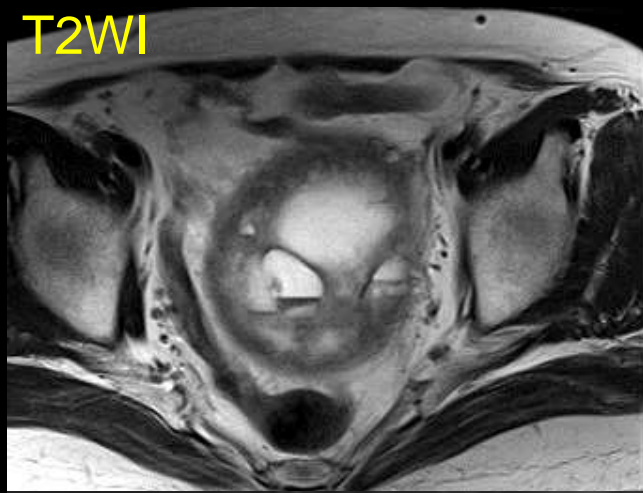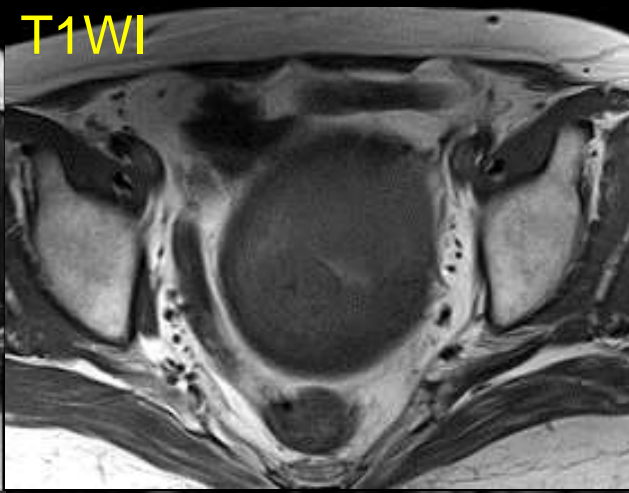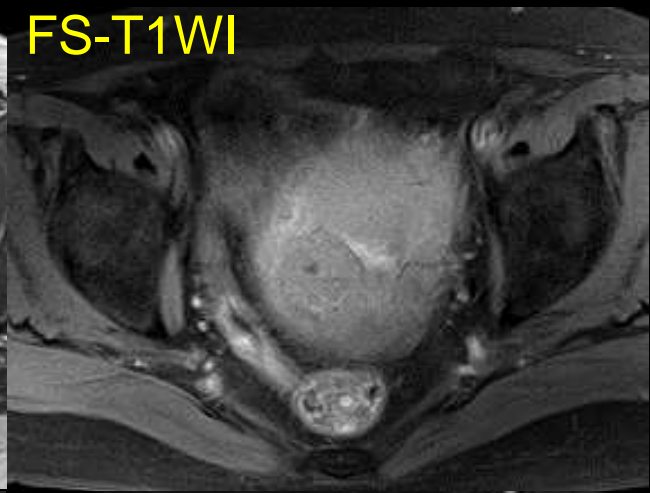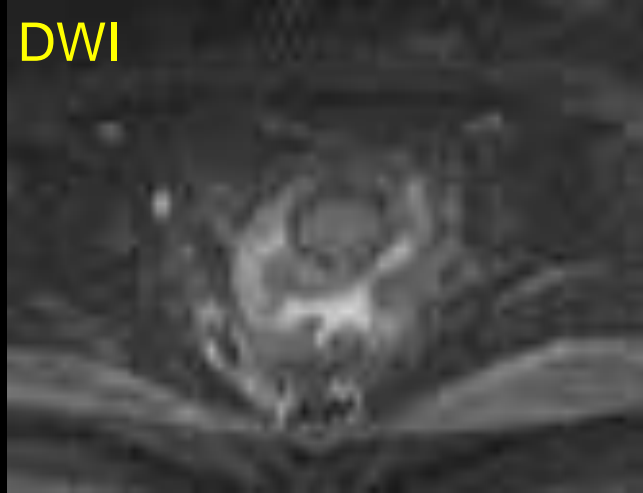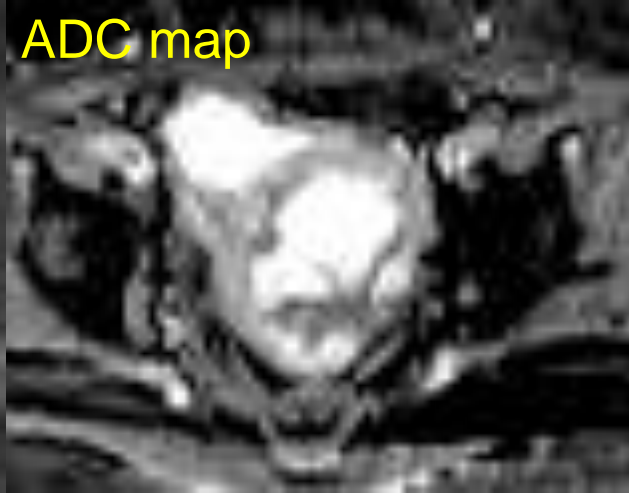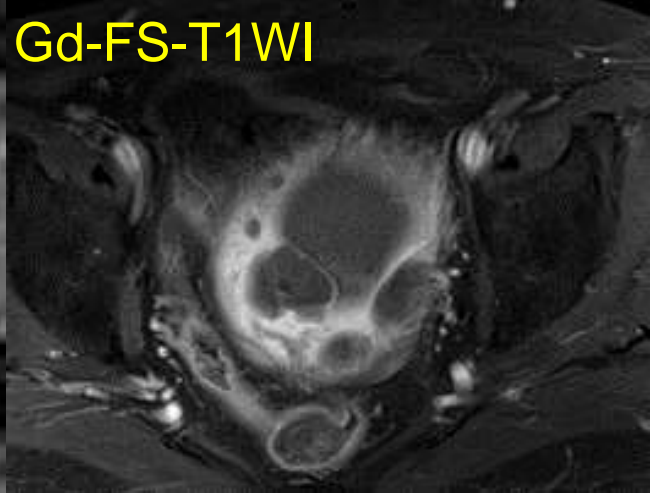

MRI T2WI 矢状断像

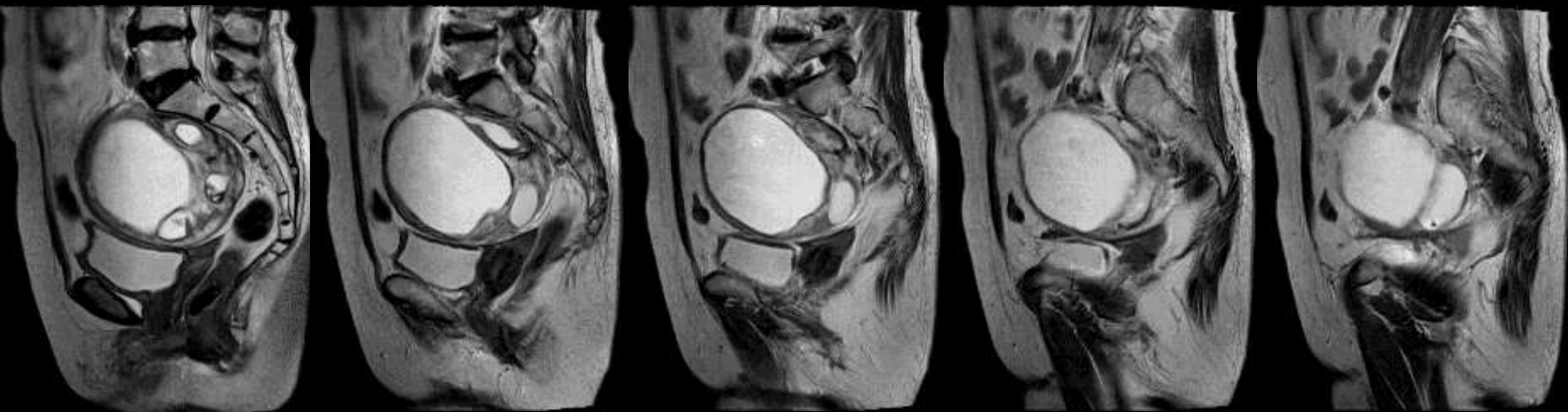

MRI T2WI 冠状断像

