

dynamic CT

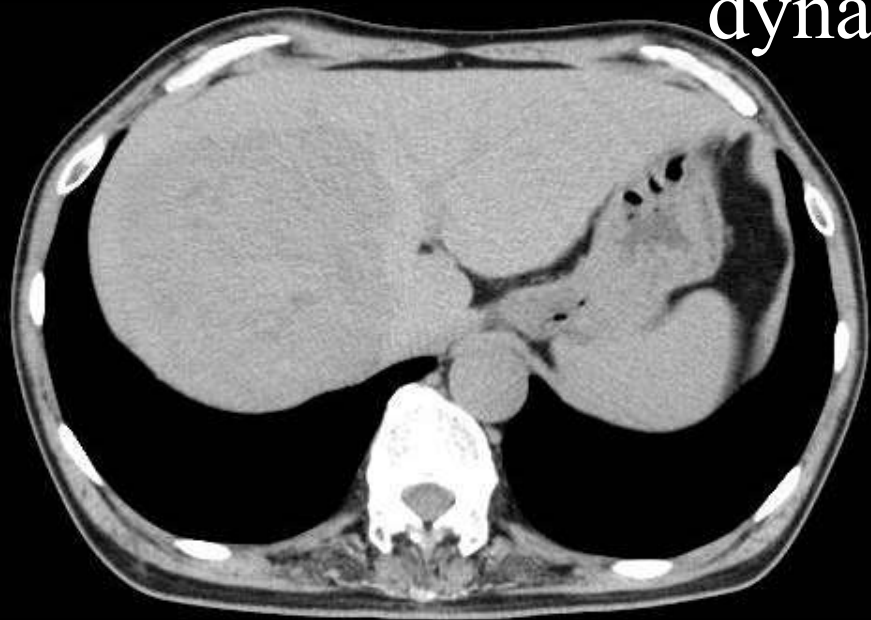

単純

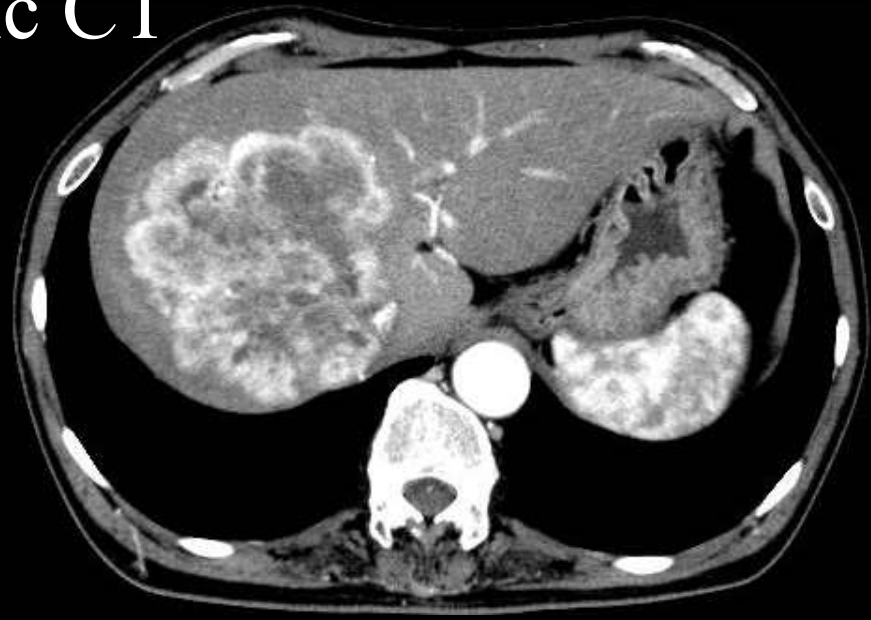

肝動脈優位相

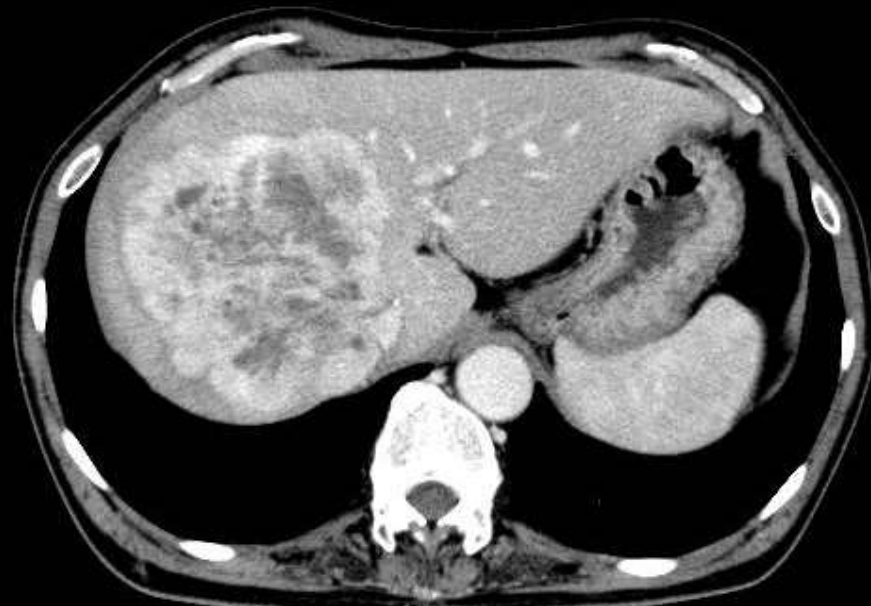

門脈優位相

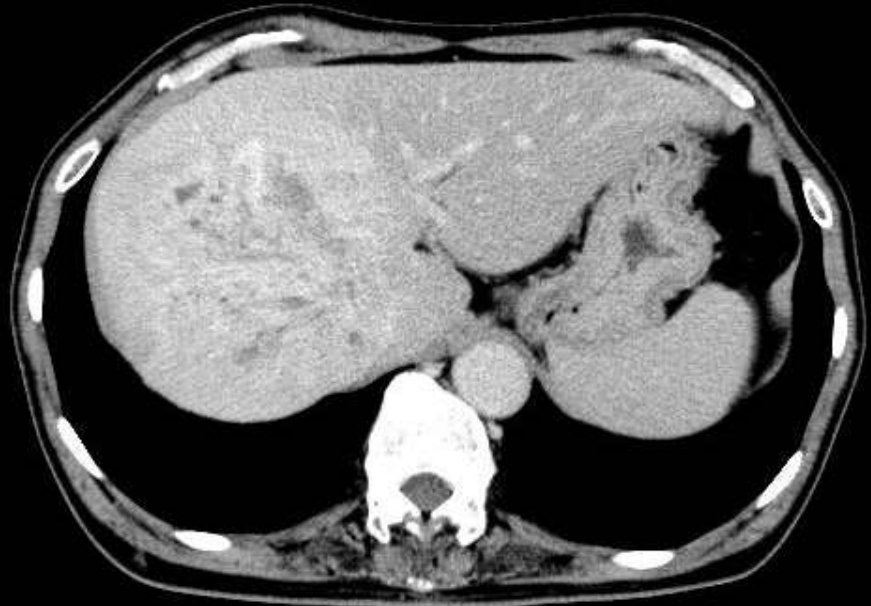

遅延相

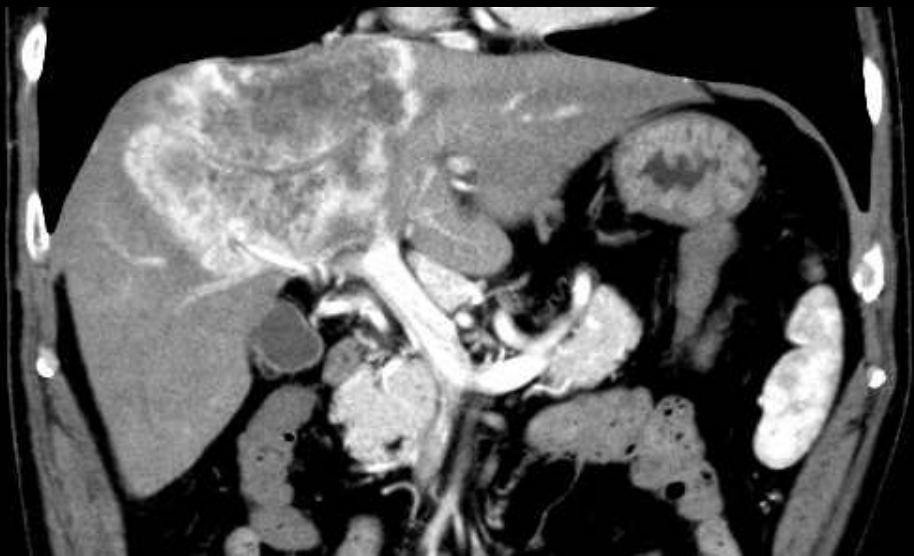

肝動脈優位相 冠状断

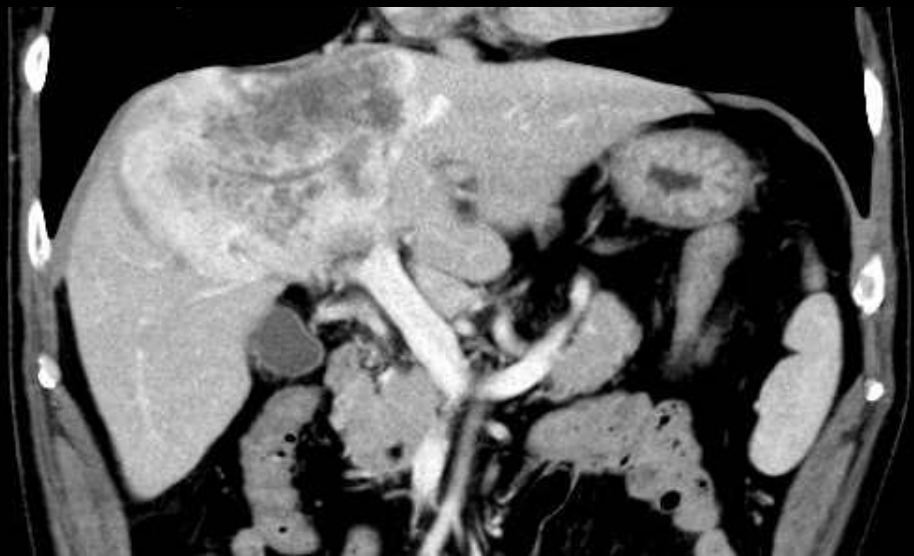

門脈優位相 冠状断

MRI (Gd-EOB-DTPA)

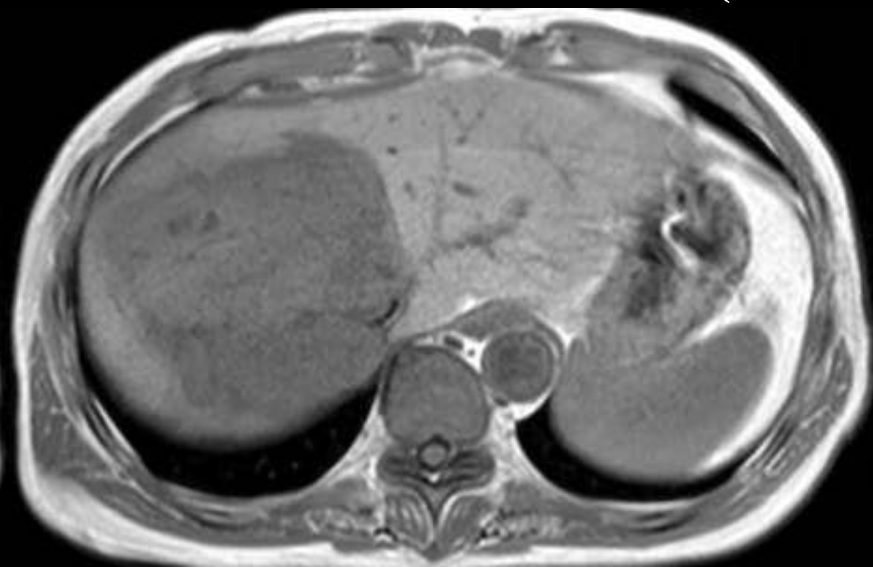

T1WI in phase

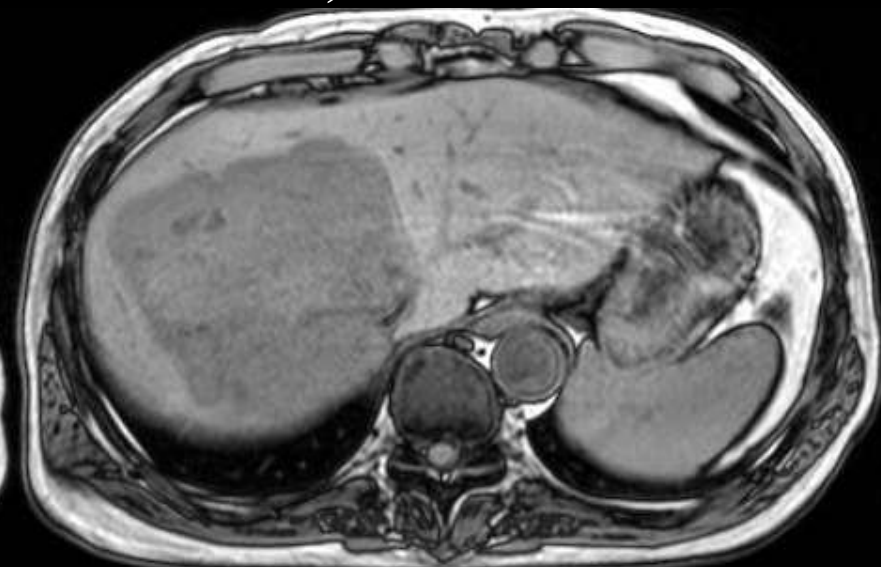

T1WI opposed phase

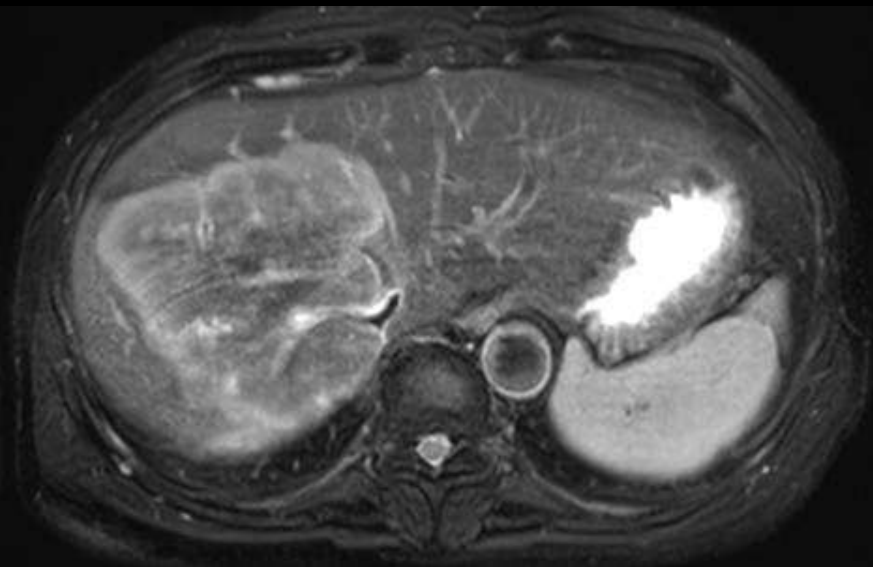

fat-saturated T2WI

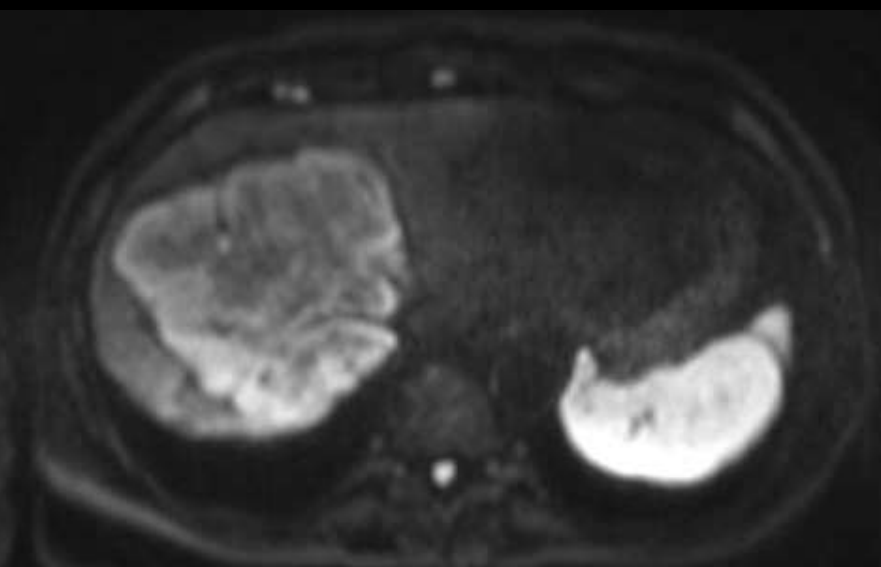

DWI (b=1000)

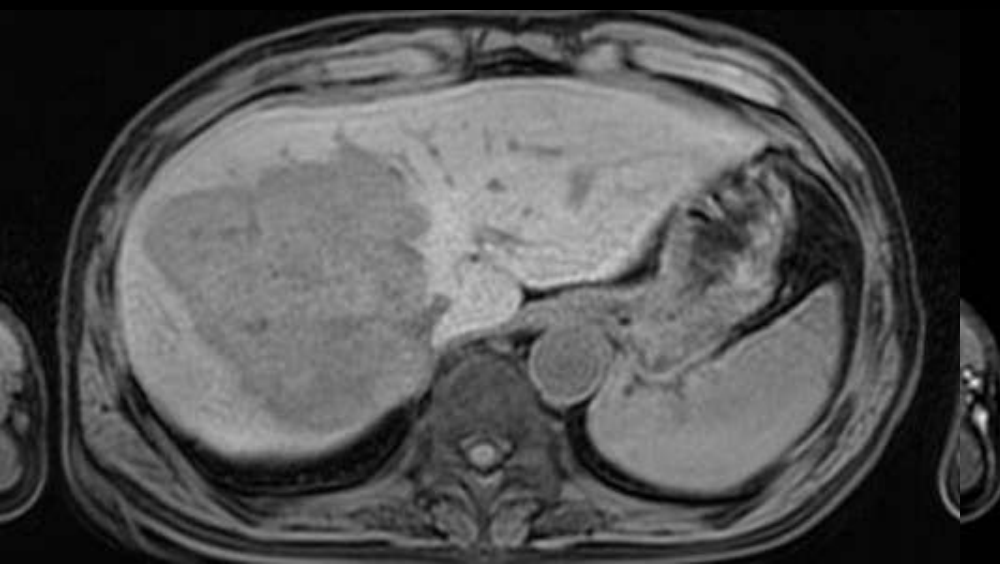

造影前(3D-GRE)

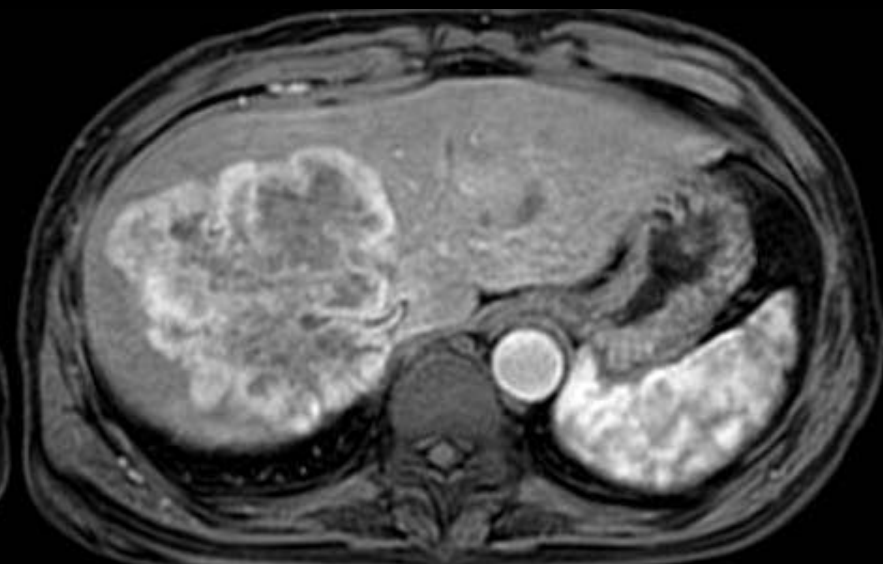

肝動脈優位相

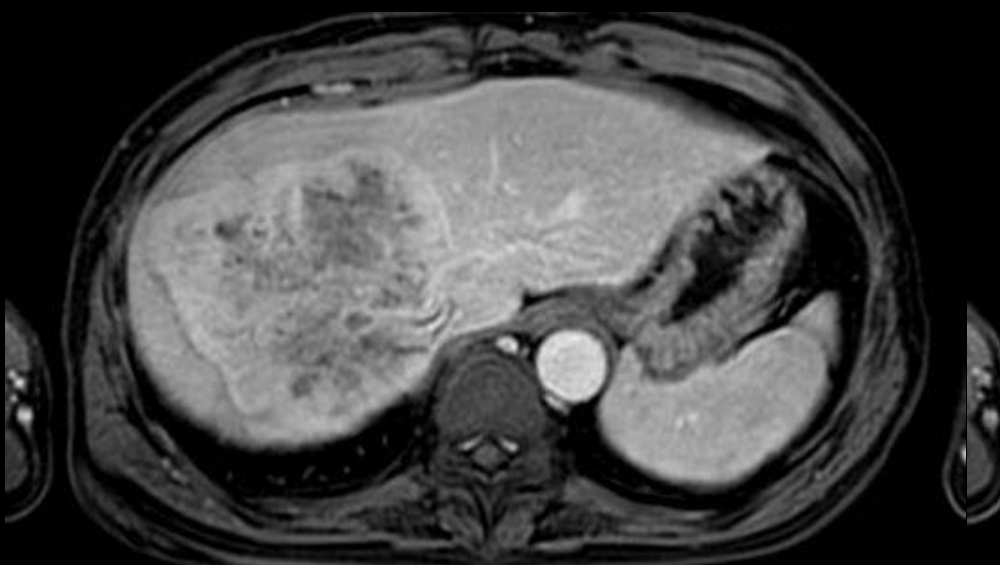

門脈優位相

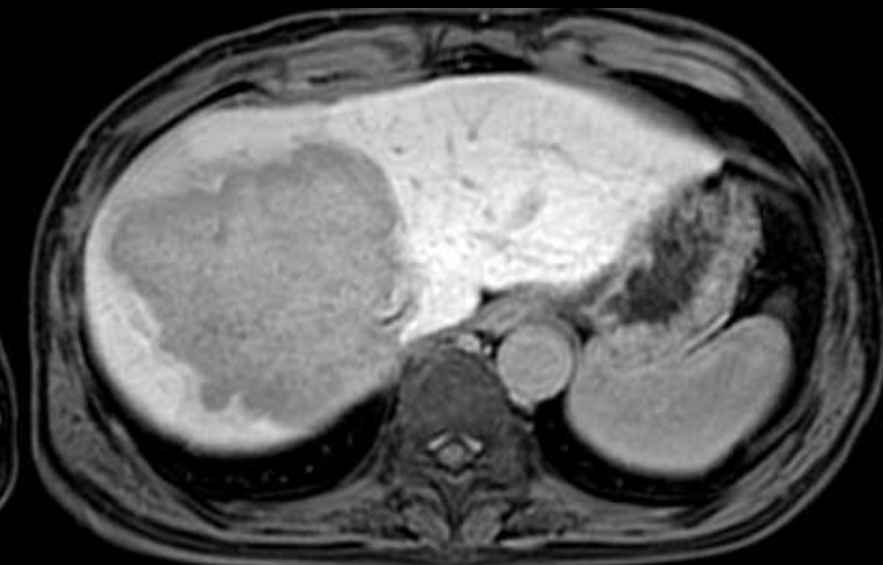

肝細胞相(15分後)