

# 前医MRI (X年5月)

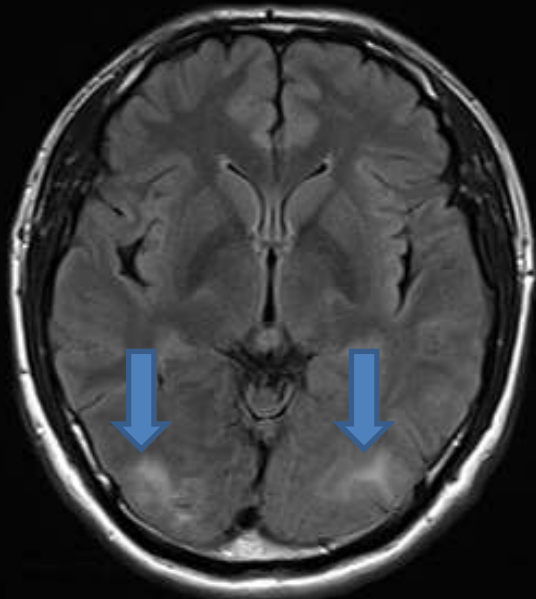

FLAIR

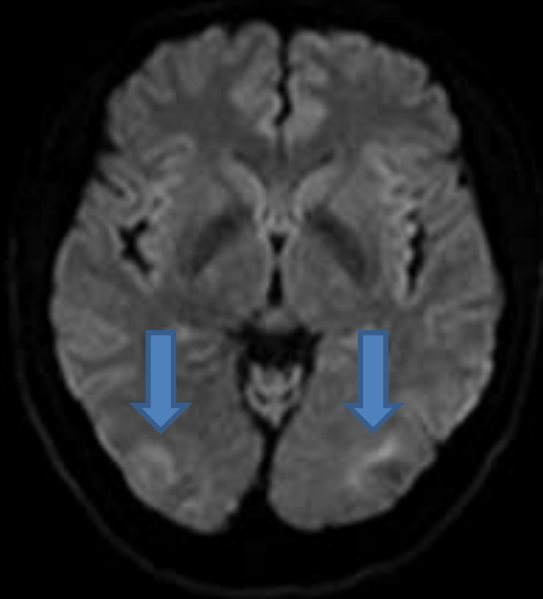

DWI

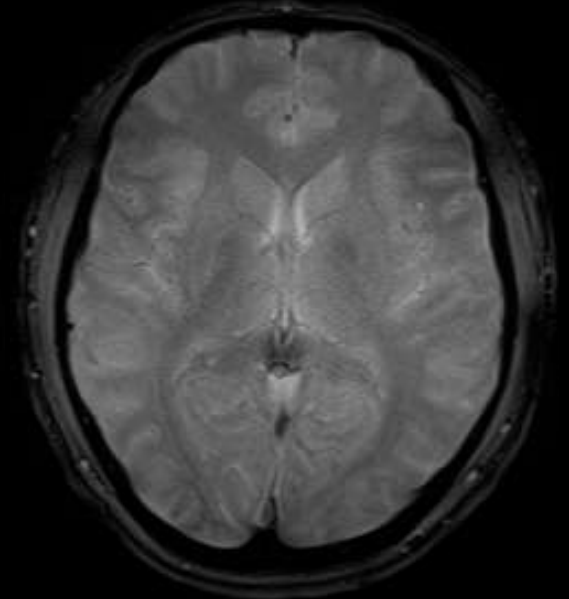

T2\*WI

PRES?

# 前医MRI (X年5月)

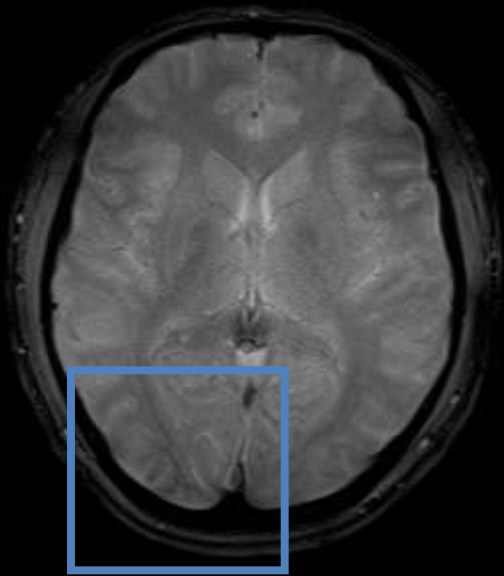

T2\*WI

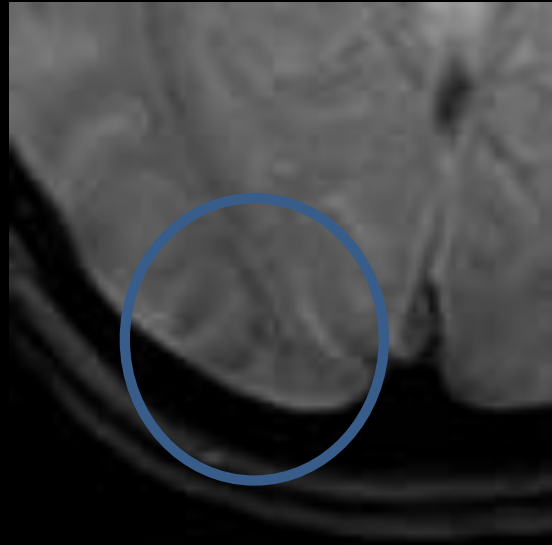

低信号！

# PRES + SAH ?

# 当院MRI (X年7月)

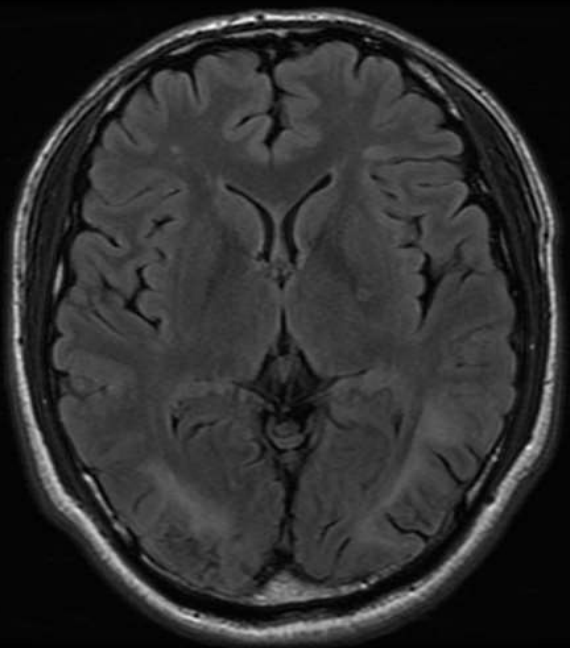

FLAIR

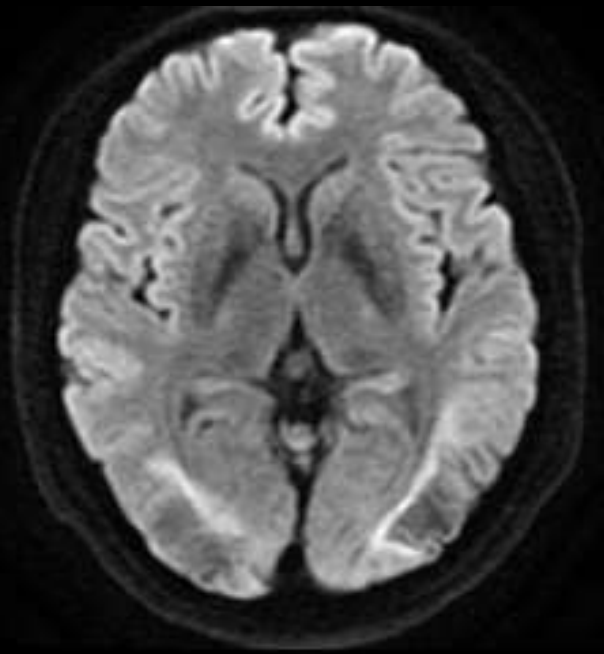

DWI

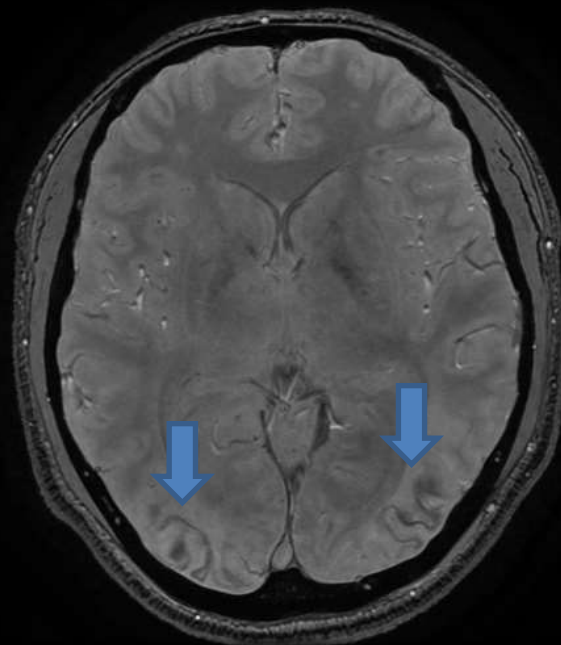

SWI (SWAN)

# 当院MRI (X年7月)

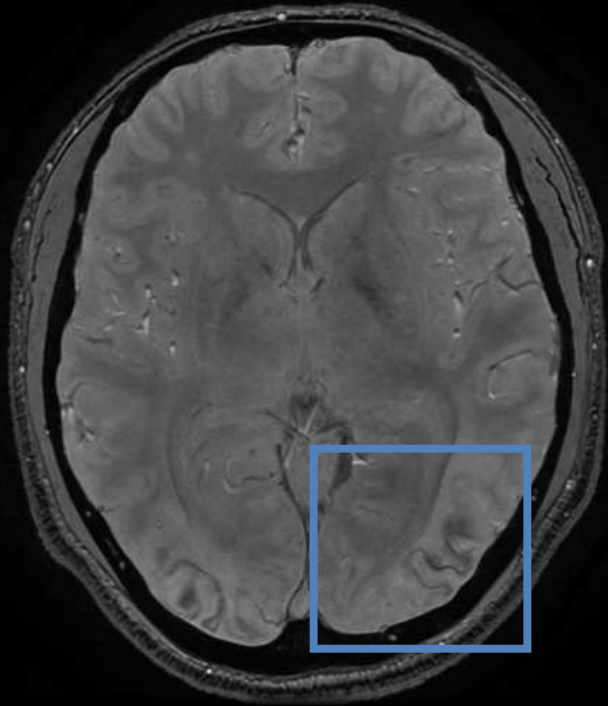

SWI (SWAN)

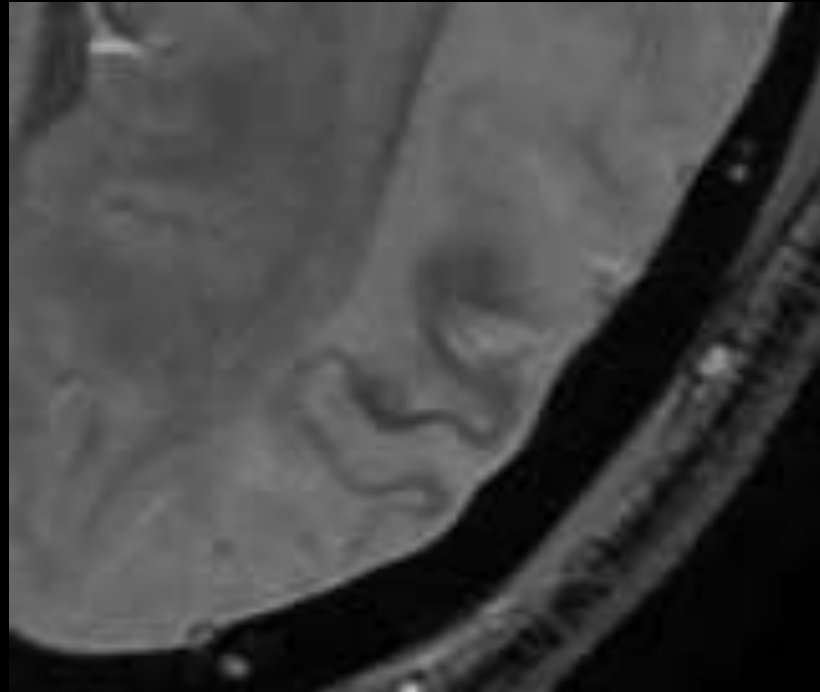

U-fiberに沿った低信号

# 当院CT (X年7月)

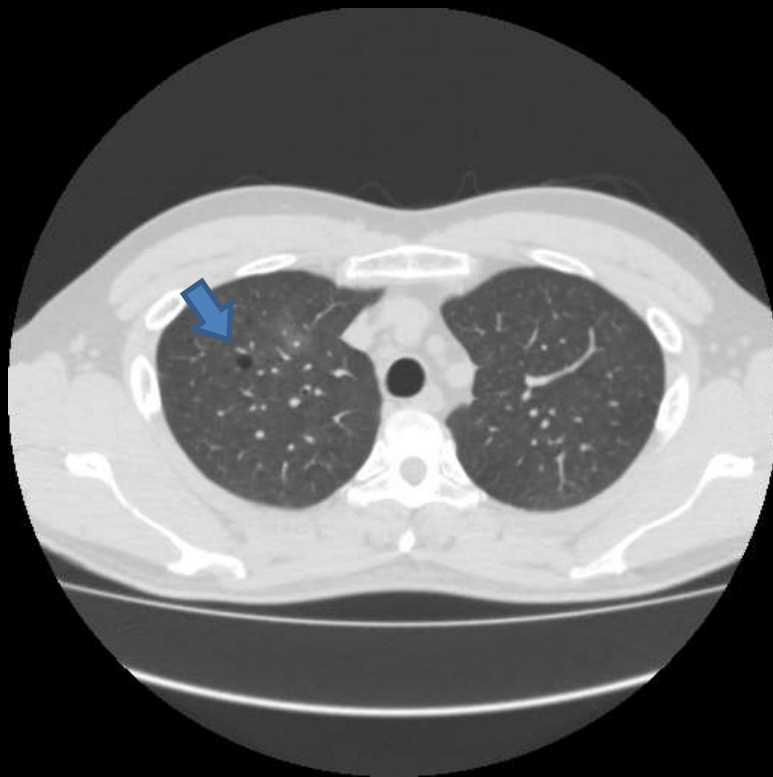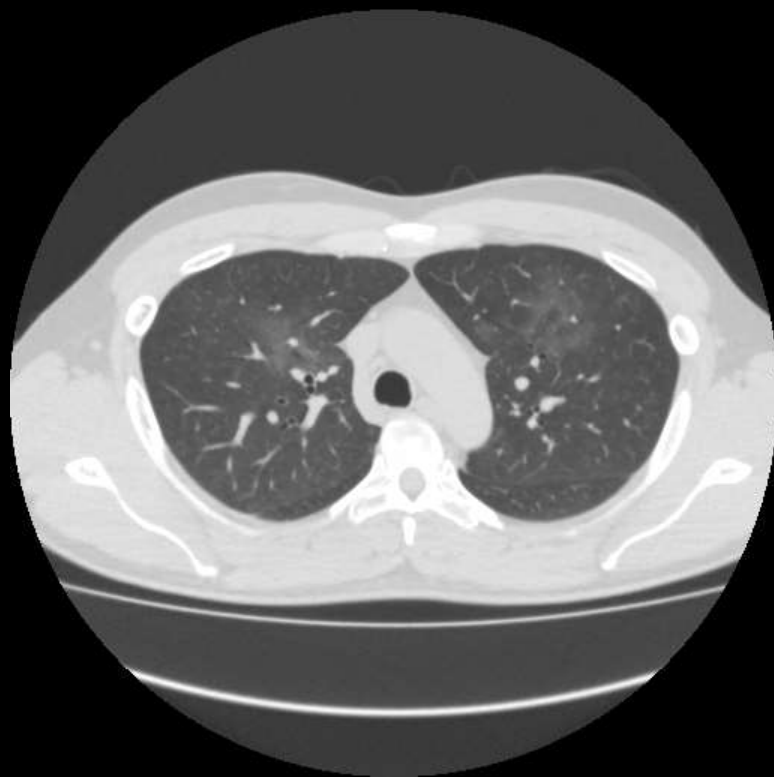

# 本症例では

X年5月

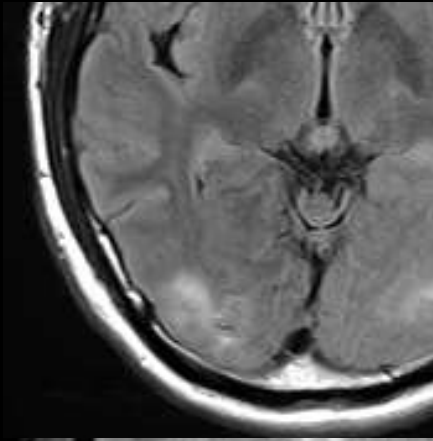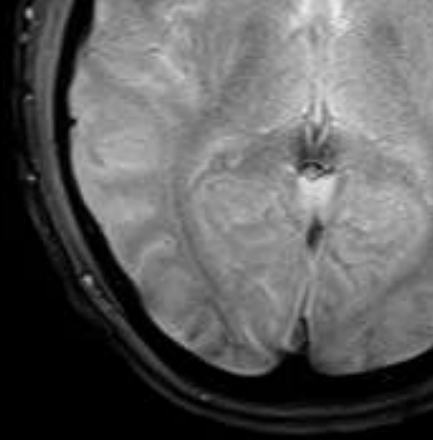

X年7月

