

# 経腔超音波検査 (左卵巢)

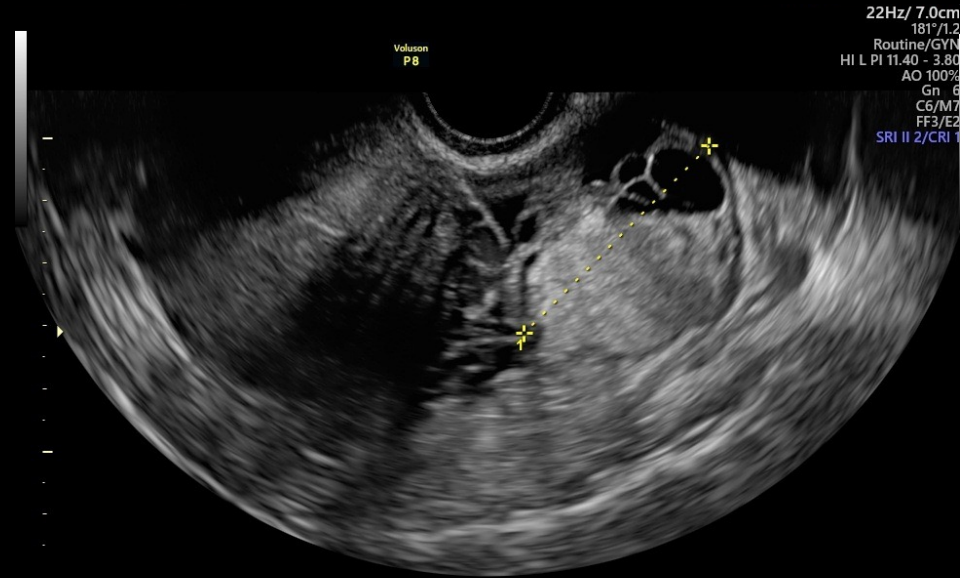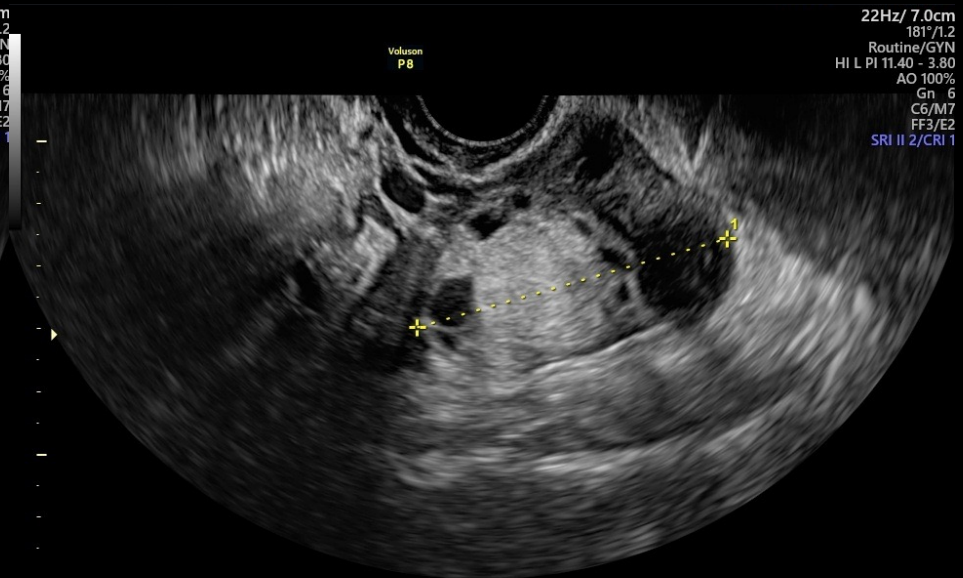

T2強調像

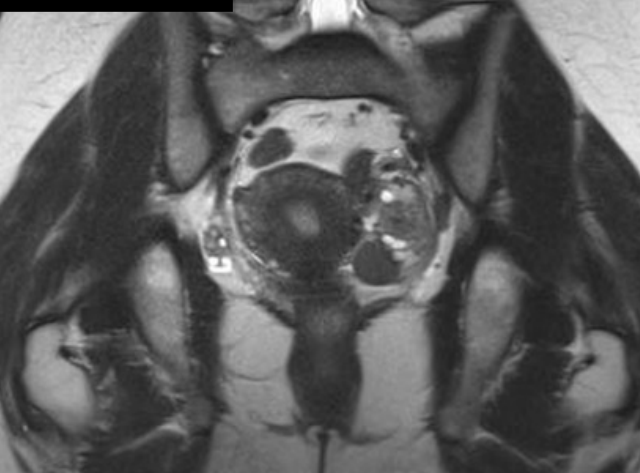

造影T1強調像

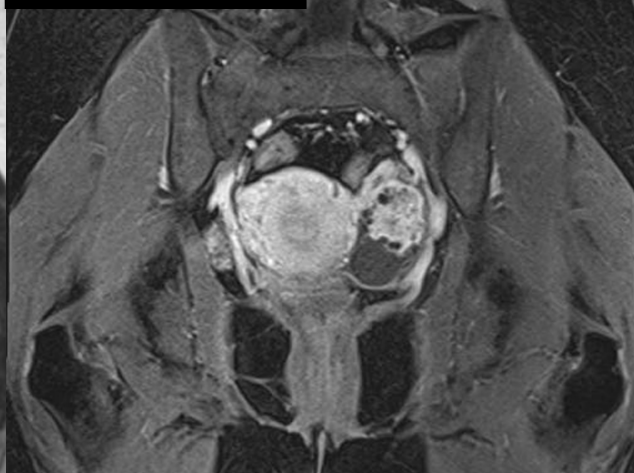

造影CT

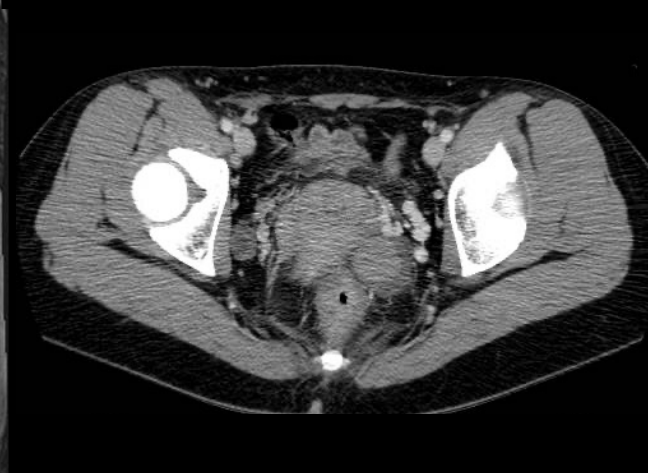

拡散強調像

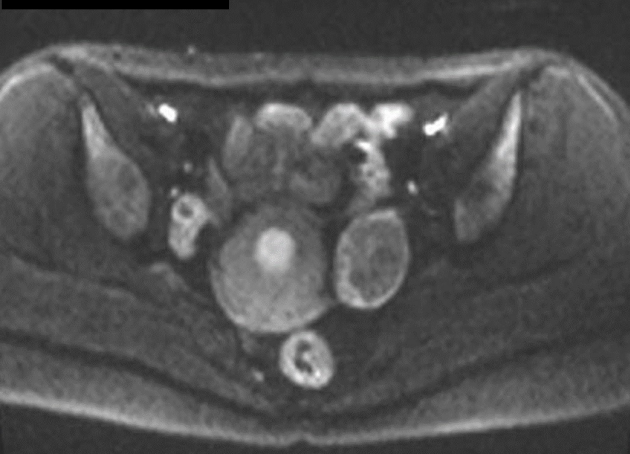

ADC map

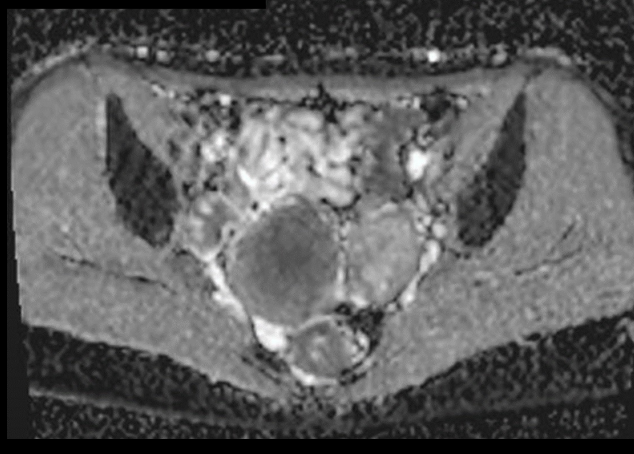

造影CT

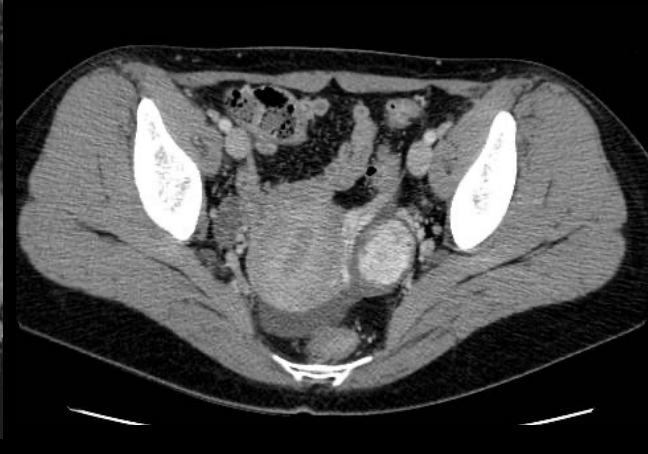

T1 in phase

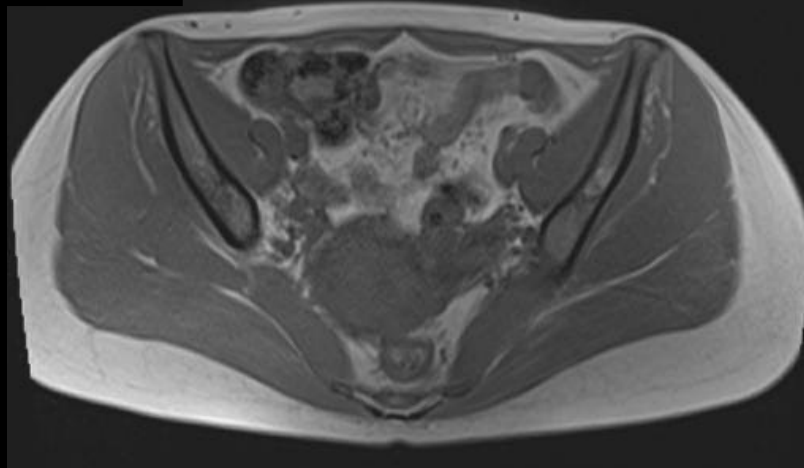

T1 opposed phase

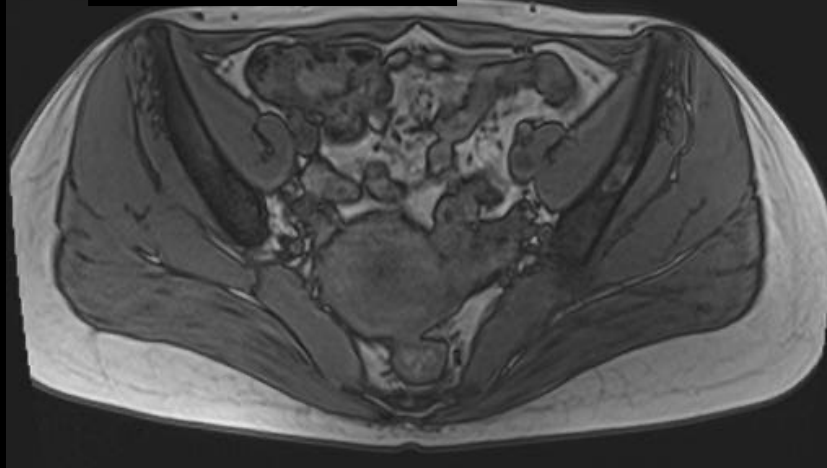

造影CT

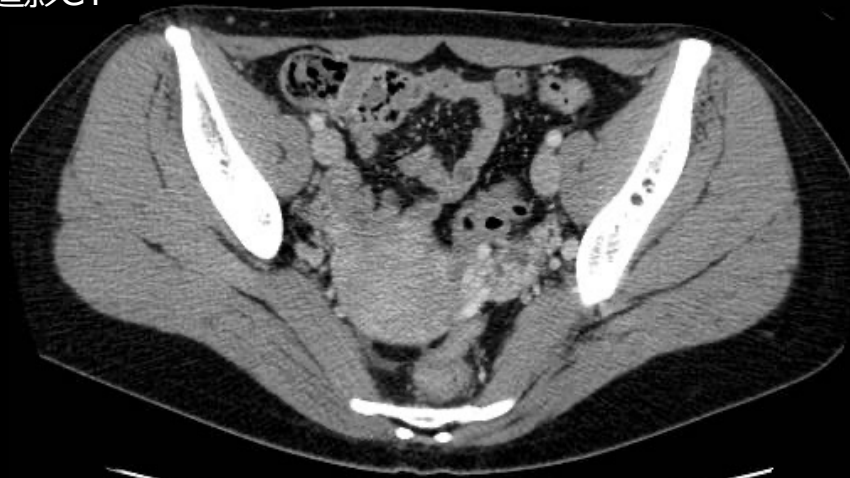

造影CT

