

Key Image (CT)

単純

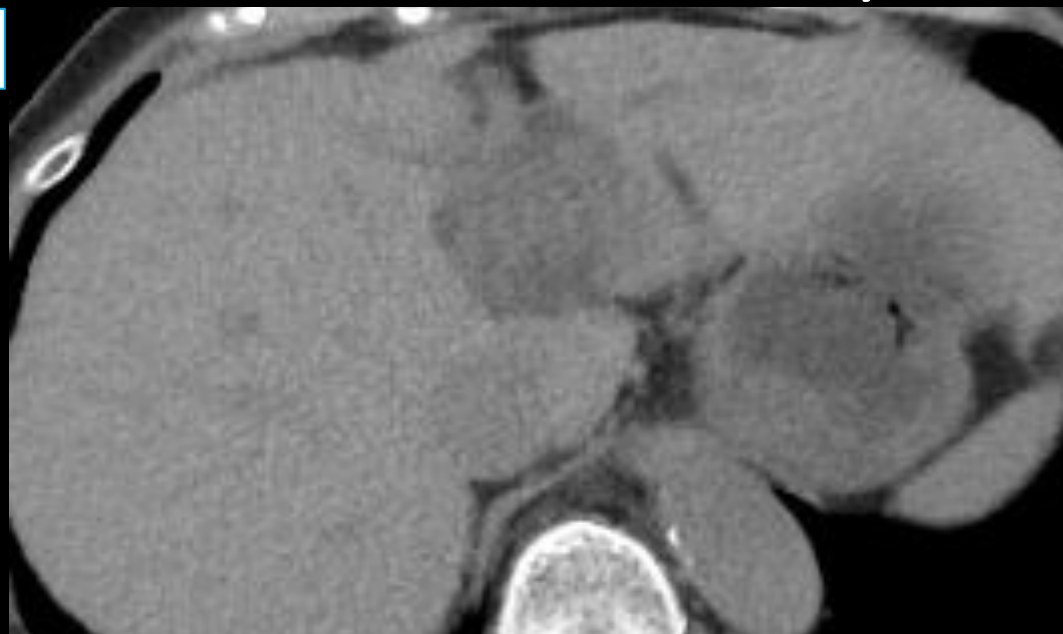

動脈
優位相

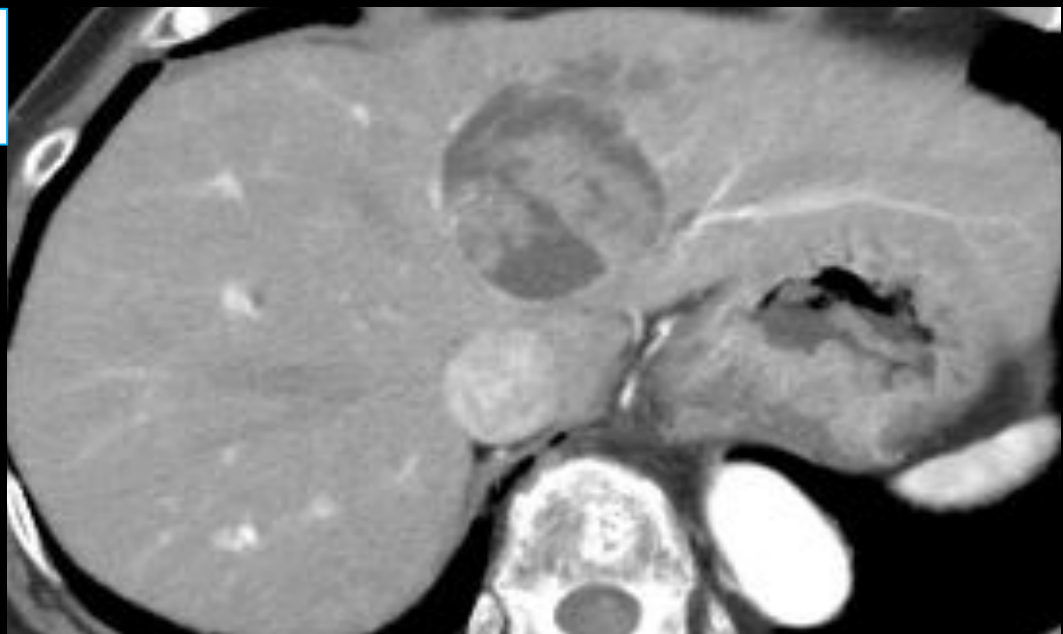

門脈相

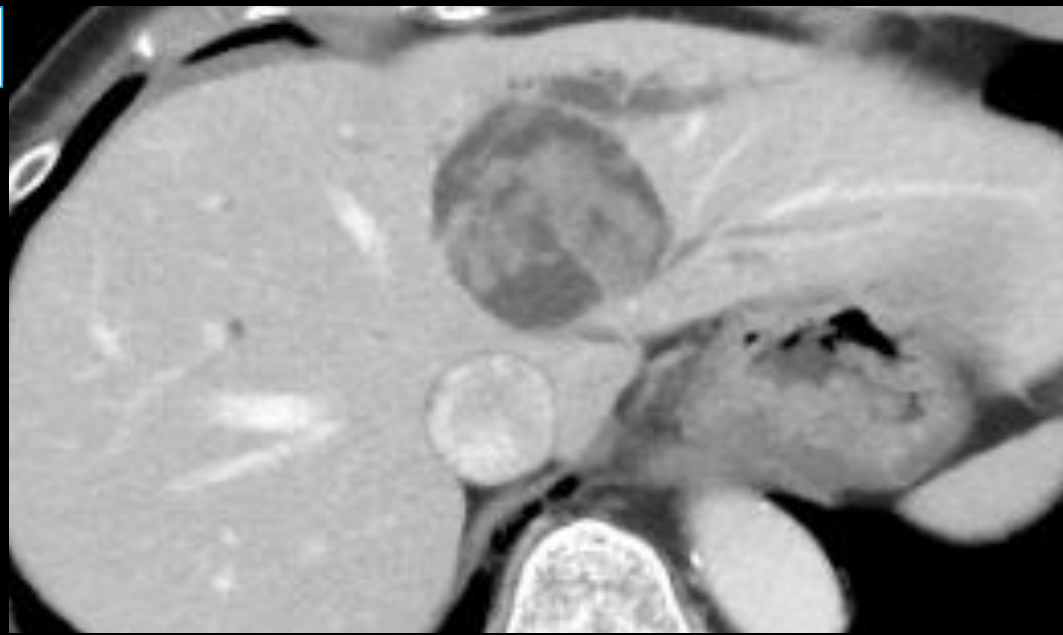

平衡相

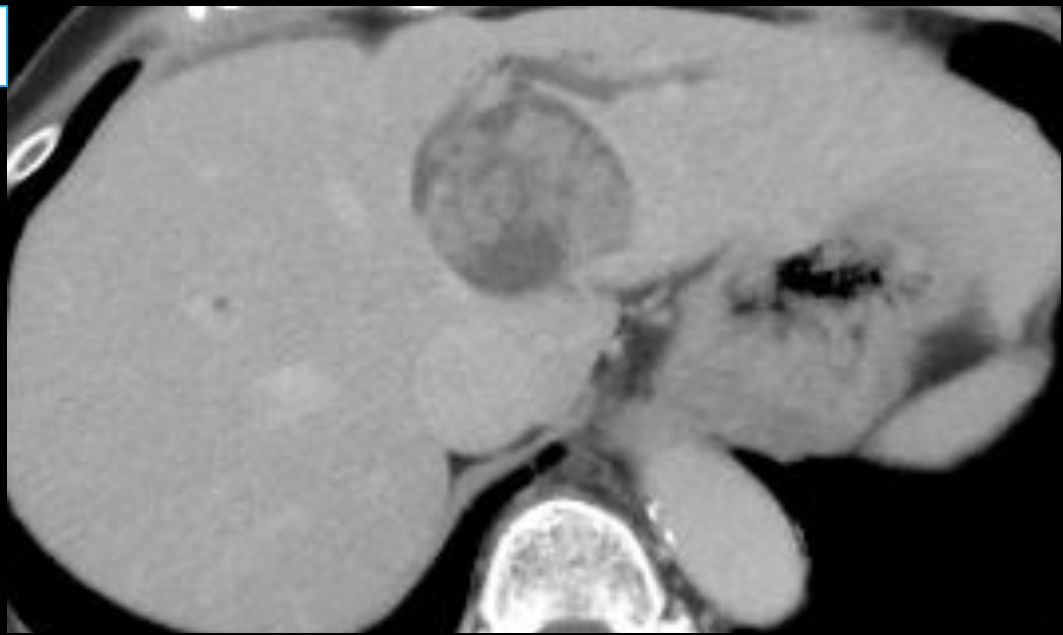

Key Image (CT)

平衡相

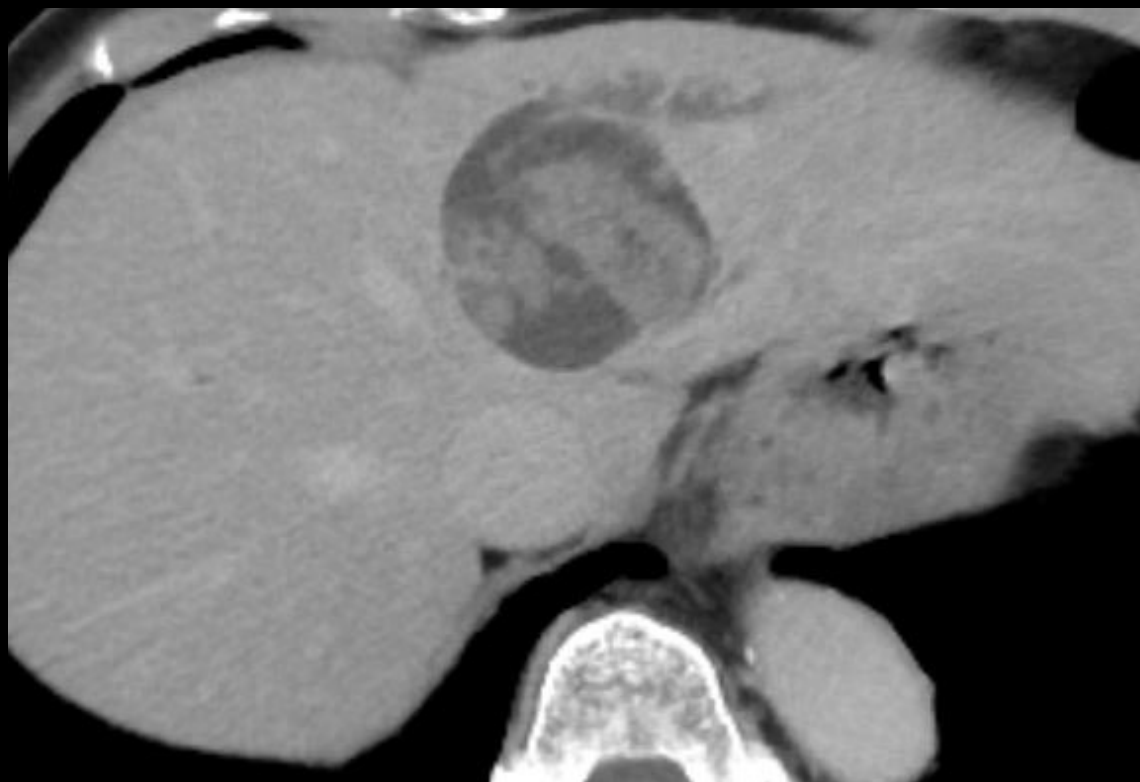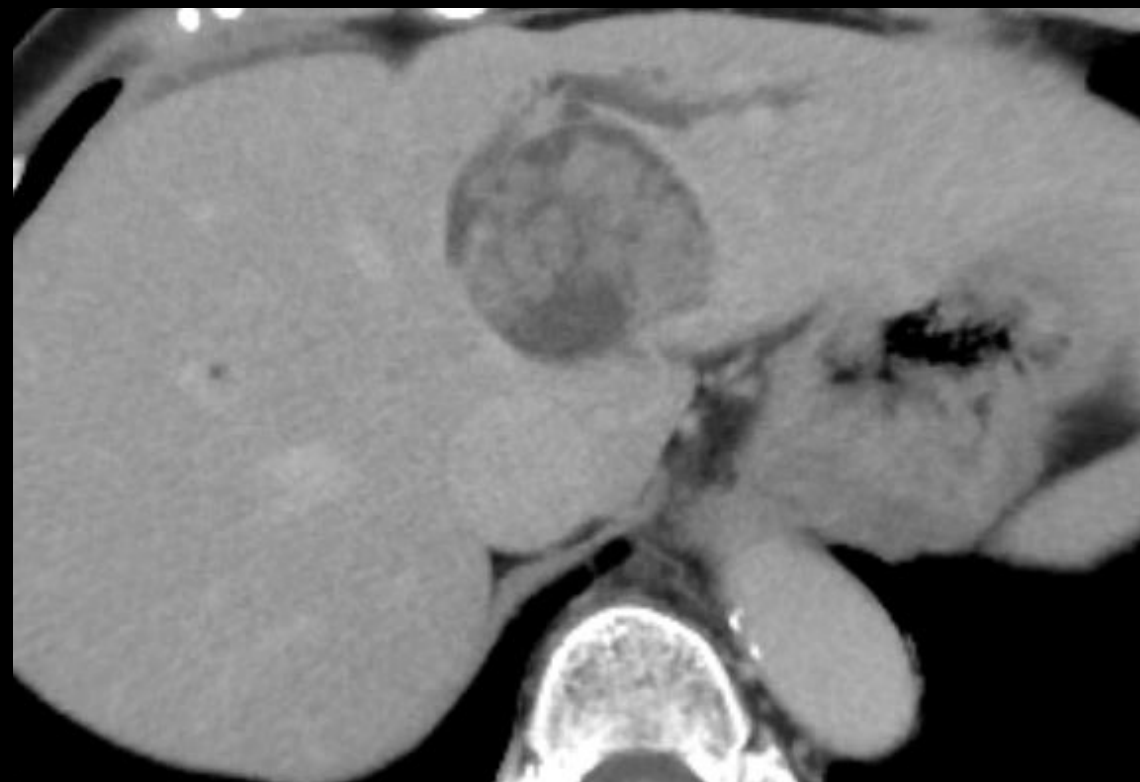

Key Image (MRI)

T1WI in phase

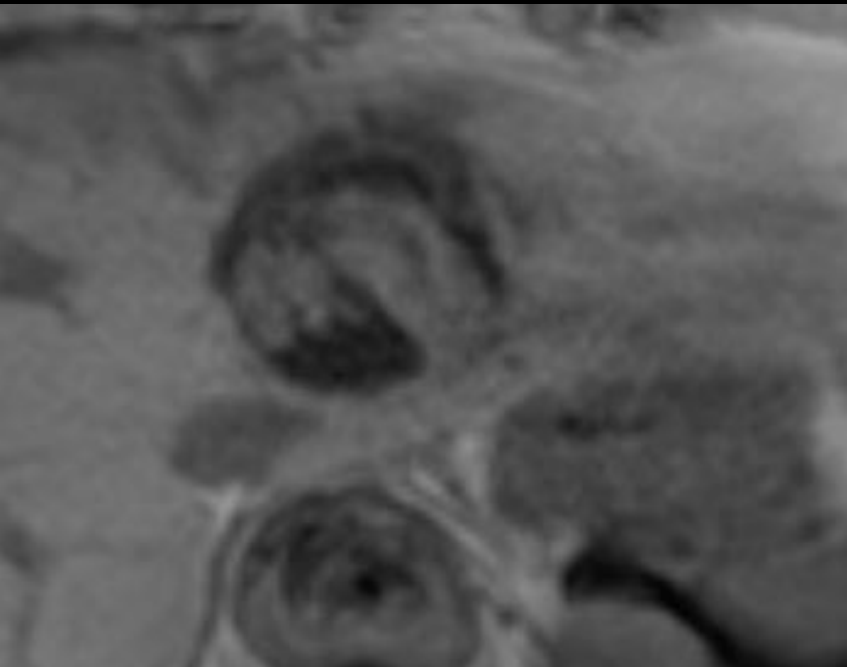

T1WI opposed phase

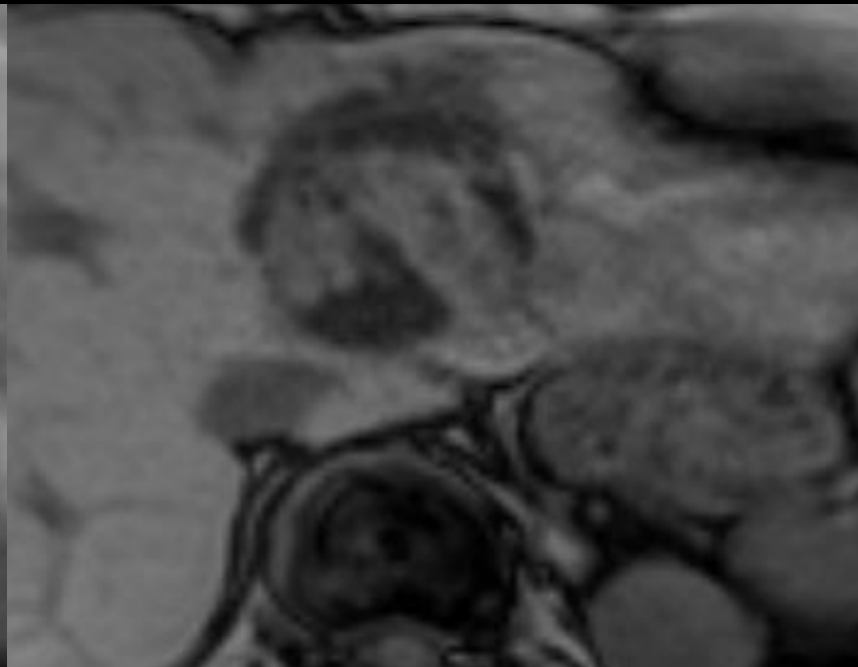

T2WI

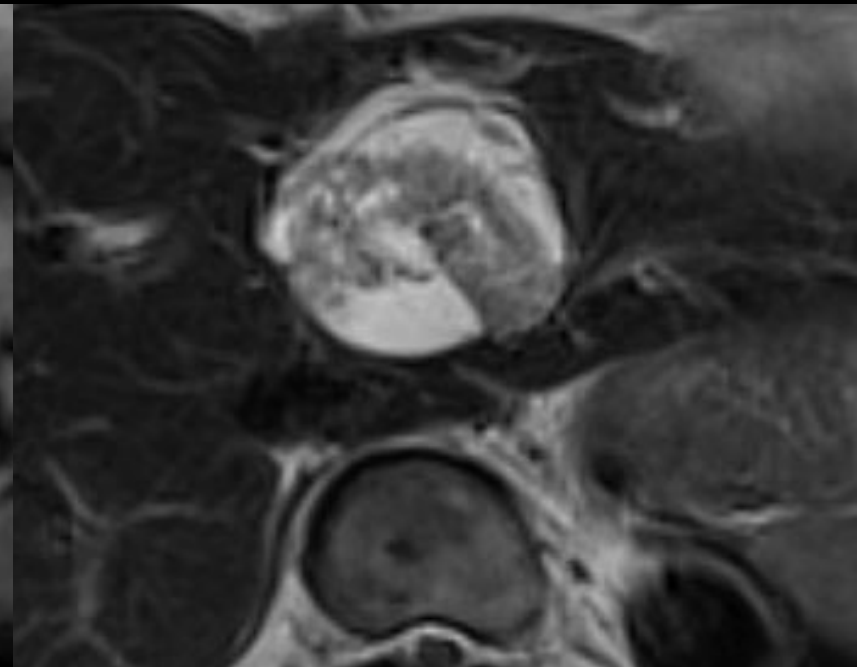

Key Image (MRI)

DWI(b=1000s/m²)

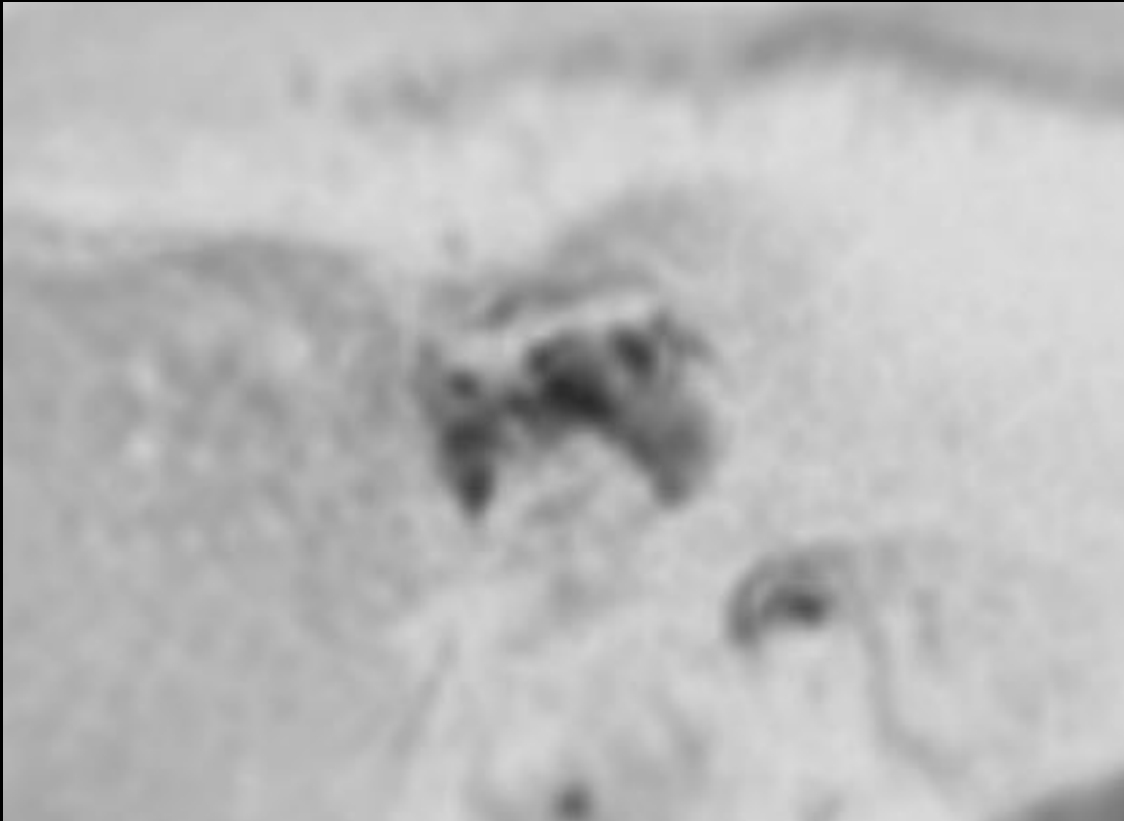

ADC map

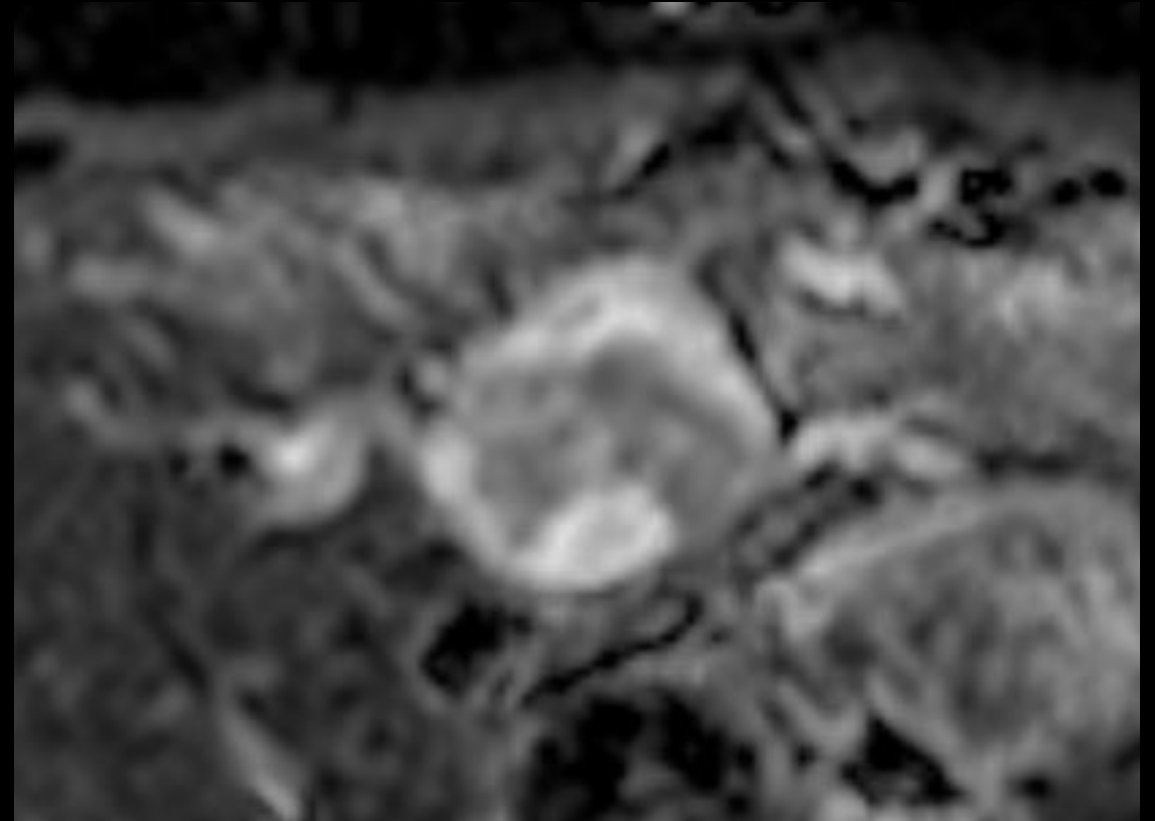

Key Image (MRI)

脂肪抑制T1WI

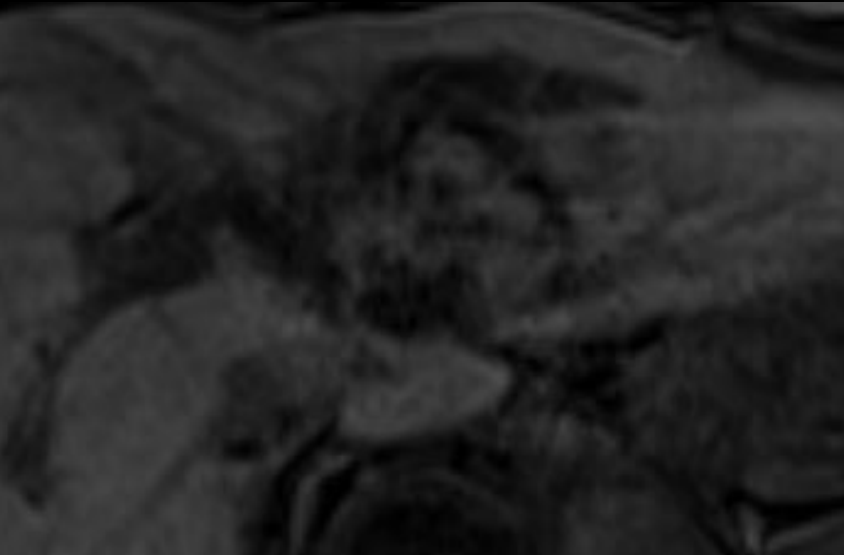

EOB造影門脈相

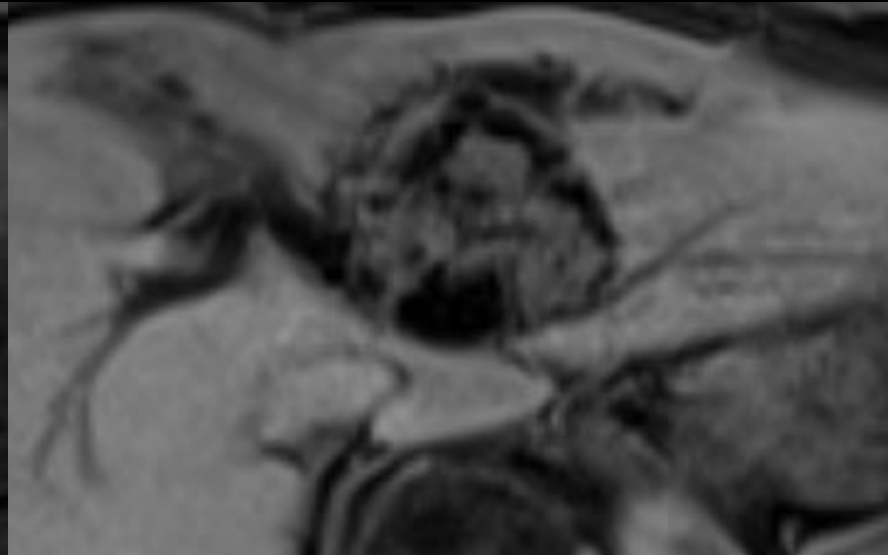

EOB造影肝細胞相

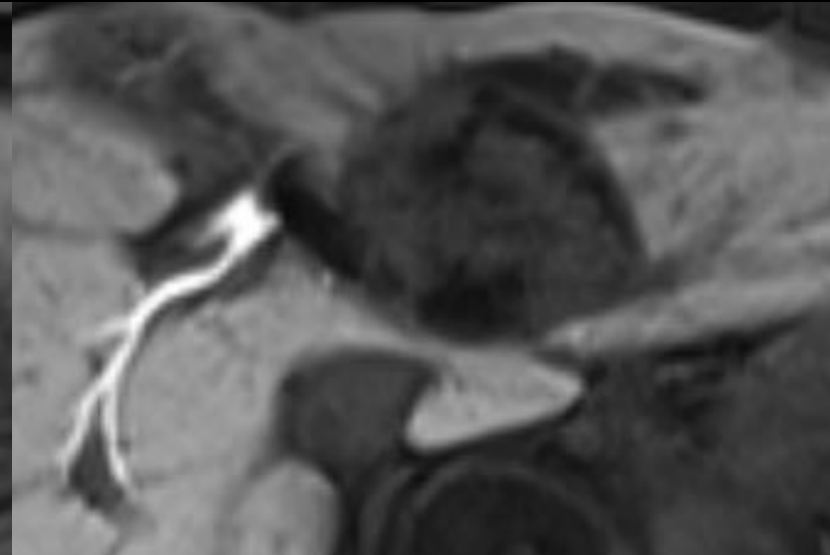

Key Image (MRI)

T2WI

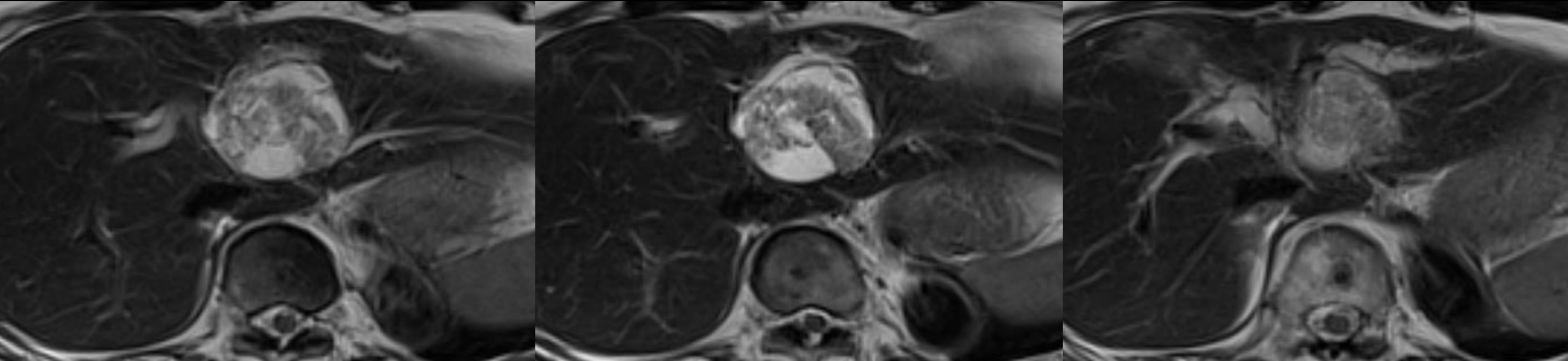

Key Image (MRI)

EOB造影肝細胞相

軸位断

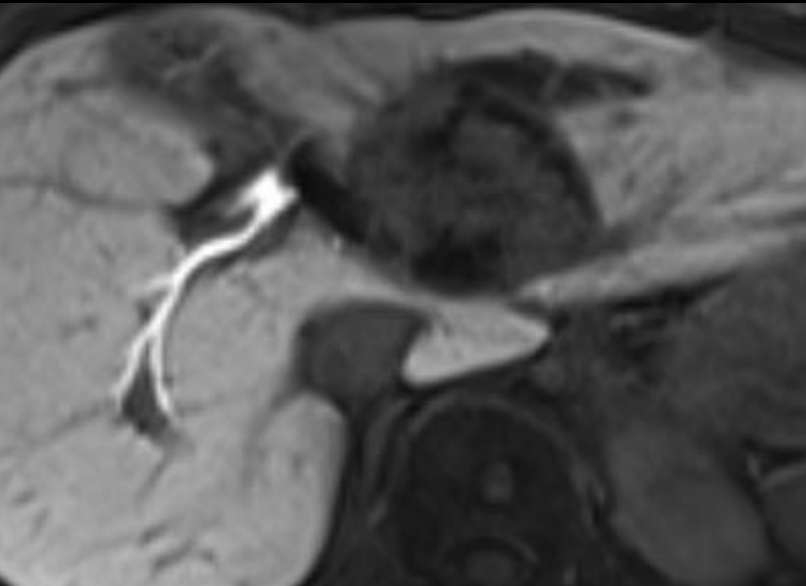

冠状断

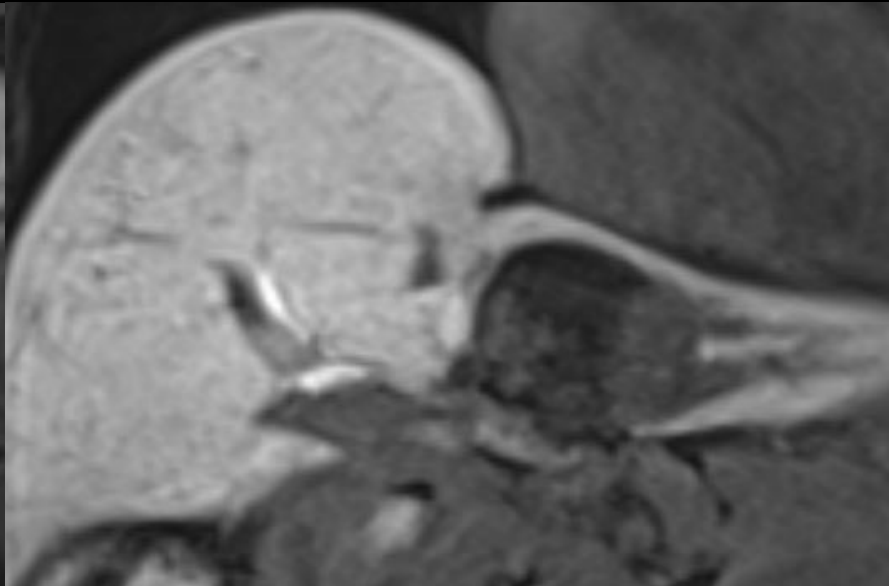

矢状断

