# 健診時の胸部X線検査



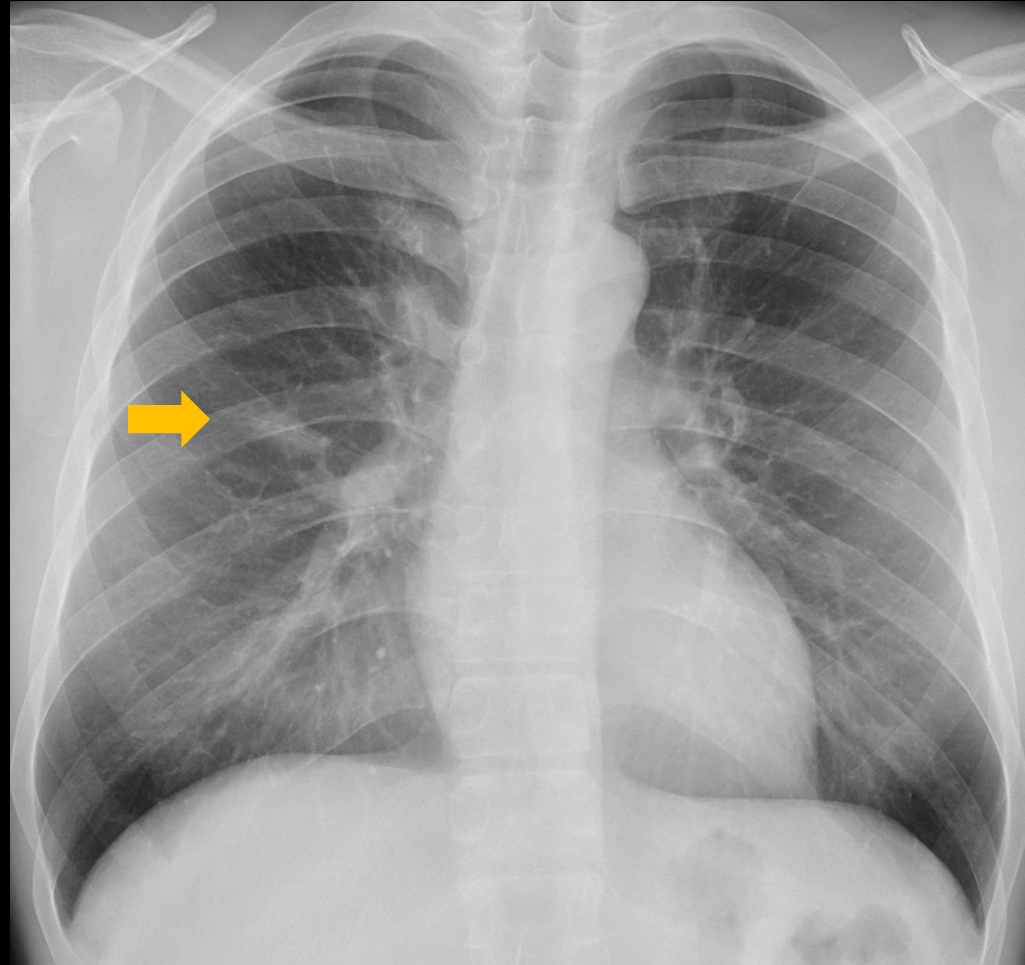

# 健診時の腹部超音波



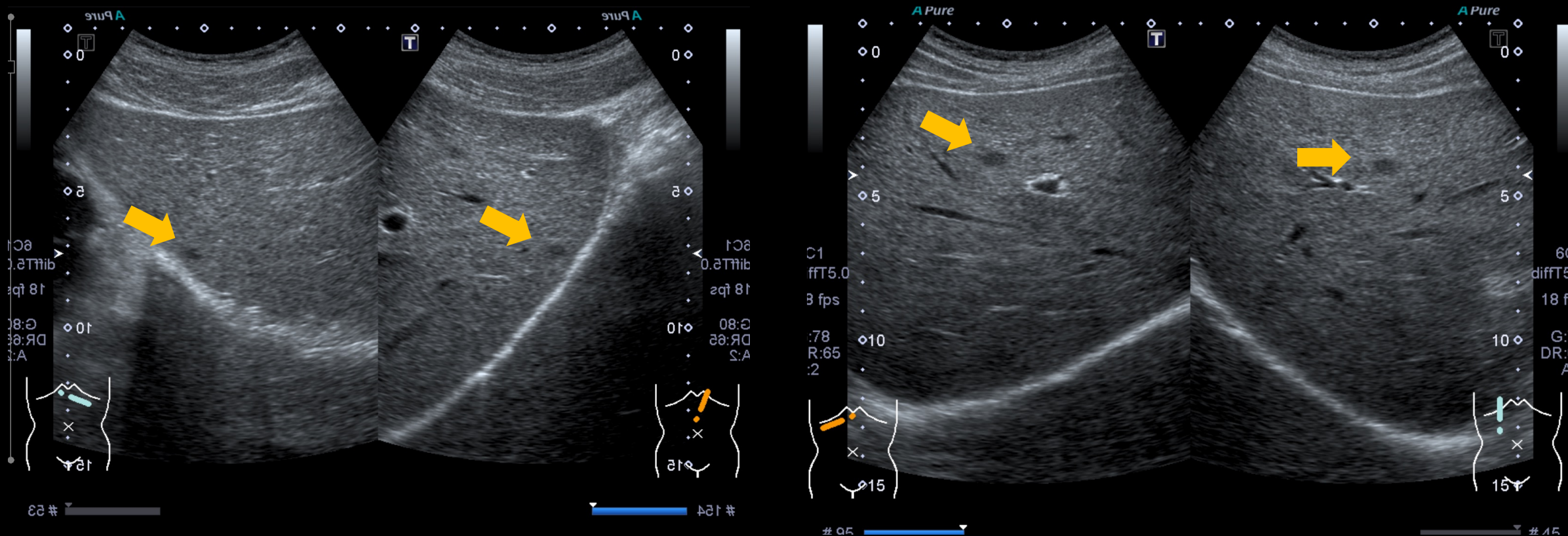

# 健診から一週間後のCT検査



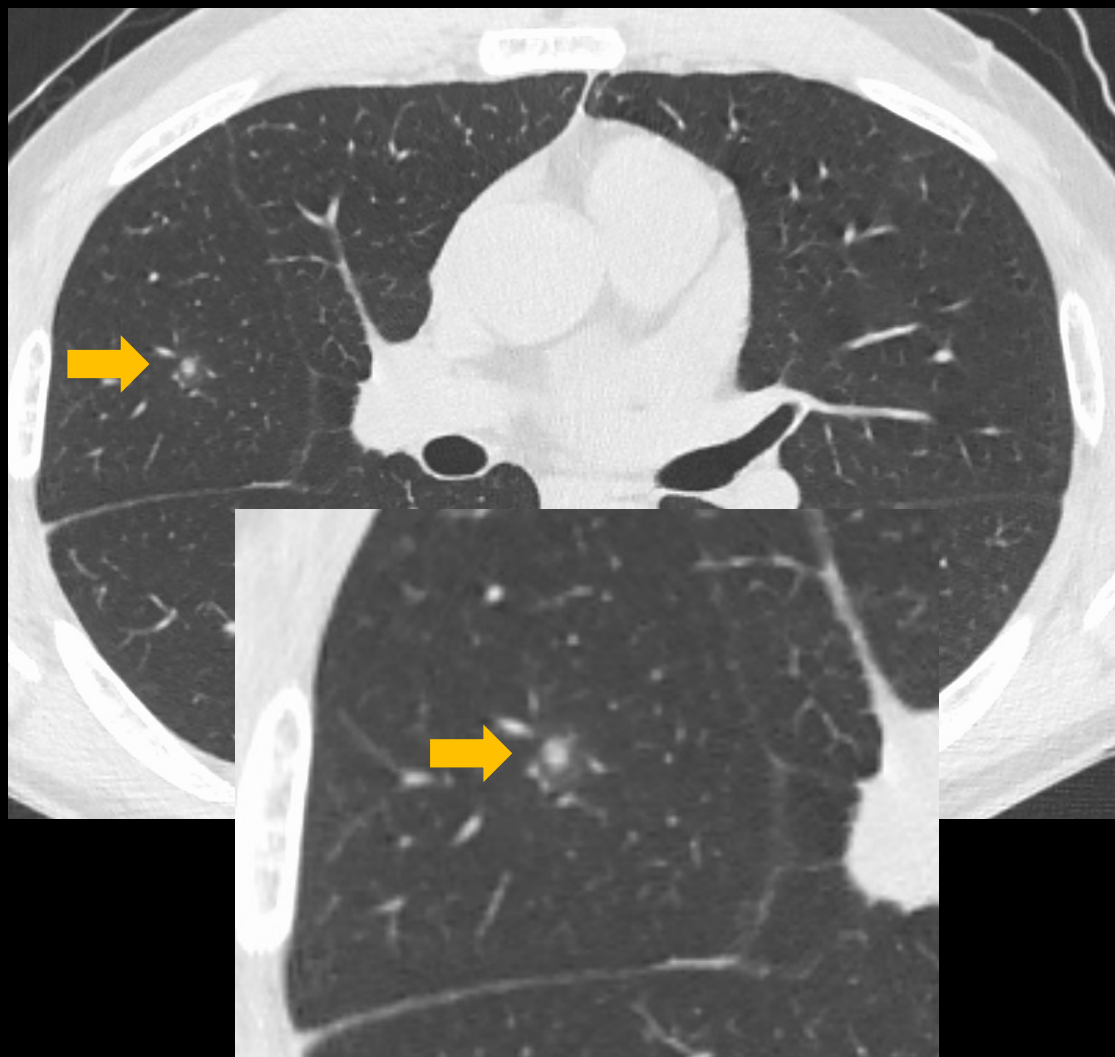

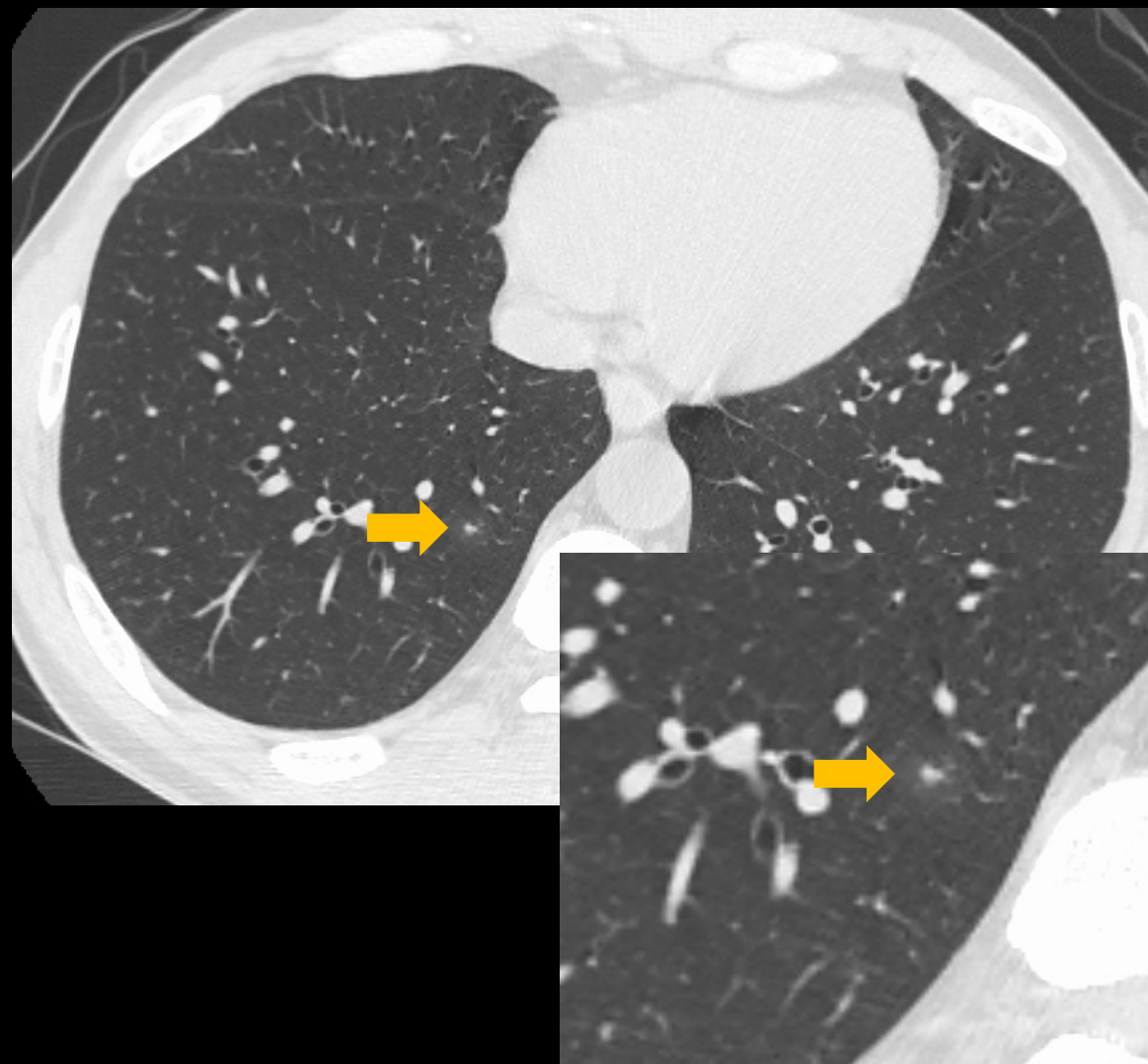

# 健診から一週間後のCT



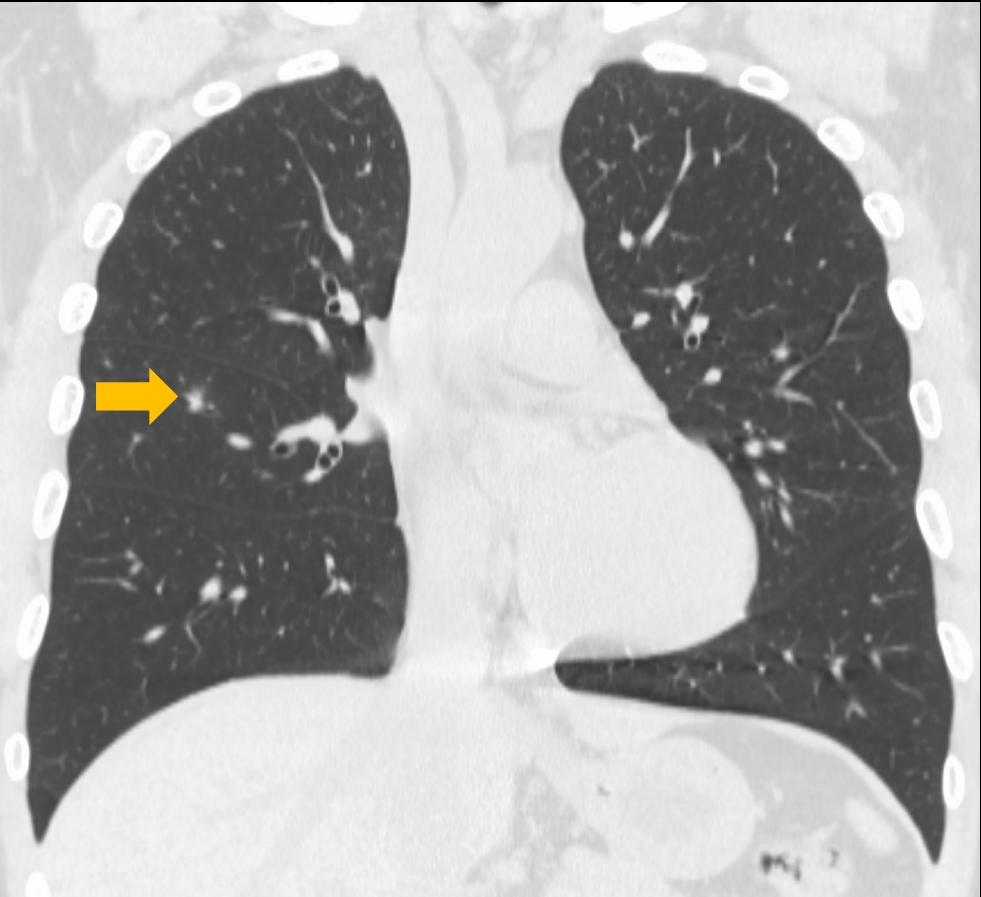

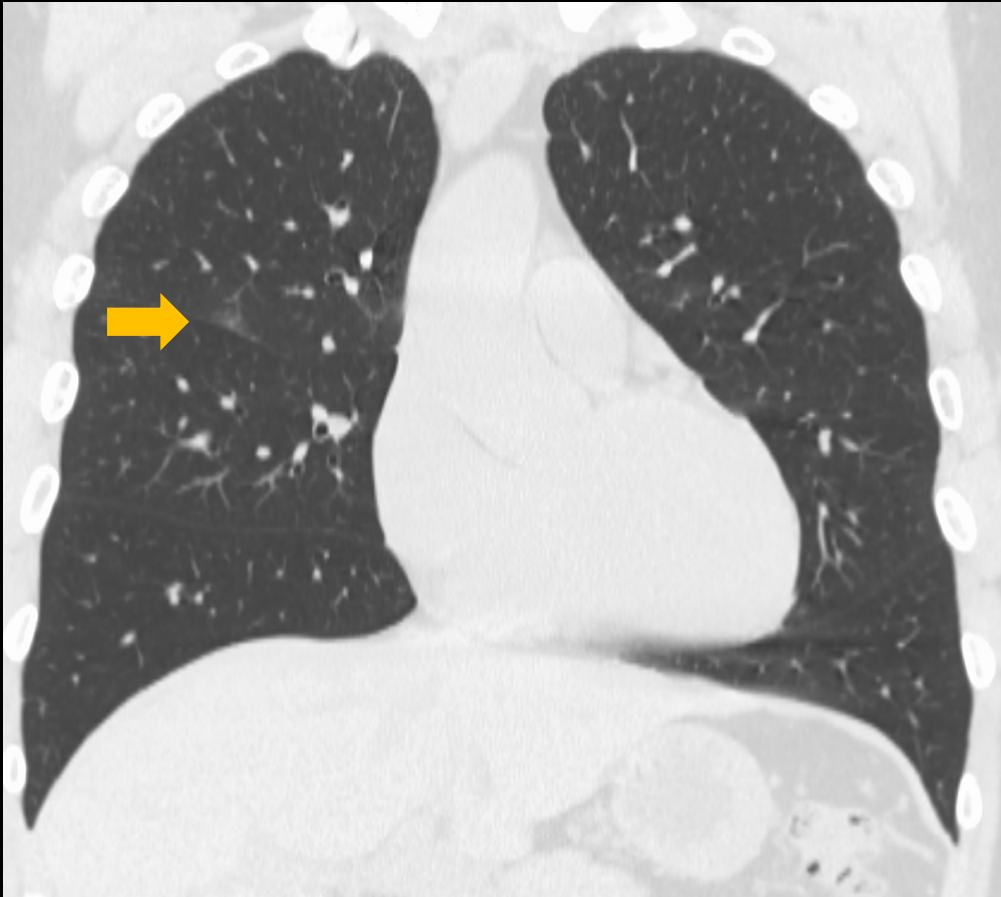

健診から一週間後のEOB MRI  
(拡散強調画像 b=1000)



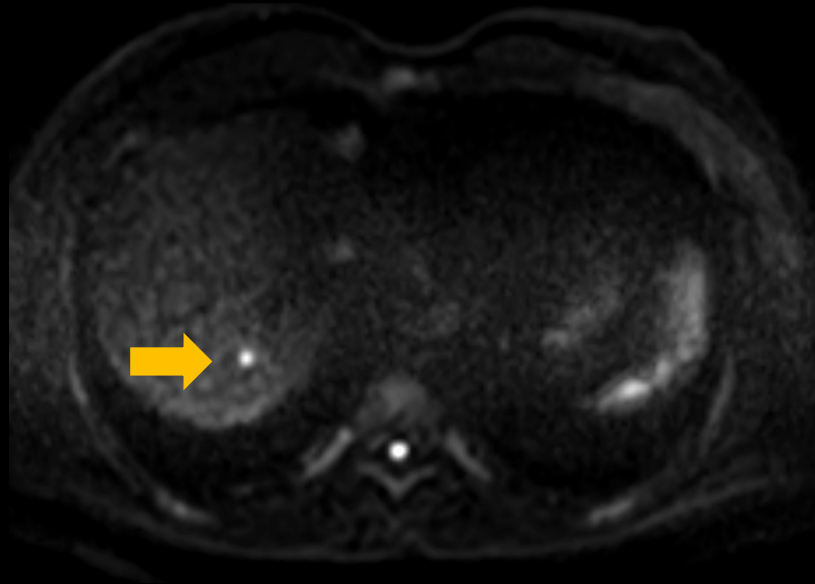

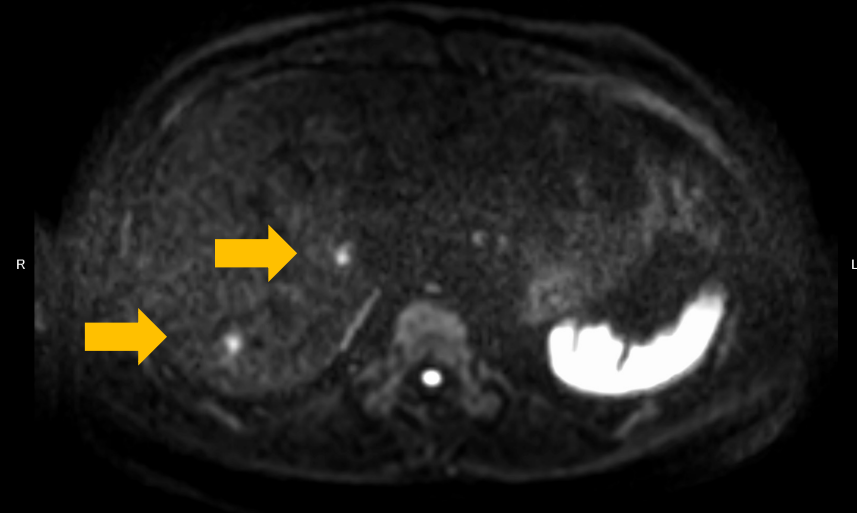

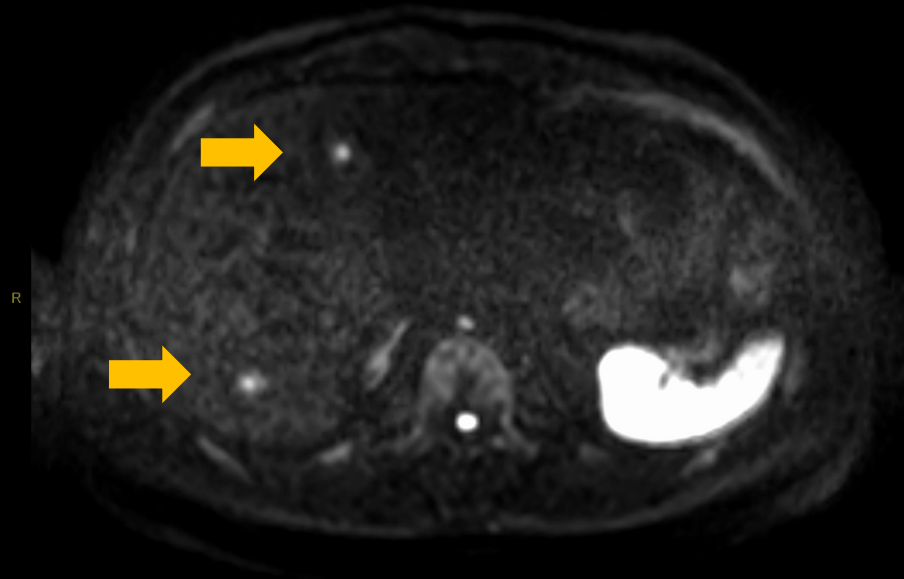

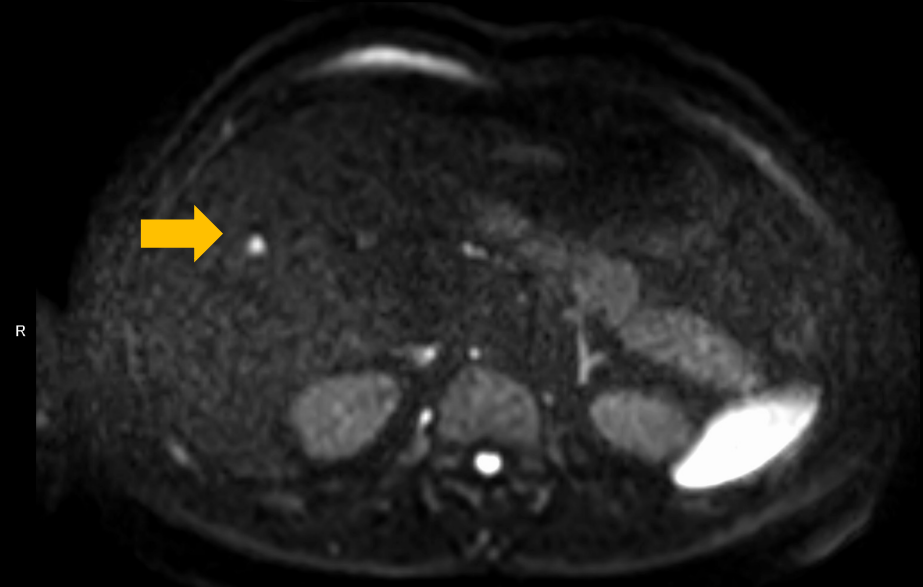

# 健診から一週間後のEOB MRI



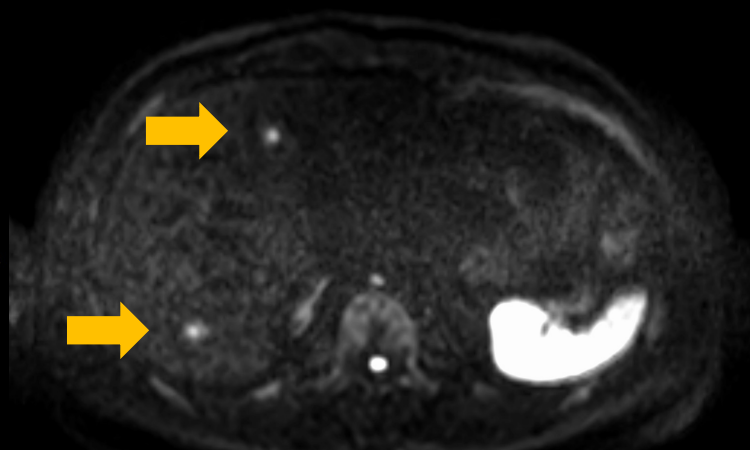

拡散強調画像



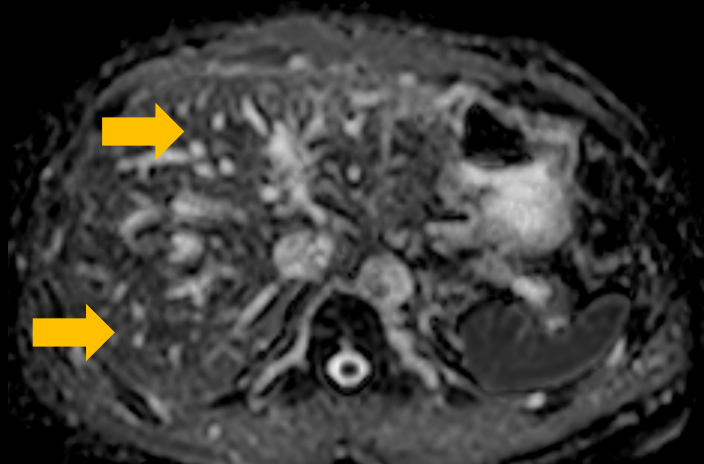

ADCmap



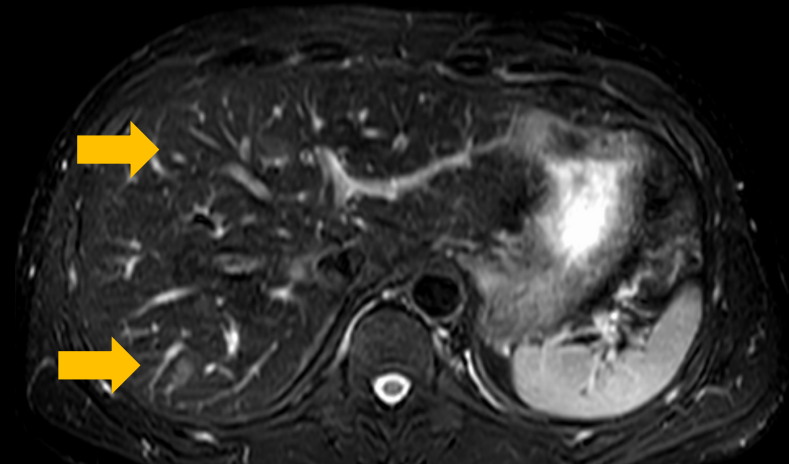

脂肪抑制T2強調画像



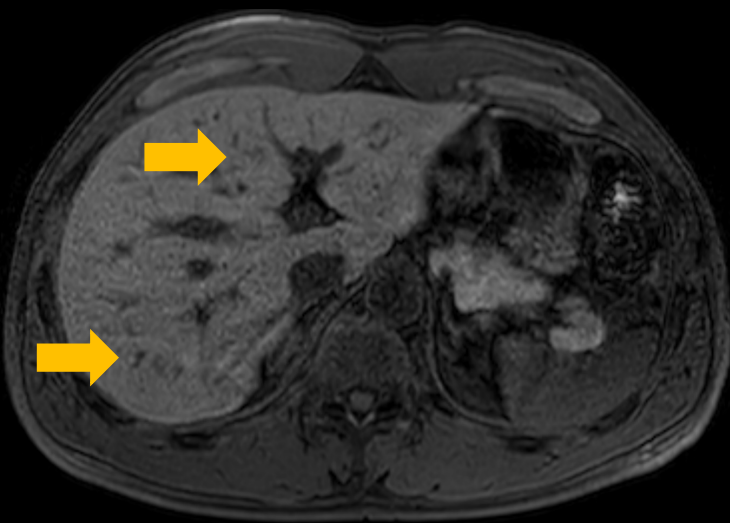

造影前脂肪抑制T1強調画像

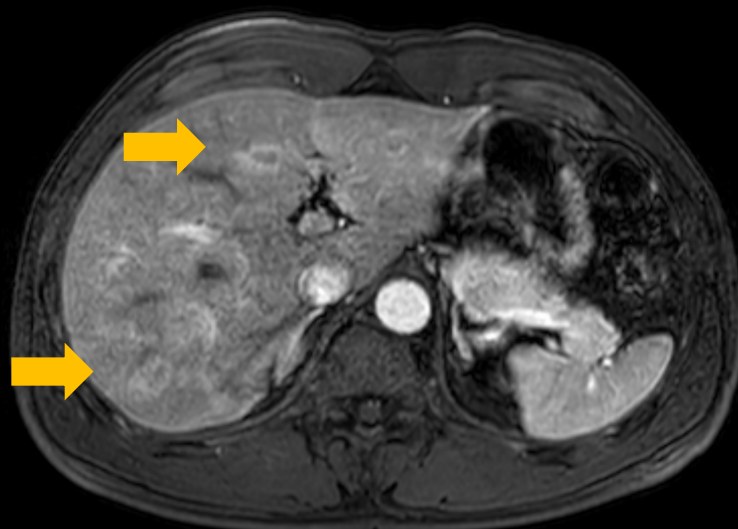

動脈相

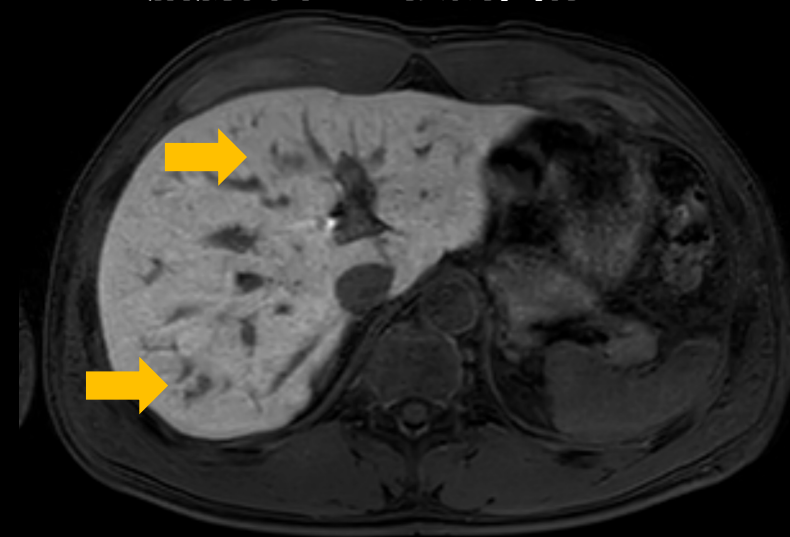

肝細胞相

# 8ヶ月後のCT(未治療)



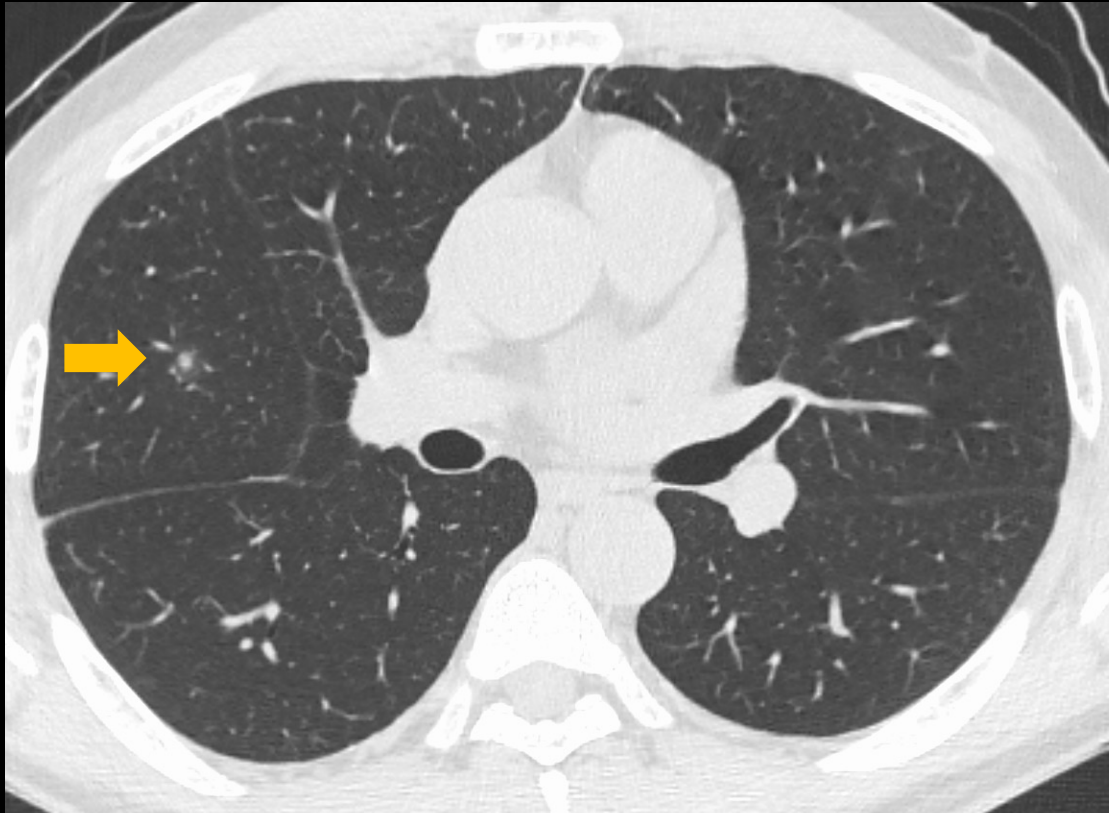

健診時



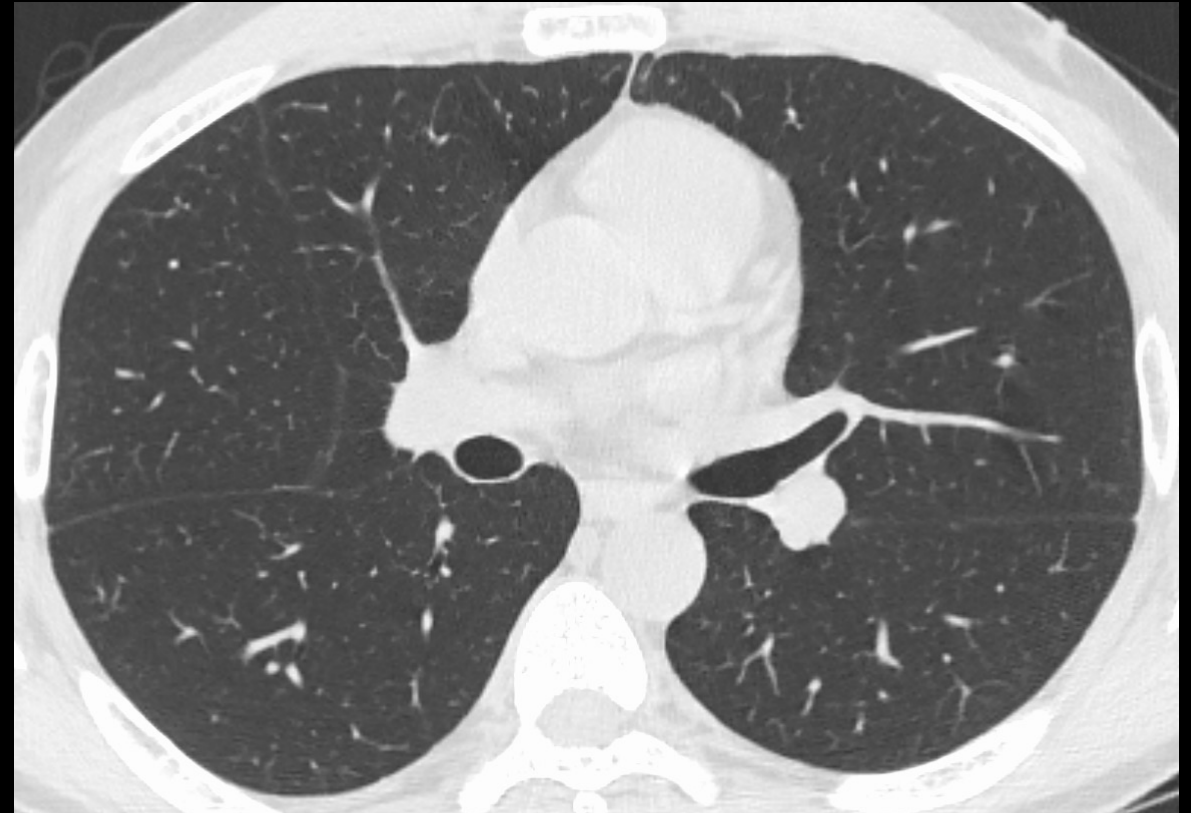

今回

# 8ヶ月後のCT(未治療)

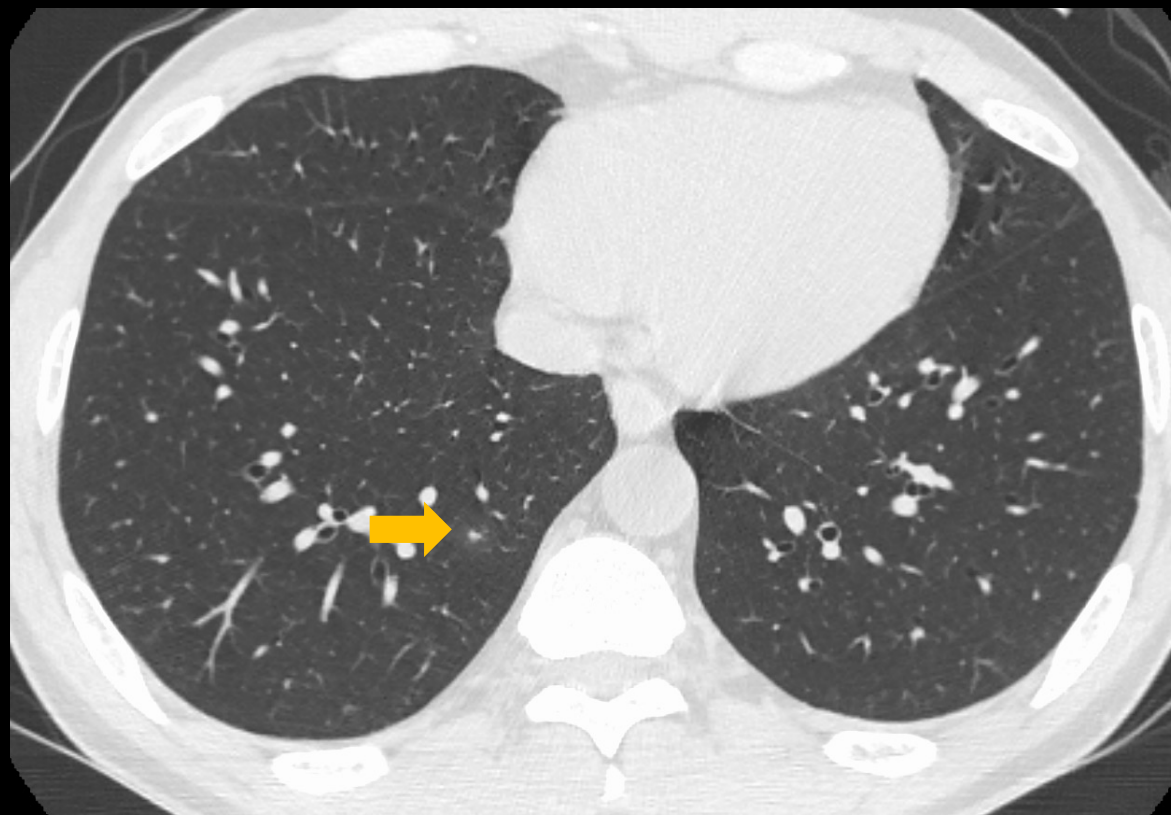

健診時

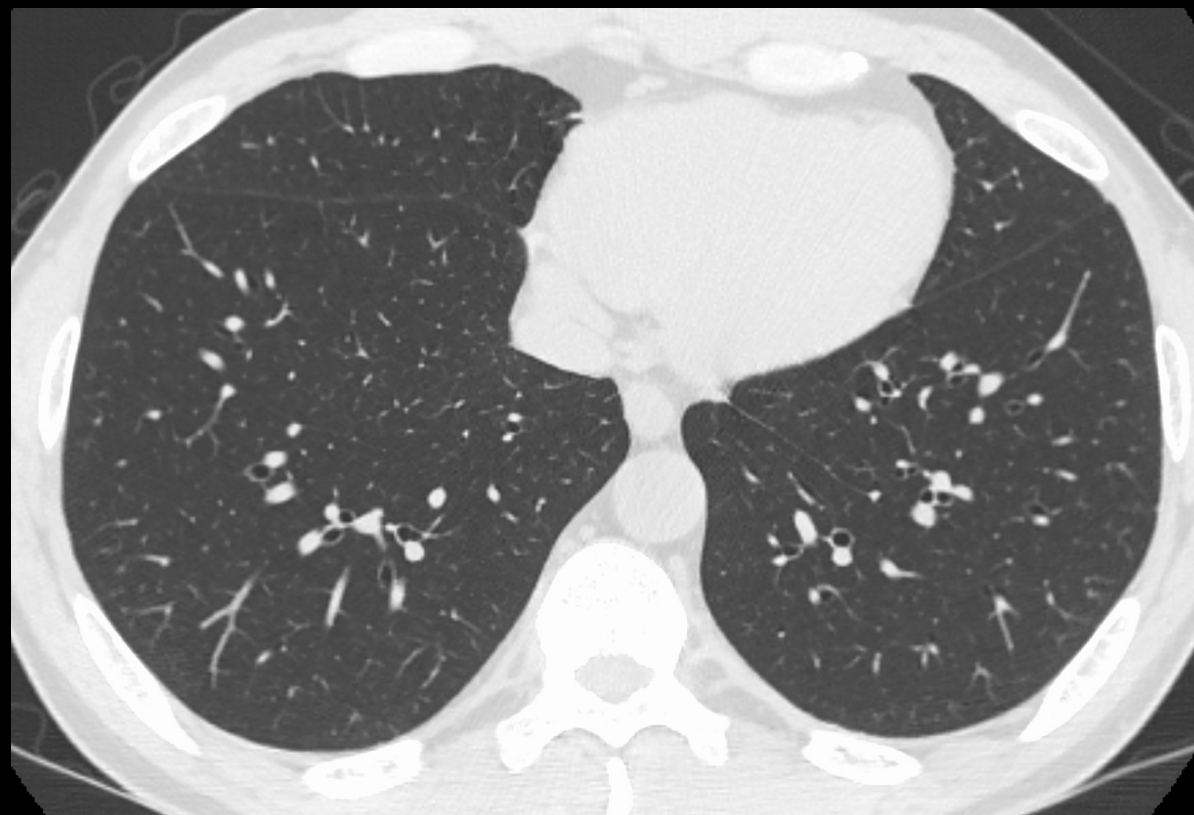

今回

9ヶ月後のEOB MRI (拡散強調画像 b=1000 治療から1ヶ月後)



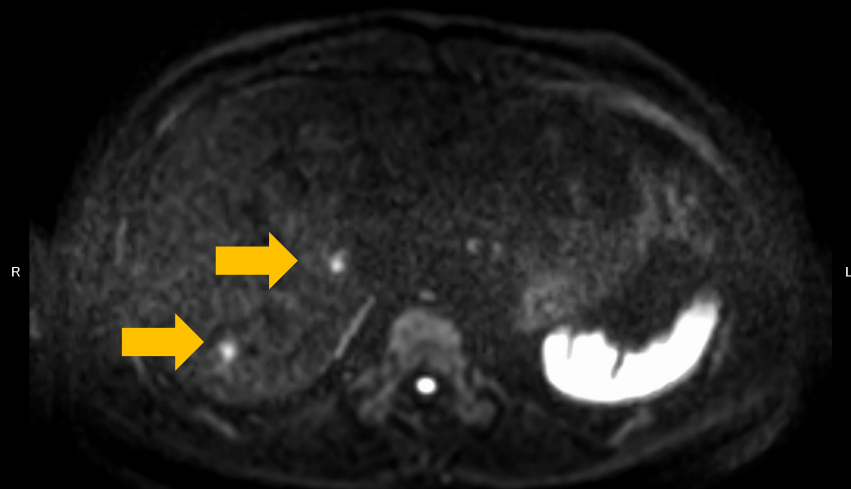

健診時



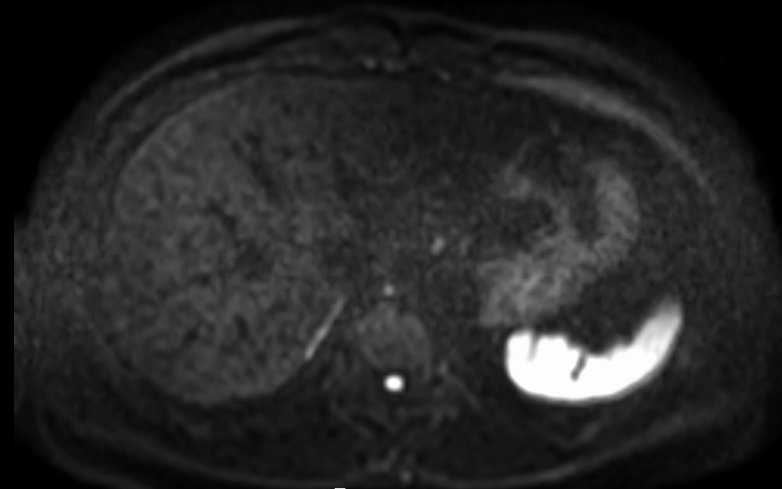

今回

